

# Teaching *NeuroImages*: Nonfluent variant primary progressive aphasia A distinctive clinico-anatomical syndrome

**OPEN**

Charles R. Marshall,  
MRCP  
Christopher J.D. Hardy,  
MSc  
Martin N. Rossor, MD  
Jason D. Warren, PhD

Correspondence to  
Dr. Marshall:  
charles.marshall@ucl.ac.uk

A 66-year-old woman presented with 4 years of progressive speech difficulty. She had nonfluent speech with phonemic errors but intact single-word comprehension and object knowledge. Her grammar was impaired in both speech and writing, and she exhibited orofacial apraxia. A clinico-radiologic (see figure) diagnosis of nonfluent variant primary progressive aphasia was made.

Nonfluent variant primary progressive aphasia is a neurodegenerative disease within the spectrum of frontotemporal dementia, characterized by the typical language and brain atrophy patterns seen here.<sup>1</sup> It is most frequently due to tau pathology, and clinicians should be alert to the potential development of progressive supranuclear palsy or corticobasal syndrome.<sup>2</sup>

## AUTHOR CONTRIBUTIONS

C.R.M.: image selection and drafting of the manuscript. C.J.D.H., M.N.R., J.D.W.: critical revisions of the manuscript.

**Figure** Magnetic resonance image



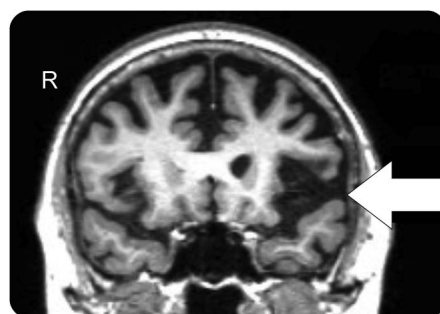

Coronal volumetric T1-weighted MRI showing asymmetric atrophy of left insula and opercular inferior frontal gyrus (arrow), a pattern typical of nonfluent variant primary progressive aphasia.

## STUDY FUNDING

The Dementia Research Centre is grateful for the support of the NIHR Queen Square Dementia Biomedical Research Unit. The Article Processing Charge was paid by Wellcome Trust.

## DISCLOSURE

C. Marshall is funded by a clinical fellowship from the Leonard Wolfson Experimental Neurology Centre at UCL. C. Hardy holds an MRC PhD studentship. M. Rossor is an NIHR investigator. J. Warren is a Wellcome Trust Senior Fellow. Go to [Neurology.org](http://Neurology.org) for full disclosures.

## REFERENCES

1. Gorno-Tempini ML, Hillis AE, Weintraub S, et al. Classification of primary progressive aphasia and its variants. *Neurology* 2011;76:1006–1014.
2. Josephs KA, Duffy JR. Apraxia of speech and nonfluent aphasia: a new clinical marker for corticobasal degeneration and progressive supranuclear palsy. *Curr Opin Neurol* 2008;21:688–692.

# Neurology®

## Teaching *NeuroImages*: Nonfluent variant primary progressive aphasia: A distinctive clinico-anatomical syndrome

Charles R. Marshall, Christopher J.D. Hardy, Martin N. Rossor, et al.

*Neurology* 2016;87:e283

DOI 10.1212/WNL.0000000000003408

**This information is current as of December 5, 2016**

<b>Updated Information &amp; Services</b>	including high resolution figures, can be found at: <a href="http://www.neurology.org/content/87/23/e283.full.html">http://www.neurology.org/content/87/23/e283.full.html</a>
<b>Supplementary Material</b>	Supplementary material can be found at: <a href="http://www.neurology.org/content/suppl/2016/12/05/WNL.0000000000003408.DC1.html">http://www.neurology.org/content/suppl/2016/12/05/WNL.0000000000003408.DC1.html</a>
<b>References</b>	This article cites 2 articles, 1 of which you can access for free at: <a href="http://www.neurology.org/content/87/23/e283.full.html##ref-list-1">http://www.neurology.org/content/87/23/e283.full.html##ref-list-1</a>
<b>Subspecialty Collections</b>	This article, along with others on similar topics, appears in the following collection(s): <b>All Cognitive Disorders/Dementia</b> <a href="http://www.neurology.org/cgi/collection/all_cognitive_disorders_dementia">http://www.neurology.org/cgi/collection/all_cognitive_disorders_dementia</a> <b>Aphasia</b> <a href="http://www.neurology.org/cgi/collection/aphasia">http://www.neurology.org/cgi/collection/aphasia</a> <b>Apraxia</b> <a href="http://www.neurology.org/cgi/collection/apraxia">http://www.neurology.org/cgi/collection/apraxia</a> <b>Frontotemporal dementia</b> <a href="http://www.neurology.org/cgi/collection/frontotemporal_dementia">http://www.neurology.org/cgi/collection/frontotemporal_dementia</a> <b>Volumetric MRI</b> <a href="http://www.neurology.org/cgi/collection/volumetric_mri">http://www.neurology.org/cgi/collection/volumetric_mri</a>
<b>Permissions &amp; Licensing</b>	Information about reproducing this article in parts (figures, tables) or in its entirety can be found online at: <a href="http://www.neurology.org/misc/about.xhtml#permissions">http://www.neurology.org/misc/about.xhtml#permissions</a>
<b>Reprints</b>	Information about ordering reprints can be found online: <a href="http://www.neurology.org/misc/addir.xhtml#reprintsus">http://www.neurology.org/misc/addir.xhtml#reprintsus</a>

*Neurology*® is the official journal of the American Academy of Neurology. Published continuously since 1951, it is now a weekly with 48 issues per year. Copyright © 2016 American Academy of Neurology. All rights reserved. Print ISSN: 0028-3878. Online ISSN: 1526-632X.

