



This is an open access article under the terms of the Creative Commons Attribution License, which permits use, distribution and reproduction in any medium, provided the original work is properly cited.

Assessment of longitudinal brain development using super-resolution magnetic resonance imaging following fetal surgery for open spina bifida

N. MUFTI^{1,2}, J. CHAPPELL², M. AERTSEN³, M. EBNER², L. FIDON², J. DEPREST^{1,4}, A. L. DAVID^{1,4,5} and A. MELBOURNE^{2,6}; GIFT-Surg Imaging Working Group#

¹Elizabeth Garrett Anderson Institute for Women's Health, University College London, London, UK; ²School of Biomedical Engineering and Imaging Sciences (BMEIS), King's College London, London, UK; ³ Department of Radiology, University Hospitals Katholieke Universiteit (KU) Leuven, Leuven, Belgium; ⁴Department of Obstetrics and Gynaecology, University Hospitals Katholieke Universiteit (KU) Leuven, Leuven, Belgium; ⁵National Institute for Health and Care Research University College London Hospitals Biomedical Research Centre, London, UK; ⁶Medical Physics and Biomedical Engineering, University College London, London, UK

KEYWORDS: curvedness; fetal surgery; gyrification; magnetic resonance imaging; MRI; open spina bifida; super-resolution reconstruction; surface area; volume

CONTRIBUTION

What are the novel findings of this work?

Using novel magnetic resonance imaging post-processing technology, we demonstrated differences in cerebral volume and shape after surgery in fetuses with open spina bifida (OSB) compared with control fetuses without OSB. Surface curvature analysis indicated higher gyrification in OSB fetuses, particularly in cases with partial corpus callosum agenesis and those with severe ventriculomegaly.

What are the clinical implications of this work? Our findings suggest the presence of differences in folding, volume and shape in most layers of the cerebral cortex in fetuses with OSB compared with controls. Additional morphological changes after fetal surgery in the supratentorial compartment, such as altered gyrification, may be more predictive of neurocognitive

outcome than reversal of hindbrain herniation alone.

ABSTRACT

Objectives Prenatal surgery is offered for selected fetuses with open spina bifida (OSB) to improve long-term outcome. We studied the effect of fetal OSB surgery on brain development using advanced magnetic resonance imaging (MRI) techniques to quantify the volume, surface area and shape of cerebral structures and to analyze surface curvature by means of parameters that correspond to gyrification.

Methods We compared MRI data from 29 fetuses with OSB before fetal surgery (mean gestational age (GA), 23+3 weeks) and at 1 and 6 weeks after surgery, with that of 36 GA-matched control fetuses (GA range, 21 + 2 to 36 + 2 weeks). Automated super-resolution reconstruction provided three-dimensional isotropic volumetric brain images. Unmyelinated white matter, cerebellum and ventricles were segmented automatically and refined manually, after which volume, surface area and shape parameter (volume/surface area) were quantified. Mathematical markers (shape index (SI) and curvedness) were used to measure gyrification. Parameters were assessed according to lesion type (myelomeningocele vs myeloschisis (MS)), postoperative persistence of hindbrain herniation (HH) and the presence of supratentorial anomalies, namely partial agenesis of the corpus callosum (pACC) and heterotopia (HT).

Results Growth in ventricular volume per week and change in shape parameter per week were higher at 6 weeks after surgery in fetuses with OSB compared with controls (median, 2500.94 (interquartile range (IQR), 1689.70–3580.80) mm^3 /week vs 708.21 (IQR) 474.50-925.00) mm³/week; P < 0.001 and (IQR, 0.047-0.112) mm/week vs 0.022 (IQR, 0.009-0.042) mm/week; P = 0.046, respectively). Ventricular volume growth increased 6 weeks after surgery in cases with pACC (P < 0.001) and those with persistent HH (P = 0.002). During that time period, the change in unmyelinated white-matter shape parameter

Correspondence to: Dr N. Mufti, 1st Floor Charles Bell House, 43-45 Foley Street, London W1W 7TS, UK (e-mail: n.mufti@ucl.ac.uk) #Collaborators are listed at end of article.

Accepted: 1 May 2023

per week was decreased in OSB fetuses compared with controls (0.056 (IOR, 0.044-0.092) mm/week vs 0.159 (IQR, 0.100-0.247) mm/week; P = 0.002), particularly in cases with persistent HH (P = 0.011), MS (P = 0.015), HT (P = 0.022), HT with corpus callosum anomaly (P = 0.017) and persistent HH with corpus callosum anomaly (P = 0.007). At 6 weeks postoperatively, despite OSB fetuses having a lower rate of change in curvedness compared with controls $(0.061 \text{ (IQR, } 0.040-0.093) \text{ mm}^{-1}/\text{week} \text{ vs } 0.094)$ $(IQR, 0.070-0.146) \, mm^{-1}/week; \, P < 0.001), \, revers$ ing the trend seen at 1 week after surgery (0.144 $(IQR, 0.099-0.236) \, mm^{-1} / week \, vs \, 0.072 \, (IQR, \, vs)$ 0.059-0.081) mm⁻¹/week; P < 0.001), gyrification, as determined using SI, appeared to be increased in OSB fetuses overall compared with controls. This observation was more prominent in fetuses with pACC and those with severe ventriculomegaly (P-value range, < 0.001 to 0.006).

Conclusions Following fetal OSB repair, volume, shape and curvedness of ventricles and unmyelinated white matter differed significantly compared with those of normal fetuses. Morphological brain changes after fetal surgery were not limited to effects on the circulation of cerebrospinal fluid. These observations may have implications for postnatal neurocognitive outcome. © 2023 The Authors. Ultrasound in Obstetrics & Gynecology published by John Wiley & Sons Ltd on behalf of International Society of Ultrasound in Obstetrics and Gynecology.

INTRODUCTION

Open spina bifida (OSB) is one of the most common congenital malformations of the central nervous system (CNS)¹⁻⁴. It is characterized by failure of the neural tube to close, leading to leakage of cerebrospinal fluid (CSF) which, in turn, results in hydrostatic pressure loss, causing Chiari-II malformation stigmata⁵⁻⁸. This includes caudal displacement of hindbrain structures, which is believed to contribute to obstructive hydrocephalus^{2,5,7,8}. Because of mechanical stretching of the brain parenchyma, hydrocephalus can predispose to supratentorial anomalies, such as corpus callosum hypoplasia or partial dysgenesis^{8–18}. It can also cause disruption in cortical organization, leading to heterotopia and altered gyrification^{5,8,16}. In children with OSB who undergo postnatal closure, increased gyrification measured on magnetic resonance imaging (MRI) has tended to be associated negatively with intelligence quotient and fine motor outcome^{2,10}.

The Management of Myelomeningocele Study (MOMS) provided Level-I evidence that fetal OSB closure reduces the need for ventriculoperitoneal shunt by 40% and the extent of hindbrain herniation by 30%, by 12 months of age^{4,14,19}. The improved outcome may be related to reversal of Chiari-II malformation and halting of the progression of hydrocephalus^{2,14}. Given

this evidence, fetal surgery is now offered to suitable fetal candidates $^{20-23}$.

Fetal MRI is an essential part of the presurgical work-up for appropriate candidate selection and plays an important role in guiding parental counseling and postnatal management^{6,20}. MRI complements prenatal sonography and provides superior contrast resolution^{24,25}. Despite technical developments in MRI, in terms of rapid-pulse sequences and advances in coil design, it is still limited by fetal motion artifacts¹⁵. In this study we used novel post-processing techniques, including super-resolution reconstruction (SRR), which can reduce fetal motion effects^{2,8,10,14,26-30}. We hypothesized that this may improve quantitative cerebral assessment to aid our understanding of the impact of fetal OSB closure on brain development, which could be useful in ascertaining its outcome. We studied fetuses before, and approximately 1 and 6 weeks after, fetal OSB surgery using an automated SRR technique to reconstruct the fetal brain, from which we quantified cerebral, cerebellar and ventricular volumes and surface areas, and evaluated longitudinal cortical gyrification using surface curvature markers^{2,28}.

METHODS

Ethics

This was a prospective multicenter case-control study of women undergoing fetal surgery for OSB at two NHS England specialist commissioned fetal surgery centers (FSCs) at University College London Hospital (UCLH) and Universitair Ziekenhuis (UZ) Leuven³¹. All MRI data were analyzed under the study entitled 'Guided instrumentation for fetal therapy and surgery (GIFT-Surg): fetal MRI to improve prenatal diagnosis and therapy for fetal abnormality', which was approved by Hampstead Research Ethics Committee (15/LO/1488) and the Ethics Committee for Clinical Research at UZ Leuven (\$60814). The women provided written informed consent to participate in fetal MRI research. All images from the referring units were transferred to the FSC at UCLH via the Image Exchange Portal (Sectra Ltd, Linköping, Sweden). All images were then transferred with UCLH Caldicott Guardian approval to collaborators for analysis at partner academic institutions, University College London and King's College London, via the secure GIFT-Cloud platform³², which ensures anonymization through eXtensible Neuroimaging Archive Toolkit (XNAT) technology. XNAT is an open-source imaging software that aids imaging-based research by facilitating the management, importing, archiving, processing and secure distribution of imaging data³².

Dataset and fetal imaging

Fifty women with fetal OSB were recruited for fetal surgery, in accordance with MOMS trial eligibility criteria^{4,22}. MRI evaluation was performed at three timepoints for each patient: before fetal surgery (usually

4690705, 2023, 5, Downloaded from https://obgyn.onlienbbrary.wiley.com/doi/10.1002/uog.26244 by University College London UCL Library Services, Wiley Online Library on [07/1/12023]. See the Terms and Conditions (https://onlinelibrary.wiley.com/doi/10.1002/uog.26244 by University College London UCL Library Services, Wiley Online Library on [07/1/12023]. See the Terms and Conditions (https://onlinelibrary.wiley.com/enras-and-conditions) on Wiley Online Library for rules of use; OA articles are governed by the applicable Creative Commons Licensia

before 24 weeks) and at approximately 1 and 6 weeks after surgery. The MRI scans at the first and second timepoints were performed in the FSC at UCLH or UZ Leuven. The MRI scan at the third timepoint was performed at either UCLH or the patient's regional fetal medicine unit (FMU) referral center, depending on their distance from, and ability to travel to, the FSC. Information about MRI acquisition and scan time was sourced from all imaging units. Four patients were excluded as they did not undergo a MRI scan 6 weeks postoperatively (two owing to preterm birth, one because MRI was not performed in the regional FMU referral center and the patient was unable to travel to the FSC and one owing to claustrophobia). For the remaining 46 patients, we reconstructed the fetal brain from the MRI scan at each timepoint. A further

16 patients were excluded owing to failed reconstructions with substantial artifact/blur at one or more timepoints. An additional patient was excluded because they declined surgery and segmentation was of poor quality despite successful reconstruction. Therefore, observations of 29 patients with scans at three or more timepoints were included (Figure 1). These were compared with 12 retrospectively recruited gestational-age-matched control fetuses that had no CNS abnormalities and were assessed for other congenital or placental anomalies (including lymphangioma and placenta accreta spectrum disorder), at each corresponding timepoint (a total of 36 control measurements). We assumed a linear trajectory of growth and a cross-sectional representation of normal gyrification using our controls, based on previous postmortem

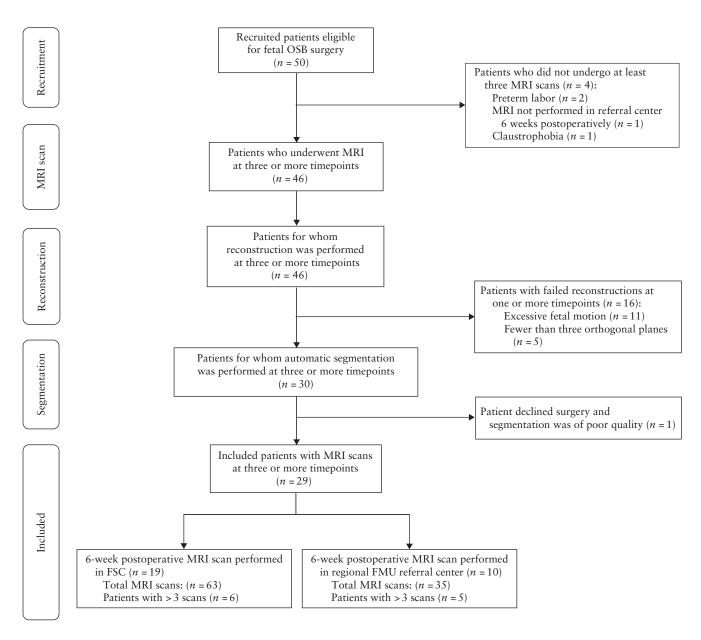

Figure 1 Flowchart summarizing recruitment of patients eligible for fetal open spina bifida (OSB) surgery, and acquisition, reconstruction and segmentation of magnetic resonance imaging (MRI) scans at three timepoints (approximately 1 week before, 1 week after and 6 weeks after surgery). If patient had more than three scans, highest-quality reconstruction was used for each of three timepoints. FMU, fetal medicine unit; FSC, fetal surgery center.

histological evidence and *in-vivo* MRI studies of fetal brain development^{33–36}. In the absence of data with higher temporal resolution, we considered that assuming a linear change in sulcation was appropriate.

MRI data were acquired on a 1.5-Tesla system in FSCs at UCLH (MAGENTOM Avanto; Siemens Healthineers, Erlangen, Germany), UZ Leuven (MAGENTOM Aera; Siemens Healthineers) and in regional FMU referral centers, without maternal or fetal sedation and in the normal specific absorption rate operating mode. Two small body coils were placed adjacent to each other on the maternal abdomen, with the mother in the supine or left lateral decubitus position. In the FSCs, the protocol consisted of T2-weighted fast acquisition spin-echo sequences, typically half-Fourier acquisition single-shot turbo spin echo (HASTE), performed on the fetal brain in multiple orientations with at least one stack in each of the axial, coronal and sagittal planes. In the FMU referral centers, the protocol for fetal brain imaging consisted of either T2-weighted HASTE, single-shot fast-spin echo or turbo-spin echo in three orthogonal planes. MRI parameters for the above sequences are displayed in Table S1. Other sequences performed in all centers included echoplanar imaging, T1-weighted imaging and diffusion-weighted imaging. The total acquisition time for all scans was a maximum of 60 min.

Automated super-resolution reconstruction

A recently proposed automated SRR-MRI algorithm²⁸ was used to reconstruct an isotropic three-dimensional (3D) fetal brain volume for each scan using at least three orthogonal T2-weighted two-dimensional (2D) MRI stacks in axial, coronal and sagittal orientations. The fetal brain was automatically localized and segmented in each 2D stack, followed by algorithmic motion correction and volumetric reconstruction steps. Iterative 3D reconstructions were estimated from motion-corrected slices using outlier-robust SRR methods to account for image artifacts and potential misalignments as part of the motion-correction step. All images were reconstructed to an isotropic resolution of 0.8 mm. The obtained 3D reconstruction was aligned automatically to a spatiotemporal atlas in order to be presented in standard radiological anatomical orientation³⁷. The quality of segmentations and reconstructions using this method had been previously assessed systematically by two expert pediatric radiologists, which showed that each step of this pipeline outperformed other state-of-the-art methods²⁸. We excluded patients owing to failed reconstructions at one or more timepoints (Figure 1). Reasons for failed reconstruction included excessive fetal motion artifacts in original stacks and/or between the stacks (n = 11) or brain imaging not performed in three orthogonal planes at the third timepoint using the recommended acquisition protocol $(n=5)^{38,39}$. Figure 2 shows an example of the quality of the original data for an OSB case included in the final dataset.

Automatic segmentation

Automatic segmentation of the unmyelinated white matter, ventricles and cerebellum was computed using deep-learning-based methods^{40–42}. This provided good-quality initial segmentation, which was subsequently corrected manually by a trained obstetrician (N.M.) and corrected as necessary thereafter by a consultant board-certified pediatric neuroradiologist (M.A.) using ITK-SnapTM (http://www.itksnap.org; version 3.20, 2014). After manual correction, meshes were generated as illustrated in Videoclip S143. Manual refinement was necessary given the complexity and range of intracranial abnormalities observed in OSB, such as the direct apposition of the cortex to the skull, and the inability to differentiate between structures if compressed in a small posterior fossa owing to the Chiari-II malformation. Unmyelinated white matter was defined as the brain parenchyma underneath the cortical plate and above the basal ganglia, which includes the intermediate zone, cortical subplate and ventricular zone. The ventricles were defined as the lateral, third and fourth ventricles, cerebral aqueduct, cavum septi pellucidi and cavum vergae. It was simpler to include the cavum septi pellucidi and vergae in ventricular parcellations, as we and others have observed several cases of OSB in which these structures were absent^{2,44}.

Volumetric, shape and curvature-based analysis

Using our generated meshes, a stratified analysis of cerebral and ventricular volume, followed by a global shape

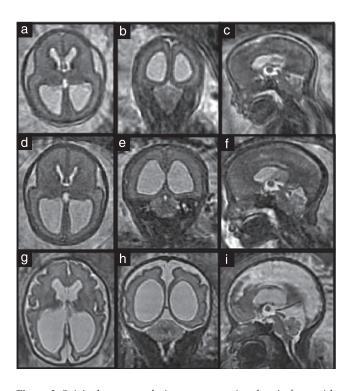

Figure 2 Original super-resolution reconstruction data in fetus with open spina bifida, obtained before fetal surgery (23 + 3 weeks' gestation) (a-c), approximately 1 week after fetal surgery (26 + 3 weeks) (d-f), and approximately 6 weeks after fetal surgery (31 + 6 weeks) (g-i), in axial (a,d,g), coronal (b,e,h) and sagittal (c,f,i) planes.

analysis (shape parameter) and a local surface-based shape analysis (joint spectral matching), was carried out before and approximately 1 and 6 weeks after fetal surgery². The longitudinal calculations between these timepoints were described as: (1) the immediate time period after fetal surgery (the difference between intrasubject meshes at 1 week after fetal surgery and before fetal surgery); (2) long-term time period post surgery (the difference between intrasubject meshes at 6 weeks and 1 week after fetal surgery); and (3) the global time period (the difference between the long-term and immediate time periods). Furthermore, we assessed these parameters according to lesion type (myeloschisis (MS) or myelomeningocele), postoperative persistence of hindbrain herniation and the presence of additional supratentorial anomalies, such as corpus callosum dysgenesis and heterotopia, identified on preoperative MRI and confirmed on postoperative MRI. Fetal MRI adds considerably to the evaluation of an anomalous corpus callosum²⁶, showing that this structure can be visualized after 20 weeks' gestation. However, in order to reduce the subjectivity of corpus callosum assessment, all pre- and postoperative MRI assessments were performed and/or reported by highly experienced neuroradiologists (K.P.B., M.A.). These MRI acquisitions were performed and/or supervised by an expert MRI physicist (M.S.) in accordance with International Society of Ultrasound in Obstetrics and Gynecology fetal MRI guidelines, whereby images for the fetal brain were acquired in multiple orientations with at least one stack in axial, coronal and sagittal planes³⁹.

The volume (mm³) was calculated as the sum of all voxels in each segmentation multiplied by the voxel dimension of the reconstructed volume. Surface area (mm²) was calculated as the sum of all triangular areas that composed each mesh. The global shape parameter (mm) was defined as volume/surface area.

As the fetal brain undergoes significant change in cortical gyrification with advancing gestation, we aimed to

quantify this by using a surface-based spectral-matching technique⁴⁵ to find the intrasubject longitudinal surface correspondences of the unmyelinated white matter in the immediate and long-term time periods. Such correspondences serve as longitudinal measurements of change in cortical folding, provide information about the mechanical properties of the underlying tissue and may be particularly useful in inferring changes during a period of growth and development in which the fetal brain is vulnerable⁴⁵. Joint spectral matching was therefore used to find the correspondence for the intrasubject cortical structures at these time periods⁴⁵. A dual-layered graph was produced in which the layers correspond to the cortical unmyelinated white-matter surface in the immediate and long-term time periods. The correspondence links from the initial intrasubject matching connected both layers and produced a set of shared eigenmode meshes with which we could compute parametric differences on highly folded cortical surfaces 45,46 (Figure S1).

After mapping the two meshes in the immediate and long-term time period using joint spectral matching, we computed the change in parameters at the vertex of each triangulated surface mesh to explore longitudinal gyrification^{45,47}. This was represented by mathematical markers of the curvature of the surface, namely curvedness (mm⁻¹), which expresses the degree of deviation of cortical shapes from a flat plane (the extent to which a surface is curved), and the shape index (SI), which defines the convexity or concavity of the surface and can automatically locate gyral nodes and sulcal pits^{48,49}. Curvedness and SI are therefore mathematical references to the cortical morphology of the unmyelinated white-matter surface and act as surrogate measures of cortical folding²⁷. This concept is illustrated by the example SI meshes in Figure 3, in which positive values depicted in blue represent gyri (convex structures) and negative values in yellow represent sulci (concave structures). In order to ascertain quantitatively how different areas of the brain developed

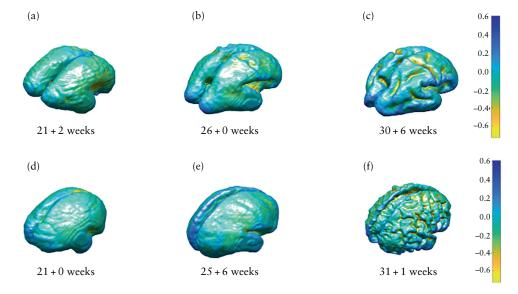

Figure 3 Mesh display (with accompanying color scale) of shape index for unmyelinated white matter in fetus with open spina bifida (d-f), compared with age-matched control (a-c), assessed before fetal surgery (a,d), approximately 1 week after fetal surgery (b,e) and approximately 6 weeks after fetal surgery (c,f).

in the context of fetal surgery, we separated the cortical surface into frontal, temporal, occipital and parietal lobes, and further subdivided them into the right and left cerebral hemispheres. This was done by registering a normative spatiotemporal fetal brain MRI atlas template for the corresponding gestational age onto our unmyelinated white-matter segmentations using non-rigid registration³⁷. Anatomical labels from the atlas were restructured manually to represent the four brain lobes in the two hemispheres².

Statistical analysis

Statistical analysis was performed using MATLAB (Mathworks Inc., Natick, MA, USA). When the Anderson–Darling test confirmed non-normal distribution of data, the Kruskal–Wallis H-test with correction for multiple comparisons was performed to compare differences in median values between groups. To account for any differences in gestational age, we compared the paired weekly rate of change in each parameter between the OSB and control fetuses at our three predefined timepoints; statistical significance was set at P < 0.05.

RESULTS

Demographics and cohort description

Twenty-nine fetuses with OSB underwent MRI before $(\text{mean} \pm \text{SD}, 23 + 3 \pm 1 + 1 \text{ (range, } 21 + 0 \text{ to } 25 + 6)$ weeks), approximately 1 week after (mean \pm SD, $25+6\pm 0+5$ (range, 24+1 to 26+2) weeks) and approximately 6 weeks after (mean \pm SD, $31 + 6 \pm 1 + 0$ (range, 29 + 2 to 34 + 4) weeks) fetal surgery (Table S2). The results at each timepoint were compared with measurements from 12 corresponding age-matched controls, whose mean \pm SD gestational age was $23+1\pm1+2$ (range, 21+2 to 25+3) weeks at the first timepoint, $28 + 6 \pm 1 + 3$ (range, 26 + 0 to 30 + 1) weeks at the second timepoint and $32+6\pm1+5$ (range, 30+4 to 36 + 2) weeks at the third timepoint. There was no difference in gestational age between controls and OSB fetuses at baseline. However, there was a significant difference in gestational age between OSB fetuses and their corresponding controls at the MRI scans performed approximately 1 and 6 weeks after surgery (Table S2). The control fetuses had normal CNS findings on ultrasound, underwent MRI for non-CNS indications (Appendix S1) and had normal CNS findings on MRI.

Twenty-two (76%) patients had myelomeningocele and seven (24%) had MS. The lesion level started no higher than L1 and was no lower than S1 with hindbrain herniation present. The corpus callosum was abnormal in six (21%) cases, with a hypoplastic or dysplastic appearance. In 10 (34%) cases, there was partial agenesis of the corpus callosum (pACC) along its rostral–caudal axis, with the rostrum and/or splenium affected. This is in line with several postnatal studies in which the majority (57.1–95.9%) of children with OSB had varying

degrees of corpus callosum anomaly^{16,50–52}. It is also in accordance with recent prenatal ultrasound and MRI studies that found that an abnormal corpus callosum was common (50.4–71.7%) in fetuses with isolated OSB that were referred for fetal surgery^{5,53}. In all cases in our cohort, the mesencephalic aqueduct was found to be patent before and after surgery. There was periventricular nodular heterotopia in seven (24%) cases, bilateral talipes in seven (24%) and absent or partial cavum septi pellucidi in eight (28%). There were four (14%) cases of mild (10–12 mm), eight (28%) of moderate (13–15 mm) and seventeen (59%) of severe (> 15 mm) ventriculomegaly measured at baseline MRI using the atrial diameter on the coronal ventricular plane^{54–57}.

Volume and shape parameter

There was no difference in cerebellar volume growth per week and shape parameter change per week between OSB fetuses and controls during the three time periods. OSB cerebella appeared to follow a similar trajectory of shape-parameter change to that of controls after surgery (Figure S2).

By contrast, the increase in ventricular volume per week, and thus the weekly rate of increase in intraventricular CSF, was significantly higher in OSB patients after surgery compared with controls in the immediate (median, 4326.67 (interquartile range (IQR), 2375.50-5965.90) mm³/week vs 681.02 (IQR, 359.60-753.30) mm³/week; P < 0.001), long-term (median, 2315.18) $(IQR, 1586.70-3006.00) \text{ mm}^3/\text{week } vs 580.05 (IQR,$ 211.40-1528.60) mm³/week; P = 0.026) and global (median, 2500.94 (IQR, 1689.70–3580.80) mm³/week vs 708.21 (IQR, 474.50–925.00) mm³/week; P < 0.001) time periods (Figure 4). Similarly, the change in ventricular shape parameter per week was significantly higher in OSB patients after surgery compared with controls in the immediate (median, 0.152 (IQR, 0.053-0.219) mm/week vs 0.012 (IQR, 0.006–0.022) mm/week; P < 0.001) and global (median, 0.075 (IQR, 0.047-0.112) mm/week vs 0.022 (IQR, 0.009-0.042) mm/week; P = 0.046) time periods (Figure 4).

Ventricular volume growth per week after surgery in OSB patients with pACC was significantly higher than that in controls in the long-term (median, 2759.98 (IQR, 2195.37-4999.88) mm³/week; P = 0.049) and global (median, 3177.91 (IQR, 2534.65-5341.50) mm³/week; P < 0.001) time periods, more so than OSB patients without pACC (Figure 5). Likewise, ventricular volume growth per week after surgery in OSB patients with persistent postoperative hindbrain herniation was significantly higher than that in controls in the immediate (median, 5421.10 (IQR, 3584.78–8188.76) mm³/week; P < 0.001), long-term (median, 4260.84 (IQR, 2195.37-8058.02) mm³/week; P = 0.011) and global (median, 5017.11 (IQR, 2718.55–7548.02) mm³/week; P = 0.002) time periods, more so than OSB patients without persistent hindbrain herniation postoperatively (Figure 5).

4690705, 2023, 5, Downloaded from https://obgyn.onlinelibrary.wiley.com/doi/10.1002/uog.26244 by Universit College London UCL Library Services, Wiley Online Library on [07/11/2023]. See the Terms and Conditions (https://onlinelibrary.wiley.

nditions) on Wiley Online Library for rules of use; OA articles are governed by the applicable Creative Commons Licenses

Change in unmyelinated white-matter shape parameter per week was lower in OSB fetuses compared with controls in the long-term time period after surgery (median, 0.056 (IQR, 0.044-0.092) mm/week vs 0.159 (IQR, 0.100-0.247) mm/week; P = 0.002) (Figure 6). Furthermore, compared with controls, the change in unmyelinated white-matter shape parameter per week was lower in the long-term time period in OSB fetuses with persistent hindbrain herniation (median, 0.052) (IQR, 0.017-0.113) mm/week; P = 0.011), those with 12 000 P < 0.00110000 8000 P = 0.026

MS (median, 0.049 (IQR, 0.032–0.084) mm/week; P = 0.015), those with heterotopia (median, 0.053) 0.019-0.073) mm/week; P = 0.022), with heterotopia and corpus callosum abnormality (median, 0.056 (IQR, 0.041-0.087) mm/week; P = 0.017) and those with persistent hindbrain herniation and corpus callosum abnormality (median, 0.015-0.053) mm/week; P = 0.007). (IQR, Additionally, OSB fetuses with persistent hindbrain herniation and corpus callosum abnormality had a

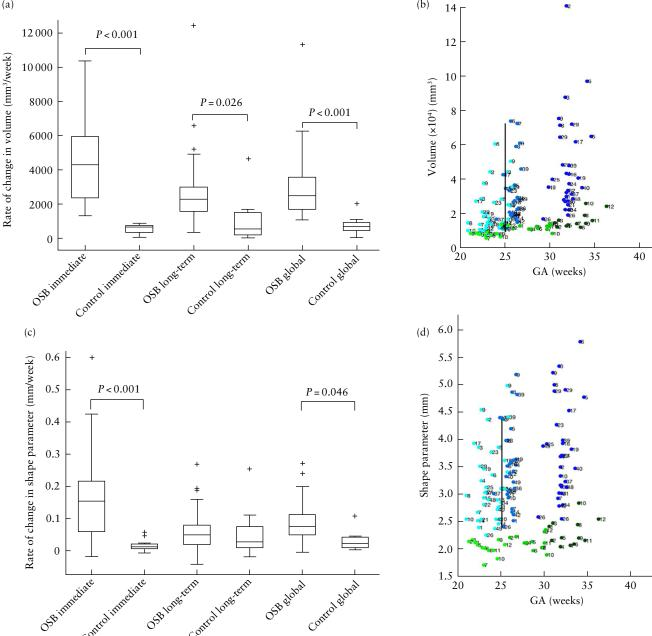

Figure 4 (a,c) Box-and-whiskers plots displaying rate of change in volume (a) and shape parameter (c) of ventricles in fetuses after open spina bifida (OSB) surgery compared with gestational age (GA)-matched controls during immediate time period (difference between 1 week after fetal surgery and before fetal surgery), long-term time period (difference between 6 weeks and 1 week after fetal surgery) and global time period (difference between long-term and immediate time periods). Boxes with internal lines are median and interquartile range (IQR), whiskers are range and crosses are data points lying outside 1.5 × IQR. Only significant comparisons within time periods are indicated. (b,d) Scatterplots displaying volume (b) and shape parameter (d) of ventricles before (Timepoint 1 (T1)), 1 week after (Timepoint 2 (T2)) and 6 weeks after (Timepoint 3 (T3)) fetal surgery, in fetuses with OSB (•, T1; •, T2; •, T3) and GA-matched controls (•, T1; •, T2; •, T3). Average GA at surgery indicated by black vertical line.

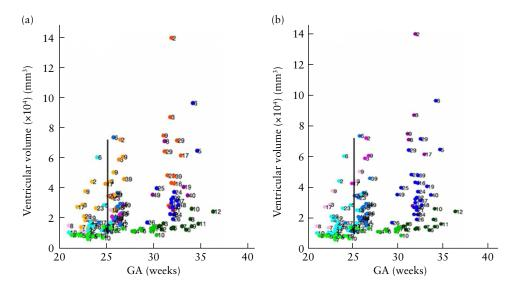

Figure 5 Scatterplots displaying ventricular volume before (Timepoint 1 (T1)), 1 week after (Timepoint 2 (T2)) and 6 weeks after (Timepoint 3 (T3)) fetal surgery, in fetuses with open spina bifida (OSB) and additional central nervous system (CNS) anomaly, OSB fetuses without additional CNS anomaly (•, T1; •, T2; •, T3) and gestational age (GA)-matched controls (•, T1; •, T2; •, T3). Additional CNS anomalies were: (a) partial agenesis of corpus callosum (•, T1; •, T2; •, T3) or abnormal corpus callosum (•, T1; •, T2; •, T3), and (b) persistent hindbrain herniation (•, T1; •, T2; •, T3). Average GA at surgery indicated by black vertical line.

lower change in shape parameter per week compared with controls in the global time period (median, 0.040 (IQR, 0.029–0.085) mm/week vs 0.100 (IQR, 0.085–0.140) mm/week; P = 0.047).

Curvedness and shape index

The change in curvedness per week in OSB fetuses, compared with controls, was increased in the immediate time period (median, 0.144 (IQR, 0.099-0.236) mm⁻¹/week vs 0.072 (IQR, 0.059-0.081) mm⁻¹/week; P < 0.001) and decreased thereafter in the long-term time period (median, 0.061 (IQR, 0.040-0.093) mm⁻¹/week vs0.094 (IQR, 0.070-0.146) mm⁻¹/week; P < 0.001) (Figure 7). The change in curvedness per week in the immediate time period was increased, compared with controls, in OSB fetuses with pACC (median, 0.182 (IQR, 0.140-0.249) mm⁻¹/week; P = 0.006) and OSB fetuses with severe ventriculomegaly (median, 0.175 (IQR, 0.115-0.257) mm⁻¹/week; P < 0.001), more so than in OSB fetuses without these additional anomalies (Figure 8). Compared with controls, the change in curvedness per week in the long-term time period was decreased in OSB fetuses with pACC (median, 0.057 $(IQR, 0.037-0.078) \text{ mm}^{-1}/\text{week}; P = 0.004)$ and those with severe ventriculomegaly (median, 0.054 (IQR, 0.037-0.078) mm⁻¹/week; P < 0.001).

Despite a notable reduction in the rate of change in curvedness 6 weeks after surgery compared with the immediate time period in OSB fetuses, OSB fetuses with pACC and those with severe ventriculomegaly, the SI mesh illustrations nonetheless show a resulting increase in the gyrification pattern compared with controls after fetal surgery (Figure 9). Furthermore, this finding was found to be maintained when unmyelinated white matter was separated into the frontal, parietal, temporal and occipital

lobes and divided into the right and left hemispheres in OSB fetuses, those with pACC and those with severe ventriculomegaly (Tables S3–S5).

DISCUSSION

Principal findings

In this study, we applied advanced post-processing MRI technology to analyze longitudinal cerebral development in the context of fetal OSB surgery. We found that, at 6 weeks after fetal surgery, the rate of ventricular growth, rate of change in ventricular and white-matter shape parameters and rate of change in mathematical markers of gyrification differed significantly from those of control fetuses without OSB, and that these differences were particularly marked in those OSB cases with additional brain anomalies.

Interpretation

We observed that ventriculomegaly does not reduce in the 6-week period after fetal surgery. This is consistent with the results of other studies in which progressive ventricular widening was shown at 1 and 6 weeks after fetal surgery 56,58. The physiology of fetal CSF hydrodynamics in the prenatal setting has not been well investigated, but we postulate that there may be impaired CSF absorption following fetal surgery due to the lag in maturation of absorption pathways to accommodate the increased CSF load after OSB closure 2,59. Furthermore, we demonstrated that ventriculomegaly is higher 6 weeks after fetal surgery in OSB cases with pACC or persistent hindbrain herniation. This is in line with other studies that have shown an association between severe ventriculomegaly and corpus callosum anomalies, and that the persistence of hindbrain

4690705, 2023, 5, Downloaded from https://obgyn.onlinelibrary.wiley.com/doi/10.1002/uog.26244 by Universit College London UCL Library Services, Wiley Online Library on [07/11/2023]. See the Terms and Conditions (https://onlinelibrary.wiley.

ns) on Wiley Online Library for rules of use; OA articles are governed by the applicable Creative Commons Licens

herniation after fetal surgery independently predicts the need for hydrocephalus treatment postnatally^{5,53,58,60}.

Furthermore, our study shows that change in unmyelinated white-matter shape parameter per week was reduced 6 weeks after fetal surgery. This observation was maintained in OSB fetuses with MS, those with persistent hindbrain herniation after surgery and those with additional abnormalities, such as heterotopia, heterotopia with corpus callosum anomaly and persistent hindbrain herniation with corpus callosum anomaly. Reduction in the rate of change of the shape parameter could be due to the increase in surface area that occurs when the cortical surface folds compactly owing to cortical thinning associated with hydrocephalus, whereby atypical cortical gyri are formed by unfolding of the intrasulcal cortex onto the brain surface (Figure \$3)^{49,59}. Hydrocephalus is particularly apparent in cases of OSB with persistent hindbrain herniation after fetal surgery, in which there is continual downward displacement of the cerebellum. Furthermore, CSF circulation is vital for neuronal migration,

which can be disturbed by the mechanical forces from ventricular expansion⁶¹. This might explain the reduction in unmyelinated white-matter shape parameter change per week seen in our OSB cohort with supratentorial anomalies^{5,10,15,62}.

Finally, we found an overall increase in gyrification in the 6-week period after fetal surgery, particularly in OSB cases with pACC and those with severe ventriculomegaly, compared with control fetuses. This was despite a reduced curvedness per week in the long-term time period compared with the increased rate in the immediate time period after fetal OSB surgery, which may be due to the effects of fetal closure. These cortical surface changes may be multifactorial. Atypical cortical organization may be related to the effects of hydrocephalus causing gradual destruction of white matter and reduced neuronal migration ^{9,10}. Alternatively, or additionally, atypical cortical organization in OSB may be due to a primary maladaptive process that disrupts neuroembryogenesis and initiates a cascade of intracranial events, such as

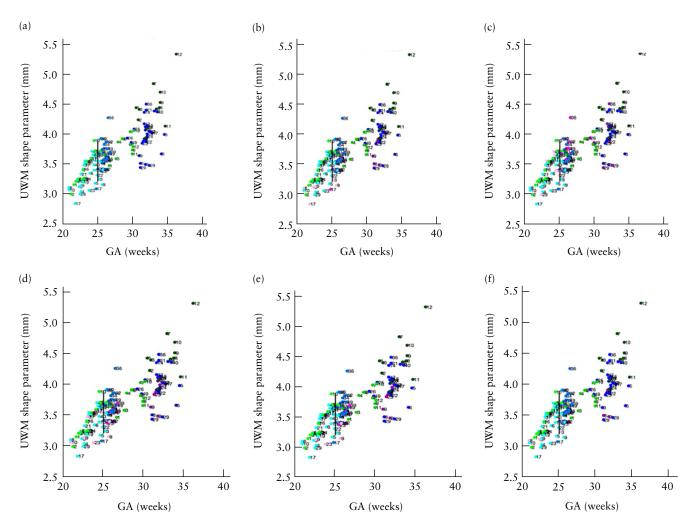

Figure 6 Scatterplots displaying unmyelinated white matter (UWM) shape parameter, before (Timepoint 1 (T1)), 1 week after (Timepoint 2 (T2)) and 6 weeks after (Timepoint 3 (T3)) fetal surgery, in fetuses with open spina bifida (OSB) and specific lesion type/additional central nervous system (CNS) anomaly (*, T1; *, T2; *, T3), OSB fetuses without additional CNS anomaly (*, T1; *, T2; *, T3) and gestational age (GA)-matched controls (*, T1; *, T2; *, T3). Specific lesion type/additional CNS anomalies were: (b) persistent hindbrain herniation, (c) myeloschisis, (d) heterotopia, (e) heterotopia and corpus callosum anomaly and (f) persistent hindbrain herniation and corpus callosum anomaly. Average GA at surgery indicated by black vertical line.

corpus callosum dysgenesis, heterotopia and polymicrogyria^{5,8–13,15,16,53,60,61,63–65}. This would explain our observation that OSB fetuses with severe ventriculomegaly

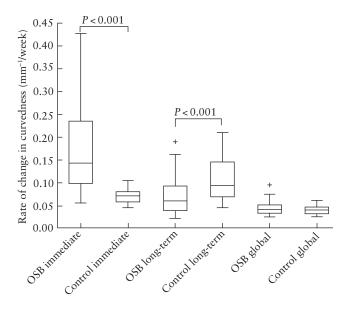

Figure 7 Box-and-whiskers plot displaying rate of change in curvedness of unmyelinated white matter in fetuses after open spina bifida (OSB) surgery compared with gestational age-matched controls during immediate, long-term and global time periods. Boxes with internal lines are median and interquartile range (IQR), whiskers are range and crosses are data points lying outside 1.5 × IQR. Only significant comparisons within time periods are indicated.

and those with pACC exhibited an increase in gyrification. These findings are in keeping with previous quantitative MRI studies that identified abnormal patterns of cortical thickening, thinning and gyrification in individuals who had undergone postnatal OSB closure compared with controls^{8–10}. Regions that were thicker and more gyrified tended to be associated with poorer cognitive and motor function^{8–10}. Improved understanding of the trajectories of brain development following prenatal OSB surgery and their associations when combined with additional supratentorial abnormalities may have functional impact on postnatal outcome, which could improve candidate selection in the future. It could also be an important tool for planning targeted treatment postnatally. Focused rehabilitation in early infancy is prudent, as it is a critical period of brain growth, maturation and intellectual development, during which intervention could optimize cognitive and motor function 14,29 .

Further research

Studies comparing our findings with those in fetuses with OSB that are eligible for fetal surgery but for which the parents opted for postnatal closure would provide a better understanding of the effects of fetal surgery on cortical development. White-matter and cellular damage due to hydrocephalus depends on the duration and rate of ventricular enlargement^{59,62}. Fetal surgery may diminish this process, although further comparative studies are required to confirm this. However, our experience is that

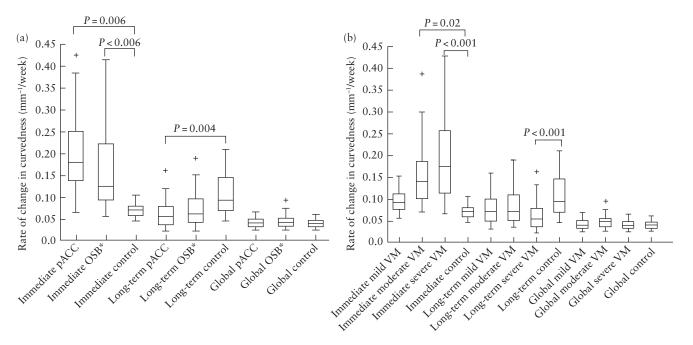

Figure 8 Box-and-whiskers plots displaying rate of change in curvedness of unmyelinated white matter after open spina bifida (OSB) surgery in fetuses with and those without partial agenesis of corpus callosum (pACC) (a) and fetuses with ventriculomegaly (VM) of varying severity (b), compared with gestational age-matched controls during immediate time period (difference between 1 week after fetal surgery and before fetal surgery), long-term time period (difference between 6 weeks and 1 week after fetal surgery) and global time period (difference between long-term and immediate time periods). Boxes with internal lines are median and interquartile range (IQR), whiskers are range and crosses are data points lying outside $1.5 \times IQR$. Only significant comparisons with controls within time periods are indicated. *OSB fetuses without pACC.

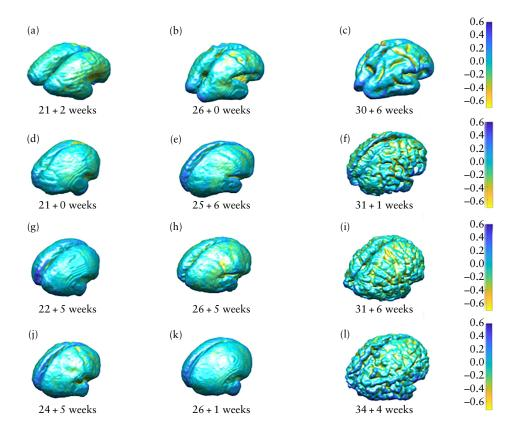

Figure 9 Mesh display (with accompanying color scale) of shape index for unmyelinated white matter in fetus with open spina bifida (OSB) (d-f), fetus with OSB and partial agenesis of corpus callosum (g-i), fetus with OSB and severe ventriculomegaly (j-l) and gestational age-matched control (a-c), assessed before fetal surgery (a,d,g,j), approximately 1 week after fetal surgery (b,e,h,k) and approximately 6 weeks after fetal surgery (c,f,i,l).

couples whose fetus is eligible for fetal surgery tend to proceed with this option, and only a small proportion choose postnatal closure. This makes it challenging to recruit sufficient numbers for a matched control group of OSB fetuses that have not undergone fetal surgery. Furthermore, postnatal follow-up studies involving detailed motor, urological, neurocognitive and behavioral testing would clarify the clinical consequences of the white-matter changes we observed.

Strengths and limitations

A strength of our study is its application of state-of-the-art MRI technology to explore longitudinal cerebral development in the context of fetal OSB surgery. Previous studies have assessed changes in brain morphology, such as gyrification, in children and adolescents who had postnatal OSB surgery ^{9,10}, but we have adapted these techniques to evaluate morphological changes specifically in the fetal brain, in the context of fetal surgery. Furthermore, we analyzed developmental differences according to the presence of additional supratentorial anomalies and features of the lesion itself. We also studied fetal longitudinal intracranial development after OSB surgery, which captures the maturation of cortical gyrification that is dependent on gestational age and is best seen on MRI at 30–32 weeks⁶⁶.

The main limitation of our study is that the control group consisted of fetuses with various non-CNS

anomalies. We also used three control groups comprising different fetuses to enable comparison with OSB cases at three gestational timepoints. This was owing to the challenging nature of obtaining a group of controls with longitudinal data. Although our data were acquired prospectively from multiple centers, another limitation of this study is the different MRI acquisition protocols used at the regional FMU referral centers compared to the FSCs, which share a common protocol. This may have affected the overall number of successful MRI reconstructions, as successful reconstruction depends on the quality of the original MRI data.

Conclusions

In fetuses undergoing surgery for OSB, advanced MRI reconstruction techniques indicated longitudinal differences in volume and shape of the cerebellum, ventricles and unmyelinated white matter, as well as aberrant cortical folding, compared to control fetuses without OSB. These parameters differed according to the presence of supratentorial anomalies, type of lesion and persistence of hindbrain herniation after surgery. Our study offers a new perspective on the implications of fetal OSB surgery, in that there are changes in brain development, in terms of white-matter maturation and gyrification, that accompany the improved CSF dynamics following fetal repair.

COLLABORATORS

GIFT-Surg Imaging Working Group

David Atkinson, Centre for Medical Imaging, University College London, London, UK

- Foteini Emmanouella Bredaki, Women's Health Division, University College London Hospital, London, UK
- Luc De Catte, Department of Obstetrics and Gynaecology, University Hospitals Katholieke Universiteit (KU) Leuven, Leuven, Belgium
- Phillippe De Vloo, Department of Neurosurgery, University Hospitals Katholieke Universiteit (KU) Leuven, Leuven, Belgium
- Philippe Demaerel, Department of Radiology, University Hospitals Katholieke Universiteit (KU) Leuven, Leuven, Belgium
- Roland Devlieger, Department of Obstetrics and Gynaecology, University Hospitals Katholieke Universiteit (KU) Leuven, Leuven, Belgium
- Trevor Gaunt, Radiology Department, Great Ormond Street Hospital for Children, London, UK
- Giles S. Kendall, Women's Health Division, University College London Hospital, London, UK; Elizabeth Garrett Anderson Institute for Women's Health, University College London, London, UK
- Sebastien Ourselin, School of Biomedical Engineering and Imaging Sciences (BMEIS), King's College London, London, UK; Medical Physics and Biomedical Engineering, University College London, London, UK
- Kelly Pegoretti Baruteau, Radiology Department, University College London Hospital, London, UK
- Adalina Sacco, Women's Health Division, University College London Hospital, London, UK; Elizabeth Garrett Anderson Institute for Women's Health, University College London, London, UK
- Magdalena Sokolska, Department of Medical Physics and Biomedical Engineering, University College London Hospital, London, UK
- Dominic Thompson, Paediatric Neurosurgery Department, Great Ormond Street Hospital for Children, London, UK
- Tom Vercauteren, School of Biomedical Engineering and Imaging Sciences (BMEIS), King's College London, London, UK; Medical Physics and Biomedical Engineering, University College London, London, UK

ACKNOWLEDGMENTS

This work was supported by the Guided Instrumentation of Fetal Therapy and Surgery (GIFT-Surg) project, funded by the Wellcome Trust (203148/Z/16/Z; 203145Z/16/Z; WT101957) and Engineering and Physical Sciences Research Council (EPSRC) (NS/A000049/1; NS/A000050/1; NS/A000027/1; EP/L016478/1). This grant included external peer review for scientific quality with a patient and public involvement panel. S.O. is the principal investigator on this grant and A.L.D.,

J.D., T.V. and A.M. are coinvestigators. L.F. is funded by the European Union's Horizon 2020 research and innovation program under the Marie Sklodowska-Curie grant agreement (TRABIT, No. 765148). N.M. is funded with support of the Wellcome/EPSRC centre for Interventional and Surgical Sciences (WEISS) (203145Z/16/Z). A.L.D. is supported by the National Institute for Health Research University College London Hospitals Biomedical Research Centre. The funders had no direction in the study design, data collection, data analysis, manuscript preparation or decision to submit for publication.

REFERENCES

- Wille DA, Padden B, Moehrlen U, Latal B, Schauer S, Kottke R, Grehten P, Meuli M. Impact of brain malformations on neurodevelopmental outcome in children with a history of prenatal surgery for open spina bifida. Fetal Diagn Ther 2021; 48: 588-595.
- Mufti N, Aertsen M, Ebner M, Fidon L, Patel P, Rahman MBA, Brackenier Y, Ekart G, Fernandez V, Vercauteren T, Ourselin S, Thomson D, De Catte L, Demaerel P, Deprest J, David AL, Melbourne A. Cortical spectral matching and shape and volume analysis of the fetal brain pre- and post-fetal surgery for spina bifida: a retrospective study. Neuroradiology 2021; 63: 1721–1734.
- Mufti N, Sacco A, Aertsen M, Ushakov F, Ourselin S, Thomson D, Deprest J, Melbourne A, David AL. What brain abnormalities can magnetic resonance imaging detect in foetal and early neonatal spina bifida: a systematic review. Neuroradiology 2022; 64: 233–245.
- Adzick NS, Thom EA, Spong CY, Brock JW 3rd, Burrows PK, Johnson MP, Howell LJ, Farrell JA, Dabrowiak ME, Sutton LN, Gupta N, Tulipan NB, D'Alton ME, Farmer DL; MOMS Investigators. A randomized trial of prenatal versus postnatal repair of myelomeningocele. N Engl J Med 2011; 364: 993–1004.
- Kunpalin Y, Deprest J, Papastefanou I, Bredaki E, Sacco A, Russo F, Richter J, Jansen K, Ourselin S, De Coppi P, David AL, Ushakov F, De Catte L. Incidence and patterns of abnormal corpus callosum in fetuses with isolated spina bifida aperta. Prenat Diagn 2021; 41: 957–964.
- Maurice P, Garel J, Garel C, Dhombres F, Friszer S, Guilbaud L, Maisonneuve E, Ducou Le Pointe H, Blondiaux E, Jouannic JM. New insights in cerebral findings associated with fetal myelomeningocele: a retrospective cohort study in a single tertiary centre. BJOG 2021; 128: 376–383.
- Oliver ER, Heuer GG, Thom EA, Burrows PK, Didier RA, DeBari SE, Martin-Saavedra JS, Moldenhauer JS, Jatres J, Howell LJ, Adzick NS, Coleman BG. Myelomeningocele sac associated with worse lower-extremity neurological sequelae: evidence for prenatal neural stretch injury? *Ultrasound Obstet Gynecol* 2020; 55: 740–746.
- Juranek J, Salman MS. Anomalous development of brain structure and function in spina bifida myelomeningocele. *Dev Disabil Res Rev* 2010; 16: 23–30
- Juranek J, Fletcher JM, Hasan KM, Breier JI, Cirino PT, Pazo-Alvarez P, Diaz JD, Ewing-Cobbs L, Dennis M, Papanicolaou AC. Neocortical reorganization in spina bifida. Neuroimage 2008; 40: 1516–1522.
- Treble A, Juranek J, Stuebing KK, Dennis M, Fletcher JM. Functional significance of atypical cortical organization in spina bifida myelomeningocele: relations of cortical thickness and gyrification with IQ and fine motor dexterity. *Cereb Cortex* 2013; 23: 2357–2369.
- Hasan KM, Eluvathingal TJ, Kramer LA, Ewing-Cobbs L, Dennis M, Fletcher JM. White matter microstructural abnormalities in children with spina bifida myelomeningocele and hydrocephalus: a diffusion tensor tractography study of the association pathways. J Magn Reson Imaging 2008; 27: 700-709.
- Mignone Philpott C, Shannon P, Chitayat D, Ryan G, Raybaud CA, Blaser SI. Diffusion-weighted imaging of the cerebellum in the fetus with Chiari II malformation. AJNR Am J Neuroradiol 2013; 34: 1656–1660.
- Woitek R, Prayer D, Weber M, Amann G, Seidl R, Bettelheim D, Schopf V, Brugger PC, Furtner J, Asenbaum U, Kasprian G. Fetal diffusion tensor quantification of brainstem pathology in Chiari II malformation. *Eur Radiol* 2016; 26: 1274–1283.
- Johnson MP, Gerdes M, Rintoul N, Pasquariello P, Melchionni J, Sutton LN, Adzick NS. Maternal-fetal surgery for myelomeningocele: neurodevelopmental outcomes at 2 years of age. Am J Obstet Gynecol 2006; 194: 1145–1150.
- Nagaraj UD, Peiro JL, Bierbrauer KS, Kline-Fath BM. Evaluation of subependymal gray matter heterotopias on fetal MRI. AJNR Am J Neuroradiol 2016; 37: 720-725.
- Hannay HJ, Dennis M, Kramer L, Blaser S, Fletcher JM. Partial agenesis of the corpus callosum in spina bifida meningomyelocele and potential compensatory mechanisms. J Clin Exp Neuropsychol 2009; 31: 180–194.

- Treble-Barna A, Kulesz PA, Dennis M, Fletcher JM. Covert orienting in three etiologies of congenital hydrocephalus: the effect of midbrain and posterior fossa dysmorphology. J Int Neuropsychol Soc 2014; 20: 268–277.
- Kunpalin Y, Richter J, Mufti N, Bosteels J, Ourselin S, De Coppi P, Thompson D, David AL, Deprest J. Cranial findings detected by second trimester ultrasound in fetuses with myelomeningocele: a systematic review. BJOG 2021; 128: 366–374
- Sutton LN, Adzick NS, Bilaniuk LT, Johnson MP, Crombleholme TM, Flake AW. Improvement in hindbrain herniation demonstrated by serial fetal magnetic resonance imaging following fetal surgery for myelomeningocele. *JAMA* 1999; 282: 1836–1831
- Nagaraj UD, Kline-Fath BM. Imaging of open spinal dysraphisms in the era of prenatal surgery. Pediatr Radiol 2020; 50: 1988–1998.
- Flanders TM, Heuer GG, Madsen PJ, Buch VP, Mackell CM, Alexander EE, Moldenhauer JS, Zarnow DM, Flake AW, Adzick NS. Detailed analysis of hydrocephalus and hindbrain herniation after prenatal and postnatal myelomeningocele closure: report from a single institution. *Neurosurgery* 2020; 86: 637–645.
- Sacco A, Ushakov F, Thompson D, Peebles D, Pandya P, De Coppi P, Wimalasundera R, Attilakos G, David AL, Deprest J. Fetal surgery for open spina bifida. Obstet Gynaecol 2019; 21: 271–282.
- Sacco A, Simpson L, Deprest J, David AL. A study to assess global availability of fetal surgery for myelomeningocele. *Prenat Diagn* 2018; 38: 1020–1027.
- Glenn OA, Barkovich J. Magnetic resonance imaging of the fetal brain and spine: an increasingly important tool in prenatal diagnosis: part 2. AJNR Am J Neuroradiol 2006; 27: 1807–1814.
- Miller JL, Huisman TAGM. Spinal dysraphia, Chiari 2 malformation, unified theory, and advances in fetoscopic repair. Neuroimaging Clin N Am 2019; 29: 357–366.
- Glenn OA, Barkovich AJ. Magnetic resonance imaging of the fetal brain and spine: An increasingly important tool in prenatal diagnosis, part 1. AJNR Am J Neuroradiol 2006; 27: 1604–1611.
- Wright R, Kyriakopoulou V, Ledig C, Rutherford MA, Hajnal JV, Rueckert D, Aljabar P. Automatic quantification of normal cortical folding patterns from fetal brain MRI. Neuroimage 2014; 91: 21–32.
- 28. Ebner M, Wang G, Li W, Aertsen M, Patel PA, Aughwane R, Melbourne A, Doel T, Dymarkowski S, De Coppi P, David AL, Deprest J, Ourselin S, Vercauteren T. An automated framework for localization, segmentation and super-resolution reconstruction of fetal brain MRI. NeuroImage 2020; 206: 116324.
- Wills KE, Holmbeck GN, Dillon K, McLone DG. Intelligence and achievement in children with myelomeningocele. J Pediatr Psychol 1990; 15: 161–176.
- Mufti N, Ebner M, Patel P, Aertsen M, Gaunt T, Humphries PD, Bredaki FE, Hewitt R, Butler C, Sokolska M, Kendall GS, Atkinson D, Vercauteren T, Ourselin S, Pandya PP, Deprest J, Melbourne A, David AL. Super-resolution reconstruction MRI application in fetal neck masses and congenital high airway obstruction syndrome. OTO Open 2021; 5: 2473974X211055372.
- Garbuzanova N, Stocks B, Ali A, Marley F, Steele K. Transforming treatment of spina bifida with pioneering open fetal surgery. Specialised Medicine 2021; 5: 11–15.
- Doel T, Shakir DI, Pratt R, Aertsen M, Moggridge J, Bellon E, David AL, Deprest J, Vercauteren T, Ourselin S. GIFT-Cloud: A data sharing and collaboration platform for medical imaging research. Comput Methods Programs Biomed 2017; 139: 181–190.
- Andescavage NN, du Plessis A, McCarter R, Serag A, Evangelou I, Vezina G, Robertson R, Limperopoulos C. Complex trajectories of brain development in the healthy human fetus. Cereb Cortex 2017; 27: 5274–5283.
- Xu F, Ge X, Shi Y, Zhang Z, Tang Y, Lin X, Teng G, Zang F, Gao N, Liu H, Toga AW, Liu S. Morphometric development of the human fetal cerebellum during the early second trimester. *Neuroimage* 2020; 207: 116372.
- Dubois J, Benders M, Borradori-Tolsa C, Cachia A, Lazeyras F, Ha-Vinh Leuchter R, Sizonenko SV, Warfield SK, Mangin JF, Huppi PS. Primary cortical folding in the human newborn: an early marker of later functional development. *Brain* 2008; 131: 2028–2041.
- Chi JG, Dooling EC, Gilles FH. Gyral development of the human brain. Ann Neurol 1977; 1: 86–93.
- 37. Gholipour A, Rollins CK, Velasco-Annis C, Ouaalam A, Akhondi-Asl A, Afacan O, Ortinau CM, Clancy S, Limperopoulos C, Yang E, Estroff JA, Warfield SK. A normative spatiotemporal MRI atlas of the fetal brain for automatic segmentation and analysis of early brain growth. Sci Rep 2017; 7: 476.
- 38. Prayer D, Malinger G, Brugger PC, Cassady C, De Catte L, De Keersmaecker B, Fernandes GL, Glanc P, Goncalves LF, Gruber GM, Laifer-Narin S, Lee W, Millischer AE, Molho M, Neelavalli J, Platt L, Pugash D, Ramaekers P, Salomon LJ, Sanz M, Timor-Tritsch IE, Tutschek B, Twickler D, Weber M, Ximenes R, Raine-Fenning N. ISUOG Practice Guidelines: performance of fetal magnetic resonance imaging. Ultrasound Obstet Gynecol 2017; 49: 671–680.
- Prayer D, Malinger G, De Catte L, De Keersmaecker B, Goncalves LF, Kasprian G, Laifer-Narin S, Lee W, Millischer AE, Platt L, Prayer F, Pugash D, Salomon LJ, Sanz Cortes M, Stuhr F, Timor-Tritsch IE, Tutschek B, Twickler D, Raine-Fenning N; ISUOG Clinical Standards Committee. ISUOG Practice Guidelines (updated): performance of fetal magnetic resonance imaging. *Ultrasound Obstet Gynecol* 2023; 61: 278–287.
- 40. Fidon L, Aertsen M, Emam D, Mufti N, Guffens F, Deprest T, Demaerel P, David AL, Melbourne A, Ourselin S, Deprest J, Vercauteren T. Label-set loss functions for partial supervision: application to fetal brain 3D MRI parcellation. Medical Image

- Computing and Computer Assisted Intervention (MICCAI) 2021: 24th International Conference, Strasbourg, France, September 27–October 1, 2021. Proceedings, Part II 24, pp. 647–657.
- Fidon L, Viola E, Mufti N, David AL, Melbourne A, Demaerel P, Ourselin S, Vercauteren T, Deprest J, Aertsen M. A spatio-temporal atlas of the developing fetal brain with spina bifida aperta. Open Res Eur 2022; 1: 123.
- Fidon L, Aertsen M, Kofler F, Bink A, David AL, Deprest T, Emam D, Guffen F, Jakab A, Kasprian G, Kienast P, Melbourne A, Menze B, Mufti N, Pogledic I, Prayer D, Stuempflen M, VanElslander E, Ourselin S, Deprest J, Vercautern T. A Dempster–Shafter approach to trustworthy AI with application to fetal brain MRI segmentation. Computer Science 2022. DOI: 10.48550/arXiv.2204.02779.
- Yushkevich PA, Piven J, Hazlett HC, Smith RG, Ho S, Gee JC, Gerig G. User-guided 3D active contour segmentation of anatomical structures: significantly improved efficiency and reliability. *Neuroimage* 2006; 31: 1116–1128.
- Barkovich AJ, Norman D. Absence of the septum pellucidum: a useful sign in the diagnosis of congenital brain malformations. AJR Am J Roentgenol 1989; 152: 353–360.
- Orasanu E, Melbourne A, Cardoso MJ, Lomabert H, Kendall GS, Robertson NJ, Marlow N, Ourselin S. Cortical folding of the preterm brain: a longitudinal analysis of extremely preterm born neonates using spectral matching. *Brain Behav* 2016; 6: e00488.
- Lomabert H, Sporring J, Siddiqi K. Diffeomorphic spectral matching of cortical surafaces. *Inf Process Med Imaging* 2013; 23: 376–389.
- Shakeri M, Lombaert H, Datta AN, Oser N, Létourneau-Guillon L, Lapointe LV, Martin F, Malfait D, Tucholka A, Lippé S, Kadoury S; Alzheimer's Disease Neuroimaging Initiative. Statistical shape analysis of subcortical structures using spectral matching. Comput Med Imaging Graph 2016; 52: 58–71.
- Calignano F, Vezzetti E. A morphological methodology for three-dimensional human face soft-tissue landmarks extraction: a preliminary study. *Aesthetic Plast Surg* 2011; 35: 289–302.
- Hu HH, Chen HY, Hung CI, Guo WY, Wu YT. Shape and curvedness analysis of brain morphology using human fetal magnetic resonance images in utero. *Brain Struct Funct* 2013; 218: 1451–1462.
- Kawamura T, Nishio S, Morioka T, Fukui K. Callosal anomalies in patients with spinal dysraphism: correlation of clinical and neuroimaging features with hemispheric abnormalities. Neurol Res 2002; 24: 463–467.
- 51. Fletcher JM, Copeland K, Frederick JA, Blaser SE, Kramer LA, Northrup H, Hannay HJ, Brandt ME, Francis DJ, Villarreal G, Drake JM, Laurent JP, Townsend I, Inwood S, Boudousquie A, Dennis M. Spinal lesion level in spina bifida: a source of neural and cognitive heterogeneity. *J Neurosurg* 2005; 102: 268–279.
- Miller E, Widjaja E, Blaser S, Dennis M, Raybaud C. The old and the new: supratentorial MR findings in Chiari II malformation. Childs Nerv Syst 2008; 24: 563-575
- 53. Trigo L, Eixarch E, Bottura I, Dalaqua M, Barbosa AA Jr, De Catte L, Demaerel P, Dymarkowski S, Deprest J, Lapa DA, Aertsen M, Gratacos E. Prevalence of supratentorial anomalies assessed by fetal magnetic resonance in fetuses with open spina bifida. *Ultrasound Obstet Gynecol* 2022; 59: 804–812.
- Pisapia JM, Sinha S, Zarnow DM, Johnson MP, Heuer GG. Fetal ventriculomegaly: Diagnosis, treatment, and future directions. *Childs Nerv Syst* 2017; 33: 1113–1123.
- Griffiths PD, Reeves MJ, Morris JE, Mason G, Russell SA, Paley MN, Whitby EH. A
 prospective study of fetuses with isolated ventriculomegaly investigated by antenatal
 sonography and in utero MR imaging. AJNR Am J Neuroradiol 2010; 31: 106–111.
- 56. Aertsen M, Verduyckt J, De Keyzer F, Vercauteren T, Van Calenbergh F, De Catte L, Dymarkowski S, Demaerel P, Deprest J. Reliability of MR imaging-based posterior fossa and brain stem measurements in open spinal dysraphism in the era of fetal surgery. AJNR Am J Neuroradiol 2019; 40: 191–198.
- Garel C. Fetal cerebral biometry: normal parenchymal findings and ventricular size. Eur Radiol 2005; 15: 809–813.
- 58. Zarutskie A, Guimaraes C, Yepez M, Torres P, Shetty A, Sangi-Haghpeykar H, Lee W, Espinoza J, Shamshirsaz AA, Nassr A, Belfort MA, Whitehead WE, Sanz Cortes M. Prenatal brain imaging for predicting need for postnatal hydrocephalus treatment in fetuses that had neural tube defect repair in utero. Ultrasound Obstet Gynecol 2019; 53: 324–334.
- Del Bigio MR. Cellular damage and prevention in childhood hydrocephalus. Brain Pathology 2004; 14: 317–324.
- Sanz Cortes M, Corroenne R, Sangi-Haghpeykar H, Orman G, Shetty A, Castillo J, Castillo H, Johnson RM, Shamshirsaz A, Belfort MA, Whitehead W, Meoded A. Association between ambulatory skills in spina bifida infants and corpus callosum white matter diffusion tensor imaging analysis. *Ultrasound Obstet Gynecol* 2022; 60: 657–665.
- McLone DG, Dias MS. The Chiari II malformation: cause and impact. Childs Nerv Syst 2003; 19: 540–550.
- Del Bigio MR. Neuropathology and structural changes in hydrocephalus. Dev Disabil Res Rev 2010; 16: 16–22.
- 63. Bradley KA, Juranek J, Romanowska-Pawliczek A, Hannay HJ, Cirino PT, Dennis M, Kramer LA, Fletcher JM. Plasticity of Interhemispheric temporal lobe white matter pathways due to early disruption of corpus callosum development in spina bifida. Brain Connect 2016; 6: 238–248.
- Shrot S, Soares BP, Whitehead MT. Cerebral diffusivity changes in fetuses with Chiari II malformation. Fetal Diagn Ther 2019; 45: 268–274.
- Hetts SW, Sherr EH, Chao S, Gobuty S, Barkovich AJ. Anomalies of the corpus callosum: an MR analysis of the phenotypic spectrum of associated malformations. AJR Am J Roentgenol 2006; 187: 1343–1348.
- Jokhi RP, Whitby EH. Magnetic resonance imaging of the fetus. Dev Med Child Neurol 2011; 53: 18–28.

SUPPORTING INFORMATION ON THE INTERNET

The following supporting information may be found in the online version of this article:

Table S1 Parametric comparisons for sequences used in super-resolution reconstruction of magnetic resonance images of fetal brain in fetal surgery centers and regional fetal medicine unit referral centers

Table S2 Gestational age of cases and controls at time of magnetic resonance imaging

Table S3 Change in curvedness per week of whole brain and lobes in both hemispheres in fetuses with open spina bifida and gestational age-matched controls

Table S4 Change in curvedness per week of whole brain and lobes in both hemispheres in fetuses with open spina bifida and partial agenesis of corpus callosum

Table S5 Change in curvedness per week of whole brain and lobes in both hemispheres in fetuses with open spina bifida and severe ventriculomegaly

Figure S1 First five spectral modes of unmyelinated white matter in fetus at three timepoints: before fetal surgery (top row), approximately 1 week after fetal surgery (middle row) and approximately 6 weeks after fetal surgery (bottom row). Colors represent spatial values of first five eigenmodes. Each eigenmode typically encodes the dominant spatial frequencies across the cohort, moving from low spatial frequencies (mainly primary sulci) to high spatial frequencies (tertiary sulci and finer). Eigenmodes are normalized so have a magnitude of 1; most negative values are blue and most positive values are red. Although eigenmode meshes are significantly different in three-dimensional space, with respect to different levels of folding and variation in shape, surface area and volume, they have similar representations in the spectral domain. This makes the two surfaces comparable so it is easier to map a good qualitative correspondence between them, allowing measurement of longitudinal changes that take place in this region.

Figure S2 Scatter plots displaying volume (a), surface area (b) and shape parameter (c) of cerebellum in fetuses with open spina bifida (OSB) before, at 1 week after and at 6 weeks after surgery, compared to age-matched controls.

Figure S3 Mesh display (with accompanying color scale) of shape index for unmyelinated white matter in control fetus (first row) compared to fetus with myeloschisis (MS) (second row), fetus with open spina bifida (OSB) and persistent postoperative hindbrain herniation (HH) (third row), fetus with OSB and heterotopia (HT) (fourth row), fetus with OSB, HT and corpus callosum (CC) abnormality (fifth row) and fetus with OSB, persistent postoperative HH and CC abnormality (sixth row), assessed before fetal surgery (a), approximately 1 week after fetal surgery (b) and approximately 6 weeks after fetal surgery (c).

Appendix S1 Indications for fetal magnetic resonance imaging in controls

