Koya Kutty Shahedah (Orcid ID: 0000-0003-2015-4691) Magrinelli Francesca (Orcid ID: 0000-0003-4706-6245) Bhatia Kailash P (Orcid ID: 0000-0001-8185-286X)

Abnormal DaTs can in GM1-gangliosidosis type III manifesting with dystonia-parkinsonism

Shahedah Koya Kutty, MD, MRCP,^{1,2} Francesca Magrinelli, MD, PhD,² Anna Vera Milner, MD,² Kailash P. Bhatia, MD, DM, FRCP²

Department of Medicine, Faculty of Medicine, International Islamic University Malaysia (IIUM), Kuantan, Pahang, Malaysia

Department of Clinical and Movement Neurosciences, UCL Queen Square Institute of Neurology, University College London, London, United Kingdom

Corresponding author:

Prof. Kailash Bhatia

Department of Clinical and Movement Neurosciences, UCL Queen Square Institute of Neurology University College London, Queen Square, London WC1N 3BG, United Kingdom E-mail: k.bhatia@ucl.ac.uk

Word count:

Abstract: N/A Text: 957 words References: 13 Figure: 1

Running title: Abnormal DaTscan in GM1-gangliosidos is

Keywords: β-galactosidase; DaTscan; GLB1; lysosomal storage disorder; nigrostriatal degeneration.

This article has been accepted for publication and undergone full peer review but has not been through the copyediting, typesetting, pagination and proofreading process which may lead to differences between this version and the Version of Record. Please cite this article as doi: 10.1002/mdc3.13512

GM1-gangliosidos is is a rare lysosomal storage disorder caused by biallelic *GLB1* variants leading to β -galactosidase deficiency.^{1,2} Level of residual enzymatic activity at least partly explains its phenotypic heterogeneity, including variability in age at symptom onset, clinical severity, and progression rate.^{1,3} Three phenotypes are described, including infantile-onset (type I) and late infantile/juvenile-onset (type II) forms, which are lethal in early childhood, and late-onset form (type III), which manifests between late childhood and the third decade.^{1,2} GM1-gangliosidos is type III, whose milder phenotype usually permits survival into adulthood,² manifests as a complex syndrome featuring skeletal dysplasia, corneal opacities, progressive generalized dystonia with prominent oromandibular and bulbar involvement, akinetic-rigid parkinsonism, and cognitive decline in later stages.¹

Despite neuropathology demonstrates selective deposition of glycosphingolipids (i.e., the substrate of β -galactosidase) in the basal ganglia leading to prominent striatal neuronal loss,^{4,5} *in vivo* evidence suggesting nigrostriatal degeneration is extremely scant.⁶

We report abnormal presynaptic dopaminergic imaging and long-term follow-up of a case of GM1gangliosidosis type III whose genotype and biochemical analysis were previously reported.⁷

Case report

A 32-year- old White British female was born prematurely at 32 gestational weeks. She had normal perinatal and neurodevelopmental history. She started experiencing running difficulty at age 5, followed by gait difficulty with unsteadiness and progressive dysarthria. One year later, she was noticed to take longer to swallow food and started experiencing painful spasms of her left lower limb. At age 10, she developed mild kyphoscoliosis and rapidly progressive visual impairment, with detection of corneal opacities on ophthalmological assessment. She subsequently developed progressive generalized dystonia with prominent oromandibular involvement and intermittent facial grimacing, which evolved into akinetic-rigid parkinsonism. Her speech progressively deteriorated, and she became anarthric by age 16. She was PEG-fed since age 20. At age 20, her verbal IQ was 90, and her performance IQ was 92 (WAIS test). Her past medical history was otherwise unremarkable. The patient's unrelated parents, one older sister and one half-brother were in good health. On examination (age 32), she was anarthric and could effectively communicate using a tablet. Pursuit and saccades were unremarkable. She had generalized dystonia, with blepharospasm, facial grimacing, tongue involvement, left torticollis, hand deformities with cubital deviation of her fingers, and bilateral foot inversion. There was severe generalized bradykinesia. Tendon reflexes were brisk throughout. There were no cerebellar signs. Brain and spine MRI showed mild global cerebral white matter atrophy, faint bilateral putaminal clefts (Figure 1A), mild cervicothoracic scoliosis, and abnormal cervical vertebral body morphology with irregularity

of the endplates and intervertebral discs. DaTscan showed reduced tracer uptake in both striata (putamen>striatum; Figure 1B). Single-gene testing and segregation analysis (Figure 1C) revealed the patient was compound heterozygote for а paternally inherited pathogenic variant NM 000404.4(*GLB1*):c.245C>T p.(Thr82Met) and maternally inherited pathogenic variant NM 000404.4(GLB1):c.335A>C p.(His112Pro). Biochemical analyses detected very low βgalactosidase activity in leukocytes of 5.0nmol/hr/mg protein (range in GM1 homozygotes: 0.78-8.0)⁷ and galactose-containing oligosaccharides in urine. She received baclofen 25mg three times daily, gabapentin 300mg three times daily, and botulinum toxin injections with benefit, whereas miglustat and levodopa were not tolerated due to intractable diarrhoea and sinus tachycardia, respectively.

Discussion

GLB1 encodes β -galactosidase, a lysosomal hydrolase which cleaves the terminal β -galactose from ganglioside substrates and other glycoconjugates.⁸ This enzyme plays a critical role in the catabolism of GM1 ganglioside and the recycling of its subunits to the lysosomal salvage pathway.⁹ Genetically determined deficiency of β -galactosidase causes toxic accumulation of its substrates (including β -linked galactose-containing glycolipids GM1 ganglioside, GA1 ganglioside, and other glycoconjugates) in lysosomes. This ultimately accounts for disruption of the autophagy lysosomal pathway and neuronal damage, which has increasingly been recognized as a pathophysiological mechanism underlying Parkinson's disease and other neurodegenerative disorders.^{8,9} Against this background, substrate reduction therapy with the N-alkylated sugar miglustat, which inhibits the enzyme glucosylceramide synthase and ultimately glycosphingolipid biosynthesis, has been proposed for the treatment of GM1 gangliosidis based on proven efficacy in reducing disease progression in other lysosomal storage disorders (i.e., Gaucher disease type 1, Niemann-Pick disease type C) as well as in reducing GM1 ganglioside in the central nervous system of a mouse model of GM1 gangliosidosis and patients' cultured skin fibroblasts.¹

Previous studies explored the prevalence of akinetic-rigid parkinsonism in GM1-gangliosidos is type III, with the most methodologically robust one revealing a prevalence of 48%.^{10,11} Among brain MRI findings described in GM-gangliosidos is type III, reduced SWI signal due to iron deposition in the substantia nigra and T2 hyperintensity of the posterior putamen are consistent with involvement of the nigrostriatal pathway, the latter being also observed in our case.^{11,12} MRI spectroscopy in one case of GM1-gangliosidos is type III detected increased myoinositol in the striatum but not in white matter, suggesting selective gliosis in this cerebral region.¹¹ In keeping with this observation, autopsy cases of GM1-gangliosidos is type III revealed selective intracytoplasmic neuronal GM1 ganglioside storage, neuronal loss, and gliosis in the striatum, which reflects a higher turnover of GM1 ganglioside in this

area.^{4,5} Given neuronal structures prominently affected in GM1-gangliosidosis type III, it is not surprising that presynaptic dopaminergic imaging is abnormal in this disorder. However, only one previous case reported reduced ¹²³I-Ioflupane radiotracer uptake in the basal ganglia.⁶ Our case confirmed a presynaptic pattern of dopaminergic dysfunction in GM1-gangliosidosis type III, thus providing *in vivo* evidence suggestive of nigrostriatal degeneration. We suggest that this disease should be included in the differential diagnosis of young-onset dystonia-parkinsonism with abnormal DaTscan, with implications for dopaminergic treatment. Finally, our observation also opens to the potential use of deep brain stimulation (DBS) in GM1-gangliosidosis type III. This was explored in two cases treated with sequential and simultaneous stimulation of the globus pallidus internus and subthalamic nucleus (STN) by Baizabal-Carvallo et al.¹³ The authors reported preliminary evidence favoring benefits of DBS-STN on akinetic-rigid dystonia associated with GM1-gangliosidosis type III, with 35% improvement of akinesia documented in one case.¹³

Author roles

1. Research project: A. Conception, B. Organization, C. Execution.

2. Data Analysis: A. Design, B. Execution, C. Review and Critique.

3. Manuscript Preparation: A. Writing of the first draft, B. Review and Critique. SKK: 1A, 1B, 1C, 2B, 3A

FM: 1A, 1B, 1C, 2B, 3A AVM: 1C, 2C, 3B KPB: 1C, 2C, 3B

Disclosures

Funding Sources and Conflict of Interest: The authors declare that there are no funding sources or conflicts of interest relevant to this work.

Financial Disclosures for the previous 12 months: Francesca Magrinelli is supported by the Edmond J. Safra Foundation through the Michael J. Fox Foundation Edmond J. Safra Fellowship in Movement Disorders. Kailash P. Bhatia has received grant support from Welcome/MRC, NIHR, Parkinson's UK and EU Horizon 2020. He receives royalties from publication of the Oxford Specialist Handbook Parkinson's Disease and Other Movement Disorders (Oxford University Press, 2008), of Marsden's

Book of Movement Disorders (Oxford University Press, 2012), and of Case Studies in Movement Disorders–Common and uncommon presentations (Cambridge University Press, 2017). He has received honoraria/personal compensation for participating as consultant/scientific board member from Ipsen, Allergan, Merz and honoraria for speaking at meetings and from Allergan, Ipsen, Merz, Sun Pharma, Teva, UCB Pharmaceuticals and from the American Academy of Neurology and the International Parkinson's Disease and Movement Disorders Society. Shahedah Koya Kutty and Anna Vera Milner have no disclosures to declare.

Ethical Compliance Statement

We confirm that we have read the Journal's position on issues involved in ethical publication and affirm that this work is consistent with those guidelines. The authors confirm that the approval of an institutional review board was not required for this work. The authors confirm that informed consent from the patient was obtained.

References

- Nicoli ER, Annunziata I, d'Azzo A, Platt FM, Tifft CJ, Stepien KM. GM1 Gangliosidosis-A Mini-Review. Front Genet 2021;12:734878.
- Regier DS, Tifft CJ, Rothermel CE. GLB1-Related Disorders. In: Adam MP, Ardinger HH, Pagon RA, et al., eds. GeneReviews((R)). Seattle (WA)1993.
- Magrinelli F, Balint B, Bhatia KP. Challenges in Clinicogenetic Correlations: One Gene Many Phenotypes. Mov Disord Clin Pract 2021;8(3):299-310.
- Suzuki K. Neuropathology of late onset gangliosidoses. A review. Dev Neurosci 1991;13(4-5):205-210.
- Yoshida K, Ikeda S, Kawaguchi K, Yanagisawa N. Adult GM1 gangliosidosis: immunohistochemical and ultrastructural findings in an autopsy case. Neurology 1994;44(12):2376-2382.
- Marangi A, Tagliapietra M, Vicenzi V, Pasquin I, Salviati A. Teaching NeuroImages: Brain MRI and DaT-SPECT imaging in adult GM1 gangliosidosis. Neurology 2018;91(2):e187-e188.
- Hofer D, Paul K, Fantur K, et al. Phenotype determining alleles in GM1 gangliosidosis patients bearing novel GLB1 mutations. Clin Genet 2010;78(3):236-246.

- Accepted Article
- 8. Caciotti A, Garman SC, Rivera-Colon Y, et al. GM1 gangliosidosis and Morquio B disease: an update on genetic alterations and clinical findings. Biochim Biophys Acta 2011;1812(7):782-790.
- Sandhoff K, Harzer K. Gangliosides and gangliosidoses: principles of molecular and metabolic pathogenesis. J Neurosci 2013;33(25):10195-10208.
- 10. Muthane U, Chickabasaviah Y, Kaneski C, et al. Clinical features of adult GM1 gangliosidosis: report of three Indian patients and review of 40 cases. Mov Disord 2004;19(11):1334-1341.
- Roze E, Paschke E, Lopez N, et al. Dystonia and parkinsonism in GM1 type 3 gangliosidosis. Mov Disord 2005;20(10):1366-1369.
- Lehericy S, Roze E, Goizet C, Mochel F. MRI of neurodegeneration with brain iron accumulation. Curr Opin Neurol 2020;33(4):462-473.
- Baizabal-Carvallo JF, Roze E, Aya-Kombo M, et al. Combined pallidal and subthalamic nucleus deep brain stimulation in secondary dystonia-parkinsonism. Parkinsonism Relat Disord 2013;19(5):566-568.

Figure legend

Figure 1. (A) Brain MRI (age 19) showing mild global cerebral white matter volume loss and faint bilateral putaminal clefts on T2-weighted sequence. (B) DaTscan (age 27) showing asymmetrically reduced tracer uptake in both striata (putamen>caudate; right>left) consistent with nigrostriatal degeneration. (C) Left side. Family tree of the reported case. An arrow identifies the proband, "?" identifies healthy family members whose genotype was unknown. Half-filled symbols represent heterozygous carriers of the mutant alleles herein reported, with dark grey indicating the variant NM 000404.4(*GLB1*):c.245C>T p.(Thr82Met) and green indicating the variant NM 000404.4(GLB1):c.335A>C p.(His112Pro). Right side. Segregation analysis confirming that the two GLB1 variants were in trans configuration in the proband. DNA regions of interest were amplified bidirectionally using the following primer sets $(5' \rightarrow 3')$: for GLB1 variant c.245C>T, Fgtggacctggcttagcaatg and R-ccctcccagaacatcacact, with an amplicon size of 472 base pairs; for GLB1 variant c.335A>C, F-tccccacgcttctttcttct and R-agctcacacacacacgtag, with an amplicon size of 258 base pairs. Chromatograms were analyzed using the Sequencher software package. Legend: HET = heterozygote; HOM = homozygote; wt = wild type.

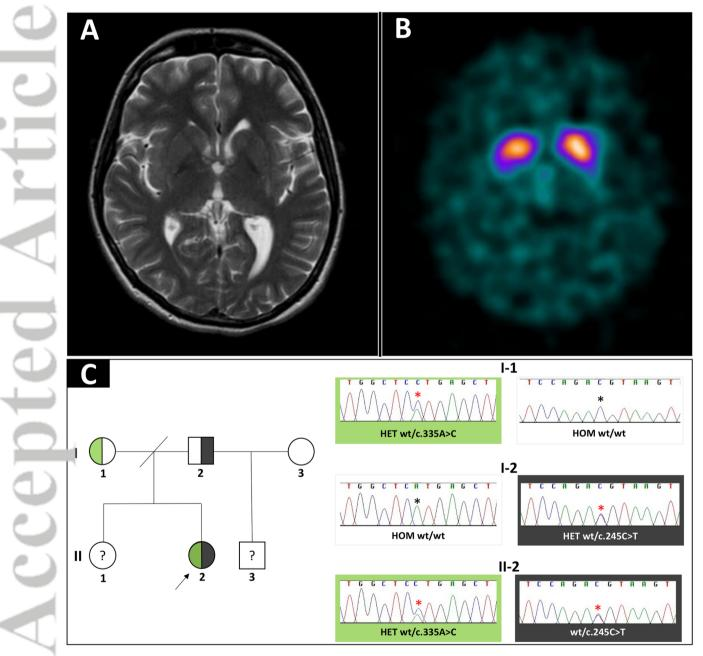

MDC3_13512_GM1_Revised Figure 1.tif