1 Title: Classification criteria for Vogt-Koyanagi-Harada Disease

2 Suggested running title: Vogt-Koyanagi-Harada disease criteria

3 **Authors:** The Standardization of Uveitis Nomenclature (SUN) Working Group<sup>1</sup>

4 Writing committee: Douglas A. Jabs, MD, MBA<sup>2,3</sup>; Alastair K. Denniston, PhD, MRCP,

5 FRCOphth<sup>4</sup>; Andrew Dick, MBBS, MD, FRCP, FRCS, FRCOphth<sup>5-7</sup>; James P. Dunn, MD<sup>8</sup>;

6 Michal Kramer, MD<sup>9</sup>; Peter McCluskey, MD<sup>10</sup>; Neal Oden, PhD<sup>11</sup>; Annabelle A. Okada, MD,

7 DMSc<sup>12</sup>; Alan G. Palestine, MD<sup>13</sup>; Russell W. Read, MD, PhD<sup>14</sup>; Jennifer E. Thorne, MD,

8 PhD<sup>2,3</sup>; Brett E. Trusko, PhD, MBA<sup>15</sup>

Affiliations: <sup>1</sup>Members of the SUN Working Group are listed online at ajo.com. From <sup>2</sup>the
Department of Epidemiology, the Johns Hopkins University Bloomberg School of Public Health,
and <sup>3</sup>the Wilmer Eye Institute, the Department of Ophthalmology, the Johns Hopkins University
School of Medicine, Baltimore, MD, USA; <sup>4</sup>the Academic Unit of Ophthalmology, University of
Birmingham, Birmingham, UK; <sup>5</sup>the Academic Unit of Ophthalmology, Bristol Medical School,
University of Bristol, Bristol, UK; <sup>6</sup>the National Institute for Health Research Biomedical research
Centre at Moorfields Eye Hospital, London, UK; <sup>7</sup>University College London Institute of

16 Ophthalmology, London UK; <sup>8</sup>Retina Division, Wills Eye Hospital, Department of

17 Ophthalmology, Thomas Jefferson University School of Medicine; <sup>9</sup>the Department of

18 Ophthalmology, Rabin Medical Center, Sackler School of Medicine, Tel Aviv University, Tel

19 Aviv, Israel; <sup>10</sup>the Save Sight Institute, the Department of Ophthalmology, University of Sydney

20 School of Medicine, Sydney, NSW, Australia; <sup>10</sup>the Emmes Company, LLC, Rockville, MD, USA;

<sup>12</sup>the Department of Ophthalmology, Kyorin University School of Medicine, Tokyo, Japan; <sup>13</sup>the

22 Department of Ophthalmology, University of Colorado School of Medicine, Aurora, Co, USA;

<sup>14</sup>the Department of Ophthalmology and Visual Sciences, University of Alabama at Birmingham,

Birmingham, AL, USA; <sup>15</sup>the Department of Medicine, Texas A&M University, College Station,

25 TX, USA.

27 April 2021

- Corresponding author: Douglas A. Jabs, MD, MBA, Department of Epidemiology, the Johns
   Hopkins University Bloomberg School of Public Health, 615 North Wolfe Street, Baltimore, MD
- 28 21205 Phone: 410-955-1254 Email: <u>djabs@jhmi.edu</u>.
- **Grant support:** Supported by grant R01 EY026593 from the National Eye Institute, the
- 30 National Institutes of Health, Bethesda, MD, USA; the David Brown Fund, New York, NY, USA;
- 31 the Jillian M. And Lawrence A. Neubauer Foundation, New York, NY, USA; and the New York
- 32 Eye and Ear Foundation, New York, NY, USA.
- 33 **Conflict of Interest:** Douglas A. Jabs: none; Alastair K. Denniston: none; Andrew Dick:
- 34 consultant: AbbVie, Alimera, Apitope, Astellas, Gyroscope, Janssen, Roche; JP Dunn: none;
- Michal Kramer: none; Neal Oden: none; Peter McCluskey: none; Annabelle Okada: consultant:
- 36 AbbVie Japan, Astellas Pharma Japan, Bayer AG, Daiichi Sankyo; lecture fees: Alcon Pharm
- 37 Japan, Mitsubishi Tanabe Pharma, Novartis Pharma Japan, Santen Pharmaceutical
- 38 Corporation, Senju Pharmaceutical Corporation; grant support from Alcon Pharma Japan, Bayer
- 39 Yakuhin, Mitsubishi Tanabe Pharma; Alan G. Palestine: none; Russell Read: none; royalties:
- 40 UpToDate; Jennifer E. Thorne: Dr. Thorne engaged in part of this research as a consultant and
- 41 was compensated for the consulting service; Brett E. Trusko: none.
- 42 **Word count**: abstract 250; précis 68; text 1746; tables 4; figures 3.

#### 43 ABSTRACT

44 **Purpose:** To determine classification criteria for Vogt-Koyanagi-Harada (VKH) disease

45 **Design:** Machine learning of cases with pars planitis and 5 other panuveitides.

46 **Methods:** Cases of panuveitides were collected in an informatics-designed preliminary

47 database, and a final database was constructed of cases achieving supermajority agreement on

the diagnosis, using formal consensus techniques. Cases were split into a learning set and a

49 validation set. Machine learning using multinomial logistic regression was used on the learning

50 set to determine a parsimonious set of criteria that minimized the misclassification rate among

51 the panuveitides. The resulting criteria were evaluated on the validation set.

52 Results: Nine hundred sixteen cases of panuveitides, including 156 cases of early-stage VKH

and 103 cases of late-stage VKH, were evaluated. Overall accuracy for panuveitides was

54 96.3% in the learning set (95% confidence interval [CI] 94.8, 97.5) and 94.0% in the validation

set (95% CI 89.0, 96.8). Key criteria for early-stage VKH included: 1) exudative retinal

56 detachment with characteristic appearance on fluorescein angiogram or optical coherence

tomography or 2) panuveitis with  $\geq 2$  of 5 neurologic symptoms/signs. Key criteria for late-stage

58 VKH included history of early-stage VKH and either: 1) sunset glow fundus or 2) uveitis and  $\geq 1$ 

59 of 3 cutaneous signs. The misclassification rates in the learning and validation sets for early-

stage VKH were 8.0% and 7.7%, respectively and for late-stage VKH 1.0% and 12%,

61 respectively.

62 **Conclusions:** The criteria for VKH had a reasonably low misclassification rate and appeared to 63 perform sufficiently well for use in clinical and translational research.

27 April 2021

#### 64 PRECIS

Using a formalized approach to developing classification criteria, including informaticsbased case collection, consensus-technique-based case selection, and machine learning, classification criteria for Vogt-Koyanagi Harada (VKH) disease were developed. Key criteria included for early-stage VKH characteristic exudative detachments or panuveitis with  $\geq$ 2 of 5 neurologic features; for late-stage VKH sunset glow fundus or uveitis with  $\geq$ 1 of 3 cutaneous features. The resulting criteria had a low misclassification rate.

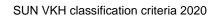

In 1906 Vogt and independently in 1929 Koyanagi described a disorder characterized by chronic anterior uveitis, alopecia, vitiligo, and dysacusis.<sup>1,2</sup> In 1929 Harada described a disorder characterized by bilateral serous retinal detachments, chronic posterior uveitis, and cerebrospinal fluid (CSF) pleocytosis.<sup>3</sup> Subsequently it was recognized that these anterior and posterior segment inflammatory conditions were manifestations of the same disease process, and the disease was named Vogt-Koyanagi-Harada (VKH) disease.

78 Vogt-Koyanagi-Harada disease is a well-delineated disorder that classically follows an 79 evolutionary disease progression. The disease starts with a prodromal phase characterized by 80 a "flu-like" illness, headache, and meningismus, followed by bilateral choroiditis with serous retinal detachments (early-stage disease, previously termed "acute"). Typically these 81 82 detachments are multiple with multiple, early pin-point leaks and late dye pooling on fluorescein 83 angiogram; occasionally they may evolve into bullous detachments. Although the detachments 84 can subside spontaneously, untreated disease typically evolves into a chronic anterior uveitis or panuveitis. The early stage often, though not always, is accompanied by neurological 85 symptoms of tinnitus and dysacusis; lumbar puncture, if performed, demonstrates cerebrospinal 86 87 fluid pleocytosis. Several months after disease onset, late-stage disease (previously termed 88 "chronic") occurs with a "sunset glow" fundus, often with peripapillary atrophy, foveal granular 89 pigment deposition, and peripheral, depigmented, atrophic chorioretinal spots, typically in the 90 inferior periphery. Active late-stage disease has a chronic anterior uveitis or a panuveitis with 91 choroidal inflammatory lesions, similar to those seen in sympathetic ophthalmia and termed 92 nummular choroidal lesions or "Dalen-Fuchs-like nodules". Late-stage disease also may be 93 accompanied by cutaneous lesions, including alopecia, poliosis, and vitiligo. Ocular 94 complications of late-stage disease include choroidal neovascularization and subretinal 95 fibrosis.4-7

Vogt-Koyanagi-Harada disease occurs most often in individuals of East Asian or South
 Asian heritage but also is common in the Middle East.<sup>4,8</sup> In Japan, VKH is the most common

27 April 2021

98 uveitic disease seen in tertiary care ophthalmology referral clinics.<sup>8</sup> In the United States, it is
99 seen most often among persons of Hispanic or Native American heritage.<sup>4</sup> The HLA-DR4
100 genotype is a risk factor, in particular HLA-DRB1\*0405.<sup>9</sup>

101 Treatment of early-stage VKH typically consists of high-dose oral or pulse intravenous 102 corticosteroids.<sup>7,10-13</sup> Early corticosteroid treatment (within 2 weeks of onset of symptoms) is 103 associated with a marked reduction in progression to late-stage disease,<sup>11</sup> but corticosteroid 104 treatment over 6 months in duration is required.<sup>12</sup> Late-stage disease appears to do better with 105 immunosuppression than with corticosteroids alone,<sup>14</sup> and early-stage disease with a delay in 106 treatment initiation may do better with immunosuppression as well.<sup>15</sup>

107 The Standardization of Uveitis Nomenclature (SUN) Working Group is an international 108 collaboration which has developed classification criteria for 25 of the most common uveitic 109 diseases using a formal approach to development and classification.<sup>16-21</sup> Among the diseases 110 studied was VKH disease.

111 Methods

The SUN Developing Classification Criteria for the Uveitides project proceeded in four
 phases as previously described: 1) informatics, 2) case collection, 3) case selection, and 4)
 machine learning.<sup>18-21</sup>

Case collection and case selection. De-identified information was entered into the SUN 115 preliminary database by the 76 contributing investigators for each disease as previously 116 described.<sup>18-21</sup> Cases in the preliminary database were reviewed by committees of 9 117 investigators for selection into the final database.<sup>20,21</sup> Because the goal was to develop 118 classification criteria,<sup>22</sup> only cases with a supermajority agreement (>75%) that the case was the 119 disease in question were retained in the final database (i.e. were "selected").<sup>21</sup> 120 121 Machine learning. The final database then was randomly separated into a learning set 122 (~85% of cases) and a validation set (~15% of cases) for each disease as described in the accompanying article.<sup>21</sup> Machine learning was used on the learning set to determine criteria 123

that minimized misclassification. The criteria then were tested on the validation set; for both the
learning set and the validation set, the misclassification rate was calculated for each disease.
For VKH disease, the diseases against which it was evaluated were: Behçet disease uveitis,
sympathetic ophthalmia, sarcoidosis-associated panuveitis, syphilitic panuveitis, and tubercular
panuveitis. Early-stage and late-stage VKH were evaluated separately as they have different
clinical features.

The study adhered to the principles of the Declaration of Helsinki. Institutional Review
Boards (IRBs) at each participating center reviewed and approved the study; the study typically
was considered either minimal risk or exempt by the individual IRBs.

133 **Results** 

Two hundred twenty-four cases of early-stage VKH and 177 cases of late-stage VKH 134 were collected, and 156 (70%) cases of early-stage VKH and 103 (58%) cases of late-stage 135 136 VKH achieved supermajority agreement on the diagnosis during the "selection" phase and were used in the machine learning phase. These cases of VKH were compared to 657 cases of other 137 uveitides, including 194 cases of Behçet disease, 110 cases of sympathetic ophthalmia, 102 138 cases of sarcoidosis-associated panuveitis, 70 cases of syphilitic panuveitis, and 181 cases of 139 140 tubercular panuveitis. The details of the machine learning results for these diseases are outlined in the accompanying article.<sup>21</sup> The characteristics of cases with early-stage VKH are 141 listed in Table 1 and with late-stage VKH in Table 2. The criteria developed after machine 142 143 learning for early-stage VKH are listed in Table 3 and for late-stage VKH in Table 4. Key 144 features of early-stage VKH disease are characteristic serous retinal detachments (Figures 1 and 2) or uveitis with >2 of 5 appropriate neurological findings. Key features of late-stage VKH 145 are sunset glow fundus (Figure 3) or uveitis with  $\geq 1$  of 3 characteristic cutaneous findings. The 146 147 overall accuracy for panuveitides was 96.3% in the learning set (95% confidence interval [CI] 94.8, 97.5) and 94.0% in the validation set (95% CI 89.0, 96.8).<sup>21</sup> The misclassification rate for 148 early-stage VKH in the learning set was 8.0%, and for late-stage VKH 1.0%.<sup>11</sup> In the validation 149

27 April 2021

set, the misclassification rates for early-stage VKH and late-stage VKH were 7.7% and 12%,

respectively. The diseases with which early-stage and late-stage VKH were most oftenconfused were each other.

153 Discussion

The classification criteria developed by the SUN Working Group for early-stage and latestage VKH have relatively low misclassification rates, indicating good discriminatory performance against other panuveitides and against each other.

157 Previously proposed sets of diagnostic criteria include the original American Uveitis 158 Society (AUS) criteria, the Revised Diagnostic Criteria for VKH Disease, the Sugiura criteria, and the Chinese Criteria.<sup>23-27</sup> The poor performance of the original AUS criteria<sup>23</sup> led to the 159 "Revised Diagnostic Criteria", which were developed by an international committee.<sup>24</sup> The 160 161 Revised Diagnostic Criteria classified cases as complete VKH disease, incomplete VKH 162 disease, and probable VKH disease. An analysis of these criteria resulted in the following: 12% of cases were classified as complete VKH, 71% as incomplete VKH, and 9% as probable 163 VKH.<sup>25</sup> One of the reasons for the low proportion of cases being classified as complete VKH by 164 the Revised Diagnostic Criteria is the use of modern corticosteroid therapy, which may prevent 165 the development of late-stage disease. In 2018, Yang et al<sup>26</sup> used latent class analysis of case 166 data from Chinese patients to develop diagnostic criteria for VKH disease. These criteria 167 classified cases as early VKH and late VKH and not as complete and incomplete VKH. The 168 resulting criteria appeared to perform better than the Revised Diagnostic Criteria.<sup>26,27</sup> However, 169 170 these criteria contained the problematic and tautological phrase "No evidence of infectious 171 uveitis or accompanying systemic rheumatic disease or evidence suggestive of other ocular disease entities", which appears to imply exhaustive diagnostic testing.<sup>26,27</sup> The SUN criteria for 172 173 VKH disease also divide it into early-stage VKH disease and late-stage VKH disease, have 174 many similar factors to the Chinese criteria, but eliminate the non-specific exclusions with 175 regionally relevant ones.

27 April 2021

Although all cases received supermajority agreement on the diagnosis of early- or latestage VKH, a few cases had features of both stages and were classified as early-stage or latestage based on the preponderance of features. These few cases with overlap demonstrate that some patients will not move distinctly from early-stage to late-stage disease. Nevertheless, they typically can be classified as one or the other based on the predominant ocular and systemic features.

Modern multi-modal imaging has enhanced our ability to evaluate patients with uveitic 182 diseases. Fluorescein angiography and indocyanine green angiography demonstrate multiple 183 184 choroidal lesions in patients with early-stage VKH. Enhanced-depth imaging (EDI) optical coherence tomography (OCT) of the choroid has demonstrated choroidal thickening in patients 185 with early-stage VKH, which resolves with successful treatment.<sup>28</sup> The SUN data base did not 186 187 have sufficient data on OCT EDI to evaluate it directly as a diagnostic criterion. Choroidal thickening on OCT EDI was included in the Chinese criteria,<sup>26</sup> and all cases of early-stage VKH 188 in the SUN data base had evidence of choroidal disease, even if a serous detachment was not 189 190 evident. Therefore, demonstration of choroidal involvement either by clinical examination or multi-modal imaging were included for identification of "panuveitis" in patients with early-stage 191 VKH and neurologic findings, but without serous detachments. 192

The presence of any of the exclusions in Tables 3 and 4 suggests an alternate diagnosis, and the diagnosis of VKH should not be made in their presence. In prospective studies many of these tests will be performed routinely, and the alternative diagnoses excluded. However, in retrospective studies based on clinical care, not all of these tests may have been performed. Hence the presence of an exclusionary criterion excludes VKH, but the absence of such testing does <u>not</u> always exclude the diagnosis of VKH if the criteria for the diagnosis are met.

Classification criteria are employed to diagnose individual diseases for research
 purposes.<sup>22</sup> Classification criteria differ from clinical diagnostic criteria, in that although both

27 April 2021

202 seek to minimize misclassification, when a trade-off is needed, diagnostic criteria typically emphasize sensitivity, whereas classification criteria emphasize specificity,<sup>22</sup> in order to define 203 a homogeneous group of patients for inclusion in research studies and limit the inclusion of 204 205 patients without the disease in question that might confound the data. The machine learning 206 process employed did not explicitly use sensitivity and specificity; instead it minimized the 207 misclassification rate. Because we were developing classification criteria and because the typical agreement between two uveitis experts on diagnosis is moderate at best,<sup>20</sup> the selection 208 of cases for the final database ("case selection") included only cases which achieved 209 210 supermajority agreement on the diagnosis. As such, some cases which clinicians would diagnose with early-stage VKH or late-stage VKH will not be so classified by classification 211 criteria. The selection of cases during case selection of cases which achieved supermajority 212 213 agreement on the diagnosis for inclusion in the final data base was used because we were 214 developing classification criteria.

In conclusion, the criteria for early-stage VKH disease and late-stage VKH disease
 outlined in Tables 3 and 4 appear to perform sufficiently well for use as classification criteria in
 clinical research.<sup>21,22</sup>

#### 218 **REFERENCES**

- Vogt A. Fruhzeitiges, ergrauen der zilien, und bemerkungen uber den sogenannten
   plotzlichen eintritt dieser veranderung. Klin Monatsbl Augenheilkd 1906;44:228-42.
- Koyanagi Y. Dysakusis, alopecia, und poliosis bei schwerer uveitis nicht traumatischen
   ursprungs. Klin Monatsbl Augenheilkd 1929;82:194-211.
- 3. Harada E. Acute diffuse choroiditis. Acta Soc Ophthalmol Jpn 1926;30:356-78.
- Moorthy RS, Inomata H, Rao NA. Vogt-Koyanagi-Harada syndrome. Surv Ophthalmol
   1995;39:265-92.
- 5. Inomata H, Rao NA. Depigmented atrophic lesions in sunset glow fundi of Vogt-KoyanagiHarada disease. Am J Ophthalmol 2001;131:607-14.
- 228 6. O'Keefe GA, Rao NA. Vogt-Koyanagi-Harada disease. Survey Ophthalmol 2017;62:1-25.
- 229 7. Nakayama M, Keino H, Watanabe T, Okada AA. Clinical features and visual outcomes of
- 111 patients with Vogt-Koyanagi-Harada disease treated with pulse intravenous
  corticosteroids. Br J Ophthalmol 2019;103:274-8.
- Ohguru N, Sonada KH, Takeuchi M, et al. The 2009 prospective multi-center epidemiologic
   survey of uveitis in Japan. Jpn J Ophthalmol 2012;56:432-5.
- Shindo Y, Ohno S, Nakamura S, et al. A significant association of HLA-DRB1\*0501 with
   Vogt-Koyanagi-Harada disease results form a linkage disequilibrium with the primarily
   associated allele, DRB1\*0405. Tissue Antigens 1996;47:344-5.
- 10. Read RW, Yu E, Accorinti M, et al. Evaluation of the effect on outcomes of the route of
  administration of corticosteroids in acute Vogt-Koyanagi- Harada disease. Am J Ophthalmol
  2006;142:119-24.
- 11. Chee SP, Jap A, Bascal K. Prognostic factors of Vogt-Koyanagi-Harada disease in
  Singapore. Am J Ophthalmol 2009;147:153-61.
- 12. Lai TY, Chan RP, Chan CK, Lam DS. Effects of the duration of initial oral corticosteroid
- treatment on the recurrence of inflammation in Vogt-Koyanagi-Harada disease. Eye
  2009;23:543-8.
- 13. Errara MH, Fardeau C, Cohen D, et al. Effect of the duration of immunomodulatory therapy
  on the clinical features of recurrent episodes in Vogt-Koyanagi-Harada disease. Acta
  Ophthalmol 2011;89:e357-66.
- 14. Bykhovshaya I, Thorne JE, Kempen JH, Dunn JP, Jabs DA. Vogt-Koyanagi-Harada
- disease: clinical outcomes. Am J Ophthalmol 2005;140:674-8.
- 15. Paredes K, Ahmed M, Foster CS. Immunomodulatory therapy for Vogt-Koyanagi-Harada
   patients as first-line therapy. Ocular Immunol Inflamm 2006;14:87-90.

- 16. Jabs DA, Rosenbaum JT, Nussenblatt RB, the Standardization of Uveitis Nomenclature
- 253 (SUN) Working Group. Standardization of uveitis nomenclature for reporting clinical data.
- 254 Report of the first international workshop. Am J Ophthalmol 2005;140:509-16.
- 17. Jabs DA, Busingye J. Approach to the diagnosis of the uveitides. Am J Ophthalmol
  2013;156:228-36.
- 18. Trusko B, Thorne J, Jabs D, et al. Standardization of Uveitis Nomenclature Working Group.
   The SUN Project. Development of a clinical evidence base utilizing informatics tools and
   techniques. Methods Inf Med 2013;52:259-65.
- 260 19. Okada AA, Jabs DA. The SUN Project. The future is here. Arch Ophthalmol
  261 2013;131:787-9.
- 262 20. Jabs DA, Dick A, Doucette JT, Gupta A, Lightman S, McCluskey P, Okada AA, Palestine

AG, Rosenbaum JT, Saleem SM, Thorne J, Trusko, B for the Standardization of Uveitis

264 Nomenclature Working Group. Interobserver agreement among uveitis experts on uveitic

- diagnoses: the Standard of Uveitis Nomenclature Experience. Am J Ophthalmol 2018;
  186:19-24.
- 267 21. The Standardization of Uveitis Nomenclature Working Group. Development of classification
   268 criteria for the uveitides. Am J Ophthalmol ;volume:pp.
- 269 22. Aggarwal R, Ringold S, Khanna D, et al. Distinctions between diagnostic and classification
   270 criteria. Arthritis Care Res 2015;67:891-7.

271 23. Read RW, Rao NA. Utility of existing Vogt-Koyanagi-Harada syndrome diagnostic criteria at

- initial evaluation of the individual patient: a retrospective analysis. Ocul Immunol Inflam2000;8:227-34.
- 274 24. Read RW, Holland GN, Rao NA et al. Revised diagnostic criteria for Vogt-Koyanagi-Harada
  275 disease: report of an international committee on nomenclature. Am J Ophthalmol
  276 2001;131:647-52.
- 25. Rao NA, Gupta A, Dustin L, et al. Frequency of distinguishing clinical features in VogtKoyanagi-Harada disease. Ophthalmology 2010;117:591-8.
- 279 26. Yang P, Zhong Y, Du L, et al. Development and evaluation of diagnostic criteria for Vogt-
- 280 Koyanagi-Harada disease. JAMA Ophthalmology 2018;136:1025-31.
- 27. Jabs DA. Improving the diagnostic criteria for Vogt-Koyanagi-Harada disease. JAMA
  Ophthalmology 2018;136:1032-3.
- 283 28. Nakayama N, Keino H, Okada AA, et al. Enhanced depth imaging optical coherence
- tomography of the choroid in Vogt-Koyanagi-Harada disease. Retina 2012;32:2061-9.

Characteristic	Result
Number cases	156
Demographics	
Age, median, years (25 <sup>th</sup> 75 <sup>th</sup> percentile)	39 (28, 51)
Gender (%)	
Men	26
Women	74
Race/ethnicity (%)	
White, non-Hispanic	12
Black, non-Hispanic	7
Hispanic	12
Asian, Pacific Islander	41
Other	27
Missing	1
Uveitis History	
Uveitis course (%)	
Acute, monophasic	54
Acute, recurrent	2
Chronic	35
Indeterminate	9
Laterality (%)	
Unilateral	1
Unilateral, alternating	0
Bilateral	99
Ophthalmic examination	
Keratic precipitates (%)	
None	66
Fine	22
Round	1
Stellate	0
Mutton Fat	10
Other	1
Anterior chamber cells (%)	
Grade 0	18
1/2+	13
1+	29
2+	24
3+	12
4+	4
Hypopyon (%)	0
Anterior chamber flare (%)	
Grade 0	54
1+	29
2+	16
3+	0
4+	1
Iris (%)	

# 285 Table 1. Characteristics of Cases with Early-Stage Vogt-Koyanagi-Harada Disease

Normal	87
Posterior synechiae	13
Sectoral iris atrophy	0
Patchy iris atrophy	0
Diffuse iris atrophy	0
Heterochromia	0
Intraocular pressure (IOP), involved eyes	
Median, mm Hg (25 <sup>th</sup> , 75 <sup>th</sup> percentile)	13 (12, 16)
Proportion patients with IOP>24 mm Hg either eye (%)	0
Vitreous cells (%)	
Grade 0	47
1/2+	12
1+	25
2+	10
3+	6
4+	0
Vitreous haze (%)	
Grade 0	68
1/2+	12
1+	14
2+	4
3+	1
4+	0
Retinal & choroidal findings (%)	
Exudative retinal detachment	94
Multifocal choroiditis without exudative detachment	6
Sunset glow fundus (%)	2
Systemic Features (%)	
Headache	63
Tinnitus	29
Dysacusis	17
Meningismus	17
Cerebrospinal fluid pleocytosis*	28
Vitiligo	4
Poliosis	2
*Cerebrospinal fluid pleocytosis detected in 44/44 (100%) cases in which lum	

.\*Cerebrospinal fluid pleocytosis detected in 44/44 (100%) cases in which lumbar puncture data were available.

Characteristic	Result
Number cases	103
Demographics	
Age, median, years (25 <sup>th</sup> 75 <sup>th</sup> percentile)	40 (29, 49)
Gender (%)	
Men	42
Women	58
Race/ethnicity (%)	
White, non-Hispanic	7
Black, non-Hispanic	7
Hispanic	12
Asian, Pacific Islander	43
Other	27
Missing	4
Uveitis History	
Uveitis course (%)	
Acute, monophasic	2
Acute, recurrent	5
Chronic	83
Indeterminate	11
Laterality (%)	
Unilateral	1
Unilateral, alternating	0
Bilateral	99
Ophthalmic examination	
Keratic precipitates (%)	
None	53
Fine	28
Round	3
Stellate	1
Mutton Fat	15
Other	0
Anterior chamber cells (%)	
Grade 0	24
1/2+	16
1+	18
2+	27
3+	14
4+	1
Hypopyon (%)	0
Anterior chamber flare (%)	
Grade 0	43
1+	35
2+	18
3+	4
4+	0
Iris (%)	

### Table 2. Characteristics of Cases with Late-Stage Vogt-Koyanagi-Harada Disease

Normal	64
Posterior synechiae	36
Sectoral iris atrophy	0
Patchy iris atrophy	0
Diffuse iris atrophy	0
Heterochromia	0
Intraocular pressure (IOP), involved eyes	
Median, mm Hg (25 <sup>th</sup> , 75 <sup>th</sup> percentile)	14 (11, 17)
Proportion patients with IOP>24 mm Hg either eye (%)	6
Vitreous cells (%)	
Grade 0	56
1/2+	16
1+	16
2+	11
3+	2
4+	0
Vitreous haze (%)	
Grade 0	77
1/2+	7
1+	9
2+	8
3+	0
4+	0
Exudative retinal detachment (%)	8
Sunset glow fundus (%)	86
Nummular choroidal lesions (multifocal choroiditis) (%)*	57
Cutaneous Features (%)	
Vitiligo	20
Poliosis	22
Alopecia	14
*Sometimes termed "Delen Euche like nedules"	

\*Sometimes termed "Dalen-Fuchs-like nodules".

288

#### 290 Table 3. Classification Criteria for Early-Stage Vogt-Koyanagi-Harada Disease

#### Criteria

- 1. Evidence of Harada's disease
  - a. Serous (exudative) retinal detachment AND (b. and/or c.)
  - b. Multi-loculated appearance on fluorescein angiogram OR
  - c. Septae on optical coherence tomogram

#### OR

- 2. Panuveitis\* with  $\geq 2$  of the following neurologic symptoms or signs<sup>†</sup>
  - a. Headache OR
  - b. Tinnitus OR
  - c. Dysacusis OR
  - d. Meningismus OR
  - e. Cerebrospinal fluid pleocytosis

AND

3. No history of penetrating ocular trauma or vitreoretinal surgery prior to disease onset

#### Exclusions

- 1. Positive serology for syphilis using a treponemal test
- 2. Evidence for sarcoidosis (either bilateral hilar adenopathy on chest imaging or tissue biopsy demonstrating non-caseating granulomata)

Diagnosis is made with Either (#1 or #2) plus #3. \*Uveitis should have evidence of choroidal involvement on clinical examination, fluorescein angiography, indocyanine green angiography, or optical coherence tomography, including enhanced depth imaging of the choroid. <sup>†</sup>Onset of neurologic symptoms and signs and onset of the uveitis should occur within 4 weeks of each other.

#### 293 Table 4. Classification Criteria for Late-Stage Vogt-Koyanagi-Harada Disease

#### Criteria

- 1. History of early-stage Vogt-Koyanagi-Harada disease
- AND (#2 and/or #3)
- 2. Sunset glow fundus

OR

- 3. Uveitis\* AND  $\geq$ 1 of the following cutaneous findings
  - a. Vitiligo OR
  - b. Poliosis OR
  - c. Alopecia

#### Exclusions

- 1. Positive serology for syphilis using a treponemal test
- 2. Evidence for sarcoidosis (either bilateral hilar adenopathy on chest imaging or tissue biopsy demonstrating non-caseating granulomata)

\*Uveitis may be:1) chronic anterior uveitis; 2) anterior and intermediate uveitis; or 3) panuveitis with multifocal choroiditis ("Dalen Fuchs-like nodules")

#### 295 FIGURE LEGENDS

- Figure 1. Serous retinal detachments in a patient with early-stage Vogt Koyanagi Harada
- 297 Disease. a. Color fundus photograph. b. Fluorescein angiogram, demonstrating multi-loculated298 appearance.
- Figure 2. Optical coherence tomogram of an exudative retinal detachment in a patient with
- 300 early-stage Vogt Kayanagi Harada Disease, demonstrating septate appearance.
- 301 Figure 3. Sunset glow fundus in a patient with late-stage Vogt Koyanagi Harada disease.
- 302

## 303 Figure 1a.

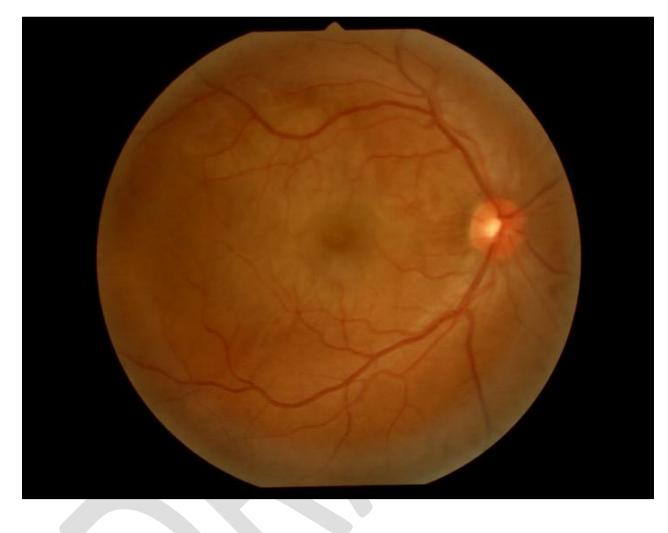

304

306 Figure 1b.

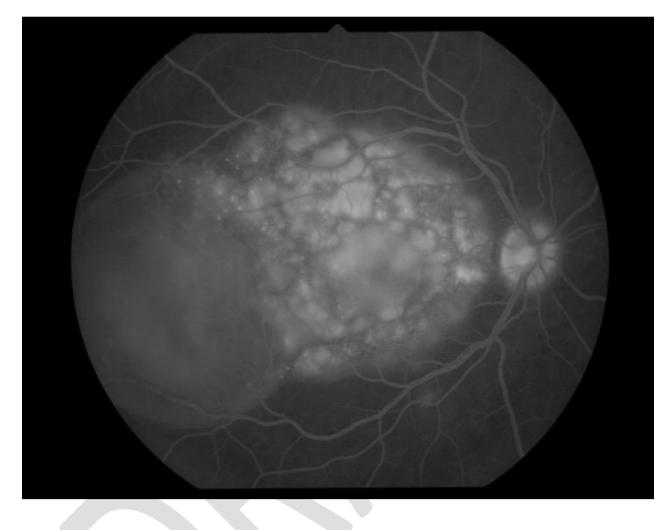

307





