Variable clinical phenotype in *TBK1* mutations: case report of a novel mutation causing primary progressive aphasia and review of the literature

Imogen Swift, Martina Bocchetta, Hanya Benotmane, Ione OC. Woollacott, Rachelle Shafei, Jonathan D. Rohrer

PII: S0197-4580(20)30270-0

DOI: https://doi.org/10.1016/j.neurobiolaging.2020.08.014

Reference: NBA 10930

To appear in: Neurobiology of Aging

Received Date: 18 June 2020
Revised Date: 29 July 2020
Accepted Date: 21 August 2020

Please cite this article as: Swift, I., Bocchetta, M., Benotmane, H., Woollacott, I.O., Shafei, R., Rohrer, J.D, Variable clinical phenotype in *TBK1* mutations: case report of a novel mutation causing primary progressive aphasia and review of the literature, *Neurobiology of Aging* (2020), doi: https://doi.org/10.1016/j.neurobiolaging.2020.08.014.

This is a PDF file of an article that has undergone enhancements after acceptance, such as the addition of a cover page and metadata, and formatting for readability, but it is not yet the definitive version of record. This version will undergo additional copyediting, typesetting and review before it is published in its final form, but we are providing this version to give early visibility of the article. Please note that, during the production process, errors may be discovered which could affect the content, and all legal disclaimers that apply to the journal pertain.

© 2020 Published by Elsevier Inc.



Credit Author Statement

Imogen J Swift: Conceptualization, Methodology, Writing - Original Draft. Martina Bocchetta: Writing - Review & Editing, Resources, Data Curation. Hanya Benotmane: Data Curation, Writing - Review & Editing. Ione OC Woollacott: Investigation, Writing - Review & Editing. Rachelle Shafei: Investigation, Writing - Review & Editing. Jonathan D Rohrer: Conceptualization, Methodology, Writing - Review & Editing, Visualization, Supervision, Funding acquisition.

Variable clinical phenotype in *TBK1* mutations: case report of a novel mutation causing primary progressive aphasia and review of the literature

Imogen Swift¹, Martina Bocchetta², Hanya Benotmane¹, Ione OC Woollacott², Rachelle Shafei², Jonathan D Rohrer²

Affiliations:

¹UK Dementia Research Institute at University College London, UCL Queen Square Institute of Neurology, University College London, London, United Kingdom

²Dementia Research Centre, Department of Neurodegenerative Disease, UCL Queen Square Institute of Neurology, University College London, London, United Kingdom

Corresponding author

Dr Jonathan D Rohrer, Dementia Research Centre, Department of Neurodegenerative Disease, UCL Queen Square Institute of Neurology, 8-11 Queen Square, London, WC1N 3BG; <u>j.rohrer@ucl.ac.uk</u>

Keywords: TBK1; frontotemporal dementia; primary progressive aphasia

Abstract

TBK1 mutations are a recently discovered cause of disorders in the frontotemporal dementia (FTD)-amyotrophic lateral sclerosis (ALS) spectrum. We describe a novel L683* mutation, predicted to cause a truncated protein and therefore be pathogenic, in a patient presenting with nonfluent variant primary progressive aphasia (PPA) at the age of 65. Her disease progressed over the following years, leading to her being mute and wheelchair bound seven years into her illness. Brain imaging showed asymmetrical left-sided predominant atrophy affecting the frontal, insular and temporal cortices as well as the striatum in particular. Review of the literature found 60 different nonsense, frameshift, deletion or splice site mutations, including the newly described mutation, with data on clinical diagnosis available in 110 people: 58% of the cases presented with an ALS syndrome, 16% with an FTD-ALS overlap, 19% with a cognitive presentation (including behavioural variant FTD (bvFTD) and PPA) and 4% with atypical parkinsonism. Age at onset (AAO) data was available in 75 people: mean (standard deviation) AAO was 57.5 (10.3) in those with ALS, which was significantly younger than those with a cognitive presentation (AAO = 65.1 (10.5), p = 0.008), or atypical parkinsonism (AAO = 68.3 (8.7), p = 0.021), with a trend compared with the FTD-ALS group (AAO = 61.9 (7.0), p=0.065); there was no significant difference in AAO between the other groups. In conclusion, clinical syndromes across the whole FTD-ALS-atypical parkinsonism spectrum have been reported in conjunction with mutations in TBK1. It is therefore important to include TBK1 on future gene panels for each of these disorders, and to suspect such mutations particularly when there are multiple different phenotypes in the same family.

1. Introduction

Frontotemporal dementia (FTD) is a heterogeneous disorder commonly presenting with changes in behaviour, language and movement, and characterised by atrophy of the frontal and temporal lobes (Greaves and Rohrer, 2019). FTD can be divided into a behavioural variant (bvFTD) and a language variant, primary progressive aphasia (PPA) (Gorno-Tempini et al., 2011), with PPA being further subtyped into non-fluent (nfvPPA), semantic (svPPA) and logopenic (lvPPA) variants (Gorno-Tempini et al., 2011). However, these canonical behavioural and cognitive syndromes can also overlap with motor disorders including both amyotrophic lateral sclerosis (ALS) and atypical parkinsonism.

FTD is highly heritable, with a genetic component identified in around a third of cases (Rohrer and Warren 2011, Rademakers et al 2012). Whilst the majority of genetic FTD is accounted for by mutations in three genes, progranulin (*GRN*), microtubule-associated protein tau (*MAPT*) and chromosome 9 open reading frame 72 (*C9orf72*) (Moore et al., 2020), there are a number of rarer causes including mutations in TANK-binding kinase 1 (*TBK1*), valosin-containing protein (*VCP*), and TAR DNA-binding protein 43 (*TARDBP*) (Greaves and Rohrer, 2019).

Mutations in *TBK1* account for around 1-2% of all FTD, making it probably the fourth most common cause of genetic FTD worldwide (van Mossevelde et al., 2016). The gene codes for the TBK1 protein, a non-canonical IkB kinase involved in inflammation and autophagy (Ahmad et al., 2016). It is formed of a serine/threonine kinase domain, a ubiquitin-like domain (ULD) and two coiled coil domains (CCD1 and CCD2) (Figure 1) and is known to interact with target substrates such as optineurin (OPTN) and interferon regulating factor 3 (Ahmad et al., 2016, Freischmidt et al., 2017, Hu et al., 2018). Pathogenic mutations have been identified in *TBK1* occurring across all four domains, with the majority causing haploinsufficiency due to nonsense or frameshift mutations that result in premature

termination codons (Freischmidt et al., 2015; Freischmidt et al., 2017, Table 1). Missense variants have also been described although there is some debate about the pathogenicity of these (de Majo et al., 2018).

The most commonly described phenotype of *TBK1* mutation carriers has been ALS (Table 1). This can present as a pure motor syndrome or with associated cognitive or behavioural deficits that can be mild in some cases or severe enough to meet criteria for FTD-ALS in others (Ahmad et al., 2016; Freischmidt et al., 2017). Pure FTD syndromes have been less commonly reported, but there have been cases described of both bvFTD, and in a smaller number of people, PPA, with both nfvPPA and svPPA phenotypes seen (Caroppo et al., 2015; Le Ber et al., 2015; van der Zee et al., 2017; Jiao et al., 2018; Lamb et al., 2019). In this report, we describe a case of a novel *TBK1* mutation found in a patient presenting with nfvPPA, as well as a review of the literature of the clinical phenotype of patients with *TBK1* mutations.

2. Material and methods

The patient consented to be part of a study at the Dementia Research Centre, UCL Queen Square Institute of Neurology. She underwent a standardized clinical history and examination, neuropsychometric testing, and a 3D T1-weighted magnetic resonance imaging (MRI) on a 3T Siemens Prisma scanner. Using the MRI, we performed a whole-brain parcellation using the geodesic information flow (GIF) algorithm (Cardoso et al., 2015), which is based on atlas propagation and label fusion. Labels were combined to create volumetric measures of fifteen cortical and four subcortical (amygdala, hippocampus, striatum and thalamus) regions in each hemisphere as well as a brainstem region. All brain volumes were corrected for total intracranial volume, which was calculated using SPM12 (www.fil.ion.ucl.ac.uk/spm). Volumes were expressed as a percentage of 18 age-matched healthy female controls, all scanned on the same MRI scanner: mean (standard deviation) age of controls at scan was 69.2 (6.6) years, versus 70.5 years for patient. As part of the study the patient

donated a blood sample which underwent whole exome sequencing, and subsequent confirmation of genetic findings using Sanger sequencing.

In order to review the phenotype of *TBK1* mutation carriers, we performed a PubMed search from the initial description of mutations in *TBK1* in 2015 until May 2020, and identified 31 publications describing nonsense, frameshift, deletion or splice site mutations that were likely to be pathogenic (Supplementary Table 1). We did not include missense mutations for which there remains some debate over the pathogenicity. To examine whether there were differences in age at onset by clinical phenotype within the identified cases we used a linear regression model in STATA (v.14; Texas, USA) with 95% bias-corrected bootstrapped CIs with 1000s repetitions.

3. Results

3. 1 Case report

A right-handed woman was initially seen at the age of 69 with a four-year history of progressive speech difficulties. Her speech had become effortful and non-fluent, with the presence of phonemic errors and agrammatism. She also had binary reversals, often saying 'yes' when she meant 'no', and difficulties with understanding long sentences. However single word comprehension and semantic knowledge was intact. She had increasing difficulty reading and her writing was affected by agrammatism. There were no memory problems and no difficulties in other cognitive domains apart from mild executive dysfunction in the form of impaired planning and problem solving. There was mild apathy but no other behavioural changes.

She had been otherwise well apart from hypertension, borderline diabetes and urinary urgency. Her father had died relatively young at the age of 69 from cancer, but her mother had lived to 85, also dying of cancer. Her elder brother had died of cancer at 70 and she had one younger brother who was alive and well.

Her initial neuropsychometry showed impaired naming, polysyllabic single word repetition and sentence repetition, as well as executive dysfunction, with other cognitive domains intact (Table 2).

She subsequently went on to have an MRI brain scan, which showed asymmetrical atrophy affecting the left hemisphere more than the right, with left frontal and insula involvement particularly, but also spreading posteriorly to affect the left temporal and lateral parietal lobes (Figure 2A). A detailed volumetric analysis confirmed these findings (Figure 2B) and highlighted involvement also of the subcortical regions, including the striatum.

Overall, the clinical, neuropsychological and imaging data were consistent with a diagnosis of nfvPPA (Gorno-Tempini et al., 2011).

She underwent genetic testing which found a heterozygous, NM_013254.3: c.2048T>G, p.L683*, mutation in the *TBK1* gene. This substitution causes a premature stop codon and therefore a truncated protein. No mutations were found in any of the other FTD-associated genes.

3. 2 Clinical progression

When assessed at the age of 70, her speech problems had continued to deteriorate and she had developed difficulties with swallowing. Her walking had slowed down and she was noticed to move her right arm less. On examination at this time she was found to have a mild right-sided extrapyramidal syndrome with cogwheeling and bradykinesia. There were no features of ALS at this time. By the age of 71, she had very little speech output, only able to say 'yes' or 'no', with understanding of simple but not complex commands. By 72, she was in a wheelchair and mute, and was no longer able to travel to the hospital for review.

3. 3 Review of clinical phenotype of TBK1 mutation carriers

Including the novel mutation we describe in this paper, we identified 60 different nonsense, frameshift, deletion or splice site mutations (Table 1), with data on clinical diagnosis available in 110 people. 58% of the cases presented with an ALS syndrome. Information on site of onset was available in 19 people, with 63% having limb-onset, 32% bulbar-onset, and 5% respiratory-onset. A further 16% of the total cases presented with an FTD-ALS overlap. The FTD phenotype was mentioned in 12 people: 6 with bvFTD, 3 with nfvPPA (of which 1 case also had a corticobasal syndrome, CBS), and 3 with svPPA. An additional 2% of the total cases had an overlap of an FTD syndrome (1 with nfvPPA and 1 with a PPA syndrome not otherwise specified) with primary lateral sclerosis (Hirsch-Reinshagen et al., 2019).

19% of the total cases had a cognitive presentation. Within this group, 33% had bvFTD and 5% had nfvPPA with 29% having an 'FTD' syndrome that was not specified; a further 29% had a dementia syndrome not otherwise specified (often in people in prior generations where a clearer diagnosis was not possible), and 5% a phenotype consistent with Alzheimer's disease (i.e. amnestic onset, Verheijen et al., 2018).

4% of cases had an atypical parkinsonian presentation (2 CBS, both overlapping with nfvPPA, and 2 progressive supranuclear palsy (PSP), of which 1 overlapped with nfvPPA). 1 further case had a progressive cerebellar ataxia (Wilke et al., 2018).

Age at onset (AAO) data was available in 75 people. Mean (standard deviation) AAO was 57.5 (10.3) in those with ALS, which was significantly younger than those with a cognitive presentation where the AAO was 65.1 (10.5), mean difference 7.7 (95% confidence intervals: 2.0, 13.4), p = 0.008. However, this difference was at least in part due to the older age at onset in the 'dementia-not otherwise specified' group (74.2 (8.4)), with the bvFTD group alone having a similar AAO to the ALS group

(57.6 (11.8)). Within the ALS group there was no difference in AAO between those with limb onset (57.3 (12.2) and those with bulbar onset (56.0 (8.0). There was a trend for the AAO to be older in the FTD-ALS group (61.9 (7.0)) compared with the ALS group, mean difference 4.4 (95% CI: -0.3, 9.1), p = 0.065, but there was no difference between the FTD-ALS group and the cognitive group. The AAO in the atypical parkinsonism group was 68.3 (8.7), which was significantly older than the ALS group (mean difference 10.8 (95% CI: 1.7, 19.9), p = 0.021) but there was no difference compared with the other groups.

4. Discussion

We describe a novel mutation in the *TBK1* gene found in a patient with a diagnosis of nfvPPA, supported by clinical, neuropsychometric and neuroanatomical findings. No features of ALS were seen during the time the patient was followed up in clinic. This nonsense mutation causes a premature termination codon at position 683, which lies in the CCD2 region of *TBK1* (Freischmidt et al., 2017, Oakes et al., 2017). This region is known to bind to and facilitate the phosphorylation of *OPTN*, an important regulator of autophagy (Freischmidt et al., 2017, Morton et al., 2008, Ryan and Tumbarello, 2018). We propose that this mutation is pathogenic as the truncation of the protein at this position is likely to disrupt the phosphorylation of *OPTN* by *TBK1*, influencing downstream pathways. A previous study has shown disruption to the OPTN/TBK1 interaction in mutations located within the CCD2 region (Li et al., 2016), whilst other studies have shown that protein-truncating mutations in *TBK1* cause reduced TBK1 transcript and/or protein levels, indicative of pathogenicity (Pottier et al., 2015, van der Zee et al., 2017, Yu et al., 2019).

The phenotype of nfvPPA has been reported in a number of other cases previously, although only in 2 prior cases without features of a motor syndrome – other patients have additionally developed ALS, primary lateral sclerosis, CBS or PSP (Pottier et al., 2015., Caroppo et al., 2015, van der Zee et al., 2017, Hirsch-Reinshagen et al., 2019, Lamb et al., 2019). A smaller number of patients have been described

with an svPPA phenotype (Caroppo et al., 2015), although none have been reported with an lvPPA syndrome. These findings are of clinical importance in terms of potential causes of autosomal dominant PPA: *GRN* mutations are the most common cause of this but mutations in other FTD genes such as *C9orf72* and *MAPT* only very rarely cause PPA (Moore et al., 2020), and so one should include a search for a *TBK1* mutation in those who are *GRN*-negative. Neuroanatomically, as with *GRN* mutations, the pattern of atrophy is often asymmetrical, as described in this case and others (Caroppo et al., 2015, Hirsch-Reinshagen et al., 2019), where there is left more than right, and anterior more than posterior cortical involvement. In contrast, cases presenting with bvFTD commonly have asymmetrical right-side predominant atrophy (Van Mossevelde et al., 2016, Koriath et al., 2017).

A review of the phenotypes of patients with *TBK1* mutations reveals that ALS is the predominant clinical syndrome with three quarters of reported cases having either ALS or ALS combined with an FTD syndrome. Unusually, in the reported cognitive phenotype of FTD-ALS, there were as many cases of PPA (both nfvPPA and svPPA) as there were bvFTD (albeit small numbers in both groups). PPA-ALS, particularly svPPA-ALS is an uncommon phenotype (Greaves and Rohrer, 2019, Tan et al, 2019), and this finding suggests a role for TBK1 in the development of this overlap syndrome.

Atypical parkinsonism is a rare phenotype with only 4% of cases having either a CBS (2%) or PSP syndrome (2%). CBS is usually sporadic but rarely can be caused by mutations in *MAPT* or *GRN*, whilst PSP is almost always sporadic with *MAPT* mutations a very rare cause (Moore et al., 2020). Nonetheless, in patients with an autosomal dominant history of atypical parkinsonism, *TBK1* should be part of any atypical parkinsonism gene panel along with *MAPT* and *GRN*, and mutations in *TBK1* suspected if other family members have ALS (which would not be seen in *MAPT* or *GRN* mutations).

This is the first study to our knowledge to bring together data on AAO across different clinical phenotypes. Whilst numbers still remain small, data suggests earlier onset in pure ALS syndromes

compared with joint ALS-cognitive syndromes as well as pure cognitive or parkinsonian disorders. Future research will be helpful to understand whether there are differences in age at death and disease duration as well, as is seen in *C9orf72* expansions where ALS causes a shorter disease process and therefore earlier age at death (Moore et al., 2020).

In summary, we describe a novel *TBK1* mutation found in a patient presenting with nfvPPA. We propose that this mutation is pathogenic, leading to a truncated protein and affecting the ability of TBK1 to bind to OPTN. Clinical syndromes across the FTD-ALS-atypical parkinsonism spectrum have been reported, and so mutations in *TBK1* should always be kept in mind with these presentations, particularly in families where there are multiple different phenotypes.

Acknowledgements

We thank the research participants for their contribution to the study. The Dementia Research Centre is supported by Alzheimer's Research UK, Brain Research Trust, and The Wolfson Foundation. This work was supported by the NIHR Queen Square Dementia Biomedical Research Unit, the NIHR UCL/H Biomedical Research Centre and the Leonard Wolfson Experimental Neurology Centre (LWENC) Clinical Research Facility as well as an Alzheimer's Society grant (AS-PG-16-007) and the MRC UK GENFI grant (MR/M023664/1). JDR is supported by an MRC Clinician Scientist Fellowship (MR/M008525/1) and has received funding from the NIHR Rare Disease Translational Research Collaboration (BRC149/NS/MH). IS, MB and HB are supported by the UK Dementia Research Institute which receives its funding from DRI Ltd, funded by the UK Medical Research Council, Alzheimer's Society and Alzheimer's Research UK. MB is also supported by a Fellowship award from the Alzheimer's Society, UK (AS-JF-19a-004-517). IOCW is supported by the MRC Clinical Research Training Fellowship (MR/M018288/1). RS is supported by an Alzheimer's Research UK Clinical Research Training Fellowship (ARUK-CRF2017B-2). The GIF template database includes volumetric MRI scans from the University College London Genetic FTD Initiative (GENFI) study

(www.genfi.org.uk) which is funded by the Medical Research Council UK GENFI grant (MR/M023664/1).

Disclosure statement

The authors declare that they have no conflict of interest.

References

Ahmad, L., Zhang, S., Casanova, J., & Sancho-Shimizu, V. (2016). Human TBK1: A Gatekeeper of Neuroinflammation. *Trends in Molecular Medicine*.

Cardoso, M., Modat, M., Wolz, R., Melbourne, A., Cash, D., Rueckert, D., & Ourselin, S. (2015). Geodesic Information Flows: Spatially-Variant Graphs and Their Application to Segmentation and Fusion. *IEEE Transactions on Medical Imaging*, 34(9), 1976-1988.

Caroppo, P., Camuzat, A., De Septenville, A., Couratier, P., Lacomblez, L., Auriacombe, S., . . . Le Ber, I. (2015). Semantic and nonfluent aphasic variants, secondarily associated with amyotrophic lateral sclerosis, are predominant frontotemporal lobar degeneration phenotypes in TBK1 carriers. *Alzheimer's and Dementia: Diagnosis, Assessment and Disease Monitoring, 1*(4), 481-486.

de Majo, M., Topp, S., Smith, B., Nishimura, A., Chen, H., Gkazi, A., . . . Shaw, C. (2018). ALS-associated missense and nonsense TBK1 mutations can both cause loss of kinase function. *Neurobiology of Aging*.

Freischmidt, A., Müller, K., Ludolph, A., Weishaupt, J., & Andersen, P. (2017). Association of mutations in TBK1 with sporadic and familial amyotrophic lateral sclerosis and frontotemporal dementia. *JAMA Neurology*, 74(1), 110-113.

Freischmidt, A., Wieland, T., Richter, B., Ruf, W., Schaeffer, V., Müller, K., . . . Weishaupt, J. (2015). Haploinsufficiency of TBK1 causes familial ALS and fronto-temporal dementia. *Nature Neuroscience*, *18*(5), 631-636.

Gorno-Tempini, M., Hillis, A., Weintraub, S., Kertesz, A., Mendez, M., Cappa, S., . . . Grossman, M. (2011). *Classification of primary progressive aphasia and its variants*.

Greaves, C., & Rohrer, J. (2019). An update on genetic frontotemporal dementia. *Journal of Neurology*. Dr. Dietrich Steinkopff Verlag GmbH and Co. KG.

Hirsch-Reinshagen, V., Alfaify, O., Hsiung, G., Pottier, C., Baker, M., Perkerson, R., . . . Mackenzie, I. (2019). Clinicopathologic correlations in a family with a TBK1 mutation presenting as primary progressive aphasia and primary lateral sclerosis. *Amyotrophic Lateral Sclerosis and Frontotemporal Degeneration*.

Hu, Y., Zhang, J., Wu, X., Cao, L., Nie, P., & Chang, M. (2018). TANK-binding kinase 1 (TBK1) isoforms negatively regulate type I interferon induction by inhibiting TBK1-IRF3 interaction and IRF3 phosphorylation. *Frontiers in Immunology*, 9(JAN).

Jiao, B., Sun, Q., Yuan, Z., Wang, J., Zhou, L., Yan, X., . . . Shen, L. (2018). Rare TBK1 variants in patients with frontotemporal dementia and amyotrophic lateral sclerosis in a Chinese cohort 06 Biological Sciences 0604 Genetics. *Translational Neurodegeneration*, 7(1).

Koriath, C., Bocchetta, M., Brotherhood, E., Woollacott, I., Norsworthy, P., Simón-Sánchez, J., . . . Rohrer, J. (2017). The clinical, neuroanatomical, and neuropathologic phenotype of TBK1-associated frontotemporal dementia: A longitudinal case report. *Alzheimer's and Dementia: Diagnosis, Assessment and Disease Monitoring*, 6, 75-81.

Lamb, R., Rohrer, J., Real, R., Lubbe, S., Waite, A., Blake, D., . . . Morris, H. (2019). A novel TBK1 mutation in a family with diverse frontotemporal dementia spectrum disorders. *Cold Spring Harbor molecular case studies*, *5*(3).

Le Ber, I., De Septenville, A., Millecamps, S., Camuzat, A., Caroppo, P., Couratier, P., . . . Vercelletto, M. (2015). TBK1 mutation frequencies in French frontotemporal dementia and amyotrophic lateral sclerosis cohorts. *Neurobiology of Aging*, *36*(11), 3116.e5-3116.e8.

Li, F., Xie, X., Wang, Y., Liu, J., Cheng, X., Guo, Y., . . . Pan, L. (2016). Structural insights into the interaction and disease mechanism of neurodegenerative disease-associated optineurin and TBK1 proteins. *Nature Communications*, 7.

Moore, K., Nicholas, J., Grossman, M., McMillan, C., Irwin, D., Massimo, L., . . . Geschwind, D. (2020). Age at symptom onset and death and disease duration in genetic frontotemporal dementia: an international retrospective cohort study. *The Lancet Neurology*, 19(2), 145-156.

Morton, S., Hesson, L., Peggie, M., & Cohen, P. (2008). Enhanced binding of TBK1 by an optineurin mutant that causes a familial form of primary open angle glaucoma. *FEBS Letters*.

Oakes, J., Davies, M., & Collins, M. (2017). TBK1: a new player in ALS linking autophagy and neuroinflammation. *Molecular Brain*, 10(1), 1-10.

Pottier, C., Bieniek, K., Finch, N., van de Vorst, M., Baker, M., Perkersen, R., . . . Rademakers, R. (2015). Whole-genome sequencing reveals important role for TBK1 and OPTN mutations in frontotemporal lobar degeneration without motor neuron disease. *Acta Neuropathologica*, 130(1), 77-92.

Rademakers, R., Neumann, M., & MacKenzie, I. (2012). Advances in understanding the molecular basis of frontotemporal dementia. *Nature Reviews Neurology*, 8(8), 423-434.

Rohrer, J., & Warren, J. (2011). Phenotypic signatures of genetic frontotemporal dementia. *Current Opinion in Neurology*, 24(6), 542-549.

Ryan, T., & Tumbarello, D. (2018). Optineurin: A coordinator of membrane-associated cargo trafficking and autophagy. *Frontiers in Immunology*, *9*(*MAY*). Frontiers Media S.A.

Tan, R., Guennewig, B., Dobson-Stone, C., Kwok, J., Kril, J., Kiernan, M., . . . Halliday, G. (2019). The underacknowledged PPA-ALS: A unique clinicopathologic subtype with strong heritability. *Neurology*, *92*(12), E1354-E1366.

van der Zee, J., Gijselinck, I., Van Mossevelde, S., Perrone, F., Dillen, L., Heeman, B., . . . Testi, S. (2017). TBK1 Mutation Spectrum in an Extended European Patient Cohort with Frontotemporal Dementia and Amyotrophic Lateral Sclerosis. *Human Mutation*, *38*(3), 297-309.

Van Mossevelde, S., Van Der Zee, J., Gijselinck, I., Engelborghs, S., Sieben, A., Van Langenhove, T., . . . Salmon, E. (2016). Clinical features of TBK1 carriers compared with C9orf72, GRN and non-mutation carriers in a Belgian cohort. *Brain*, 139(2), 452-467.

Verheijen, J., van der Zee, J., Gijselinck, I., Van den Bossche, T., Dillen, L., Heeman, B., . . . Blesa, R. (2018). Common and rare TBK1 variants in early-onset Alzheimer disease in a European cohort. *Neurobiology of Aging*, *62*, 245.e1-245.e7.

Wilke, C., Baets, J., De Bleecker, J., Deconinck, T., Biskup, S., Hayer, S., . . . Synofzik, M. (2018). Beyond ALS and FTD: the phenotypic spectrum of TBK1 mutations includes PSP-like and cerebellar phenotypes. *Neurobiology of Aging*, 62, 244.e9-244.e13.

Yu, H., Yu, W., Luo, S., Yang, Y., Liu, F., Zhang, Y., . . . Wu, J. (2019). Association of the TBK1 mutation p.Ile334Thr with frontotemporal dementia and literature review. *Molecular Genetics and Genomic Medicine*, 7(3).

Figure 1. Structure of TBK1

The position of the novel mutation described here, Leu683X, is depicted by the red line and falls in the OPTN binding region (amino acids 661-729). KD, serine/threonine kinase domain; ULD, ubiquitin-like domain; CCD1, coiled-coil domain 1 (aka scaffold dimerization domain); CCD2, coiled-coil domain 2; OPTN, optineurin.

Figure 2. MRI imaging and target diagram of the patient

(A) T1 weighted images from a 3T MRI scan of the patient at 5.5 years disease duration. Top row: coronal sections; Bottom row: sagittal sections (on the left) and axial sections (on the right). Asymmetrical left greater than right hemisphere atrophy is seen with frontal, superior temporal and parietal involvement. (B) Target diagram showing atrophy seen in different brain regions. Segment length represents the regional volumes of the patient expressed as percentages of the mean volumes of an age-matched healthy control cohort. OFC, orbitofrontal cortex; DLPFC, dorsolateral prefrontal cortex; VMPFC, ventromedial prefrontal cortex; MED, medial; LAT, lateral; SUPRATEMP, supratemporal cortex; ANT, anterior; POST, posterior.

Table 1: Nonsense, deletion, frameshift and splice site *TBK1* mutations and their associated clinical phenotypes.

Associated clinical phenotypes shown as + if described for that mutation. In cases of FTD-ALS overlap, the individual FTD syndrome and ALS are also ascribed a + in the phenotype columns.

Table 2: Neuropsychometric results of the patient at baseline and follow-up.

NT, not tested; BMIPB, BIRT memory and information processing battery; VOSP, visual object and space perception battery. <5th percentile is usually considered normal.

Mutation			References	Phenotype								
Variant (cDNA)	Predicted	M. Andrew Pro-	References									
NM_013254.3	protein change	Mutation alias		bvFTD	nfvPPA	svPPA	CBS	PSP	FTD-ALS	ALS		
	Kinase domain											
c.4C>T	p.Q2*	Q2*	S3, S4, S8, S24, S27	+						+		
c.86delA	p.K29Rfs*15	K29fs	S24		+			+				
c.176dupT	p.L59Ffs*16	L59fs	S20							+		
c.228+1G>A	p.K30_E76del	K30_E76del	S5, S24	+					+	+		
c.236_238delCAA	p.T79del	T79del	S4, S5, S8, S24, S26	+					+	+		
c.253_255delATT	p.l85del p.V97Ffs*2	l85del V97fs	\$27 \$24							+		
c.288delT c.349C>T	p.V97FIS 2 p.R117*	R117*	S3, S8, S19, S24	+	+				+	+		
c.358+2T>C	p.T77Wfs*4	T77fs	S6, S17						т	+		
c.379C>T	p.R127*	R127*	S24							+		
c.467_468delCA	p.T156Rfs*6	T156fs	S2, S14		+		+		+	+		
c.499_501delGAT	p.D167del	D167del	S8, S24, S25							+		
c.540+1G>A	p.V120Afs*3	V120fs	S3							+		
c.555T>A	p.Y185*	Y185*	S6, S17							+		
c.583C>T	p.Q195*	Q195*	S6							+		
c.621dupT c.684dupT	p.G208Wfs*15 p.R229*	G208fs R229*	S6 S13							+		
c.762_763delTG	p.N254Kfs*4	N254fs	S5		+				+	+		
c.790_791insACAG	p.P264Hfs*24	P264fs	S6		7				т	+		
c.830delT	p.T278Pfs*33	T278fs	\$7							+		
c.834_841delCCCCTGTT	p.P279Cfs*5	P279fs	S3							+		
	•	Ubiqui	tin-like domain		•	•	•	•	•	•		
c.958delA	p.T320Qfs*40	T320fs	S6							+		
c.992+1G>A	p.G272_T331del	G272_T331del (G>A)	S3, S4, S30	+	+				+	+		
c.992+1G>T	p.G272_T331del	G272_T331del (G>T)	S5, S8, S24, S25	+					+			
c.1069C>T	p.R357*	R357*	S3, S4, S22							+		
c.1192delT	p.S398Pfs*11	S398fs	s8, S24, S25		1			1				
c.1192del1	p.9396FIS 11	P400fs	S15, S29							+		
0.1100dcio	p.i 400Ei3 3		-coil domain 1		l							
c.1267_1268delTG	p.C423Lfs*25	C423fs	S3							+		
c.1318C>T	p.R440*	R440*	S3, S6, S14						+	+		
c.1330C>T	p.R444*	R444*	S0, S3, S6, S23						+	+		
c.1335G>A	p.W445*	W445*	S24		+		+					
c.1340+1G>A	p.A417*	A417*	S6, S24	+						+		
c.1349_1352delTTAA	p.l450Kfs*15	1450fs	S6							+		
c.1385_1388CAGA c.1387_1388delGA	p.T462Kfs*3 p.E463Sfs*13	T462fs E463fs	S21, S24 S3						+	+		
c.1414delA	p.E4633is 13 p.I472Sfs*8	1472fs	S10							+		
c.1432delA	p.T478Lfs*2	T478fs	S0							+		
c.1436_1437delTG	p.V479Efs*4	V479fs	\$6							+		
c.1445_1446delAT	p.Y482*	Y482* (1445_1446del)	S13							+		
c.1446T>G	p.Y482*	Y482* (1446T>G)	S2, S14			+			+	+		
c.1496C>G	p.S499*	S499*	S3							+		
c.1501_1502insAA	p.I501Kfs*7	1501fs	S3							+		
c.1551_1552insTT	p.S518Lfs*32	S518fs	S8, S24, S25							+		
c.1644-1G>A c.1653_1654insA	p.N548Kfs*5	N548fs L552fs	S18 S3							+		
c.1653_1654InsA c.1760+1G>C	p.L552Tfs*23 p.R574Sfs*11	R574fs	\$3 \$3							+		
c.1760+163C	p.K3743IS 11	L613*	S6					1		+		
c.1852_1854delGAA	p.E618del	E618del	S13							+		
c.1869_1875delGCTTCAT	p.M623lfs*9	M623fs	S4							+		
c.1887_1890delGTTA	p.Q629Hfs*4	Q629fs	S3, S4							+		
c.1928_1930delAAG	p.E643del	E643del	S3, S4, S5, S6, S8, S17,	+				+	+	+		
c.1959+1 1959+2dupGT		IVS18+1_+2dup	S24, S25, S27, S28 S9			+		-	+			
c.1959+1_1959+2dupG1 c.1960-2A>G	p.L654Vfs*18	L654fs	S2, S14		+	+		 	+	+		
c.1963C>T	p.Q655*	Q655*	S2, S14 S2, S14		'	+			+	+		
22007	Coiled-coil domain 2											
c.2040dupT p.N681* N681* S13 + + +												
c.2048T>G	p.L683*	L683*	This paper		+							
c.2063_2064delTT	p.L688Rfs*14	L688fs	S 9	+						+		
c.2070delG	p.M690lfs*4	M690fs	S1							+		
c.2099_2100delTG	p.V700Gfs*2	V700fs	S16							+		
c.2107G>T	p.E703*	E703*	S12	+	+		+		+	+		
c.2115_2127delCTGAAAATAACCA	p.E706Ffs*2	E706fs	S0, S11	+	1	1				+		
c.2138+2T>C	p.M690_R713del	M690_R713del	S6		l				l	+		

Test		1 st visit	2 nd visit		
Age at testing		69	70		
General intellectual ability					
Mini-Mental State Examinati	on (/30)	NT	25		
WAIS-III Verbal IQ		NT	54		
WAIS-III Performance IQ		NT	75		
Verbal memory					
Recognition Memory Test fo	r Words	NT	10-25 th percentile		
Visual Memory					
Topographical Recognition N	Memory Test	10 th percentile	25-50 th percentile		
Language					
Oldfield Naming Test (/30)		23	5		
Sentence repetition (% corre	ect)	20%	0%		
Single word repetition	1-syllable (% correct)	100%	40%		
	2-syllables (% correct)	82%	30%		
	3-syllables (% correct)	NT	10%		
Test of Reception of Gramm	ar (/40)	NT	27		
Concrete Synonyms Test (/2	25)	NT	15		
Praxis					
Limb praxis (% correct)		NT	60%		
Orofacial praxis (% correct)		NT	25%		
Visuoperceptual and visuo	ospatial skills				
VOSP Shape Detection		>5 th percentile	>5 th percentile		
VOSP Position Discrimination	on	>5 th percentile	>5 th percentile		
Executive function and pro	ocessing speed				
Letter fluency (S words in 1		4	1		
Category fluency (Animals in	1 minute)	5	2		
Trail Making Test Part A		10-25 th percentile	10-25 th percentile		
Weigl Sorting Test		<5 th percentile	<5 th percentile		

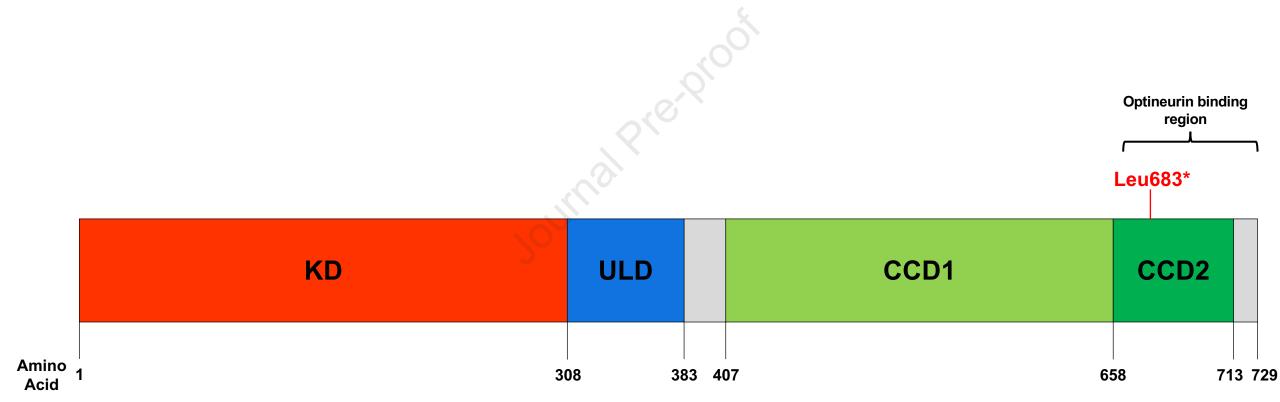

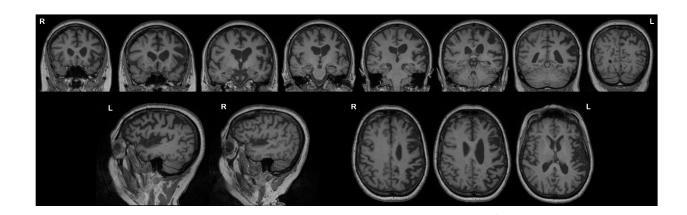

John Rein Pre-Problem 1900 Pre-Problem 1

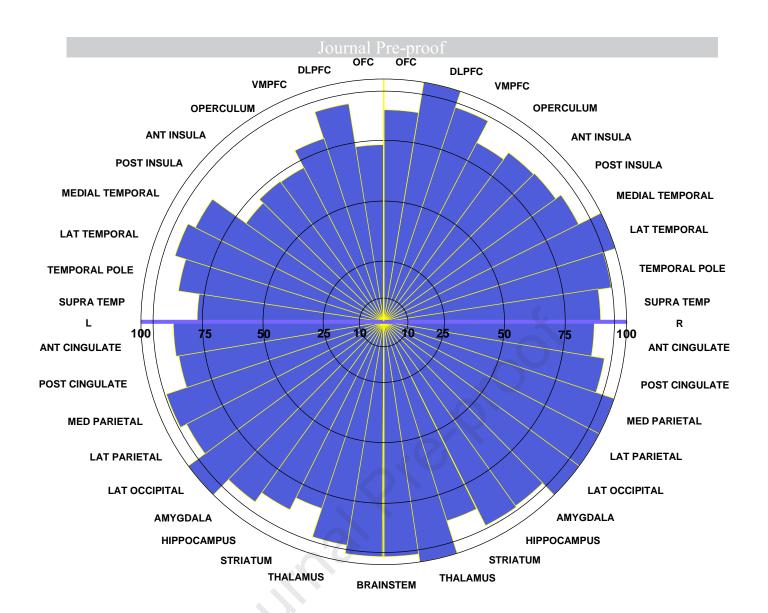

Highlights

- Novel TBK1 mutation, L683*, is a probable pathogenic mutation in a case of FTD
- L683* lies in the optineurin binding region, disrupting downstream pathways
- TBK1 mutations are found across the entire FTD-ALS-atypical parkinsonism spectrum
- TBK1 mutations cause differing ages of onset depending on clinical presentation

Verification

- 1. All authors disclose that:
- a) There are no actual or potential conflicts of interest.
- b) None of the authors' institutions have contracts relating to this research through which it or any other organization may stand to gain financially now or in the future.
- c) None of the authors or their institutions hold any other agreements that could be seen as involving a financial interest in this work.
- 2. Funding for this work (as detailed in acknowledgements) is as follows: The Dementia Research Centre is supported by Alzheimer's Research UK, Brain Research Trust, and The Wolfson Foundation. This work was supported by the NIHR Queen Square Dementia Biomedical Research Unit, the NIHR UCL/H Biomedical Research Centre and the Leonard Wolfson Experimental Neurology Centre (LWENC) Clinical Research Facility as well as an Alzheimer's Society grant (AS-PG-16-007) and the MRC UK GENFI grant (MR/M023664/1). JDR is supported by an MRC Clinician Scientist Fellowship (MR/M008525/1) and has received funding from the NIHR Rare Disease Translational Research Collaboration (BRC149/NS/MH). IS, MB and HB are supported by the UK Dementia Research Institute which receives its funding from DRI Ltd, funded by the UK Medical Research Council, Alzheimer's Society and Alzheimer's Research UK. MB is also supported by a Fellowship award from the Alzheimer's Society, UK (AS-JF-19a-004-517). IOCW is supported by the MRC Clinical Research Training Fellowship (MR/M018288/1). RS is supported by an Alzheimer's Research UK Clinical Research Training Fellowship (ARUK-CRF2017B-2). The GIF template database includes volumetric MRI scans from the University College London Genetic FTD Initiative (GENFI) study (www.genfi.org.uk) which is funded by the Medical Research Council UK GENFI grant (MR/M023664/1).
- 3. All authors verify that the data contained in the manuscript being submitted have not been previously published, have not been submitted elsewhere and will not be submitted elsewhere while under consideration at Neurobiology of Aging.
- 4. All appropriate approval and procedures were used concerning human subjects and animals.
- 5. All authors have reviewed the contents of the manuscript being submitted, approve of its contents and validate the accuracy of the data.