

Longitudinal patterns of leukoaraiosis and brain atrophy in symptomatic small vessel disease

Christian Lambert, Philip Benjamin, Lawrence, Andrew J. Lawrence, Thomas R. Barrick and Hugh S. Markus

Cerebral small vessel disease is a common condition associated with lacunar stroke, cognitive impairment and significant functional morbidity. White matter hyperintensities and brain atrophy, seen on magnetic resonance imaging, are correlated with increasing disease severity. However, how the two are related remains an open question. To better define the relationship between white matter hyperintensity growth and brain atrophy, we applied a semi-automated magnetic resonance imaging segmentation analysis pipeline to a 3-year longitudinal cohort of 99 subjects with symptomatic small vessel disease, who were followed-up for ≥1 years. Using a novel two-stage warping pipeline with tissue repair step, voxel-by-voxel rate of change maps were calculated for each tissue class (grey matter, white matter, white matter hyperintensities and lacunes) for each individual. These maps capture both the distribution of disease and spatial information showing local rates of growth and atrophy. These were analysed to answer three primary questions: first, is there a relationship between whole brain atrophy and magnetic resonance imaging markers of small vessel disease (white matter hyperintensities or lacune volume)? Second, is there regional variation within the cerebral white matter in the rate of white matter hyperintensity progression? Finally, are there regionally specific relationships between the rates of white matter hyperintensity progression and cortical grey matter atrophy? We demonstrate that the rates of white matter hyperintensity expansion and grey matter atrophy are strongly correlated (Pearson's R = -0.69, $P < 1 \times 10^{-7}$), and significant grey matter loss and whole brain atrophy occurs annually (P < 0.05). Additionally, the rate of white matter hyperintensity growth was heterogeneous, occurring more rapidly within long association fasciculi. Using voxel-based quantification (family-wise error corrected P < 0.05), we show the rate of white matter hyperintensity progression is associated with increases in cortical grey matter atrophy rates, in the medial-frontal, orbito-frontal, parietal and occipital regions. Conversely, increased rates of global grey matter atrophy are significantly associated with faster white matter hyperintensity growth in the frontal and parietal regions. Together, these results link the progression of white matter hyperintensities with increasing rates of regional grey matter atrophy, and demonstrate that grey matter atrophy is the major contributor to whole brain atrophy in symptomatic cerebral small vessel disease. These measures provide novel insights into the longitudinal pathogenesis of small vessel disease, and imply that therapies aimed at reducing progression of white matter hyperintensities via end-arteriole damage may protect against secondary brain atrophy and consequent functional morbidity.

- 1 Neurosciences Research Centre, Cardiovascular and Cell Sciences Research Institute, St George's University of London, SW17 0RE, UK
- 2 Department of Radiology, Charing Cross Campus, Imperial College NHS Trust, London W6 8RP, UK
- 3 Stroke Research Group, Division of Clinical Neurosciences, University of Cambridge, CB2 0QQ, UK

Correspondence to: Dr Christian Lambert, Neurosciences Research Centre, Cardiovascular and Cell Sciences Research Institute, St George's University of London, SW17 0RE, UK E-mail: clambert112358@gmail.com

Keywords: small vessel disease; atrophy; longitudinal; voxel-based quantification; white matter hyperintensities **Abbreviations:** CADASIL = cerebral autosomal-dominant arteriopathy with subcortical infarcts and leukoencephalopathy; FLAIR = fluid-attenuated inversion recovery; SPM = Statistical Parametric Mapping; TPM = Tissue Probability Map; WMH = white matter hyperintensities

Introduction

Cerebral small vessel disease is a group of heterogeneous disorders that affect the small vessels of the brain (Pantoni, 2010). Small vessel disease is characterized by typical radiological changes on MRI including white matter hyperintensities (WMH), lacunar infarcts, cerebral microbleeds and brain atrophy (Gouw et al., 2011), and is associated with vascular risk factors, particularly hypertension (Jeerakathil et al., 2004). Small vessel disease is a highly prevalent disease that increases with age (De Leeuw et al., 2001), and is part of a clinical spectrum that ranges from asymptomatic disease detected on brain imaging in healthy adults through to extensive WMH and lacunar infarct in vascular dementia (Pantoni, 2010; Patel and Markus, 2011).

WMHs, best observed on T2-weighted magnetic resonance images, are one of the conventional MRI markers of small vessel disease (Gouw et al., 2011). However, ex vivo correlates of these high signal regions reveal a spectrum of pathophysiological processes including white matter demyelination and rarefaction through to axonal loss and gliosis (Braffman et al., 1988; Munoz et al., 1993; Gouw et al., 2011). Many of these changes are thought to have an ischaemic pathogenesis (Fernando et al., 2006). The arterial supply to deep white matter regions is via long penetrating arteries that originate at the pial surface, and then travel up to 5 cm with myelinated axons to irrigate deep white matter structures (Pantoni and Garcia, 1997). These end arterial regions form watershed areas that are particularly prone to ischaemic damage in response to changes in cerebral blood flow. Functionally, the rate of WMH progression is associated with decline in verbal IQ (Garde et al., 2005) and executive function (Debette and Markus, 2010), and is a predictor of future stroke (Yamauchi et al., 2002) and non-Alzheimer's dementia (Steffens et al., 2007) risk. Consequently, WMH volume has also been proposed as a clinically relevant disease marker that can be pharmacologically modulated, and has been proposed as an end point in clinical trials (Dufouil et al., 2005).

Previous studies have demonstrated that increasing small vessel disease is associated with increases in both WMH volume and brain atrophy (Godin et al., 2009; Nitkunan et al., 2011; Patel and Markus, 2011). In particular, the brain atrophy predominantly affects the cortical grey matter (Du et al., 2005) and has been shown to correlate with cognitive impairment (Nitkunan et al, 2011; Jokinen et al., 2012) and gait decline (de Laat et al., 2012). However, whether the observed vascular lesions independently cause secondary brain atrophy, and if so how this process is mediated, remain open questions (Appelman et al., 2009; Wardlaw et al., 2013). Several possibilities have been proposed: it maybe that the brain atrophy is due to white matter damage leading either to subsequent downstream denervation (O'Sullivan et al., 2001), or a result of volumetric loss of white matter constituents such as myelin, axons, and oligodendrocytes (Appelman et al., 2009). Alternatively, intrinsic cortical disease due to processes such as cortical microinfarcts (Smith et al., 2012) may cause cortical grey matter atrophy. Furthermore data on regional variation in the longitudinal rates of atrophy related to rate of WMH progression are lacking, casting uncertainty on the nature and direction of the association between WMH and brain atrophy (Appelman et al., 2009). If a 'disconnection phenomenon' due to white matter denervation does play a role in brain atrophy, one might expect a relationship between the rates of WMH progression and regional cortical grey matter atrophy. In addition, white matter lesions are known to be spatially heterogenous (Artero et al., 2004; DeCarli et al., 2005), progressing at different rates in different cortical locations. Precise mapping of the longitudinal rate of WMH growth would be expected to provide further clues into the underlying pathophysiological process.

To better define the relationship between WMH growth and brain atrophy we developed a 3D spatial model of WMH progression in cerebral small vessel disease, and generated WMH rate maps to show the rate of WMH expansion within each voxel. We used these to characterize the spatial progression of small vessel disease WMH in a prospective longitudinal cohort of individuals with symptomatic small vessel disease (defined as having suffered a prior clinical lacunar syndrome), and determine its association with brain atrophy using whole brain, semiautomated, morphometric techniques. First, we aimed to demonstrate the relationship between the rates of WMH growth and brain atrophy. Secondly, previous studies using region of interest based analysis have shown that the rate of WMH accumulation is non-uniform and more rapid in the fronto-parietal regions. Using the 3D voxelby-voxel rate maps we define the characteristic pattern of WMH accumulation, and use statistical analysis to identify regions of WMH growth that are correlated with the rate of brain atrophy.

Materials and methods

Subjects

Patients in the SCANS (St George's Cognition and Neuroimaging in Stroke) cohort were studied. This prospective longitudinal study recruited 121 subjects with symptomatic

1138 | BRAIN 2016: 139; 1136–1151 C. Lambert et al.

small vessel disease and followed them up longitudinally. Recruitment was from acute stroke units or outpatient stroke clinics in three hospitals covering a contiguous catchment area in South London (St George's, King's College and St Thomas' Hospitals). Inclusion criteria comprised a clinical lacunar syndrome (Bamford *et al.*, 1987) with an anatomically corresponding lacunar infarct in addition to evidence of confluent leukoaraiosis (modified Fazekas grade ≥ 2; Fazekas *et al.*,

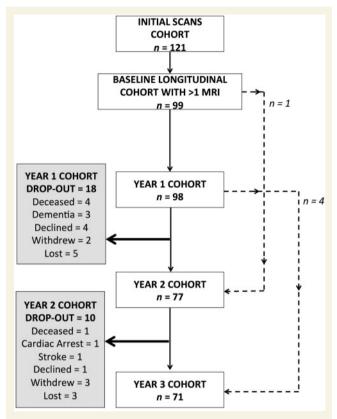

Figure I Longitudinal cohort flow chart. Flow chart demonstrating the changes in annual cohorts and reasons for subject dropout at each time point. Dashed lines: one subject attended the baseline, missed the Year I scan but attended Year 2 onwards. Four subjects missed their Year 2 follow-up but attended all other time points (baseline, Years I and 3).

1993; Hassan *et al.*, 2003) on MRI. Exclusion criteria were: any cause of stroke mechanism other than small vessel disease, other major CNS disorders, major psychiatric disorders, any other cause of white matter disease, contraindications to MRI, or non-fluent in English. Patients were studied at least 3 months after their last stroke. All subjects provided written consent, and the study was approved by the local ethics committee.

Subjects were invited annually for repeated cognitive testing and MRI scanning. Recruitment began in December 2007 and ended in August 2010. MRI scanning began in January 2008 and was completed in October 2013. In this analysis follow-up data to 3 years were used, providing a maximum of four datasets per individual. Of these, 99 subjects returned at one or more time-points: 98 at Year 1, 77 at Year 2 and 71 at Year 3. One subject attended the baseline and missed the Year 1 follow-up, but attended all subsequent sessions. Four subjects missed the Year 2 follow-up, but subsequently attended at Year 3. These are summarized with the reasons for dropout in Fig. 1, and a detailed breakdown of the demographics is provided in Table 1. Additionally, over the period reported there were three new clinical strokes, two lacunar and one cortical haemorrhage. Intercerebral haemorrhage was a predefined end-point and the patient was withdrawn from the study. The two lacunar stroke cases were allowed to remain in the study, as stated in the protocol, although one subsequently withdrew due to disability. All available longitudinal data (n = 99) were used for analysis.

Image acquisition

All magnetic resonance images were acquired using the Signa HD 1.5 T Magnetic Resonance Scanner (General Electric) at St George's, University of London. The maximum gradient amplitude was 33 mTm $^{-1}$ and a proprietary 8-channel head coil was used. All subjects were placed in the head coil and an alignment marker was used at the nasal bridge. Velcro straps and foam pads were used where possible to minimize head movement. Whole brain T_1 -weighted and fluid-attenuated inversion recovery (FLAIR) images were acquired for each subject using the following protocol: (i) FLAIR sequence: repetition time/echo time/inversion time = 9000/130/2200 ms, field of view = 240 × 240 mm 2 , matrix = 256 × 192, 28 axial slices of 5-mm thickness providing a final image

Table | Summary of cohort demographics at each time point

	Time point				
	Baseline	Year I	Year 2	Year 3	Average
n	99	98	77	71	-
Age at time point (years)	68.9 (9.98)	69.97 (10.14)	70.71 (9.24)	71.71 (9.24)	70.17 (9.70)
Female	33 (33%)	33 (34%)	26 (34%)	26 (37%)	30 (34%)
Male	66 (67%)	65 (66%)	51 (66%)	45 (63%)	57 (66%)
Hypertension	92 (93%)	91 (93%)	71 (92%)	66 (93%)	80 (93%)
Hypercholesterolaemia	85 (86%)	84 (86%)	65 (84%)	62 (87%)	74 (86%)
Current smoker	21 (21%)	21 (21%)	16 (21%)	15 (21%)	18 (21%)
Ex-smoker	34 (34%)	33 (34%)	25 (33%)	22 (31%)	29 (33%)
Diabetes	19 (19%)	19 (19%)	18 (23%)	17 (24%)	18 (21%)

resolution of $0.47 \times 0.47 \times 5$ mm; and (ii) spoiled gradient echo recalled T₁-weighted (SPGR) 3D coronal sequence: repetition time/echo time = 11.5/5 ms, field of view = 240×240 mm², matrix = 256×192 , flip angle = 18° , 176 coronal slices of 1.1-mm thickness providing a final image isotropic resolution of 1.1 mm.

Preprocessing

Initially the raw DICOMs were imported using Statistical Parametric Mapping 8 (SPM8) software (http://www.fil.ion. ucl.ac.uk/spm/software/spm8/), and each image checked to ensure a common orientation. The T₁-weighted and FLAIR images were aligned using an affine co-registration in SPM for each individual, before being co-registered to MNI orientation and reslicing to 1 mm isotropic voxel resolution in subject space using fourth degree b-spline interpolation.

Definitions

The longitudinal pipeline involved working principally in four separate image spaces and exploited a two step-warping procedure to characterize the temporal changes. For reference, the main terminology and space definitions have been provided in Supplementary Fig. 1.

Segmentation

The segmentation steps were adapted and optimized to our study population as described in Lambert et al. (2015), but are fully summarized below for reference. In essence, the adapted segmentation pipeline consisted of four steps. First, a group average template was created and the T₁-weighted and FLAIR images were warped to this space. Second, the warped T₁-weighted and FLAIR images were used to create population-specific tissue probability maps (TPMs). Third, the new TPMs were used to resegment the native images creating grey matter, white matter, CSF and WMH tissue classes. These were then combined with the manually defined lacune regions of interest, resulting in five tissue classes per individual. Finally, a tissue repair step was performed to generate repaired grey matter, white matter and CSF maps for each individual dataset. Description of the subsequent longitudinal warping procedure that uses all the segmented tissue maps will be detailed separately after the segmentation steps. Figure 2 summarizes the principle segmentation steps (two and three detailed above) and the subsequent longitudinal two stage warping procedure. Technical details for the generation of population-specific TPMs may be found in Lambert et al., (2013). Additional details for each step have been provided in the Supplementary material. For clarity, SPM8 New Segment was used to develop and apply the segmentation pipeline (as this version was available during initial methodological development) but with customized TPMs generated from our data rather than default SPM TPMs. SPM12 was available for our later analysis and was used for all subsequent longitudinal warping (via the new 'Shoot' toolbox) and statistical analysis.

Step I: Create initial group average space

Initially the native space T₁-weighted images were segmented into grey matter, white matter and CSF tissue classes using the unified segmentation ('New Segment') within SPM8 (Ashburner and Friston, 2005). These segmentations were registered to a common group-average 1 mm isotropic voxel template image using a diffeomorphic registration algorithm (Ashburner and Friston, 2011), and the T₁-weighted and FLAIR images warped to this space. These images were skull-stripped using the warped segmentations at a tissue probability threshold of 0.1, and manually checked and corrected where necessary.

Step 2: Create population-specific tissue probability maps

Population-specific TPMs were created for three tissue classes (grey matter, white matter and CSF) using the warped, skullstripped T₁-weighted images and a Modified Mixture of Gaussians algorithm to account for anatomical features specific to the study cohort, such as larger ventricles. Using the warped skull-stripped FLAIR and T₁-weighted images, TPMs were generated for the WMHs using a Modified Multivariate Mixture of Gaussians (Lambert et al., 2013). These TPMs then replaced the default maps supplied by SPM in the New Segment pipeline.

Step 3: Re-segmenting the native space images

The new TPMs were used to resegment the native space structural images into grey matter, white matter, CSF and WMH. The central corpus callosum and fornix were excluded from the WMH segmentation by masking with a group average mask. This was performed to reduce the regional variation of voxel intensities in these structures that cause frequent tissue misclassification. The WMH segmentations were binarized at a manually determined threshold for each individual. This threshold was determined by overlaying the segmentations onto the corresponding FLAIR images using ITK-SNAP version 2.2.0 (www.itksnap.org) (Yushkevich et al., 2006), to ensure each individual WMH map accurately defined the spatial extent of the lesions. This step was performed independently by two raters (C.L. and E.Z.), and inter- and intra-rater reliability metrics checked using 10 randomly selected scans across all time points, duplicated to provide a total set of 20 scans per rater, each set randomly reordered for each rater to avoid any sequence bias. Both raters were blinded with respect to subject and time-point of each scan. Each binary map was further checked and corrected where necessary using ITK-SNAP. The WMH manual refinement removed areas of missegmentation that were apparent in some areas with similar voxel intensity profiles to WMHs, and was most often required in the hippocampus and posterior insula. This step did not alter the contours or extent of the automatically delineated WMH lesions. Areas of lacunar infarction were manually identified on native space T₁-weighted images using published criteria (Benjamin et al., 2014). This was aided by overlaying CSF segmentations on corresponding FLAIR images to identify regions of misclassification. Regions were segmented using a space-filling algorithm in ITK-SNAP, using voxel intensity thresholds (set to between 350 and 500) with 500 iterations. These results were visually checked and manually refined where necessary. This step was performed independently by two raters (C.L. and P.B.), and inter- and intra-rater reliability checked using 20 randomly selected scans across all time points, as detailed above. Again

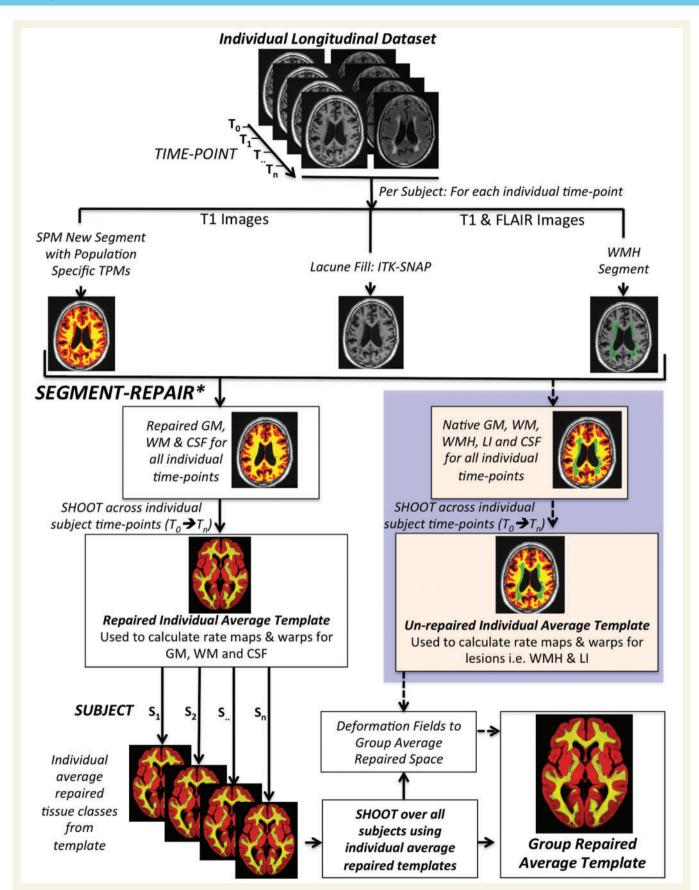

Figure 2 Summary of the longitudinal preprocessing pipeline. *The tissue repair step is outlined in the methods and detailed further in Lambert et al. (2015). GM = grey matter; WM = white matter; LI = lacunar infarct.

the raters were blinded to the subject and time-point of each scan.

Step 4: Tissue repair

One of the problems associated with segmenting brains with WMH and lacunar infarct is that regions of damage can be misclassified into erroneous tissue types due to changing tissue intensity profiles as a result of pathology, Regions of WMH are often classed as grey matter, and gliosis within lacunar infarct as CSF, in a standard segmentation result from SPM8. This misclassification will cause inaccuracies when warping the segmentations together to a group average template, and impair the ability to accurately map areas of damage to a common space. For example, a region of gliosis caused by a lacune in the head of the caudate would be warped with the CSF tissue class into the adjacent lateral ventricle. To overcome this limitation a segmentation repair step was undertaken. The WMH binary maps were used to identify brain regions that should be classed as white matter. These regions were subsequently corrected in the corresponding white and grey matter segmentations, by zeroing the WMH regions in grey matter, and adding them to white matter. As lacunar infarct may cross tissue boundaries they were mapped to the initial group average space and the TPMs were used to define the most likely tissue class in the lacunar infarct regions over all time-points. This was then used to reclassify the native grey matter, white matter and CSF maps.

To further improve the segmentations, each baseline T₁weighted image was processed using the recon-all pipeline in Freesurfer (version 5.0; Fischl et al., 2002). The resultant parcellation image was binarized and combined with the repaired segmentations to create an individual brain mask. Each mask was then manually checked in ITK-SNAP to remove any erroneously classified brain voxels around the margins of the skull and dura. Copies of individual baseline brain masks were then co-registered using SPM12 to all future time points using the corresponding T₁-weighted images. The final brain mask for each time point was then used to remove any erroneously classified grey and white matter voxels in the segmentations and these were included in the CSF images. At each time point, the final result was visualized and, if necessary, the masks were further refined manually.

For each scan, the unrepaired segmentations were used to calculate tissue volumes. The WMH, lacunar infarct, total cerebral volume (defined as the sum of grey matter, white matter and WMH at a tissue probability threshold ≥ 0.2) and total intracranial volume (defined as total cerebral volume plus the CSF volume at a set tissue probability threshold ≥ 0.2 , constrained by the final brain inclusion mask) were calculated in mm³.

Reliability metrics were calculated as per Dunn et al. (2013). The inter-rater reliability metrics were calculated using the mean values for each rater. Good measures of reliability were obtained for the MRI measures that needed manual refinement. For WMHs, the inter-rater reliability metrics were: standard error of mean (SEM) = 247 mm³, mean variability = 7.78% [standard deviation (SD) = 3.03%], Pearson's intra-class correlation coefficient = 0.98. The intra-rater reliability metrics were: SEM = 187 mm³, mean variability = 5.57% (SD = 3.99%), Pearson's intraclass correlation coefficient = 0.99. For lacunar infarct, the inter-rater reliability metrics were: SEM = 3 mm³, mean variability = 7.93%

(SD = 4.89%), Pearson's intra-class correlation coefficient = 0.99. The corresponding intra-rater reliability metrics were: $SEM = 2 \text{ mm}^3$, mean variability = 4.32% (SD = 4.19%), Pearson's intraclass correlation coefficient = 0.99. There were no significant differences between the volumes measured by the two raters.

Longitudinal warping pipeline

To calculate longitudinal volumetric changes in small vessel disease and to enable statistical analysis regardless of the number of time points, we developed a two-stage warping pipeline by adapting the available SPM framework (Fig. 2) that first warped each subject to an individual average template that represents the average mid-point brain. This step provides a voxel-wise trajectory, based on the non-linear deformations to the average individual brain, for each time point. These are expressed as divergence maps (for each time point) in SPM as detailed below. To create a 'rate map' we performed a voxel-wise linear fit between the divergence maps, using the time between scans as the basis (Ashburner and Ridgway, 2012). These individual rate maps show the relative speed of tissue expansion or contraction for every voxel in the brain per year and were used for analysis.

Step 1: Individual average space

Initially for each individual, the five tissue type maps (grey matter, white matter, CSF, WMH and lacunar infarct), and all available time points (between two and four per subject) were warped to an individual average template using the Shoot toolbox in SPM12. This produced Jacobian determinant, warp and velocity fields for each time-point in addition to the individual average tissue template images. The velocity fields were used to calculate divergence maps using the inbuilt SPM12 function spm_shoot_divergence. For each voxel, the divergence maps quantify the diffeomorphic distance between the subject time point image from the average image, and represent the amount of expansion or contraction required to warp it to the average image. For each voxel, across all divergence maps for an individual, a linear fit was calculated with respect to the time between scans to generate a single 'rate map' for each subject. These steps were then repeated using the three repaired tissue classes to produce a repaired individual average image and a rate map for each corrected tissue type.

Step 2: Group average space

Individual repaired average tissue class templates were generated by the longitudinal warping in Step 1. In Step 2, the three average tissue classes for each individual were used in the Shoot pipeline to provide deformations to a group average space.

Longitudinal analysis

For each subject, the following images from individual average space were warped to the group average template: grey matter template, white matter template, WMH template, lesion rate maps and repaired rate maps. Each of the warped tissue classes was multiplied by the warped rate maps (WMH by lesionedrate images, grey matter and white matter by repaired-rate images). These unsmoothed images were used to produce the

group average rate images for each tissue class, reflecting the average expansion and atrophy across the whole brain in the entire cohort. Because the distribution of WMH was variable over the cohort, a normalized average WMH rate map was also calculated by dividing the sum of all the warped WMH rates by the sum of all warped binarized WMH maps i.e. for each voxel only data from individuals where a specific voxel contains a lesion, rather than over the entire group, were used to generate an average for that point.

To statistically analyse the tissue-specific rate maps, a voxel-based quantification approach was adopted (Draganski *et al.*, 2011). Specifically the rate maps for WMH and repaired grey matter were treated as parameter maps, and the combined weighting/smoothing procedure described in Draganski *et al.* (2011) used to produce warp-weighted average images. These avoid the parameter value changes caused by the necessary Gaussian smoothing in standardized space and have previously been used in a similar fashion for cortical thickness parameter maps (Hutton *et al.*, 2009). In this work, the grey matter and WMH warp-weighted average rate maps were smoothed using a 6 mm full-width at half-maximum Gaussian kernel.

Whole brain volumetric MRI parameters

Total cerebral volume, grey matter, white matter, lacunar infarct, and WMH volumes were calculated for each individual and used to calculate percentage change from baseline and annualized rate of volumetric change. For each MRI parameter annualized rate of change was calculated from all available time points (e.g. time in years from baseline) using a least squares linear fit in MATLAB 2013a. These were calculated both using each time point cohort (i.e. only taking data from baseline to the corresponding time-point) to assess how these measures changed as the cohort declined due to dropout, and also using the entire population over all available time points to generate a single summative measure.

Statistical data analysis

All analyses were performed in MATLAB 2013a unless specified, and the data were grouped either according to time-point or outcome as specified. Tests between time points used a one-tailed test given the *a priori* expectation that brain volumes decline and lesioned tissue increases with time, whereas all other t-tests were two-tailed. Data distributions were assessed using histograms. The normally distributed data were explored initially using an ANOVA, and if significant a two-sample t-test was used to examine differences between groups. Non-parametric data were tested using a Kruskal-Wallis test. Pearson's correlation was used to calculate correlation coefficients (r). Results significant at P < 0.05 were reported.

Statistical image analysis

All analysis was performed in SPM12. All group analyses were performed in the population optimized group average space. The objective was to identify regions where the rate of grey matter atrophy and WMH growth were significantly correlated with one another. To achieve this, the warp-weighted average rate maps (grey matter and WMH) were analysed using

multiple regression models in SPM. The dependent variables were the average whole brain rate values (as specified in the 'Whole brain volumetric MRI parameters' section) for either grey matter or WMH. Confounding variables were baseline age, lacunar infarct volume, total intracranial volume and gender. In models using the grey matter rate maps, the baseline WMH volumes were also included as a confounding covariate.

The first multiple regression model tested the grey matter rate maps for positive and negative correlations with average WMH rate and age (four statistical tests total). In the second, the WMH rate maps were tested for positive and negative correlations with average grey matter rate and age (four statistical tests total).

In all statistical analyses the regions that survived familywise error (FWE) multiple comparison correction at P < 0.05 were considered significant. All significant results are displayed at both P < 0.001 uncorrected and FWE corrected P < 0.05 and the legend labelled accordingly. All images are shown using the neurological convention.

Results

Demographics

A total of 99 subjects had more than one time point, and were included in the analysis as outlined in the 'Materials and methods' section. The physical longitudinal demographics including vascular risk factors are shown in Table 1. Functional baseline averaged measures include: Rankin (1.1 \pm 1.0), Mini-Mental State Examination (27.9 \pm 2.4) and National Adult Reading Test IQ (99.8 \pm 15.4). A detailed breakdown of baseline characteristics of this cohort have been described in detail elsewhere (Lawrence *et al.*, 2013).

MRI measures

Overall

The changes in MRI parameters are summarized in Table 2 and Supplementary Fig. 2. The average total cerebral volume over all available time points was 1020×10^3 mm³ (SD = 100×10^3 mm³, range 740– 1240×10^3 mm³), and average volumes of the composite compartments were 649×10^3 mm³ for grey matter (SD = 66×10^3 mm³, range 502– 779×10^3 mm³) and 322×10^3 mm³ for white matter (SD = 59×10^3 mm³, range 163– 471×10^3 mm³). The median WMH volume was 44.1×10^3 mm³ (SD = 29.3×10^3 mm³, range 3.5– 150.2×10^3 mm³). At baseline, WMH volume did not correlate with age (Pearson's coefficient, r = -0.07, P = 0.47) or total brain volume (Pearson's coefficient, r = 0.13, P = 0.14).

Longitudinal

These are summarized in Table 2 and Supplementary Fig. 2. There was a progressive decline in total cerebral volume, grey matter and white matter over time with annualized rates of -159×10^3 mm³/year, -149.6×10^3 mm³/year

Table 2 Summary of MRI parameters at each time point

	Time point					
n	Baseline 99	Year I 98	Year 2 77	Year 3	Overall	
		70				
Demographics and risk fac		(0.07 (10.14)	70.71 (0.04)	71.71.(0.04)	70.17 (0.70)	
Age at time point (years)	68.90 (9.98)	69.97 (10.14)	70.71 (9.24)	71.71 (9.24)	70.17 (9.70)	
Female (n)	33 (33%)	33 (34%)	26 (34%)	26 (37%)	-	
Male (n)	66 (67%)	65 (66%)	51 (66%)	45 (63%)	-	
Hypertension (n)	92 (93%)	91 (93%)	71 (92%)	66 (93%)	-	
Hypercholesterolaemia (n)	85 (86%)	84 (86%)	65 (84%)	62 (87%)	-	
Current smoker (n)	21 (21%)	21 (21%)	16 (21%)	15 (21%)	-	
Ex-smoker (n)	34 (34%)	33 (34%)	25 (32%)	22 (31%)	-	
Diabetes (n)	19 (19%)	19 (19%)	18 (23%)	17 (24%)	-	
Volume measurements						
Mean grey matter (mm ³)	669 596 (65 898)	643 210 (64 077)	640 944 (63 226)	635 230 (64 979)	648 634 (65 745)	
Mean white matter (mm ³)	331 400 (59 000)	323 568 (56 882)	321063 (55211)	311 455 (63 210)	322 763 (58 645)	
Mean total cerebral volume (mm³)	1 038 030 (104 134)	1012586 (101527)	1 008 459 (98 714)	995 645 (110 147)	1015480 (104204)	
Median WMH (mm ³)	31 899 (26 640)	37 604 (31 215)	39 07 1 (29 606)	43 338 (28 400)	44 080 (29 257)	
Median lacune (mm ³)	251 (713)	317 (799)	317 (844)	377 (882)	317 (802)	
Percentage change from ba	aseline (%)					
Mean total grey matter	-	-3.83(2.00)	-4.45 (I.8I)	-5.27 (1.88)	-4.44 (I.99)	
Mean total white matter	-	-2.21(3.93)	-4.50 (4.80)	-7.86 (6.55)	-4.56 (5.56)	
Mean total brain	-	-2.39 (1.16)	-3.09(1.54)	-4.19 (2.27)	-3.13 (1.81)	
Median total WMH	-	+ 24.40 (25.26)	+ 46.17 (34.20)	+ 59.55 (54.45)	+ 38.50 (42.88)	
Median lacune	-	+ 13.43 (21.97)	+ 22.22 (24.60)	+ 29.92 (23.15)	+ 27.75 (27.05)	
Annualized fitted rates (m	m³/year)					
Mean grey matter	-	-25 647 (13 692)	-14949 (6314)	-11021 (4089)	-14860 (10866)	
Mean white matter	-	-7845 (I2 973)	-759I (7390)	-8506 (6781)	-8838 (7340)	
Mean total cerebral volume	-	-24 958 (I2 234)	-16 080 (7816)	-I3 670 (7525)	-I5873 (9997)	
Median WMH	-	+ 5860 (9043)	+ 5385 (4502)	+5127 (3880)	+ 5626 (8095)	
Median lacune	-	+ 37 (129)	+ 30 (75)	+ 29 (75)	+ 30 (89)	

SD is shown in brackets unless otherwise stated.

and -88×10^3 mm³/year, respectively. There was a significant difference grey matter and total cerebral volume between baseline and Years 1, 2, and 3 (P < 0.005 for grey matter, P < 0.05 for total cerebral volume), and between the baseline and final white matter volumes (P < 0.05), which may indicate that the progressive loss in total cerebral volume is being largely contributed by grey matter changes. The rate of total cerebral volume and grey matter decline was reduced significantly in the Year 1 and Year 2 cohorts ($P < 1 \times 10^{-4}$). We found no correlations between the rates of grey matter, white matter and total cerebral volume change compared to their respective baseline volumes.

In contrast, the overall volume of WMH increased progressively each year. The median annualized WMH growth rate was 5.6×10^3 mm³/year (SD = 8.1×10^3 mm³, range 0.82– 65.9×10^3 mm³/year). There was a significant positive correlation between total baseline WMH volume and the annualized rate of WMH growth (Pearson's R = 0.49, $P < 1 \times 10^{-4}$). Examining the separate tissue types, the rate of WMH expansion was strongly correlated with rate of grey matter atrophy (Pearson's R = -0.69, $P < 1 \times 10^{-7}$)

and weakly correlated with white matter (Pearson's R = -0.26, P = 0.01). Additionally, the median annualized rates (mm³/year) for WMH and lacunar infarct were strongly positively correlated (Pearson's R = 0.59, $P < 1 \times 10^{-7}$).

Finally the median rate of total lacunar infarct volume increase remained reasonably static over all time points (30 mm³/year). This parameter was moderately negatively correlated with grey matter (Pearson's R = 0.34, P < 0.005), but not white matter or total cerebral volume.

Average whole brain white matter hyperintensity changes

Figure 3 shows the group average distribution of WMH, and normalized WMH rate. The normalized map represents the average rate of growth in subjects where a lesion is located in a particular voxel, whereas the WMH distribution map provides complementary information regarding the actual probability of a lesion being present in a specific voxel across the population. Overall the rate of WMH growth was greater in the gyral white matter close to the cortical mantle, at the edge of the WMH

1144 BRAIN 2016: 139; 1136–1151 C. Lambert et al.

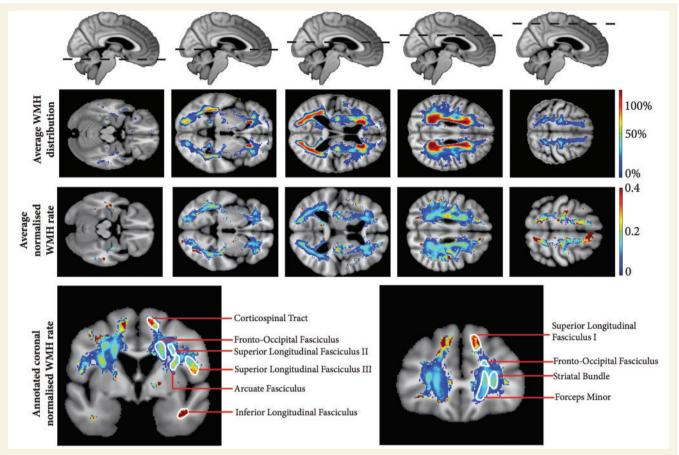

Figure 3 Group average WMH rate maps. Axial projections of group average WMH rate maps shown using the neurological convention. Top row shows overall average over the group, bottom row has been normalized by averaging across individual subject voxels only where WMH is present and represents the average rate if WMH is found in a particular voxel. Bottom images display two coronal sections with annotation of the corresponding white matter anatomy according to Schmahmann's white matter atlas (Schmahmann and Pandya, 2009).

distributions in regions of low probability WMH lesions. This is to be expected, as the WMH lesion edges in subjects with severe, confluent high volume disease would be located in these gyral regions, and is consistent with the earlier observed positive correlation between WMH volume and WMH growth rate. This effect was most apparent in the fronto-parieto-occipital regions. However, there was also heterogeneity in the rate of WMH growth in the deeper non-gyral white matter. While this was highest in the region of the corticospinal tract and parietal centrum semiovale, regions of faster growth were observed to conform to major white matter fasciculi when compared against a white matter atlas (Schmahmann and Pandya, 2009). These are annotated in Fig. 3, and include the superior longitudinal fasciculus, fronto-occipital fasciculus, arcuate fasciculus, inferior longitudinal fasciculus, forceps major and minor and the striatal bundle. This indicates that development of WMH changes occur more rapidly within major white matter fasciculi, particularly long association white matter bundles. This observation crosses vascular boundaries (Fig. 3) and is therefore not associated with larger arterial changes

or cortical microinfarcts but instead the end arteriole supply. If the former were responsible, the spatial pattern of WMH rate would be expected to show acceleration along the supplying perforators.

Grey matter rate maps

Regions of the grey matter volumetric rate of change maps that were significantly negatively correlated with WMH growth rate while controlling for baseline age, gender, baseline WMH volume, lacunar infarct volume and total intracranial volume are shown in Fig. 4. There was no significant positive correlation between grey matter and WMH rates, and there was no significant association between grey matter rates and age in our cohort. Significant results show increased rates of grey matter atrophy related to increasing WMH growth in the occipital lobe, superior parietal lobe (including the precuneus), prefrontal and orbitofrontal regions, in addition to the striatum. Additionally, there were symmetrical changes observed in the cerebellum and dentate nuclei. There was notable sparing of the medial temporal lobe and hippocampus.

White matter hyperintensity rate maps

Regions of the WMH rate maps that were significantly negatively correlated with grey matter rate of change whilst controlling for baseline age, gender, baseline lacunar infarct volume and total intracranial volume are shown in Fig. 5. There was no significant positive correlation, and there was no significant association between WMH growth rate with age in our cohort. Significant results show that regions where the rate of WMH expansion was most significantly correlated with increasing grey matter atrophy were in the parietal/precuneus region around the centrum semiovale, in the occipital lobe in the optic radiations and forceps major, and frontally adjacent to the forceps minor.

Dropout cohort

Because of significant changes in the measured volumes compared to the baseline but non-significant changes between the later time points, a subanalysis was performed to examine whether the characteristics of the subjects who withdrew from the study could account for this. The results of this analysis are summarized in Table 3. To note, the apparent differences in the demographic and risk factor columns between Tables 1 and 3 are caused by five subjects who missed a time point before reattending (as shown in Fig. 1). This slightly modifies the cross-sectional results shown in Table 3, which summarizes results obtained for all subjects who continue in the study, versus those who dropout. Dropouts had significantly higher burdens of small vessel disease as reflected by WMH volume at both time points. Furthermore, the annualized rate of expansion for WMH was significantly higher in drop-outs for these variables at both time points compared to participants who continued in the study. The differences between median WMH volumes and annualized WMH rate between the Year 1 and 2 dropout groups were not significant. The dropout reasons for subject are provided Supplementary Table 1.

Discussion

This study has characterized the longitudinal progression of WMH in symptomatic cerebral small vessel disease. We have shown changes in normal and lesioned tissue subtypes both in terms of absolute volumes and fitted rates, and demonstrated an association particularly between the grey matter and WMH volumes and rates of change. Our results suggest that WMH growth is linked to the underlying white matter anatomy of the long association fasciculi. Furthermore, we have shown that the rate of WMH growth is strongly correlated with regional grey matter atrophy, and that grey matter atrophy contributes most to the secondary reductions in global brain volume that have been previously observed. The results also suggest a

phenotypic specific pattern in the rate of grey matter loss associated with small vessel disease severity that is characterized by increasing fronto-parieto-occipital atrophy with notable sparing of the medial temporal lobe and hippocampus. Taken together, these observations suggest that the rate of WMH growth is due to disruption of the end arterial supply from the long perforators as opposed to more proximal occlusion, and that this damage is related to regional cortical atrophy through secondary downstream denervation ('disconnection phenomenon').

Longitudinal white matter hyperintensity progression

The MRI appearance of WMH lesions can arise from a diverse range of pathological events (Pantoni and Garcia, 1997). In cerebral small vessel disease, myelin rarefaction with axonal destruction is found particularly in the more diffuse centrum semiovale lesions (Revesz et al., 1989) that are associated with hyalinization of the long perforating arterioles impairing the axonal vascular supply (Erten-Lyons et al., 2013) and upregulation of endothelial hypoxic markers (Fernando et al., 2006). These form watershed zones where the white matter is particularly vulnerable to damage (DeCarli et al., 2005). In our study, the uniform high frequency of observed WMH occurrence within the deep non-gyral white matter that crosses vascular territories would be consistent with this proposed long perforator pathology. It has been suggested that cortical microinfarcts may also contribute to WMH formation (Smith et al., 2012). However, this current work demonstrates structured heterogeneity in the rate of progression WMH lesions that aligns with underlying myeloarchitecture (Fig. 3). We have demonstrated that WMH progress more rapidly when located within regions of long association fasciculi compared to other white matter regions; however, once lesions are present within these structures they progress at a relatively uniform rate. This suggests that there is underlying variation in the axonal vulnerability to ischaemic damage. The observation of a highly structured yet uniform pattern would be extremely unlikely if a more randomly distributed process, such as focal cortical micro-infarcts or subcortical lacunes (Supplementary Fig. 3), were contributing significantly to the rate of WMH formation, or alternatively if WMH expanded uniformly from the distal edge of preexisting lesions. These long fascicles are generally densely packed and highly myelinated (Curnes et al., 1988) and critically dependent on a continuous supply of oxygen and glucose mediated by astrocytes (Pantoni et al., 1996; Wender et al., 2000; Cambron et al., 2012) to support their metabolic demand. The observed vulnerability may emerge through a combination of their remote location from cortical mantle, with subsequent dependence on end arterial supply from the long perforators, which are prone to vascular damage and hyalinization, combined with a higher metabolic demand due to the intrinsic myeloarchitectural 1146 BRAIN 2016: 139; 1136–1151 C. Lambert et al.

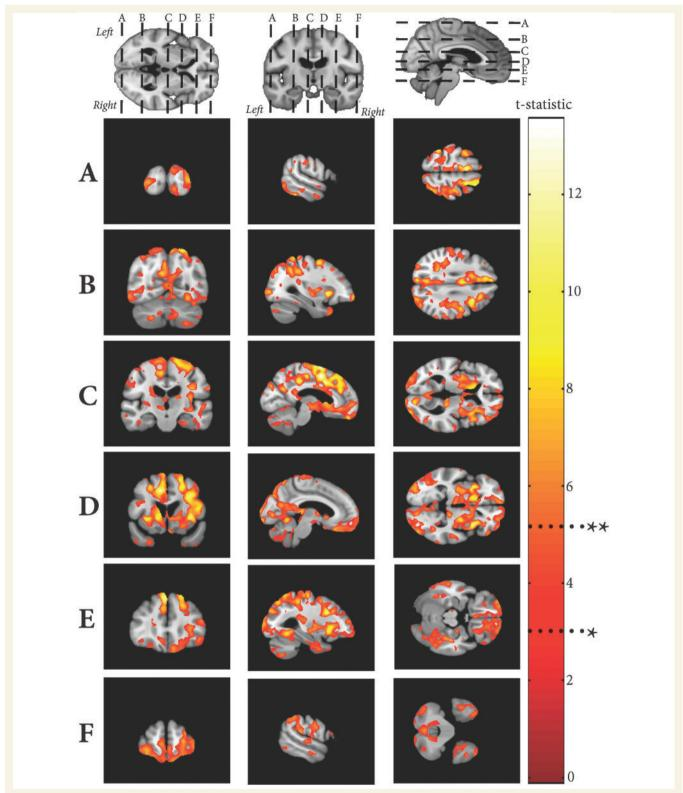

Figure 4 Significant regions of negative correlation between grey matter rate maps and overall WMH rate. T-statistic shown at $^*P < 0.001$ uncorrected and FWE $^{**}P < 0.05$.

properties within the fascicles. This two-hit hypothesis would also account for the temporal fascicles (inferior longitudinal fascicius, uncinate fasciculus) being sparsely affected in age-related cerebral small vessel disease.

However, while this may partly account for the observed maps of WMH progression, it does not fully explain the more severe involvement that is apparent within the corticospinal tract, that has also previously been observed in

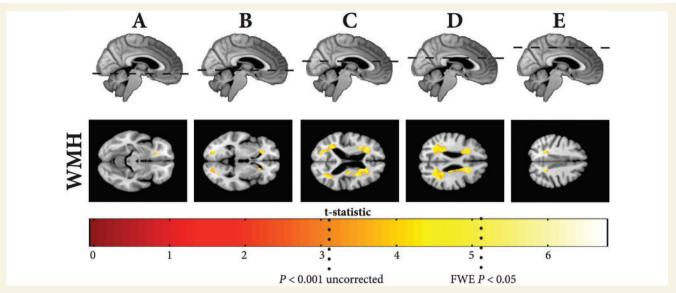

Figure 5 Significant regions of negative correlation between WMH rate maps and with overall grey matter rate. T-statistic shown at ${}^*P < 0.001$ uncorrected and FWE ${}^{**}P < 0.05$.

Table 3 Summary of MRI parameters, demographics and risk factors for participants who dropped out during the study compared against those who continued

Final time point	Time	I	Time 2		
Outcome n	Withdrew 18	Continued 81	Withdrew 10	Continued 71	
Demographics and risk factors					
Age at time point (years)	68.93 (12.10)	69.97 (10.01)	74.05 (11.41)	70.71 (9.25)	
Female (n)	5	28	2	26	
Male (n)	13	53	8	45	
Hypertension (n)	17	75	9	66	
Hypercholesterolaemia (n)	16	69	7	62	
Current smoker (n)	4	17	2	15	
Ex-smoker (n)	8	26	4	22	
Diabetes (n)	0	19	2	17	
Volume measurements					
Mean grey matter (mm³)	655 534 (61 751)	656 034 (66 053)	644 884 (64 900)	652 157 (66 547)	
Mean white matter (mm ³)	307 950 (64 825)	327 490 (58 089)	312 384 (45 257)	330 778 (56 376)	
Mean total cerebral volume (mm ³)	1022801 (104170)	1 025 065 (103 547)	1017806 (69871)	1 020 077 (105 874)	
Median WMH (mm ³)	47 135** (35 834)	35 370 (29 271)	53 975*** (32 848)	31111 (25314)	
Median lacunar infarct (mm³)	120 (637)	279 (757)	332 (931)	294 (770)	
Percentage change from baseline	(%)				
Mean grey matter	-4.50 (2.21)	-4.02 (2.15)	-4.26 (3.10)	-3.80 (I.67)	
Mean white matter	-3.00(3.07)	-2.44 (4.45)	-6.23*** (6.72)	−1.5 (3.32)	
Mean total cerebral volume	-2.36 (1.41)	-2.46 (I.23)	-3.15 (1.16)	-3.22 (6.20)	
Median WMH	21.14 (37.77)	+ 13.34 (31.97)	+ 12.72 (434)	+ 16.21 (693)	
Median lacunar infarct	+31.10 (35.19)	+ 19.61 (12.85)	+11.19 (32.97)	+ 13.95 (30.22)	
Annualized fitted rates (mm³/year	r)				
Mean grey matter	-30 373 (15 488)	-25 647 (13 692)	-14202 (I0222)	-I4469 (I385I)	
Mean white matter	-9273 (9060)	-7845 (I2 973)	-10405 (12355)	-6406 (I5 973)	
Mean total cerebral volume	-24 598 (12 234)	-24 958 (12 234)	-I5805 (5604)	-I5522 (28293)	
Median WMH	+12914* (15317)	+ 5860 (9043)	+8892* (4127)	+ 4825 (5453)	
Median lacune	+39 (133)	+29 (133)	+ 28 (84)	+ 26 (135)	

Values in brackets are SD, $^*P < 0.05$, $^{**}P < 0.005$, $^{***}P < 0.0005$.

1148 | BRAIN 2016: 139; 1136–1151 C. Lambert et al.

CADASIL (cerebral autosomal-dominant arteriopathy with subcortical infarcts and leukoencephalopathy; Craggs *et al.*, 2014). Further work is required to better explain these observations, both to clarify and map white matter metabolism *in vivo* and to quantify regional axonal and myelin densities in humans.

Rate of grey matter atrophy and functional implications

Previous work demonstrated cortical thinning associated with WMH volume (Lambert et al., 2015; Tuladhar et al., 2015), and proposed a phenotypic pattern of cortical atrophy that characterizes increasing WMH severity independently of age, namely parieto-occipital, posterio-superior temporal, cingulate, middle frontal, orbitofrontal cortical thinning, with the previously observed sparing of the medial temporal lobe and hippocampus (Du et al., 2005). This study builds upon those cross-sectional observations by demonstrating an increasing rate of atrophy in these regions as the rate of WMH growth increases, while controlling for age and lacunar infarct (Appelman et al., 2009), and that it is this regional grey matter decline that contributes most to global brain atrophy measures rather than volumetric white matter loss. The observation that the majority of volume loss occurs in the cortex, quite remote from the regions of WMH growth, means that mis-segmentation of the T₁ images due to WMH is unlikely to account for this result. Furthermore, this study has taken great lengths to minimize any issues relating to tissue mis-segmentation. Functionally these cortical regions overlap, particularly in the frontal areas, with previously described grey matter changes in small vessel disease associated with gait (de Laat et al., 2012) and disturbances in executive function and processing speed (Gunning-Dixon and Raz, 2003; Raji et al., 2012). This pattern of atrophy, coupled with the strong association with WMH load and regional progression, would be consistent with a white matter disconnection phenomenon and is concordant with the previously described changes in cortical networks in small vessel disease (Lawrence et al., 2014) and in CADASIL (Duering et al., 2011). These observations suggest that therapies to slow or halt end-arteriole damage and therefore reduce WMH progression would slow the rate of cortical atrophy due to small vessel disease, preventing the secondary functional morbidity that has been well described with these changes (Nitkunan et al., 2011; de Laat et al., 2012; Jokinen et al., 2012).

Limitations

There are several limitations with this current work. First, while every effort was made to develop a fully automated, non-biased approach, the segmentations still required a degree of manual correction. However, better quality isotropic data using higher field strengths and image resolutions resulting in improved tissue contrast would be

required to refine this approach further to allow a fully automated, non-biased pipeline that would enable increasingly accurate quantification of disease. Additionally, the lacune correction method used will only provide an approximation of the expected tissue type. This could be potentially improved in the future by using a more elaborate model, for example using large datasets of normal brain MRI scans to train a classifier to estimate a missing voxel information (due to an ischaemic lesion) based upon surrounding neighbourhood information.

As described in the 'Introduction' section, small vessel disease ranges from mild asymptomatic disease to severe disease with dementia. To allow study of a more homogenous group we applied strict inclusion criteria of a symptomatic lacunar infarct as well as confluent leukoaraiosis. Nevertheless, there was some heterogeneity within our population as suggested by the extreme outliers, whose rate of disease progression was an order of magnitude higher than the rest of the group. Additionally, the dropout cohort had more rapidly progressive small vessel disease, as indicated by the volumes and rates of progression of WMH compared to those who continued in the study (Table 3). A post hoc subgroup analysis of the MRI parameters according to participant endpoint (Supplementary Table 1) indicates that those who converted to dementia, died, or had a major stroke had higher overall rates of WMH lesion load and annualized progression compared to those who voluntarily withdrew from the study. However, there is not sufficient data for formal analysis and further work with larger numbers of subjects is required to explore these relationships. While the overall number of subjects may be a limitation in this regard, in relation to all previous longitudinal studies examining WMH progression using MRI (Supplementary Table 2), our work is comparable [all previous studies: median number of subjects = 119 (range 12-1919), average delay = 3.66 years, average number of time points = 2], and sufficient to detect widespread, statistically significant anatomical changes associated with WMH progression which was the primary objective of this work. Additionally, it should also be acknowledged that the cohort of 'symptomatic small vessel disease' characterized by this work may not necessarily be representative of same pathology observed in sporadic 'age-related small vessel disease', and the results should be interpreted accordingly.

Although our work suggest an important role for WMH in the progression of brain atrophy it cannot completely exclude additional contributions from other processes, such as cortical microinfarcts or denervation secondary to subcortical lacunes. While we have attempted to control for overall lacunar damage by using the total volume of tissue damage as a covariate in our analysis, this fails to account for local downstream lacune effects (Duering *et al.*, 2015). However, for lacunar damage to significantly change the focal rates of atrophy and survive family wise error correction in a voxel-wise analysis, new regions of lacunar damage would need to either overlap or cluster closely over the majority of subjects. Instead we found that the

spatial distribution of new lacune damage is widely spread, with preponderance for the striatum but low levels of overlap across subjects (Supplementary Fig. 3). Furthermore, by sampling the volume of grey matter loss within significant regions (Fig. 4), we estimate that the amount of atrophy observed in our study is $\sim\!20$ times larger than that reported by Duering *et al.* (2015). In summary, it is unlikely that lacunar damage contributes significantly to the regional variation observed, both in rates of atrophy and WMH growth.

Additionally, a lack of a control group means that normal ageing effects on this process cannot be entirely excluded. However, the multiple regression model included age as a confounding covariate, therefore is unlikely to contribute significantly to the associations between WMH and grey matter rates. Additionally, we found no significant correlations between grey matter rates, WMH rates and age, and also the overall WMH volume did not correlate with age or total cerebral volume at baseline in our cohort. This means multicollinearity problems (Kraha *et al.*, 2011; Lambert *et al.*, 2015) due to relationships between age and WMH are unlikely to be a significant issue in this work.

While we suggest the pattern of grey matter atrophy described may represent a so-called 'phenotypic pattern' for small vessel disease, this is by no means definitive as it is based on qualitative comparisons between earlier results reported by ourselves (Lambert *et al.*, 2015) and Tuladhar *et al.* (2015), being compared against previous published findings in ageing (Draganski *et al.*, 2011; Tamnes *et al.*, 2013), dementia (Whitwell *et al.*, 2007; Ossenkoppele *et al.*, 2015) and parkinsonian syndromes (Price *et al.*, 2004; Tessa *et al.*, 2014). Further work would be required to directly compare these and ascertain the contributions of each to spatial patterns of cortical atrophy, both occurring in isolation and in combination with one another.

Finally, while we acknowledge that this current work not report any neuropsychological correlates, each subject is still being followed-up clinically with an annual neuropsychological battery (Lawrence *et al.*, 2013). Over the 3-year period reported here, there was no marked decline in the measured cognitive parameters and therefore we lacked the power to look for neuroanatomical correlates. However, we are following cases up for 5 years. In subjects who have reached this time point there now appears to be a significant decline in cognition, and future work will analyse this formally once the follow-up period has been fully completed.

Conclusion

In conclusion this work further defines the pattern of WMH growth in symptomatic cerebral small vessel disease, and demonstrated that the rate of WMH growth is linked to the underlying white matter anatomy of the long association fasciculi. Additionally, we have shown that the rate

of WMH growth is strongly correlated with regional grey matter atrophy, which in turn causes the secondary reductions in global brain volume, that have been previously observed to be related to other cognitive and functional outcomes. It suggests an important role of WMH progression in the genesis of brain atrophy and implies that therapies aimed at reducing WMH progression via end-arteriole damage may also protect against secondary brain atrophy and consequent functional morbidity. The magnetic resonance-based morphometric techniques developed here provide 3D, sensitive, quantitative metrics of small vessel disease severity and progression that can be used in the future for patient stratification and objectively monitoring therapeutic clinical trials in this highly prevalent disease.

Acknowledgements

Recruitment was supported by the English National Institute of Health Research (NIHR) Clinical Stroke Research Network. We thank all participants from the SCANs study.

Funding

SCANS (St George's Cognition And Neuroimaging in Stroke) was supported by a Wellcome Trust grant (081589). H.S.M. is supported by an NIHR Senior Investigator award and his work is supported by the Cambridge University Hospitals NIHR Comprehensive Biomedical Research Centre. C.L. is supported by The Academy of Medical Sciences Clinical Lecturer Start-Up Grant. A.L. is supported by an ARUK project grant (ARUK-PG2013-2).

Supplementary material

Supplementary material is available at Brain online.

References

Appelman AP, Exalto LG, van der Graaf Y, Biessels GJ, Mali WP, Geerlings MI. White matter lesions and brain atrophy: more than shared risk factors? A systematic review. Cerebrovas Dis 2009; 28: 227–42.

Artero S, Tiemeier H, Prins ND, Sabatier R, Breteler MM, Ritchie K. Neuroanatomical localisation and clinical correlates of white matter lesions in the elderly. J Neurol Neurosurg Psychiatry 2004; 75: 1304–8.

Ashburner J, Friston KJ. Unified segmentation. NeuroImage 2005; 26: 839–51.

Ashburner J, Friston KJ. Diffeomorphic registration using geodesic shooting and Gauss-Newton optimization. NeuroImage 2011; 55: 954–67.

Ashburner J, Ridgway GR. Symmetric diffeomorphic modeling of longitudinal structural MRI. Front Neurosci 2012; 6: 197

- Bamford J, Sandercock P, Jones L, Warlow C. The natural history of lacunar infarction: the Oxfordshire Community Stroke Project. Stroke 1987; 18: 545-51.
- Benjamin P, Lawrence AJ, Lambert C, Patel B, Chung AW, MacKinnon AD, et al. Thalamic lacunar infarcts connecting to the prefrontal cortex associate with impaired processing speed. Neuroimage 2014; 4: 828-37.
- Braffman BH, Zimmerman RA, Trojanowski JQ, Gonatas NK, Hickey WF, Schlaepfer WW. Brain MR: pathologic correlation with gross and histopathology. 2. Hyperintense white-matter foci in the elderly. Am J Roentgenol 1988; 151: 559-66.
- Cambron M, D'Haeseleer M, Laureys G, Clinckers R, Debruyne J, De Keyser J. White-matter astrocytes, axonal energy metabolism, and axonal degeneration in multiple sclerosis. J Cereb Blood Flow Metab 2012; 32: 413-24.
- Curnes JT, Burger PC, Djang WT, Boyko OB. MR imaging of compact white matter pathways. Am J Neuroradiol 1988; 9: 1061-8.
- Craggs LJ, Yamamoto Y, Ihara M, Fenwick R, Burke M, Oakley AE, et al. White matter pathology and disconnection in the frontal lobe in cerebral autosomal dominant arteriopathy with subcortical infarcts and leukoencephalopathy (CADASIL). Neuropathol Appl Neurobiol 2014; 40: 591-602.
- Debette S, Markus HS. The clinical importance of white matter hyperintensities on brain magnetic resonance imaging: systematic review and meta-analysis. BMJ 2010; 341: c3666.
- DeCarli C, Fletcher E, Ramey V, Harvey D, Jagust WJ. Anatomical mapping of white matter hyperintensities (WMH): exploring the relationships between periventricular WMH, deep WMH, and total WMH burden. Stroke 2005; 36: 50-5.
- de Laat KF, Reid AT, Grim DC, Evans AC, Kötter R, van Norden AG, et al. Cortical thickness is associated with gait disturbances in cerebral small vessel disease. NeuroImage 2012; 59: 1478-84.
- De Leeuw FE, De Groot JC, Achten E, Oudkerk M, Ramos LMP, Heijboer R, et al. Prevalence of cerebral white matter lesions in elderly people: a population based magnetic resonance imaging study. The Rotterdam Scan Study. J Neurol Neurosurg Psychiatry 2001; 70: 9-14.
- Du AT, Schuff N, Chao LL, Kornak J, Ezekiel F, Jagust WJ, et al. White matter lesions are associated with cortical atrophy more than entorhinal and hippocampal atrophy. Neurobiol Aging 2005; 26: 553-9.
- Dufouil C, Chalmers J, Coskun O, Besancon V, Bousser MG, et al. Effects of blood pressure lowering on cerebral white matter hyperintensities in patients with stroke the PROGRESS (Perindopril Protection Against Recurrent Stroke Study) magnetic resonance imaging substudy. Circulation 2005; 112: 1644-50.
- Draganski B, Ashburner J, Hutton C, Kherif F, Frackowiak RSJ, Helms G, et al. Regional specificity of MRI contrast parameter changes in normal ageing revealed by voxel-based quantification (VBQ). Neuroimage 2011; 55: 1423-34.
- Duering M, Zieren N, Hervé D, Jouvent E, Reyes S, Peters N, et al. Strategic role of frontal white matter tracts in vascular cognitive impairment: a voxel-based lesion-symptom mapping study in CADASIL. Brain 2011; 134: 2366-75.
- Duering M, Righart R, Wollenweber FA, Zietemann V, Gesierich B, et al. Acute infarcts cause focal thinning in remote cortex via degeneration of connecting fiber tracts. Neurology 2015; 84: 1685-92.
- Dunn JT, Clark-Papasavas C, Marsden P, Baker S, Cleij M, Kapur S, et al. Establishing test-retest reliability of an adapted [18F]fallypride imaging protocol in older people. J Cereb Blood Flow Metab 2013; 33: 1098-103.
- Erten-Lyons D, Woltjer R, Kaye J, Mattek N, Dodge HH, Green S, et al. Neuropathologic basis of white matter hyperintensity accumulation with advanced age. Neurology 2013; 81: 977-83.
- Fazekas F, Kleinert R, Offenbacher H, Schmidt R, Kleinert G, Payer F, et al. Pathologic correlates of incidental MRI white matter signal hyperintensities. Neurology 1993; 43: 1683-9

- Fernando MS, Simpson JE, Matthews F, Brayne C, Lewis CE, Barber R, et al. White matter lesions in an unselected cohort of the elderly: molecular pathology suggests origin from chronic hypoperfusion injury. Stroke 2006; 37: 1391-8.
- Fischl B, Salat DH, Busa E, Albert M, Dieterich M, Haselgrove C, et al. Whole brain segmentation: automated labeling of neuroanatomical structures in the human brain. Neuron 2002; 33: 341-55.
- Garde E, Lykke Mortensen E, Rostrup E, Paulson OB. Decline in intelligence is associated with progression in white matter hyperintensity volume. J Neurol Neurosurg Psychiatry 2005; 76: 1289-91.
- Godin O, Maillard P, Crivello F, Alpérovitch A, Mazoyer B, et al. Association of white-matter lesions with brain atrophy markers: the three-city Dijon MRI study. Cerebrovasc Dis 2009; 28: 177-84.
- Gouw AA, Seewann A, van der Flier WM, Barkhof F, Rozemuller AM, Scheltens P, et al. Heterogeneity of small vessel disease: a systematic review of MRI and histopathology correlations. I Neurol Neurosurg Psychiatry 2011; 82: 126-35.
- Gunning-Dixon FM, Raz N. Neuroanatomical correlates of selected executive functions in middle-aged and older adults: a prospective MRI study. Neuropsychologia 2003; 41: 1929-41.
- Hassan A, Hunt BJ, O'Sullivan M, Parmar K, Bamford JM, Briley D, et al. Markers of endothelial dysfunction in lacunar infarction and ischaemic leukoaraiosis. Brain 2003; 126: 424-32.
- Hutton C, Draganski B, Ashburner J, Weiskopf N. A comparison between voxel-based cortical thickness and voxel-based morphometry in normal aging. NeuroImage 2009; 48: 371-80.
- Jeerakathil T, Wolf PA, Beiser A, Massaro J, Seshadri S, D'Agostino RB, et al. Stroke risk profile predicts white matter hyperintensity volume: the Framingham study. Stroke 2004; 35: 1857-61.
- Jokinen H, Lipsanen J, Schmidt R, Fazekas F, Gouw AA, van der Flier WM, et al. Brain atrophy accelerates cognitive decline in cerebral small vessel disease the LADIS study. Neurology 2012; 78: 1785-92.
- Kraha A, Turner H, Nimon K, Zientek LR, Henson RK. Tools to support interpreting multiple regression in the face of multicollinearity. Front Psychol 2011; 3: 44-44.
- Lambert C, Janakan SN, Barrick TR, Markus HS. Characterising the grey matter correlates of Leukoaraiosis in cerebral small vessel disease. NeuroImage: Clinical 2015; 9: 194-205.
- Lambert C, Lutti A, Helms G, Frackowiak R, Ashburner J. Multiparametric brainstem segmentation using a modified multivariate mixture of Gaussians. NeuroImage 2013; 2: 684-94.
- Lawrence AJ, Patel B, Morris RG, MacKinnon AD, Rich PM, Barrick TR, et al. Mechanisms of cognitive impairment in cerebral small vessel disease: multimodal MRI results from the St George's Cognition and Neuroimaging in Stroke (SCANS) study. PloS One 2013; 8: e61014
- Lawrence AJ, Chung AW, Morris RG, Markus HS, Barrick TR. Structural network efficiency is associated with cognitive impairment in small-vessel disease. Neurology 2014; 83: 304-11.
- Munoz DG, Hastak SM, Harper B, Lee D, Hachinski VC. Pathologic correlates of increased signals of the centrum ovale on magnetic resonance imaging. Arch Neurol 1993; 50: 492-7.
- Nitkunan A, Lanfranconi S, Charlton RA, Barrick TR, Markus HS. Brain atrophy and cerebral small vessel disease a prospective followup study. Stroke 2011; 42: 133-8.
- Ossenkoppele R, Cohn-Sheehy BI, La Joie R, Vogel JW, Möller C, Lehmann M, et al. Atrophy patterns in early clinical stages across distinct phenotypes of Alzheimer's disease. Hum Brain Mapp 2015; 36: 4421-37.
- O'Sullivan MRCP, Jones DK, Summers PE, Morris RG, Williams SCR, Markus HS. Evidence for cortical "disconnection" as a mechanism of age-related cognitive decline. Neurology 2001; 57: 632-38.
- Pantoni L. Cerebral small vessel disease: from pathogenesis and clinical characteristics to therapeutic challenges. Lancet Neurol 2010; 9: 689-701.

- Pantoni L, Garcia JH, Gutierrez JA. Cerebral white matter is highly vulnerable to Ischemia. Stroke 1996; 27: 1641–7.
- Pantoni L, Garcia JH. Pathogenesis of leukoaraiosis a review. Stroke 1997; 28: 652-9.
- Patel B, Markus HS. Magnetic resonance imaging in cerebral small vessel disease and its use as a surrogate disease marker. Int J Stroke 2011; 6: 47–59.
- Price S, Paviour D, Scahill R, Stevens J, Rossor M, Lees A, et al. Voxel-based morphometry detects patterns of atrophy that help differentiate progressive supranuclear palsy and Parkinson's disease. Neuroimage 2004; 23: 663–9.
- Raji CA, Lopez OL, Kuller LH, Carmichael OT, Longstreth WT Jr, Gach HM, et al. White matter lesions and brain gray matter volume in cognitively normal elders. Neurobiol Aging 2012; 33: 834-e7
- Revesz T, Hawkins CP, Du Boulay EP, Barnard RO, McDonald WI. Pathological findings correlated with magnetic resonance imaging in subcortical arteriosclerotic encephalopathy (Binswanger's disease). J Neurol Neurosurg Psychiatry 1989; 52: 1337–44.
- Schmahmann JD, Pandya D. Fiber pathways of the brain. OUP USA; 2009.
- Smith EE, Schneider JA, Wardlaw JM, Greenberg SM. Cerebral microinfarcts: the invisible lesions. Lancet Neurol 2012; 11: 272–82.
- Steffens DC, Potter GG, McQuoid DR, MacFall JR, Payne ME, Burke JR, et al. Longitudinal magnetic resonance imaging vascular changes, apolipoprotein E genotype, and development of dementia in the neurocognitive outcomes of depression in the elderly study. Am J Geriatr Psychiatry 2007; 15: 839–49.
- Tamnes CK, Walhovd KB, Dale AM, Østby Y, Grydeland H, Richardson G, et al. Brain development and aging: overlapping and unique patterns of change. Neuroimage 2013; 68: 63–74.

- Tessa C, Lucetti C, Giannelli M, Diciotti S, Poletti M, Danti S, et al. Progression of brain atrophy in the early stages of Parkinson's disease: a longitudinal tensor-based morphometry study in de novo patients without cognitive impairment. Hum Brain Mapp 2014; 35: 3932–44.
- Tuladhar AM, Reid AT, Shumskaya E, de Laat KF, van Norden AG, van Dijk EJ, et al. Relationship between white matter hyperintensities, cortical thickness, and cognition. Stroke 2015; 46: 425–32.
- Wardlaw JM, Smith EE, Biessels GJ, Cordonnier C, Fazekas F, Frayne R, et al. Neuroimaging standards for research into small vessel disease and its contribution to ageing and neurodegeneration. Lancet Neurol 2013; 12: 822–38.
- Wender R, Brown AM, Fern R, Swanson RA, Farrell K, Ransom BR. Astrocytic glycogen influences axon function and survival during glucose deprivation in central white matter. J Neurosci 2000; 20: 6804–10.
- Whitwell JL, Przybelski SA, Weigand SD, Knopman DS, Boeve BF, Petersen RC, et al. 3D maps from multiple MRI illustrate changing atrophy patterns as subjects progress from mild cognitive impairment to Alzheimer's disease. Brain 2007; 130: 1777–86.
- Yamauchi H, Fukuda H, Oyanagi C. Significance of white matter high intensity lesions as a predictor of stroke from arteriolosclerosis. J Neurol Neurosurg Psychiatry 2002; 72: 576–82.
- Yushkevich PA, Piven J, Hazlett HC, Smith RG, Ho S, Gee JC, et al. User-guided 3D active contour segmentation of anatomical structures: significantly improved efficiency and reliability. NeuroImage 2006; 31: 1116–28.