Review Article Open Access





Intraoperative Assessment of Sentinel Lymph Nodes in Breast Cancer

Shramana M. Banerjee^a, Soha El-Sheikh^b, Mohammed R. S. Keshtgar*^a

^a Department of Surgery, University College London, Royal Free London NHS Foundation Trust, London, UK

^b Department of Pathology Royal Free London NHS Foundation Trust, London, UK

ARTICLE INFO

Received: 9 May 2014 Revised: 16 June 2014 Accepted: 6 July 2014

Keywords:

Frozen section, intraoperative care, sentinel lymph node

ABSTRACT

Lymph node status has been considered as an important prognostic indicator for survival in breast cancer. Recently the need for axillary clearance and the significance of performing sentinel node biopsy has been questioned.

Despite this, sentinel lymph node biopsy is considered as a standard method of assessment of clinically node-negative breast cancers. Economicimplications as well as patient related factors have led to the development a number of intra-operative techniques. Review of the emerging trends of practice in the last 4 years show that although routine histological examination remains the gold standard in most centres, intraoperative assessment remains the most favourable, timely and cost-effective option to analyse sentinel nodes.

Molecular techniques appear to be far more superior to other histological tests such as frozen section or touch imprint cytology. Emerging research suggests that molecular techniques can be used to predict the presence of nonsentinel node metastasis. As a result, this technique may be a reliable surrogate to evaluate axillary tumor burden.

Introduction

Lymph node status remains an important prognostic indicator for survival in breast cancer although other prognostic markers recently gaining importance in directing the adjuvant treatment pathway. Sentinel lymph node biopsy has become a standard method of assessment of clinically node-

Address for correspondence:

Prof. Mohammed R.S. Keshtgar Address: Royal Free London NHS Foundation Trust, The Breast Unit, University Department of Surgery Royal Free Hospital, Pond Street, Hampstead, London NW3 2QG, United Kingdom

Tel: +44 207 830 2758 Fax: +44 207 830 2194 Email: m.keshtgar@ucl.ac.uk negative breast cancers, with delayed axillary clearance as a second procedure, if positive. Economic implications in terms of bed occupancy and duration of hospital stay2, technical difficulties, being a more challenging procedure and patientrelated factors, including stress and exposure to a second general anaesthesia have led to the development a number of intraoperative techniques for the evaluation of sentinel nodes. Most of these are now clinically implemented with varying degrees of success to reduce second procedure rates. Layfield et al. comprehensively discussed the intraoperative methods in use in 2011.³ The following review of the literature examines the intraoperative methods for evaluation of sentinel lymph nodes, emerging trends with comparison of

Technique Sensitivity Specificity Advantage Disadvantage Frozen section 60.6% 100% Established Low sensitivity in identification (macro-(macrointraoperative of micro-metastases/isolated Tissue is frozen and metastases) metastases) assessment tool tumor cells sectioned at 6µm and H&E stained 99% Touch imprint cytology 63% Less expensive Sensitivity varies with technique compared to FS and low sensitivity to macro-Scrape of lymph node with no loss of surface stained and tissue examined

Table 1. Summary of frozen section and touch imprint cytology

Abbreviation: FS: frozen section

the national guidelines of the United Kingdom and the United States in the last 4 years for intraoperative evaluation of sentinel lymph nodes.

Current practice

Intraoperative methods of assessment in useinclude frozen section (FS), touch imprint cytology (TIC), rapid immunocytochemistry and one-step nucleic acid amplification (OSNA) using both whole node and half node analysis methods. One of the commercially available reverse transcriptase based assay (RT-PCR) which was in use, had been withdrawn due to financial problems of the manufacturer. However a new version, known as Metasin is being developed. 4.5

In addition, Scanning elastic scattering spectroscopy (ESS), a technology still in development is reviewed. While frozen section has been previously cited as the most commonly used technique, the advent of molecular assays has resulted in increasing numbers of centres now beginning to adopt this process for intraoperative assessment. Currently 20 centres in the UK and 180 centres in the European Unionare using this technology according to Sysmex®, the commercial manufacturer. However it has not been marketed in the United States.

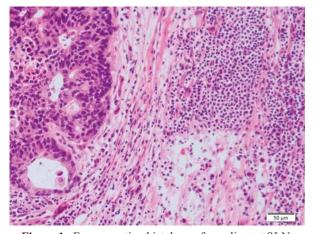

Figure 1. Frozen section histology of a malignant SLN.

Frozen section

This technique involves sending the whole or part of the sentinel lymph node to the pathologist who freezes the tissue. It is then sectioned at 6µm or less and microscopically examined after being subjected to H&E staining. While protocols for this method vary in the published studies, a metaanalysis in 2011 of 47 studies involving 13,062 patients using this method showed that the overall sensitivity was 60.6% with a specificity of 100%. However, FS had a much lower sensitivity in detecting micrometastases and isolated tumor cells compared with macro-metastases and the difference was statistically significant (28.9% vs 80.3% P< 0.001). The authors concluded that this method lacked the accuracy required to rule out micro-metastases. It has been demonstrated that sentinel lymph node biopsies which only yield micro-metastases and isolated tumor cells are nevertheless associated with a nonsentinel node involvement rate of 20% and 12% respectively when axillary clearance is subsequently performed.^{7,8} Therefore, sole use of this method would result in a small but not insignificant false negative assessment. The FS requires a dedicated team in pathology comprising a biomedical scientist and pathologist available for assessment when required. In addition, it is dependent on the skills and experience of the pathologist interpreting the section. All of these factors make it an expensive option in terms of cost effectiveness. A summary of FS is shown in Table 1 and Figure 1.

Touch imprint cytology

TIC or scrape cytology are performed by pressing or scraping the cut surface of the sentinel lymph node onto a slide. This imprint is then stained and examined. In a meta-analysis of 31 studies involving 4438 patients in 2005, Tew *et al* showed that there was disparity in protocols, as well as intraoperative and histological technique. Clear comparison and pooled interpretation of the studies therefore should be done with caution. Nevertheless the estimate of overall sensitivity of TIC was 63% and specificity 99%. Subsequently, other

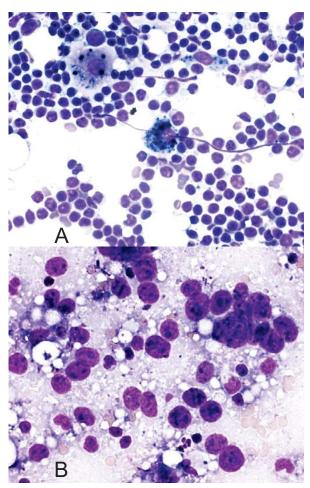

Figure 2. TIC of sentinel lymph node: A) Normal sentinel node with lymphocytes and tangible body macrophages containing blue dye, B) SLN with metastatic deposit on TIC.

authors have also demonstrated that sensitivity varies not just with the specific technique used, but also depends on the size of the metastasis; with low sensitivity in the presence of micro-metastases compared to standard histological examination (22% for micro-metastases compared to 81% for macro-metastases). 9-14 The advantage of this technique over FS is that it is less expensive and time consuming with no loss of tissue. However interpretation of this technique requires experienced cyto-pathologists and if the result is equivocal there is no clear guidance regarding subsequent management. Moreover, lobular cancers are more difficult to identify using this technique due to overlapping morphological features with lymphoid tissue. The use of immunocytochemical techniques used in conjunction with TIC has been shown to improve the recognition of both of these entities but its use needs to be balanced against the additional time required to perform this test and the costeffective- ness of implementing this as part of intraoperative diagnosis. A summary of TIC is shown in Table 1 and Figure 2.

Molecular techniques: one-step nucleic acid amplification (OSNA)

The development of molecular assays for intraoperative detection of nodal metastases has helped to address the issue of detection of micrometastases. Two types of molecular assays have been developed. Firstly, an intraoperative realtime quantitative polymerase chain reaction (RT-PCR) assay was developed commercially by Genesearch which used dual mRNA markers (CK19 and mammaglobin).15 For commercial reasons this assay was withdrawn. However, an alternative assay called Metasin using the same mRNA markers has recently been assessed in comparison to the GenesearchTM assay and histology as the gold standard.5 The sensitivity and specificity of Metasin compared to the Genesearch[™] was 95% and 97%, respectively. Metasin was concordant with GenesearchTM in 148/154 lymph node homogenates and its positive predictive value was 90% and negative predictive value 97% for both histology and GenesearchTM. This suggests that the Metasin assay is a viable replacement and a valuable assay in intraoperative diagnosis of sentinel nodes. The other molecular assay in use utilises OSNA, developed by Sysmex[®], utilised Ck19 alone as a marker. ¹⁶ The result is regarded as "negative" for mRNA copy numbers below 250/µl, [1+] for copy numbers between 250- 5000/µl (suggestive of micro metastases) and [2+] if greater than 5000/μl indicating macrometastases. OSNA is an established technique validated by a number of studies. 16-23 Combined analysis of 9 studies involving 3631 samples by Cserni et al. in 2012 showed an overall sensitivity of 91.7%, specificity of 97%, accuracy of 96.1% and positive predictive value (PPV) 85.8% with negative predictive value

(NPV) of 98.3%. There was close concordance among these studies. The high negative predictive value for OSNA compares favourably with other methods of assessment. Direct comparison between OSNA and FS showed that OSNA detected more sentinel lymph node metastases particularly micrometastases.²⁴ This is because OSNA results reflect the status of the whole processed lymph node, while both FS and TIC are based on the analysis of the cut surface of the lymph node slices. These slices may be 1.5 to 2 mm thick and the unexamined tissue may potentially harbour a metastatic or more commonly, a micro-metastatic deposit. OSNA has the advantage that it does not require purification of mRNA and therefore is a quicker method compared to RT-PCR.²⁵ The additional advantage is that it is an automated method requiring a trained lab technician with a relatively quick turnaround time when the whole node is processed.

Following the publication of these studies, which used half node analysis for validation of their results, most centres where this technology is available carry

Table 1. Sumn	nary of molecula	ar techniques
---------------	------------------	---------------

Technique	Sensitivity	Specificity	Advantage	Disadvantage
Genesearch TM	90%	97%	Dual mRNA markers used. Automated procedure not requiring additional pathologist time. Quick turnaround time	No longer availabl
Metasin	95%	97%	Dual m RNA markers. Automated procedure not requiring additional pathologist time used. Quick turnaround time	Not yet approved by NICE for other than research
OSNA	91%	97%	Does not required m RNA purification. Automated procedure not requiring additional pathologist time. Quick turnaround time. Approved by NICE	Single mRNA marker CK 19 (which a small minority of breast cancer may not express).

out whole node analysis. While CK19 expression is high in most breast cancers, the prevalence of CK19 negative cancers is estimated by studies to range between 1-3% in unselected series.²⁶ Special subtypes of cancers as well as triple negatives and luminal A have been reported to show a higher prevalence of CK19 negative cancers while one study has suggested that older patients may also show a higher prevalence. 27,28 The potential risk of whole node analysis is that in a small proportion of patients may be falsely reassured by a negative OSNA result and subsequently not receive appropriate adjuvant therapy. Although lymph node status is not the only prognostic indicator, and its importance has decreased in terms of prognostication and treatment planning, identification of CK19 negative cancers preoperatively may reduce the risk of a false negative result and avoid under-treatment of loco-regional disease.

Cost– benefit analysis comparing OSNA with conventional histopathological evaluation show that although the duration of the first surgery waslonger in the OSNA group, the number of admission days overall was reduced and resulted in a lower average cost of surgery with a mean saving of €439.67 per patient.²⁹ However it must be acknowledged that there is an initial cost to set up the service and train staff to appropriately use the technology. In some institutions this could be prohibitive due to limitations of resources and their rationing. In our experience the analysis of up to 2 nodes by OSNA requires 40 -60 minutes with additional time for more than 2 nodes. In our practice once the sentinel node biopsy is performed the time required for analysis coincides with the time either breast conserving surgery or mastectomy is occurring. The results often become available as the wounds are being closed so in reality, increase in operative time occurs rather infrequently. If the result is positive additional time will be required for axillary node dissection.

nd this needs to be considered in theatre time planning and allocation but this would be required for all methods of intraoperative assessment. Table 2 asummaries the molecular techniques and Figure 3 describes the OSNA process using 50% node analysis.

Elastic scattering spectroscopy (ESS)

This method was developed for rapid detection of metastases within sentinel lymph nodes using a point contact technique that collects broadband optical spectra sensitive to absorption and scattering within the tissue.³⁰ While the full potential of this technology has yet to be realised, the initial assessment of its detection of clinically relevant metastases showed a sensitivity of 69% specificity of 96%.30 This compares well with FS and TIC and does not require a specialized pathologist for interpretation. The proponents of this technology aim to increase its sensitivity without loss of specificity by improved scanning techniques as well as developing more advanced scanning hardware which will reduce scanning time. As no commercial partner has come forward yet the cost effectiveness has not been assessed.

National Institute of Clinical Excellence (NICE guidelines UK) 2013 and NCCN/ASCO recommendations

The NICE guidelines (http://www.nice.org.uk), state that pathological methods that can be used intraoperatively include FS and TIC. However, in practice these intraoperative methods may have relatively low accuracy particularly in inexperienced hands. For molecular analysis of sentinel nodes, NICE recommends whole lymph node analysis using the RD-100i OSNA system as an option for detecting sentinel lymph node metastases during breast surgery in people with early invasive breast cancer who require a sentinel lymph node biopsy, and in whom axillary lymph node dissection will be considered. The Metasin test is not yet recommended for detecting sentinel lymph node metastases in patients with early invasive breast cancer in routine clinical NHS practice. However, the guidelines concede

that the Metasin test shows promise and the development of robust evidence is recommended to demonstrate its utility in clinical practice.

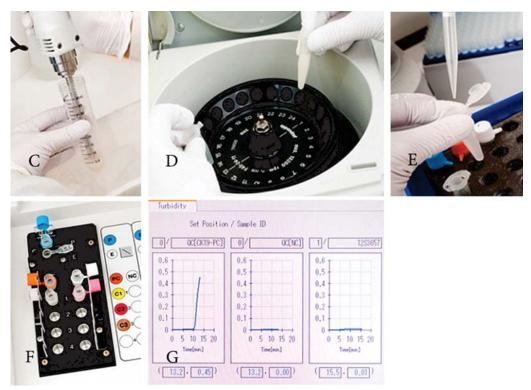

Figure 3. C,D,E) The slices to be assessed by OSNA are homogenized and centrifuged and the supernatant drawn off. **F, G**) It is added to reagents that facilitate the Loop mediated isothermal amplification (RT LAMP) and then placed in the processor for amplification. The result is displayed as a measure of turbidity, as mRNA copy number value and assessed as positive or negative.

In contrast to these guidelines the National Comprehensive Cancer Network (NCCN) guidelines and the American Society of Clinical Oncology (ASCO) continue to endorse H&E staining with histological evaluation as the gold standard and despite the evidence presented have not amended their recommendations to date to include molecular techniques. These recommendations are

based on ASCOGZ0010a multicentre study over eight years which concluded that since metastases, which were no detectable by H&E stain technique, do not have significant impact on survival, RT-PCR routine use could not be recommended instead of H&E staining. No consideration is given to whole node or half node analysis in this study.

Table 3. Summary of intraoperative techniques in use for evaluation of sentinel lymph nodes

Technique	Sensitivity/ Specificity	Advantages	Disadvantages	NICE (UK) guidelines	NCCN/ASCO guidelines
FS	60.6 % sensitivity; 100% specificity	Established intra- operative technique	Low sensitivity for micro-metastases. expensive	Can be used but Not recommended for routine practice	Not approved for routine practice
TIC	63% sensitivity; 99% specificity	Cheaper than FS Dual m RNA	Low sensitivity for micro-metastases.	Can be used but Not recommended for routine	Not approved for routine practice
RT-PCR	90-95% sensitivity; 97% specificity	markers. Quick – turn around time. Automated process with additional pathologist time required.	Operator dependent No commercial availability yet.	Not approved for routine practice	Not approved for routine practice
OSNA	91% sensitivity; 97% specificity	Quick turn-around time no purification required so faster than RT-PCR Automated process without additional pathologist time required.	Single m RNA marker CK 19 not expressed by all breast cancers	Approved for routine practice with whole node analysis recommended while half node analysis with histopathology to be performed according to clinical judgment	Not approved for routine practice

Abbreviations: FS: Frozen section; TIC: Touch imprint cytology; OSNA: One step nucleic Acid Amplification

Discussion

Despite the publication of the results of the ACOSOG Z0011 trial, which questions the need to perform axillary node dissection after positive sentinel node biopsy, investigation of the status of the sentinel node biopsy still remains the most accurate way to predict axillary nodal involvement; an important and critical prognostic indicator of survival. The trial demonstrated that in patients with small primary tumors (T1-T2) and a clinically negative axilla, performing sentinel node biopsy alone did not result in a worse survival outcome compared with patients who had undergone axillary node dissection for limited sentinel node metastases.31 However, these results cannot be extrapolated to the treatment of all breast cancers, not only because they do not include patients with higher stage disease but because the protocol showed that there was insufficient blinding of the sentinel node biopsy result from the oncologists, who subsequently treat the patients with chest wall radiotherapy. With the knowledge of positive sentinel node, it is possible that tangential fields may have been used to irradiate the axilla. The implication is that the outcome from this trial should thus be interpreted with caution because of the possibility of treatment of potentially positive axillary nodes with radiotherapy artificially improving the outcome. Retrospective analysis had already shown that 16.4- 20.8% of sentinel node positive patients did not continue to have an axillary node dissection. 32,33 The trend may be related to the decision to perform breast conserving surgery with adjuvant radiotherapy to the breast with angential fields covering the axilla.³⁴ The role of axillary nodal radiation following surgery with or without axillary node clearance (ANC) has been explored by the NCIC CTGMA 20 trial in 2011. The results have suggested that it is associated with increased morbidity, therefore its role as adjuvant therapy in node positive patient treated with SNLB alone was uncertain according to this study.35 Following on from this, the IBCSG 23-01 study also attempted to investigate the outcome for patients who do not undergo ANC in the presence of positive sentinel nodes, but continue to have adjuvant treatment. Unfortunately, this trial has also ended prematurely with poor accrual and is underpowered but the preliminary results supports the Z0011 trial findings.³⁶ However these studies do not address the need to accurately evaluate axillary status in order to assess prognosis and plan appropriate adjuvant treatment in the majority of breast cancers. The most recent multicentre trial comparing the use of axillary radiotherapy with axillary node dissection (EORTC 10981-22023 AMAROS trial) published its results in February 2010.³⁷ The final analysis of outcome of this trial was presented at the American Society of Clinical Oncology 2013 (ASCO 2013).³⁷ Their results showed that in this trial, axillary radiation was a comparable alternative to axillary node dissection with less morbidity associated with lymphodema. The authors have suggested that knowledge of the number of lymph node metastases was not necessary in the decision to administer adjuvant systemic treatment, however the results of this trial have not yet been validated. In addition, the trialists acknowledge that it is underpowered to demonstrate non inferiority due to the low number of events with recurrence of axillary dissection at 10 years at 0.43% compared to 1.19% with axillary radiotherapy. In March 2014, ASCO updated its recommendations regarding sentinel node biopsy.³ There is now recommendation for greater selectivity in offering patients axillary surgery. Patients who plan to have breast conserving surgery with whole breast radiotherapy and have 2 or less metastatic nodes are advised not to have axillary clearance. Most patients undergoing mastectomy are still recommended to have sentinel node biopsy followed by axillary clearance if metastases are present. However, patients with large or locally advanced cancers, inflammatory cancers, where breast conserving surgery is planned are recommended not to have a sentinel node biopsy. Upfront axillary dissection is implied for large/locally advanced tumors. Patients with DCIS (even in the case of high grade disease) are advised not undergo any form of operative axillary assessment. These changes have yet to be endorsed by NICE (UK).Our current practice is to offer sentinel node biopsy to patients who do not have evidence of lymph node involvement at triple assessment in the presence of an invasive cancer or high grade ductal carcinoma in situ (DCIS). In these cases, OSNA is performed intraoperatively. Axillary clearance is only performed if the OSNA test is positive or is subsequently histopathology shows evidence of metastasis.

However, it is clear that the trend in the future is for performing fewer axillary dissections and perhaps the need to perform sentinel node biopsy maybe called into question. Currently the decision-making tool for axillary dissection is still sentinel node biopsy and intraoperative assessment allows further streamlining of this process.

Although routine histological examination remains the gold standard in most centres in assessing sentinel lymph node status, there are several disadvantages, the most critical is the time needed to produce a result (average 48 hours). In addition, there is considerable variation between centres regarding the method and extent to which these lymph nodes have to be histologically examined. For example, there are differences in relation to the initial slicing of the node; the ASCO guidelines recommend slicing through the long axis whereas NHSBSP Pathology Reporting of Breast

Disease (http://www.cancerscreening.nhs.uk) recommends slicing the node perpendicular to the long axis.³⁹

Some centres routinely use immunehistoche-mistry to assess sentinel nodes and the literature indicates that employing cytokeratins markers can result in upstaging in 2.6–19% of cases. ⁴⁰ Other centres do not employ immunohistochemistry routinely.

Intraoperative assessment remains the most favourable, timely and cost-effective option to analyse sentinel nodes. For reasons highlighted above, molecular techniques appear to be far more superior to other histological tests such as FS or TIC and in light of the recent changes in guidelines these techniques may no longer be appropriate in most cases. Although there is agreement that with isolated tumor cells, there is sufficient evidence to support the avoidance of axillary node dissection in cases with ITCs. However, there is no agreement with regard to the further management of the axilla, if micrometastases are identified based on routine histological analysis of the sentinel node alone. Therefore, clinical judgement needs to be used for each case.

Perhaps the most exciting development from the use of OSNA has been the finding that the mRNA copy number can be used to predict the presence of non-sentinel node metastasis. Ohi et

al. and Osako et al. both demonstrated that usingwhole node analysis by OSNA, nonsentinelnode macro-metastatic rate increased in proportion to copy number. 41,42 Ohi et al. have suggested that at a CK 19 mRNA copy number of greater than 1.0×10^5 is the only independent predictor of the presence of 4 or more nonsentinel node metastases (p=0.014). In addition to this, a recent study conducted at our institution showed that no nodes with mRNA copy number below 1400 on OSNA had metastases in additional nodes at ANC. These results suggest a relationship between mRNA copy number and the presence of non-sentinel lymph node metastases. Our study allowed us to define a threshold below which no metastases are expected in subsequent analysis of non-sentinel lymph nodes. 43 With greater increase and familiarity in using the OSNA technique, ongoing studies will enable refinement of them RNA copy numbers thresholds to become reliable surrogate markers for axillary node tumor burden and staging of axillary disease. Accurate prediction of non-sentinel nodal involvement intraoperatively through molecular analysis, would ultimately allow full assessment of the axillary nodal status without inflicting the potential morbidity of additional axillary surgery. Table 3 summarises the intraoperative techniques in use. In conclusion, intraoperative assessment of the sentinel node is worthwhile, and based on the expertise and resources available in each institution, a choice can be made between imprint cytology,

frozen section or molecular diagnosis.

Conflicts of interests

The authors declare no conflict of interest.

References

- 1. Goldhirsch A, Ingle JN, Gelber RD, Coates AS, Thurlimann B, Senn HJ. Thresholds for therapies: highlights of the St Gallen International Expert Consensus on the primary therapy of early breast cancer 2009. Ann Oncol 2009; 20(8): 1319-29.
- 2. Goyal A, Newcombe RG, Chhabra A, Mansel RE. Morbidity in breast cancer patients with sentinel node metastases undergoing delayed axillary lymph node dissection (ALND) compared with immediate ALND. Ann Surg Oncol 2008; 15(1): 262-7.
- 3. Layfield DM, Agrawal A, Roche H, Cutress RI. Intraoperative assessment of sentinel lymph nodes in breast cancer. Br J Surg 2011; 98(1): 4-17.
- 4. Johns R, Dabbas N, McDowell A, Gabriel G, Agrawal A, Cree I, *et al.* Breast Cancer Sentinel Node Intraoperative Molecular Diagnosis: GeneSearch BLN assay vs. Metasin assay. Eur J Surg Oncol 2011; 37(5): S6-S7.
- Al-Ramadhani S, Sai-Giridhar P, George D, Gopinath P, Arkoumani E, Jader S, et al. Metasin- An Intra-Operative RT-qPCR Assay to Detect Metastatic Breast Cancer in Sentinel Lymph Nodes. Int J Mol Sci 2013; 14(7): 12931-52.
- 6. Liu LC, Lang JE, Lu Y, Roe D, Hwang SE, Ewing CA, et al. Intraoperative frozen section analysis of sentinel lymph nodes in breast cancer patients: a meta-analysis and single-institution experience. Cancer 2011; 117(2): 250-8.
- 7. van Deurzen CH, de Boer M, Monninkhof EM, Bult P, van der Wall E, Tjan-Heijnen VC, *et al.* Non-sentinel lymph node metastases associated with isolated breast cancer cells in the sentinel node. J Natl Cancer Inst 2008; 100(22): 1574-80.
- 8. Cserni G. Sentinel lymph-node biopsy-based prediction of further breast cancer metastases in the axilla. Eur J Surg Oncol 2001; 27(6): 532-8.
- 9. Tew K, Irwig L, Matthews A, Crowe P, Macaskill P. Meta-analysis of sentinel node imprint cytology in breast cancer. Br J Surg 2005; 92(9): 1068-80.
- 10. Cox C, Centeno B, Dickson D, Clark J, Nicosia S, Dupont E, *et al.* Accuracy of intraoperative imprint cytology for sentinel lymph node evaluation in the treatment of breast carcinoma. Cancer 2005; 105(1): 13-20.
- 11. Barranger E, Antoine M, Grahek D, Callard P, Uzan S. Intraoperative imprint cytology of sentinel nodes in breast cancer. J Surg Oncol 2004;86(3): 128-33.

- 12. Chicken DW, Kocjan G, Falzon M, Lee AC, Douek M, Sainsbury R, *et al.* Intraoperative touch imprint cytology for the diagnosis of sentinel lymph node metastases in breast cancer. Br J Surg 2006; 93(5): 572-6.
- Hamidian Jahromi A, Narayanan S, MacNeill F, Osin P, Nerurkar A, Gui G. Testing the feasibility of intra-operative sentinel lymph node touch imprint cytology. Ann R Coll Surg Engl 2009; 91(4): 336-9.
- 14. Contractor K, Gohel M, Al-Salami E, Kaur K, Aqel N, Nigar E, *et al.* Intra-operative imprint cytology for assessing the sentinel node in breast cancer: results of its routine use over 8 years. Eur J Surg Oncol 2009; 35(1): 16-20.
- 15. Blumencranz P, Whitworth PW, Deck K, Rosenberg A, Reintgen D, Beitsch P, *et al.* Scientific Impact Recognition Award. Sentinel node staging for breast cancer: intraoperative molecular pathology overcomes conventional histologic sampling errors. Am J Surg 2007; 194(4):426-32.
- 16. Tsujimoto M, Nakabayashi K, Yoshidome K, Kaneko T, Iwase T, Akiyama F, et al. One-step nucleic acid amplification for intraoperative detection of lymph node metastasis in breast cancer patients. Clin Cancer Res 2007; 13(16): 4807-16.
- 17. Bernet L, Cano R, Martinez M, Duenas B, Matias-Guiu X, Morell L, *et al.* Diagnosis of the sentinel lymph node in breast cancer: a reproducible molecular method: a multicentric Spanish study. Histopathology 2011; 58(6): 863-9
- 18. Visser M, Jiwa M, Horstman A, Brink AA, Pol RP, van Diest P, *et al.* Intra-operative rapid diagnostic method based on CK19 mRNA expression for the detection of lymph node metastases in breast cancer. Int J Cancer 2008; 122(11): 2562-7.
- 19. Tamaki Y, Akiyama F, Iwase T, Kaneko T, Tsuda H, Sato K, *et al.* Molecular detection of lymph node metastases in breast cancer patients: results of a multicenter trial using the one-step nucleic acid amplification assay. Clin Cancer Res 2009; 15(8): 2879-84.
- 20. Snook KL, Layer GT, Jackson PA, de Vries CS, Shousha S, Sinnett HD, et al. Multicentre evaluation of intraoperative molecular analysis of sentinel lymph nodes in breast carcinoma. Br J Surg 2011; 98(4): 527-35.
- 21. Feldman S, Krishnamurthy S, Gillanders W, Gittleman M, Beitsch PD, Young PR, et al. A novel automated assay for the rapid identification of metastatic breast carcinoma in sentinel lymph nodes. Cancer 2011; 117(12): 2599-607.
- 22. Schem C, Maass N, Bauerschlag DO, Carstensen MH, Loning T, Roder C, *et al.* One step nucleic

- acid amplification-a molecular method for the detection of lymph node metastases in breast cancer patients; results of the German study group. Virchows Arch 2009; 454(2): 203-10.
- 23. Le Frere-Belda MA, Bats AS, Gillaizeau F, Poulet B, Clough KB, Nos C, *et al.* Diagnostic performance of one-step nucleic acid amplification for intraoperative sentinel node metastasis detection in breast cancer patients. Int J Cancer 2012; 130(10): 2377-86.
- 24. Osako T, Iwase T, Kimura K, Yamashita K, Horii R, Yanagisawa A, *et al.* Intraoperative molecular assay for sentinel lymph node metastases in early stage breast cancer. Cancer 2011; 117(19): 4365-74.
- 25.Notomi T, Okayama H, Masubuchi H, Yonekawa T, Watanabe K, Amino N, *et al.* Loop-mediated isothermal amplification of DNA. Nucleic Acids Res 2000; 28(12): E63.
- 26. Vilardell F, Novell A, Martin J, Santacana M, Velasco A, Diez-Castro MJ, *et al.* Importance of assessing CK19 immunostaining in core biopsies in patients subjected to sentinel node study by OSNA. Virchows Arch 2012; 460(6): 569-75.
- 27. Parikh RR, Yang Q, Higgins SA, Haffty BG. Outcomes in young women with breast cancer of triple-negative phenotype: the prognostic significance of CK19 expression. Int J Radiat Oncol Biol Phys 2008; 70(1): 35-42.
- 28. Remoundos D-D, Joshi M, Ahmed F, Chia Y, Cunnick G. The clinical incidence of cytokeratin- 19 negative breast cancers. Eur J Surg Oncol 39(5): 516.
- 29. Guillen-Paredes MP, Carrasco-Gonzalez L, Chaves-Benito A, Campillo-Soto A, Carrillo A, Aguayo-Albasini JL. [One-step nucleic acid amplification (OSNA) assay for sentinel lymph node metastases as an alternative to conventional postoperative histology in breast cancer: A costbenefit analysis]. Cir Esp 2011; 89(7): 456-62.
- 30. Austwick MR, Clark B, Mosse CA, Johnson K, Chicken DW, Somasundaram SK, *et al.* Scanning elastic scattering spectroscopy detects met astatic breast cancer in sentinel lymph nodes. J Biomed Opt 2010; 15(4): 047001.
- 31. Shah-Khan M, Boughey JC. Evolution of axillary nodal staging in breast cancer: clinical implications of the ACOSOG Z0011 trial. Cancer Control 2012; 19(4): 267-76.
- 32. Bilimoria KY, Bentrem DJ, Hansen NM, Bethke KP, Rademaker AW, Ko CY, *et al.* Comparison of sentinel lymph node biopsy alone and completion axillary lymph node dissection for node-positive breast cancer. J Clin Oncol 2009; 27(18): 2946-53.
- 33. Yi M, Giordano SH, Meric-Bernstam F, Mittendorf EA, Kuerer HM, Hwang RF, et al.



- Trends in and outcomes from sentinel lymph node biopsy (SLNB) alone vs. SLNB with axillary lymph node dissection for node-positive breast cancer patients: experience from the SEER database. Ann Surg Oncol 2010; 17 Suppl 3(3)43-51.
- 34. Reznik J, Cicchetti MG, Degaspe B, Fitzgerald TJ. Analysis of axillary coverage during tangential radiation therapy to the breast. Int J Radiat Oncol Biol Phys 2005; 61(1): 163-8.
- 35. Olivotto IA, Chua B, Elliott EA, Parda DS, Pierce LJ, Shepherd L, *et al.* A clinical trial of breast radiation therapy versus breast plus regional radiation therapy in early-stage breast cancer: the MA20 trial. Clin Breast Cancer 2003; 4(5): 361-3.
- 36. Galimberti V, Cole BF, Zurrida S, Viale G, Luini A, Veronesi P, *et al.* Axillary dissection versus no axillary dissection in patients with sentinel-node micrometastases (IBCSG 23-01): a phase 3 randomised controlled trial. Lancet Oncol 2013; 14(4): 297-305.
- 37. Straver ME, Meijnen P, van Tienhoven G, van de Velde CJ, Mansel RE, Bogaerts J, *et al.* Role of axillary clearance after a tumor-positive sentinel node in the administration of adjuvant therapy in early breast cancer. J Clin Oncol 2010; 28(5): 731-7.
- 38. Lyman GH, Temin S, Edge SB, Newman LA, Turner RR, Weaver DL, *et al.* Sentinel lymph node biopsy for patients with early-stage breast cancer: American Society of Clinical Oncology clinical practice guideline update. J Clin Oncol 2014; 32(13): 1365-83.

- 39. Lyman GH, Giuliano AE, Somerfield MR, Benson AB, 3rd, Bodurka DC, Burstein HJ, *et al.* American Society of Clinical Oncology guideline recommendations for sentinel lymph node biopsy in early-stage breast cancer. J Clin Oncol 2005; 23(30): 7703-20.
- 40. Cserni G. Complete sectioning of axillary sentinel nodes in patients with breast cancer. Analysis of two different step sectioning and immunohistochemistry protocols in 246 patients. J Clin Pathol 2002; 55(12): 926-31.
- 41. Ohi Y, Umekita Y, Sagara Y, Rai Y, Yotsumoto D, Matsukata A, *et al.* Whole sentinel lymph node analysis by a molecular assay predicts axillary node status in breast cancer. Br J Cancer 2012; 107(8): 1239-43.
- 42. Osako T, Iwase T, Kimura K, Horii R, Akiyama F. Sentinel node tumor burden quantified based on cytokeratin 19 mRNA copy number predicts nonsentinel node metastases in breast cancer: molecular whole-node analysis of all removed nodes. Eur J Cancer 2013; 49(6): 1187-95.
- 43. Banerjee SM, Michalopoulos NV, Williams NR, Davidson T, El Sheikh S, McDermott N, *et al.* Detailed evaluation of one step nucleic acid (OSNA) molecular assay for intra-operative diagnosis of sentinel lymph node metastasis and prediction of non-sentinel nodal involvement: Experience from a London Teaching Hospital. Breast 2014; 23(4): 378-84.