

Revised European Society of Endocrinology Clinical Practice Guideline for the management of aggressive pituitary tumours and pituitary carcinomas

Gerald Raverot,^{1,2,*} Pia Burman,³ Ana Paula Abreu,⁴ Anthony P. Heaney,⁵ Leonie van Hulsteijn,^{6,7} Andrew L. Lin,⁸ Hani Marcus,^{9,10} Ann McCormack,^{11,12,13} Giuseppe Minniti,^{14,15} Stephan Petersenn,^{16,17} Vera Popovic,¹⁸ Marily Theodoropoulou,¹⁹ Jacqueline Trouillas,² and Olaf M. Dekkers^{7,20,21}

¹Endocrinology Department, Reference Centre for Rare Pituitary Diseases HYPO, “Groupement Hospitalier Est” Hospices Civils de Lyon, Bron F-69677, France

²Lyon 1 University, Claude Bernard University, Lyon F-69008, France

³Department of Endocrinology, Skåne University Hospital, Lund University, Malmö SE-205 02, Sweden

⁴Brigham and Women’s Hospital, Division of Endocrinology, Diabetes and Hypertension/Harvard Medical School, Boston, MA 02115, United States

⁵Division of Endocrinology, David Geffen School of Medicine at UCLA, Los Angeles, CA 90064, United States

⁶European Society of Endocrinology, Bristol, BS34 8YU, United Kingdom

⁷Department of Clinical Epidemiology, Leiden University Medical Center, 2333 ZA Leiden, The Netherlands

⁸Departments of Neurology and Neurosurgery, Multidisciplinary Pituitary and Skull Base Tumor Center, Memorial Sloan Kettering Cancer Center, New York, NY 10065, United States

⁹Department of Neurosurgery, National Hospital for Neurology and Neurosurgery, London WC1N 3BG, United Kingdom

¹⁰Division of Neurosurgery, UCL Queen Square Institute of Neurology, London WC1N 3BG, United Kingdom

¹¹Garvan Institute of Medical Research, Sydney, NSW 2010, Australia

¹²Department of Endocrinology, St Vincent’s Hospital, Sydney, NSW 2010, Australia

¹³St Vincent’s Clinical School, University of New South Wales, Sydney, NSW 2010, Australia

¹⁴Department of Radiological Sciences, Oncology and Anatomical Pathology, Sapienza University of Rome, Policlinico Umberto I, Rome 00161, Italy

¹⁵IRCCS Neuromed, Pozzilli IS 86077, Italy

¹⁶ENDOC Center for Endocrine Tumors, Hamburg 22587, Germany

¹⁷University of Duisburg-Essen, Essen 45141, Germany

¹⁸Faculty of Medicine, University of Belgrade, Belgrade 11 000, Serbia

¹⁹Department of Medicine IV, LMU University Hospital, LMU Munich, Munich 813777, Germany

²⁰Department of Endocrinology and Metabolism, Leiden University Medical Center, Leiden 2333ZG, The Netherlands

²¹Department of Clinical Epidemiology, Aarhus University, Aarhus 8200, Denmark

*Corresponding author: Fédération d’Endocrinologie, Centre de Référence des Maladies Rares Hypophysaires, Groupement Hospitalier Est, Hospices Civils de Lyon, 8 av. Doyen Lepine, 69677 Bron Cedex, AuRA, France. Email: gerald.raverot@chu-lyon.fr

Abstract

Pituitary tumours, originating from endocrine cells of the anterior pituitary, are quite common, and in most cases well-controlled by surgery or medical treatment. However, a small subset of pituitary tumours presents with multiple local recurrences or tumour progression despite combined surgical, medical or radiotherapeutic treatment. These are known as aggressive pituitary tumours (APT); also called aggressive pituitary neuroendocrine tumours (PitNETs); or, in the rare case of metastases, pituitary carcinomas (PC) or metastatic PitNETs. Early identification of APT is challenging but is of major clinical importance as they are associated with an increased morbidity and mortality even in the absence of metastases. Here, we provide a revision of the first international, interdisciplinary European Society of Endocrinology (ESE) clinical practice guideline on APTs and PC (2018). Since publication of the 2018 guideline, results from the second ESE survey on APT and PC were published, and more data on APT treatment, including temozolomide, immune checkpoint inhibitors and bevacizumab, emerged. These data are reviewed in this guideline and translated into a practical algorithm to guide APT and PC management. Furthermore, standardized reporting of imaging and histopathological investigations of these tumours is proposed, and the role of molecular analysis is discussed. Last, a section is dedicated to special circumstances such as APT in pregnancy.

Keywords: pituitary adenoma, aggressive pituitary tumour-Pituitary carcinoma, prognosis, therapy

Received: April 18, 2025. Editorial Decision: April 22, 2025

© The Author(s) 2025. Published by Oxford University Press on behalf of European Society of Endocrinology.

This is an Open Access article distributed under the terms of the Creative Commons Attribution-NonCommercial License (<https://creativecommons.org/licenses/by-nc/4.0/>), which permits non-commercial re-use, distribution, and reproduction in any medium, provided the original work is properly cited. For commercial re-use, please contact reprints@oup.com for reprints and translation rights for reprints. All other permissions can be obtained through our RightsLink service via the Permissions link on the article page on our site—for further information please contact journals.permissions@oup.com.

Summary of the recommendations

The recommendations (R) are worded as recommend (strong recommendation) and suggest (weak recommendation). The quality of evidence behind the recommendations is classified as very low (⊕○○○), low (⊕⊕○○), moderate (⊕⊕⊕○), or strong (⊕⊕⊕⊕) (see further section 2.3).

1. General remarks

R 1.1 We recommend that patients with an aggressive pituitary tumour (APT) or pituitary carcinoma (PC) should be discussed in an expert multidisciplinary pituitary team meeting (endocrinologist, neurosurgeon, neuropathologists, neuroradiologist, radiation oncologist, oncologist).

2. Assessment of aggressiveness

2.1 Diagnosis of an APT

R 2.1.1 We recommend the diagnosis of an APT be considered in patients with an invasive tumour, and either 1. unusually rapid tumour progression or 2. clinically relevant tumour progression despite optimal standard therapies (surgery, radiotherapy and conventional medical treatments).

R 2.1.2 We recommend that imaging (MRI in most instances) be used for quantification of tumour dimensions, defining invasion, and establishing progression. We suggest that following a new treatment, tumour progression should additionally be reported according to RECIST (Response Evaluation Criteria in Solid Tumours) 1.1.

R 2.1.3 We suggest radiological re-evaluation within 3–6 months in patients with suspicion of having an aggressive pituitary tumour based on clinical, radiological, and pathological features.

R 2.1.4 We recommend full pituitary hormonal evaluation in patients with aggressive pituitary tumours.

R 2.1.5 We recommend screening for metastatic disease in patients with aggressive pituitary tumours, and either 1. site-specific symptoms or 2. discordant biochemical and radiological findings or 3. before commencing chemotherapy. We suggest that metastatic screening should include at least brain and spine MRI, and some method for whole body evaluation (eg, FDG-PET, DOTATOC-PET).

2.2 Potential predictors of aggressiveness in pituitary tumours

R 2.2.1 We recommend that the histopathological diagnosis of pituitary tumours includes immunohistochemical stains for pituitary hormones, assessment of proliferation with mitotic count, and with Ki67/MIB1 index, and p53 immunostains. We recommend to perform immunostaining for pituitary-specific transcription factors in non-functioning tumours in the case of negative staining for pituitary hormones, and to exclude metastasis from other tumours or other tumours of the sellar region when these factors are negative.

R 2.2.2 We suggest to stratify pituitary tumours according to their proliferative status and radiological signs of invasion. (⊕○○○)

R 2.2.3 We suggest interpretation of the pathological diagnosis in the clinical context of the individual patient. (⊕○○○)

R 2.2.4 We suggest molecular analysis, specifically, testing for somatic variants in genes that have been associated with aggressive behaviour: TP53 and SF3B1 in lactotroph

tumours refractory to treatment with dopamine agonists, and TP53 and ATRX in corticotroph macroadenomas.

R 2.2.5 In patients with aggressive pituitary tumours, we suggest germline genetic testing based on young age at presentation or family history of pituitary tumours, endocrine neoplasia, or other syndromes as recommended for patients with non-aggressive pituitary tumours. (⊕○○○)

3. Therapeutic options

3.1 Role of surgery

R 3.1.1 We recommend surgery should be performed by an expert neurosurgeon with extensive experience in pituitary surgery. (⊕⊕○○)

R 3.1.2 We recommend discussion with an expert neurosurgeon regarding repeat surgery prior to consideration of other treatment options.

3.2 Role of radiotherapy

R 3.2.1 We recommend radiotherapy (RT) to improve tumour control in patients with clinically relevant tumour progression despite surgery and standard medical treatment. (⊕⊕○○)

R 3.2.2 We suggest adjuvant radiotherapy, typically 3–6 months following surgery, be considered in the setting of a clinically relevant invasive tumour remnant with proliferation markers and/or genetic alterations, strongly indicating aggressive behaviour. (⊕○○○)

R 3.2.3 In case of rapid progression despite previous RT, we suggest considering a second course of RT after careful assessment of dose accumulation to the brain, chiasm and cranial nerves in close proximity to the target tumour.

3.3 Standard medical therapies

R 3.3.1 We recommend standard medical treatment (somatostatin receptor ligand and/or dopamine agonist) in functioning pituitary tumours with maximally tolerated doses in order to control tumour growth and hormone excess, as per current guidelines. (⊕⊕○○)

3.4 Chemotherapies

R 3.4.1 We recommend use of temozolomide monotherapy as first line chemotherapy for aggressive pituitary tumours and pituitary carcinomas, following documented tumour progression. (⊕⊕○○)

R 3.4.2 We recommend use of temozolomide standard dosing regimen: 150–200 mg/m² for 5 consecutive days every 28 days. (⊕○○○)

R 3.4.3 We suggest to consider concurrent temozolomide and a course of radiotherapy in cases of rapid tumour progression of a large residual, inaccessible to additional surgery, particularly in the presence of high proliferative markers and/or somatic mutations suggestive of a poor prognosis (see R 2.2.4), or when a rapid tumour response is required. (⊕○○○)

R 3.4.4 We recommend first evaluation of temozolomide treatment response after 3 cycles. If tumour progression is demonstrated, temozolomide treatment should be ceased. (⊕⊕○○)

R 3.4.5 We recommend monitoring of haematological parameters, liver function tests and careful clinical observation for potential adverse effects during treatment. (⊕⊕⊕○)

R 3.4.6 In patients responding to a first course of temozolomide, defined either as partial tumour regression, or

tumour stabilization after documented rapid progression during the 6-month period preceding start of temozolomide, we recommend that treatment is continued for 12 months and thereafter guided by the efficacy and tolerability, with consideration for longer duration in patients where response has not plateaued. Treatment duration exceeding 24 months must be weighed against a potential risk for cumulative severe toxicity. (⊕○○○)

R 3.4.7 *In patients who develop a recurrence following prior response to temozolomide treatment we suggest a second trial of 3 cycles of temozolomide. (⊕○○○)*

R 3.4.8 *We suggest molecular testing in patients with tumour progression on temozolomide in order to guide potential treatment choices.*

R 3.4.9 *We suggest considering a trial with immune checkpoint inhibitors (ICI) in patients with pituitary carcinoma and rapid tumour progression after treatment with temozolomide. Tumour agnostic data support the use of immune checkpoint inhibitors in tumours that are either mismatch repair deficient (MMRd) or exhibit high tumour mutational burden, supporting the use in pituitary tumours with these molecular features.*

Otherwise, we recommend participation in clinical studies as the data supporting the use of cytotoxic chemotherapy, besides temozolomide, and targeted agents in this tumour type remain limited. (⊕○○○)

3.5 Local treatment of metastatic disease

R 3.5.1 *In patients with oligo-metastatic disease we suggest consideration of loco-regional therapies, either as stand-alone treatment or in combination with systemic treatment. (⊕○○○)*

4. Follow-up of an aggressive pituitary tumour

R 4.1 *We recommend that imaging (MRI in most instances) be performed every 2-12 months as guided by prior tumour progression rate, the presence of residual tumour post-surgery, and/or location of the tumour (proximity to vital structures). (⊕○○○)*

R 4.2 *We recommend pituitary hormonal evaluation be performed every 3-12 months as guided by the clinical context. (⊕○○○)*

Introduction

This guideline covers tumours arising from the endocrine cells of the anterior pituitary; for simplicity, they will be referred to as pituitary tumours. Recent extensive reviews cover all the epidemiological data, biological characteristics and treatment options for classically benign pituitary tumours.^{1,2} The current guideline focuses on the management of these exceptional cases of aggressive pituitary tumours and carcinomas.

The prevalence of clinically relevant pituitary tumours is 70-100 cases per 100 000 with an annual incidence of 4 new cases per 100 000,³⁻⁵ depending on age and sex.⁵ The clinical behaviour of pituitary tumours is highly variable: some remain stable for long periods; many grow slowly, and in rare cases, rapid tumour growth is observed. Post-operatively, about 30% of patients show tumour regrowth up to even 30 years after surgery, with an increased risk of tumour regrowth in the presence of visible residual tumour.⁶ A small subset of pituitary tumours, characterized by rapid tumour progression or clinically relevant tumour progression despite optimal therapy,

are clinically defined as aggressive pituitary tumours (APT). The prevalence of APTs is not known, but is estimated to be 1% or less of clinically apparent pituitary tumours.⁷ APTs often, but not always, exhibit one or more of the proliferation markers (Ki-67 index of $\geq 3\%$, increased mitoses ($n > 2$), and p53 expression). Tumours exhibiting 2 or 3 proliferative markers account for 2.5%-10% in surgical series.⁸⁻¹¹ Pituitary carcinomas (PC) or metastatic pituitary neuroendocrine tumours (PitNETs),¹² defined by the presence of cranio-spinal and/or distant metastasis, are extremely rare; for about 0.2% of pituitary tumours,¹³ there are around 200 published cases.¹³ Early identification of APTs is challenging but is of major clinical importance as they are associated with an increased morbidity and mortality even in the absence of metastases.¹⁴⁻¹⁶

This guideline is an update of the 2018 European Society of Endocrinology guideline and provides recommendations for the management of APT/PC based on the current evidence.

Methods

Guideline working group

This guideline revision was initiated by the European Society of Endocrinology (ESE). The chair (G.R.) was appointed by the ESE Clinical Committee. O.D. served as the methodology lead, L.v.H. joined the guideline working group for methodology and organizational support. Members of the working group (authors) were appointed by the chair and approved by the ESE Clinical Committee: endocrinologists (A.P.A. [Endocrine Society Representative], V.P., P.B., A.P.H., A.M.C., S.P.), a neuro-oncologist (A.L.), a radiation oncologist (G.M.), a pathologist (J.T.), a molecular biologist (M.T.), and a neurosurgeon (H.M.). The working group had in-person meetings in June 2023 and February 2024. All participants completed conflict of interest forms (see [Table S1](#)).

Prior to publication, a draft of the guideline was reviewed by two patient representatives and four experts in the field (see [Acknowledgments](#)). Revision of the guideline was based on feedback from ESE members and following presentation at the European Congress of Endocrinology 2024 (Stockholm). All comments and suggestions were discussed and implemented as deemed appropriate by the working group (see [Table S14](#)).

Target group

This document was developed for healthcare providers of patients with APT and PC, and served as a source document for the preparation of educational material published on the ESE website, to empower patients with APT and PC and their clinicians.

Endorsement by other societies

To achieve wide acceptance of the guidelines within the clinical community of the different disciplines involved in the management of APT and PC, the draft of the guideline document was submitted to several other professional/learned societies. Finally, the following societies endorsed the present guideline: the Endocrine Society, the Pituitary Society, the European Pituitary Pathology Group, and the European NeuroEndocrine Association.

Aims

The overall purpose of this guideline is to provide clinicians with practical guidance for the identification and management of patients with APT and PC. In clinical practice, both the

recommendations and the clinical judgment of treating physicians should be taken into account. Recommendations are not meant to replace clinical acumen and may need adaptation to local circumstances.

Summary of methods used for guideline development

The methods used have been described in more detail previously.^{17,18} In short, the guideline used GRADE (Grading of Recommendations Assessment, Development and Evaluation) as a methodological base. The first step was to define the clinical questions (see Section 2.4), the second being a systematic literature search (see Section 2.5). After including relevant articles, we (1) estimated an average effect for specific outcomes (if possible), and (2) rated the quality of the evidence. The quality of evidence behind the recommendations is classified as very low (⊕○○○), low (⊕⊕○○), moderate (⊕⊕⊕○), or strong (⊕⊕⊕⊕).

For the recommendations we considered: (1) quality of the evidence, 2) balance of desirable and undesirable outcomes, 3) values and preferences (patient preferences, goals for health, costs, management inconvenience, feasibility of implementation, etc).^{17,18} The recommendations are worded as *recommend* (strong recommendation) or *suggest* (weak recommendation). Formal evidence syntheses were performed and graded only for recommendations addressing our initial clinical questions. It is important to emphasize that there is no direct translation from the (quality of) evidence to the strength of a recommendation, and there might be situations when a recommendation is strong even if the quality of evidence is low.¹⁹ Recommendations based on good practice were not graded. Recommendations were derived from a majority consensus of the guideline development committee, but substantive disagreements could be acknowledged in the manuscript. All recommendations provided are accompanied by an explanation.

Clinical questions and eligibility criteria

In the 2018 guideline, a systematic review was performed regarding the efficacy of different treatment regimens in APT and PC.²⁰ Mostly studies on temozolomide treatment were included, reporting a positive treatment effect in 47% (95%CI, 36%-58%) of patients.²⁰ Since then, more data have become available regarding the use of temozolomide in APT and PC.^{16,21,22} For the guideline revision, it was decided to update the literature review of the therapy efficacy of temozolomide, as well as other treatment options for APT/PC. In addition, possible predictors of treatment response were reviewed.

It was also acknowledged that predicting clinical behaviour in pituitary tumours remains challenging. It was decided to systematically review literature to try to estimate the average growth rate in pituitary tumours, to identify those with aggressive growth, and possible predictors of clinically aggressive behaviour.

The clinical questions for the systematic reviews are summarized in Table 1. Eligible study designs were observational/single-arm cohort studies. Eligible articles were required to present data on adult patients (≥ 18 years), with a minimum of 3 patients for studies on treatment, and a minimum of 10 patients in studies assessing predictive factors (to reduce the risk of selection bias). Definition of APT/PC had to comply with the definition used in this guideline. In studies concerning growth velocity and treatment response, tumour volume had to be evaluated by magnetic resonance imaging (MRI).

Studies reporting patients who were already included in the second ESE Survey (describing clinical and pathological characteristics and treatment outcomes in a large cohort of APT/PC patients)¹⁶ were excluded. Eligible studies were restricted to languages familiar to the authors (English, French, German, and Dutch). Authors were contacted for clarification when reported data were not sufficient for data extraction.

Description of search and selection of literature

PubMed, MEDLINE, Embase, Web of Science, and Cochrane Library were searched with the help of a specialized librarian to identify potentially relevant studies. The literature searches for questions I, II, III-IIIa and IV were performed in August 2023, March 2024, July 2023, and January 2024, respectively. Searches can be found in Appendix 1 (see section on supplementary materials at the end of this guideline).

All studies obtained from the searches were entered into reference manager software (EndNote X20, Clarivate Analytics, Philadelphia, PA), and titles and abstracts were screened. Potentially relevant studies were retrieved for detailed assessment. References of included studies were assessed for additional relevant articles.

The literature search for clinical question I (growth velocity in pituitary tumours) resulted in 485 papers. After assessment, 11 studies were included (see Table 1). For clinical question II (predictors of aggressive behaviour), 428 papers were identified, of which 4 were included.

For clinical question III and clinical sub-question IIIa ([predictors of] therapy efficacy), 557 articles were identified; 11 articles were included for clinical question III, of which 6 for clinical sub-question IIIa. For clinical question IV (optimal treatment of isolated metastases of pituitary carcinomas), none of the 675 identified papers could be included.

Summary and interpretation of evidence from the systematic reviews

Clinical question I: what is the normal growth velocity in pituitary tumours?

Eleven studies assessing the growth velocity of pituitary tumours in a total of 759 patients (387 tumours were non-functioning) were included.²³⁻³³ Mean duration of follow-up ranged from 1 to 8 years. Outcome measures were reported in mm/year, mm³/year, or tumour volume doubling time (TVDT). Importantly, these outcome measures may not accurately capture the variable growth pattern of pituitary tumours; there may be extended periods of clinical quiescence followed by a period of rapid tumour growth. Details of included studies and GRADE assessment can be found in Tables S2 and S3. Overall, the quality of evidence was very low.

Patients were divided into a treatment-naïve group (209 patients; 150 non-functioning tumours) and a surgically treated group with tumour remnants (550 patients, 153 with preoperative tumour measurements, 319 non-functioning tumours). One of the studies in the treatment-naïve group did not report exact proportions of micro- and macroadenomas at baseline²⁶; 87% of the remaining 150 pituitary tumours were macroadenomas. After a mean follow-up ranging from 3 to 7 years, 44% of pituitary tumours in the treatment-naïve group increased in size, while 37% remained stable and 19% decreased (Figure 1). Studies ($n = 3$) in this group assessing growth velocity in two dimensions reported growth velocities of a mean of 0.5 and 0.6, and a median

Table 1. Clinical questions.

Clinical question	Search criteria				Papers included (n)
	Population	Intervention	Comparison	Outcome	
Question I: What is the normal growth velocity in pituitary tumours? I.e., Is there a cut-off value above which to define a tumour as aggressive?	Individuals with pituitary tumours	—	—	Growth velocity in %/year, mm ³ /year or mm/year	11 ²³⁻³³
Question II: Are there predictors for clinically aggressive behaviour?	Individuals with aggressive pituitary tumours/pituitary carcinomas	Predictor(s) Clinical, biochemical, pathological or molecular parameters		Clinically aggressive behaviour	4 ³⁴⁻³⁷
Question III: What is the efficacy of different treatment regimens in aggressive pituitary tumours/pituitary carcinomas? Sub-question IIIa: Are there predictors for treatment response (ie, radiological or biochemical)?	Individuals with aggressive pituitary tumours/pituitary carcinomas	Intervention Temozolomide, immune checkpoint inhibitors, bevacizumab, radiotherapy Predictor(s) Clinical, biochemical, pathological or molecular parameters	Comparison Comparative, placebo or no treatment	1. Radiological response (eg, complete response/partial response/stable disease/progressive disease as defined by tumour volume/tumour diameter or development of metastases), biochemical response (control of hormonal overproduction) 2. Progression-free/overall survival 3. Adverse effects/toxicity	17 ^{15,16,21,22,38-50} 6 ^{22,39,42,45,46,49}
Question IV: What is the optimal treatment of metastases of pituitary carcinomas?	Individuals with isolated metastases of pituitary carcinomas	Intervention Treatment A	Comparison None/treatment B (or C, etc)	Treatment response (eg, radiological response of metastases), biochemical response (control of hormonal overproduction), (progression-free/overall survival, adverse effects/toxicity)	0

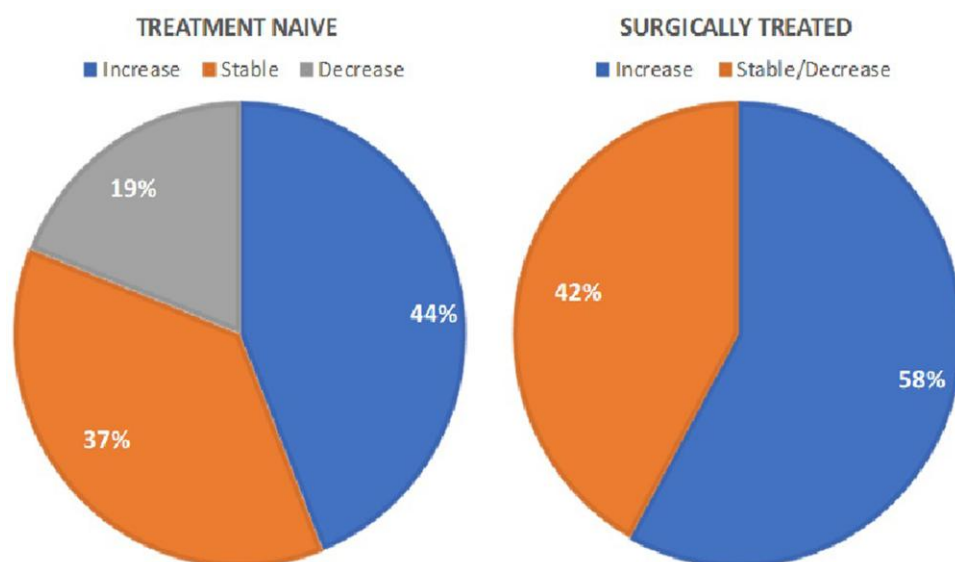

**Figure 1.** Growth pattern of pituitary tumours.

of 0.8 mm/year, respectively.^{23,24,32} Studies ($n=3$) assessing growth velocity in a volumetric fashion, reported mean growth velocities of 236, 340 and 1861 mm³/year, respectively^{24,26,30};

one study reported TVDT prior to surgery, with a mean of 38 months.²⁷ Except for the latter study reporting on preoperative growth velocity, growth velocity in treatment-naïve tumours is

likely not a good reflection of growth velocity in treated tumours, as they might present with a different clinical course.

In the surgically treated group after a mean follow-up ranging from 1 to 8 years, 58% of pituitary tumour remnants increased in size; 42% remained stable or decreased (Figure 1). Except for two studies that did not report exact proportions of micro- and macroadenomas at baseline,^{25,31} all pituitary tumours in this group were macroadenomas. Median reported postoperative TVDTs were 28 and 35 months,^{25,28} and the mean was 39 and 61 months.^{27,33} Three other studies reported growth velocities of tumour remnants of a median 446 mm³/year²⁹ and mean 311 mm³/year (23 mm³/year for patients requiring secondary therapy)³¹ and 3713 mm³/year.³⁰ Of note, in the latter study, patients with large tumour remnants (mean, 8.7 cm³) were included, which might explain the large growth velocity.

Two studies included remnants of functioning tumours and non-functioning tumours and stratified TVDT; one study did not find a difference (median, 34 vs 35 months, respectively),²⁵ while another study reported a shorter TVDT for functioning than for non-functioning tumours (mean, 29 vs 42 months, respectively).²⁷

Figure S1 illustrates the volumetric growth velocity of surgically treated non-functioning tumours only (section on Supplementary Material).

Based on the results of this literature review, with studies displaying a large variability in growth rate, it was not possible to estimate a growth velocity cut-off value above which a tumour could be considered aggressive.

Clinical question II: are there predictors for clinically aggressive behaviour?

Four studies were selected, assessing several factors of possible clinically aggressive behaviour.³⁴⁻³⁷ Details of included studies and GRADE assessment can be found in Tables S4 and S5. Overall, the quality of evidence was very low.

Although some studies found a positive association between clinically aggressive behaviour and the presence of abundant mitoses, positive p53 immunostaining or tumour

invasiveness,³⁴⁻³⁶ others failed to confirm these associations.^{34,36} Tumour size was larger^{34,35} and Ki-67 index higher³⁴⁻³⁶ in APT compared to pituitary tumours not exhibiting aggressive behaviour. None of the factors mentioned above has been prospectively shown to precisely predict or exclude aggressive behaviour. Grade 2b pituitary tumours (combining invasion and at least 2 proliferation markers above the cut-offs: Ki-67 index $\geq 3\%$, p53 positive, number of mitosis $n > 2$)⁹ were reported to have a sensitivity of 68%,³⁷ and an odds ratio of 3.4 (95%CI, 1.4-8.6)³⁴ for becoming clinically aggressive. Validation in larger cohorts of APTs is needed, and the positive predictive value of 2b, ie, the proportion of 2b tumours that will evolve into APT/PC, remains to be established in detail.

Clinical question III: what is the efficacy of different treatment regimens in APT and PC?

Temozolomide, immune checkpoint inhibitors, bevacizumab and radiotherapy were treatments of interest. Details and grading of included studies can be found in Tables S6-S10. Overall, the quality of evidence (ie, certainty in estimates) was very low. There were no comparative studies identified. Different studies had varying lengths of follow-up, posing challenges when interpreting absolute risks.

Temozolomide. A total of 439 patients were included from 11 single-arm cohort studies and 4 surveys.^{15,16,21,22,38-48} One study combined temozolomide treatment with a second course of irradiation⁴⁶ and one study with capecitabine.⁴⁷ All patients had received multiple lines of treatment before receiving temozolomide. Complete radiological response, partial response, stable disease, and progressive disease were reported in 0.6% (95%CI, 0%-2.5%), 32% (95%CI, 27%-37%), 32% (95%CI, 28%-37%), and 29% (95%CI, 25%-34%) of patients, respectively (Figure 2). It has to be acknowledged that the response was measured at different time points between studies, since a standardized follow-up protocol is lacking.

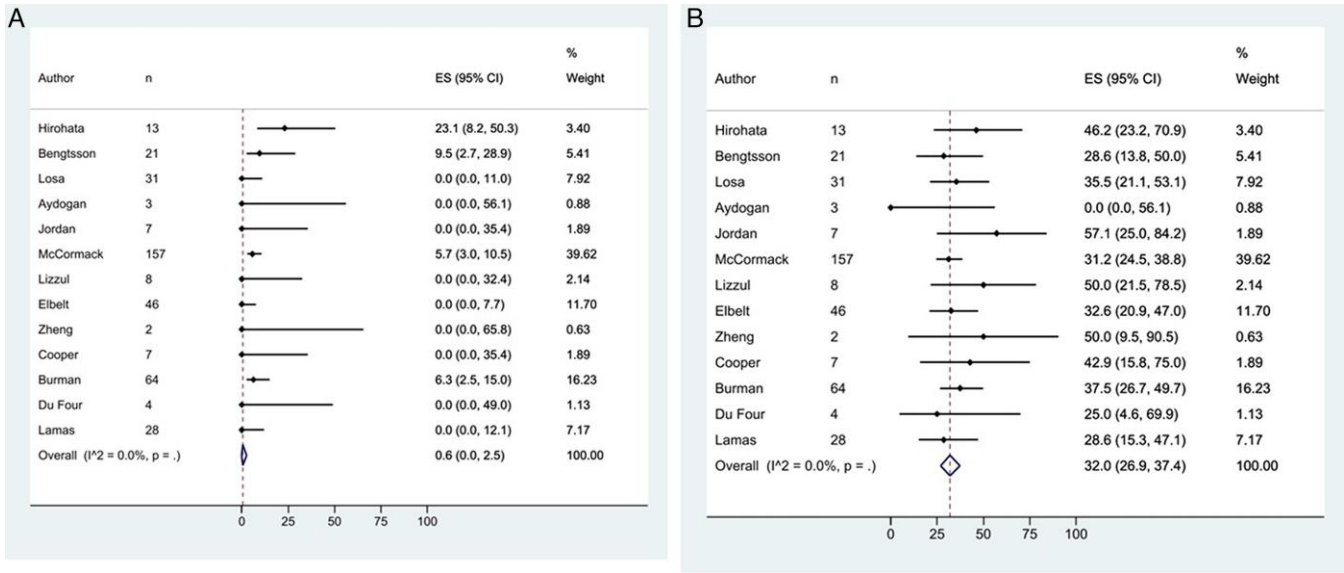

Figure 2. Meta-analysis. X-axis: percentages of patients with (A) complete radiological response and (B) partial radiological response after temozolomide treatment.

Eleven studies assessed biochemical treatment response; decrease or normalization of hormone levels was seen in 19% to 100% of hyperfunctioning tumours.^{15,16,21,22,40,41,43-45,47,48} Two-year progression-free survival was reported in two studies only and ranged from 48% to 64%^{15,22}; 2-year overall survival ranged from 79% to 84%.^{15,22,46} Haematological toxicity was the most reported adverse effect (Table S6).

Immune checkpoint inhibitors. Three studies were included with a total of 25 patients who had tumour progression despite previous treatment with surgery, radiotherapy and temozolomide.^{16,49,50} They received immune checkpoint inhibitor therapy (11 patients single, 14 patients dual therapy) for a mean of 3-13 months. Partial radiological response, stable disease, and progressive disease were reported in 24% (95%CI, 9%-45%), 12% (95%CI, 3%-31%), and 64% (95%CI, 43%-82%) of patients, respectively (Figure 3). There were no patients with a complete response.

Progression-free survival of a mean of 16 months (range, 4-48 months) after the first pembrolizumab dose was reported in four patients with PC.⁵⁰ The other two studies reported a response duration of 3-18 months for partial treatment response and 10-15 months for stable disease.^{16,49}

Two studies assessed biochemical response; a favourable biochemical treatment effect (complete or partial response) was seen in 35% of 17 patients with functioning tumours.

Bevacizumab. There was only one study fulfilling our inclusion criteria: 11 patients in the second ESE survey on management of 171 patients with APT/PC were treated with bevacizumab after multiple treatment modalities.¹⁶ All but one received prior temozolomide. Complete radiological response was not achieved. A partial response with a durability of effect of 16 months was achieved in one patient. Three patients achieved stable disease with a duration of 7, 7.5, and 16 months, respectively. Five patients had progressive disease. In 2 patients, treatment response was difficult to assess. Biochemical response or adverse effects were not reported.

Radiotherapy. In the second ESE survey results of 55 patients who received a second course of radiotherapy, median 5 years (IQR: 3.5-9 years) after the first one were reported (results of first course not considered here since recurrence or progression after a first course of radiotherapy is part of the definition of APT/PC).¹⁶ Various radiotherapy techniques were used, most often single dose (35%; Table S9). Complete radiological

response, partial response, stable disease, and progressive disease were reported in 3% (95%CI, 0.4%-12.5%), 42% (95%CI, 29%-56%), 47% (95%CI, 34%-61%), and 7% (95%CI, 0.2%-18%) of patients, respectively, which was a similar therapeutic effect as to the first course. Duration of effect, biochemical response, or adverse effects were not reported.

Clinical sub-question IIIa: are there predictors for treatment response?

Of the 17 included studies for Clinical question III, 6 assessed predictors of treatment response regarding temozolomide or immune checkpoint inhibitor therapy.^{22,39,42,45,46,49} Details and grading of included studies can be found in Tables S11 and S12. Overall, the quality of evidence was very low. Also, as patient numbers were small, the statistical power to detect effect modification was very low.

Temozolomide. Five studies assessing predictors of temozolomide therapy efficacy found no relation between treatment response and Ki-67 indices or p53 expression.^{22,39,42,45,46} Four studies assessed the predictive value of methylguanine methyltransferase (MGMT) status. Bengtsson *et al.* reported lower median MGMT staining in responders vs non-responders (9% [range, 5-20] vs 93% [range, 50-100], $P < .001$).³⁹ McCormack *et al.* reported a higher rate of no response among patients with high MGMT expression, while complete response was only seen among tumour with low MGMT expression.⁴⁵ Minniti *et al.* reported that median local control was 15 months for patients with MGMT unmethylated tumours and not reached for patients with methylated tumours ($P = .01$).⁴⁶ However, Hirohata *et al.* found no association between MGMT immunoeexpression and temozolomide treatment response.⁴²

Immune checkpoint inhibitors. Ilie *et al.* reported results of ipilimumab monotherapy or combined with nivolumab, in 9 APT and 6 PC (9 corticotroph and 6 lactotroph tumours).⁴⁹ PCs appeared to respond better than APTs; 4 of 6 showed partial tumour response vs none of the APTs. No pathological marker (PD-L1 immunohistochemistry and CD8+ T-cell infiltration) was associated with tumour response; however, numbers are too small to draw firm conclusions from these observations.

In conclusion, no validated predictors of therapy efficacy of temozolomide or immune checkpoint inhibitors in APT/PC patients were identified.

Clinical question IV: what is the optimal treatment of isolated metastases of PCs?

There were no studies identified that systematically assessed the treatment of isolated and/or widespread metastases of PCs.

Recommendations

1. General remarks

R 1.1 We recommend that patients with an APT or PC should be discussed in an expert multidisciplinary pituitary team meeting (endocrinologist, neurosurgeon, neuropathologists, neuroradiologist, radiation oncologist, oncologist).

Reasoning

Diagnosis, management, and treatment of APT and PC remain challenging. Management of these rare tumours should be

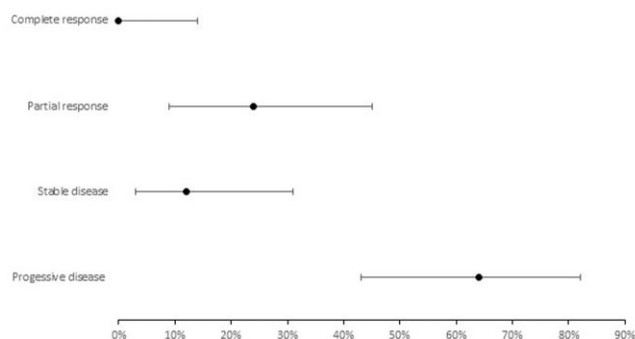

Figure 3. X-axis: percentages of patients with radiological response with immune checkpoint inhibitors.

individualized, taking into account clinical, biochemical, histological and molecular characteristics, as well as the therapeutic sequences performed. Discussion of these cases should take place at a meeting where expertise across all disciplines in managing pituitary tumours is represented, as in pituitary tumour centres of excellence.⁵¹ This enables each of these characteristics to be taken into account, and the best therapeutic option (adapted to the patient's clinical situation) can be decided.

2. Assessment of aggressiveness

2.1 Diagnosis of an APT

R 2.1.1 *We recommend the diagnosis of an APT be considered in patients with an invasive tumour, and either 1. unusually rapid tumour progression or 2. clinically relevant tumour progression despite optimal standard therapies (surgery, radiotherapy and conventional medical treatments).*

Reasoning

Tumours of the endocrine cells of the adenohypophysis are identified in up to 10% of individuals in imaging and autopsy studies⁵²; however, the prevalence of clinically relevant pituitary tumours is about 70–100 out of every 100 000 persons.^{3,4} The vast majority of these lesions have a good prognosis and are considered benign pituitary tumours. They are also referred to as PitNET in the 2022 WHO Classification.¹² In a systematic review of patients with pituitary tumours (mostly macroadenomas at diagnosis), naïve to surgery, radiation or medical treatment, monitored with MRI for >12 months, 44% demonstrate growth during follow-up (see *Clinical Question 1*). Acknowledging considerable variation, median tumour volume doubling time exceeded 2 years.²⁷ Among the subset of pituitary tumours that require treatment, most tumours are well-controlled with standard therapy—surgery and/or medical therapy as first line, and rarely radiation therapy to manage uncontrolled growth. These standard therapies are known to be highly effective for the majority of pituitary tumours; the local control rate of radiotherapy is 90%–100%.⁵³

Only a small subset of invasive pituitary tumours follow a more complicated clinical course and can be considered aggressive as defined by rapid growth or progression despite standard treatments. By majority consensus, rapid progression is when tumour progression is observed within a 6-month time frame. While a pituitary tumour can be considered aggressive based on rapid growth, rapid growth at initial presentation is not a feature of many APTs and the time interval between primary diagnosis and aggressive behaviour varies from months to >10 years.¹⁶ There may be extended periods of clinical quiescence for several years followed by a period of rapid tumour growth, invasion, or metastasis.¹⁶

While these tumours are not always invasive at the time of diagnosis, APTs become invasive by definition. It has been established that cavernous sinus invasion, as defined by the Knosp score, is a major determinant of (in)complete tumour resection by an expert neurosurgeon.^{36,54–56} However, neither invasiveness alone nor large tumour size should be considered synonymous with aggressiveness.^{54,57–59} For example, giant invasive lactotroph tumours are often sensitive to dopamine agonist treatment.^{60–62} Progression despite optimal treatment is an important component of aggressiveness; therefore, to classify a tumour as aggressive, we should evaluate initial

treatment. A tumour that progresses following a suboptimal surgery may not be aggressive, nor can a pituitary tumour that has progressed outside the radiation field.⁶

R 2.1.2 *We recommend that imaging (MRI in most instances) be used for quantification of tumour dimensions, defining invasion, and establishing progression. We suggest that following a new treatment, tumour progression should additionally be reported according to RECIST 1.1.*

Reasoning

An imaging study (preferably MRI) that enables accurate measurement of tumour dimensions and invasion is recommended. The imaging protocol should include a coronal T2, pre- and post-gadolinium thin (2–3 mm) sagittal T1, coronal T1, and axial T1-weighted sequences. Comparison to prior imaging studies is essential to identify tumour progression, including older series for evaluation of long-term growth.⁶³ For this patient population in particular, tumour growth should be evaluated by an expert neuroradiologist, measuring and reporting the size of the pituitary tumour in all three dimensions. As is widely accepted in the oncology community, we suggest that the clinical team considers standardizing assessment of treatment response according to the Response Evaluation Criteria in Solid Tumours (RECIST) version 1.1 (see [Table 2](#)).⁶⁴ However, to date, there is no evidence demonstrating the clinical relevance of this classification in the context of pituitary tumours.

Tumour volume can be calculated by contouring tumours slice-by-slice. This is valuable when available, as it may be more accurate for identifying tumour growth. Because volumetric assessment is labour-intensive and unavailable at most centres, we suggest RECIST as a reasonable option that would enable the use of this response criterion in future studies of this uncommon tumour type.^{65,66}

It is also important to note that in some circumstances tumour progression or response to treatment may be clinically significant without meeting the RECIST criteria. Therapeutic adaptation must therefore also take these situations into consideration.

R 2.1.3 *We suggest radiological re-evaluation within 3–6 months in patients with suspicion of having an aggressive pituitary tumour based on clinical, radiological, and pathological features.*

Reasoning

A literature search on usual growth velocity in patients with pituitary tumour remnants after surgery revealed median tumour volume doubling times (TVDT) of 28 months²⁸ and

Table 2. RECIST 1.1 criteria.

CR (complete response)	Disappearance of all target lesions
PR (partial response)	≥ 30% decrease SLD No new lesions No progression of non-target lesions
SD (stable disease)	No PR—no PD
PD (progressive disease)	≥ 20% increase SLD compared to smallest SLD in study Or progression of non-target lesions Or new lesions

Abbreviation: SLD, sum of length diameters.

36 months²⁵ (see Clinical Question I). Assuming tumour sphericity, a doubling of tumour volume roughly translates to an increase in diameter by 25%.⁶⁶ By RECIST criteria, progression of disease is a 20% increase in the sum of length diameters.⁶⁴ For non-aggressive tumours, we set 18 months as the reasonable lower limit of TVDT, as this is the earliest point at which progression can typically be observed by RECIST criteria. However, based on available data and clinical experience, we estimate that for the most aggressive cases (ie, the top 5%), significant tumour growth would occur more rapidly, likely within 12 months, and for the top 1%, even within 6 months. Therefore, the consensus group suggests that postoperative MRI imaging for APTs or PC should be performed within 3 months after surgery and at least every 6 months to ensure timely detection of progression.

The prior rate of growth and anatomical considerations, such as compression of the optic nerve/chiasm, may necessitate more frequent imaging. In some circumstances, a shorter period for postoperative imaging may be considered.

R 2.1.4 *We recommend full pituitary hormonal evaluation in patients with aggressive pituitary tumours.*

Reasoning

Assessment of pituitary endocrine function is essential to identify functioning tumours that may enable specific therapies. Screening for autonomous hormone secretion should follow current guidelines.^{61,67-69} Evaluation should be repeated at appropriate intervals (3-6 months on an individualized basis) as the hormone level may be used in conjunction with imaging as a tumour-specific marker that tracks with disease progression and treatment response. As the hormone secretion pattern may change during follow-up, re-evaluation should include a complete hormone evaluation at longer intervals. These intervals should consider whether the patient has undergone radiotherapy, the rate of tumour progression, and any present clinical symptoms or signs. The evaluation must screen for potential endocrine deficiencies, which, if left untreated, could increase patient morbidity.⁷⁰

In the second ESE survey on aggressive pituitary tumour and carcinomas, 7 of 45 non-functioning tumours (16%) became clinically functioning (5 of 13 silent corticotroph (39%) and 2 of 6 silent somatotroph tumours (33%)) at a median of 11 (range, 3-14) years after diagnosis, potentially requiring a change in therapy.¹⁶

R 2.1.5 *We recommend screening for metastatic disease in patients with aggressive pituitary tumours, and either 1. site-specific symptoms or 2. discordant biochemical and radiological findings or 3. before commencing chemotherapy. We suggest that metastatic screening should include at least brain and spine MRI, and some method for whole body evaluation (eg, FDG-PET, DOTATOC-PET).*

Reasoning

APTs may be locally aggressive and remain confined to the sella, or they can metastasize either haematogenously outside the central nervous system or via the cerebrospinal fluid, resulting in leptomeningeal “drop metastases.” When pituitary tumours spread, the leptomeningeal deposit(s) may be on the surface of the brain, cranial nerves, or brainstem, but may also deposit outside the MRI pituitary field of view (below

C1 level of the spinal cord), resulting in symptoms of cord compression or cauda equina syndrome.

In the 2022 ESE survey,¹⁶ the central nervous system was the first location of metastases in about half of the patients. Corticotroph tumours were prone to disseminate to the liver and bone. Metastases occurred after a median of 6.3 (maximum 36) years from initial diagnosis, and 3.8 years after the development of clinically aggressive behaviour.

We recommend routine tumour staging and screening for metastases prior to initiating chemotherapy (temozolomide per these guidelines) to allow a better evaluation of tumour response. The optimal imaging modality has not been defined. Positron emission tomography with 2-deoxy-2-[fluorine-18]fluoro- D-glucose (FDG-PET) has a high sensitivity for identifying most neoplastic processes.⁷¹ Unfortunately, false negatives and false positives may occur. False positives are often due to FDG uptake by infectious or inflammatory processes. A cause of false negatives is the high background uptake of FDG by the brain and spinal cord, limiting the identification of disease involving the central nervous system.^{72,73} To identify leptomeningeal deposits, the standard imaging modality is an MRI of the brain and spine. Depending on the progression and location of the tumour, regular neuro-ophthalmological and neurological examinations should be performed during follow-up.

Given the presence of somatostatin receptors (SST) in some pituitary tumours, there are data supporting the use of PET using one of several radiolabelled octreotide analogues, such as gallium-68 DOTATATE or gallium-68 DOTATOC, for the identification of metastases.^{74,75} The sensitivity of radiolabelled octreotide analogues for identifying metastases is uncertain, although in some patients the metastases had higher uptake of gallium-68 DOTATATE than FDG,^{74,76} whereas in single patients FDG was the most informative.⁷⁷

An unexplained rise in hormone secretion and site-specific symptoms would be additional indications for imaging. The best imaging study would depend on the clinical context. For hormonal progression in the presence of stable imaging of the primary site, FDG-PET is preferred in most cases. For new neurologic symptoms, MRI of the brain and/or spine would be the preferred imaging modality to look for leptomeningeal drop metastases.

2.2 Potential predictors of aggressiveness in pituitary tumours

R 2.2.1 *We recommend that the histopathological diagnosis of pituitary tumours includes immunohistochemical stains for pituitary hormones, assessment of proliferation with mitotic count, and with Ki67/MIB1 index, and p53 immunostains. We recommend to perform immunostaining for pituitary-specific transcription factors in non-functioning tumours in the case of negative staining for pituitary hormones, and to exclude metastasis from other tumours or other tumours of the sellar region when these factors are negative.*

Reasoning

Tumour types and subtypes should be defined by the pattern of pituitary hormones and expressed as approximate percentages of cells. In hormone-negative tumours, or in tumours with only scarce immunoreactive cells, the three transcription

factors (T-PIT, PIT-1, and SF1) should be studied to characterize the lineage and diagnose a subset of silent gonadotroph, corticotroph and plurihormonal PIT1-positive pituitary tumour.^{12,78} When these pituitary-specific transcription factors are negative, additional immunohistochemistry (IHC) staining should be performed to exclude a metastasis from other tumours⁷⁹ or other tumours from the sellar region. A methylation profiling classifier developed for central nervous system tumours may help classify the rare immunonegative tumour.⁸⁰

The European Pituitary Pathology Group (EPPG) developed a standardized histological report, which promotes the standardization and accuracy in PitNETs diagnosis and endorses the integrated clinicopathological approach suggested by the five-tiered classification.⁹ Moreover, the EPPG statement emphasizes the importance of standardized assessment of mitotic count and proliferation index using MIB1/Ki67 immunohistochemistry, as for other NEN/neuroendocrine tumours (NETs) according to the WHO classifications.⁸¹ The lack of standardization affects reproducibility and quality and is the main reason why data on the prognostic value of proliferation markers are inconsistent in the literature and not fully validated (see *Clinical Question II*). The prognostic value of p53 is debateable, and a reliable method of quantification has not been validated. However, a common definition of positive staining is >10 strongly positive nuclei per 10 HPFs.^{8,78} While TP53 mutations may be seen in association with increased p53 expression⁸², lack of p53 staining does not rule out a loss-of-function mutation.⁸³

The two ESE surveys on APT/PC demonstrated the clinical relevance of these three markers (Ki-67 index, mitotic count and p53).^{16,45} A mitotic count $n > 2$ was frequently observed in APT and PC (31% and 55%, respectively). Ki-67 index of $\geq 3\%$ was the most frequent positive marker in APT (78%) and PC (82%), with 41% of the tumours tested having a Ki-67 index of $\geq 10\%$. These figures were much higher than observed in a surgical series of unselected pituitary tumours, in which only 3% of cases presented a Ki-67 index of $\geq 10\%$ and 5% demonstrated a mitotic count > 2 .⁸⁴ Moreover, an initial Ki-67 index of $\geq 10\%$ may be associated with worse outcome.^{13,16}

R 2.2.2 We suggest to stratify pituitary tumours according to their proliferative status and signs of invasion. (⊕○○○)

Reasoning

To date, no marker alone is sufficient to predict tumour behaviour (see *Clinical question II*). A five-tiered classification system combining markers of proliferation (Ki-67 index, mitotic count) and p53 immunodetection with signs of radiological or preoperative invasion of the cavernous sinus and/or sphenoid sinus has mainly been studied in unselected cohorts of surgically treated pituitary tumours to determine tumours with a higher risk of progression/recurrence.⁹ Fewer studies have assessed the predictive role of the five-tiered classification to identify aggressive or malignant behaviour. Grade 2b tumours also have a higher risk of developing clinically aggressive behaviour and requiring ≥ 3 adjuvant therapeutic lines as compared to non-proliferative tumours.^{34,85} Grade 2b pituitary tumours⁹ were reported to have a sensitivity of 68%,³⁷ and an odds ratio of 3.4 (95% CI, 1.45-8.6), $P = .0096$ ³⁴ for becoming clinically aggressive (see *Clinical question II*; Table S4). In the ESE survey, 68% of 43 APT and PC investigated were classified as grade 2b at initial pathology,³⁷

underlying that also non-2b tumours can become aggressive. However, the prognostic predictive value, eg, the proportion of 2b tumours that are/will become aggressive or malignant, remains to be established.

R 2.2.3 We suggest interpretation of the pathological diagnosis in the clinical context of the individual patient. (⊕○○○)

Reasoning

In addition to pathology results, some clinical characteristics are found more frequently among APT and PC and should be taken into consideration and discussed with a neuropathologist with extensive experience in sellar pathology to confirm the diagnosis, ruling out other neoplasms and integrating the report with the clinical context. Most APT/PC are corticotroph and lactotroph tumours.^{16,45} The high incidence of corticotroph tumours, of which about 45% had Cushing's disease, contrasts with an incidence of 5%-10% of pituitary tumours in national studies,⁸⁶ and indicates that corticotroph tumours have a special propensity to become aggressive.⁸⁴ Lactotroph tumours are the most frequent pituitary tumour, mostly treated medically, and represented only 11% in a surgical cohort compared to 24% of APT/PCs.⁸⁴

Similarly, compared to the general population, the percentage of males is high in APT/PC corresponding to 63% of the second survey ESE cohort of 171 patients.¹⁶ This is particularly true for lactotroph and corticotroph tumours,^{13,16} while the benign forms of these tumours usually have a female predisposition. The WHO classification does not identify the corticotroph tumours in men as associated with a worse prognosis.^{12,87}

Although rare, the secretory capability changes from initially silent corticotroph tumours to functioning corticotroph tumours with Cushing's disease after many years of follow-up may herald more aggressive tumour behaviour.^{13,16}

R 2.2.4 We suggest molecular analysis, specifically, testing for somatic variants in genes that have been associated with aggressive behaviour: TP53 and SF3B1 in lactotroph tumours refractory to treatment with dopamine agonists, and TP53 and ATRX in corticotroph macroadenomas.

Reasoning

We suggest screening lactotroph tumours refractory to treatment with dopamine agonists, corticotroph macroadenomas (largest tumour diameter ≥ 10 mm) and/or grade 2b lactotroph or corticotroph tumours, with targeted sequencing or oncology gene panels.

Pathogenic somatic TP53 variants have been increasingly reported in corticotroph APT/PC cases and after genetic screening of corticotroph macroadenoma cohorts.^{79,88-90} An international multicentre study on unselected functional corticotroph tumours identified TP53 variants in 9/86 cases and demonstrated a significant association with higher Ki-67 index, invasion, incomplete tumour resection, multiple therapeutic interventions and disease-specific death.⁹¹ In addition, TP53 variants were identified in three of seven treatment-refractory aggressive lactotroph tumours and in 2 cases of highly proliferative and metastatic lactotroph tumours.^{90,92,93}

Loss-of-function ATRX variants have been detected most frequently in corticotroph macroadenomas^{90,94} but have been reported in isolated cases of aggressive lactotroph and

somatotroph tumours.⁹⁴ *ATRX* variants were reported in 9 of 48 APT/PC (4/30 APT, 5/18 PC) and were more common in the corticotroph tumours in 7 of 22 (32%) compared with tumours of the Pit-1 lineage 2/24 (8%).⁹⁴ Loss of nuclear *ATRX* staining has been demonstrated in APT and PC, but not in non-aggressive pituitary tumours; *ATRX* immunonegative pituitary tumours were reported to carry loss-of-function *ATRX* variants.^{94,95} Therefore, immunohistochemistry for *ATRX* may be a cost-effective way to identify cases to sequence for *ATRX* variants.

Pathogenic and likely pathogenic *SF3B1* variants are infrequent in the general lactotroph tumour population (2.5%), but they were found in 3/6 metastatic lactotroph tumours.^{96,97} An international multicentre study on surgical series of 282 lactotroph tumours significantly correlated *SF3B1* variants with higher Ki-67 index, high grade of the five-tiered classification (grade 2b and grade 3), multiple therapeutic interventions including chemotherapy, likelihood to develop metastases and shorter postoperative survival.⁹⁶

It is noteworthy that *ATRX*, *TP53*, and *SF3B1* variants were found in earlier tumour specimens, prior to radiation and development of metastasis, which allows for early detection. Detection of somatic variants in *TP53*, *ATRX* in corticotroph and *SF3B1* in lactotroph tumours do not allow targeted therapy but may alert to worse disease outcome and therefore guide the timely implementation of more intense treatment schemes and vigilant patient follow-up. Molecular testing, in patients with APT that do not respond to several lines of treatment may identify potentially targetable genetic defects (eg, in Ref. ⁹⁸). To facilitate future molecular profiling to identify target pathways, we encourage tissue biobanking in parallel with routine pathological analysis of pituitary tumours, regardless of future prognosis. Table S13 illustrates a multistep integrated approach proposed by the EPPG for the characterization of pituitary tumours.⁷⁸

R 2.2.5 *In patients with aggressive pituitary tumours, we suggest germline genetic testing based on young age at presentation or family history of pituitary tumours, endocrine neoplasia, or other syndromes as recommended for patients with non-aggressive pituitary tumours. (⊕○○○)*

Reasoning

The majority of pituitary tumours are sporadic, but ~5% are found in a syndromic setting or as isolated familial pituitary adenomas (FIPA).⁹⁹ Several genes have been identified in association with pituitary tumours including *AIP*, *MEN1*, *CDKN1B*, *PRKAR1A*, *PRKACB*, *SDHx*, and *MAX*. Genetic forms of pituitary tumours are often larger and more frequently resistant to pharmacological treatment, requiring closer follow-up. However, it is not well established if aggressive behaviour is more common in patients harbouring germline mutations. According to the latest consensus, genetic testing might be considered for children and young patients with pituitary tumours irrespective of APT/PC.¹⁰⁰

Therapeutic options

Role of surgery

R 3.1.1 *We recommend surgery should be performed by an expert neurosurgeon with extensive experience in pituitary surgery. (⊕⊕○○)*

Reasoning

The goals of surgical intervention, whether complete resection, near-complete resection, or debulking, must judiciously weigh the merits of reduced tumour burden against safety imperatives. Multiple studies have demonstrated that increased surgeon experience is associated with improved surgical outcomes and reduced complication rates.^{101,102} The transnasal approach remains the gold standard in most cases. Some studies suggest that the wider exposure and the enhanced direct visualization attainable with endoscopic approaches may facilitate a more extensive surgical resection of these aggressive tumours that often extend beyond the sella into the cavernous sinuses and other parasellar structures. Surgical adjuncts including the use of neuronavigation and intra-operative imaging may further enhance maximal safe surgical resection.¹⁰³ In selected cases, a transcranial approach may offer advantages in resection of tumours that extend significantly into the suprasellar region.

R 3.1.2 *We recommend discussion with an expert neurosurgeon regarding repeat surgery prior to consideration of other treatment options.*

Reasoning

In instances where a patient has previously undergone surgery and achieving complete or near-complete tumour resection is unlikely—particularly if the initial surgery was deemed inadequate—revisiting surgical intervention with an experienced neurosurgeon may still be crucial. This includes mitigating the local effects of pituitary tumour mass, such as urgent relief from optic chiasm compression, immediate regulation of hormone overproduction, or acquiring additional tissue samples to enable further immunohistochemical and/or molecular tumour characterization for targeted treatment approaches. Consequently, it is our recommendation that the potential for further surgical measures be evaluated on a case-by-case basis. This should occur within a multidisciplinary team context according to R 1.1.

Role of radiotherapy

R 3.2.1 *We recommend radiotherapy to improve tumour control in patients with clinically relevant tumour progression despite surgery and standard medical treatment. (⊕⊕○○)*

Reasoning

Radiation therapy may offer the possibility of long-term control of tumour growth and should be discussed in all patients with an APT. Both fractionated external beam radiation therapy (EBRT) and stereotactic radiosurgery (SRS) are highly effective in pituitary tumours, although few data are available in more aggressive phenotypes.

Radiotherapy techniques

Traditionally, patients treated with Gamma Knife are placed in a fixed frame with a target accuracy <0.5 mm, while in linear accelerator (LINAC)-based SRS, patients are immobilized in a high-precision frameless stereotactic mask fixation system. A submillimetric positioning accuracy is achieved using advanced image-guided radiation therapy (IGRT) technologies, such as orthogonal X-rays (ExacTrac® Xray system) and cone beam computed tomography (CBCT). For patients

receiving conventionally fractionated stereotactic radiation therapy (SRT), dose conformity is improved using intensity-modulated radiation therapy (IMRT) and volumetric-modulated arc therapy (VMAT) techniques.¹⁰⁴

SRS delivered in a single or few fractions is typically performed using Gamma Knife, Cyberknife, and LINAC-based SRS technologies.

In patients with pituitary tumours, limited data suggest that proton therapy using either 50.4-54 Gray relative biological effectiveness (GyRBE) in conventional fractions or proton SRS with a median dose of 20 GyRBE offers equivalent local control rates with an incidence of hypopituitarism similar to those seen after photon SRT/SRS.¹⁰⁵⁻¹⁰⁸

Both SRS and SRT offer similarly high, long-term local control, around 90% at 5 years in patients with residual or progressive pituitary tumours.¹⁰⁹⁻¹¹¹ To date, there are no controlled trials comparing fractionated EBRT and SRS. Fractionated approaches, given with a total dose of 45 to 54 Gy in 1.8 Gy fractions, are often delivered in larger tumours involving or close to the optic pathway, whereas SRS is usually used in well-delimited tumours measuring less than 3 cm not abutting optic structures.¹⁰⁴ EBRT is usually delivered in 25-30 fractions with a total dose of 45-54 Gy in 1.8-Gy fractions. SRS with doses of 13-16 Gy is typically given as a single fraction for most tumours. Hypofractionated SRS delivered in 2-5 fractions has been employed in patients with tumours in close proximity or involving the optic apparatus who are considered not suitable for single-fraction SRS. Using doses of 18-25 Gy in 3-5 sessions, a few studies report a local control of around 95% at 3 years.¹¹²⁻¹¹⁵ To date, there are no controlled studies comparing SRT and SRS; however, SRT using doses up to 54 Gy is usually preferred to SRS for large aggressive tumours or in close proximity to sensitive brain structures (eg, optic apparatus, brainstem) to limit the risk of long-term radiation adverse effects and treat all areas of potential microscopic residual disease.

Target delineation

An accurate imaging and delineation of the tumour is fundamental. The gross tumour volume (GTV) is defined as the visible lesion on MRI. Margin expansion from GTV to generate the clinical target volume (CTV) is not usually applied when delineating a pituitary tumour; however, for aggressive tumours a margin of 2-3 mm may be added to encompass potential tumour infiltration and paths of tumour spread, eg, rapidly growing pituitary tumour invading the cavernous sinus, sphenoid sinus, bone and brain parenchyma.¹⁰⁴ Delineation of target volumes requires a systematic collaboration with neurosurgeons and neuroradiologists to improve the quality of target definition.

Efficacy in the context of APT

Scarce data are available regarding the efficacy of radiotherapy in aggressive pituitary tumours. Minniti *et al.* reported 5-year and 10-year local control rates of 97% and 91%, respectively, in 68 patients with large (> 3 cm) residual or recurrent non-functioning pituitary adenomas treated with fractionated SRT (median dose, 45 Gy in 1.8 Gy fraction).¹¹⁶ Local control of 70%-80% at 5-10 years after fractionated radiotherapy has been reported in other series.^{117,118} However, these tumours did not fulfil the criteria of aggressiveness based on this guideline and pathological

characteristics (p53, mitotic count, and Ki-67 index) were not reported. Burman *et al.* reported the radiological response of 152 patients with APT/PC receiving radiotherapy; complete response, partial response, stable disease, and progressive disease occurred in 3%, 42%, 48%, and 7% of patients, respectively (see *Clinical question III*).¹⁶

Late adverse effects

The indication for radiotherapy must be balanced against potential adverse effects. In non-aggressive pituitary tumours, it is advisable to be restrictive with radiotherapy, but in aggressive tumours, the balance between benefit and risks may be different, although the adverse effects are similar. Adverse effects are listed in descending order of frequency.

Hypopituitarism. The most frequent long-term adverse effect of radiotherapy is hypopituitarism.¹¹⁹ It is considered an expected effect rather than a toxicity. This increases over time (12% to 28%),^{120,121} indicating the need for patient education and lifelong evaluation for pituitary insufficiency. Hypopituitarism itself may be a risk factor for premature mortality.¹²²

Optic pathway injury. The risk of optic pathway injury is low with conventional fractionation: 1% at 10 years and 1.5% at 20 years.¹²³ For SRS, most series report neurological deficit rates of <5%, most commonly optic neuropathy.¹²⁴ The European Particle Therapy Network consensus support the use of the next dose constraint: D0.03 cc ≤ 55 Gy with a risk ≤1%-2%.¹²⁵ According to Milano *et al.*,¹²⁶ a single-fraction maximal dose of 10 Gy was associated with a 1% radiation-induced optic neuropathy.

Radiation-induced tumours. Furthermore, radiotherapy is associated with an increased risk of malignant brain tumours (RR = 3.3) or meningioma (RR = 4.1). This risk was higher (RR = 14.1 and 7.6, respectively) in patients treated with RT before the age of 30 years.^{122,127} The absolute risk of second brain tumour was estimated to be 1%-3% over 15-20 years, increasing to approximately 5% after 30 years.^{128,129} In a large study comparing 996 patients exposed to different radiotherapy modalities, radiotherapy exposure was associated with increased risk of a second brain tumour,¹³⁰ rate ratio of 2.2 (95% CI, 1.3-3.6) with a cumulative 20-year incidence of 4% for the irradiated compared to 2.1% for the controls. Nevertheless, a multicentre, retrospective cohort study of 14 168 patients reported an overall incidence of radiosurgery-associated malignancy of 6.80 per 100 000 patients-years (95% CI 1.73-18.50), or a cumulative incidence of 0.00045% over 10 years (95% CI, 0.00-0.0034). They concluded a similar risk of developing a malignant central nervous system (CNS) tumour in the general population of the USA and some European countries.¹³¹

Currently, no data are available about the safety and efficacy of combining radiation with systemic antiseecretory agents. In general, for patients in whom the endocrine status is stable and temporary drug cessation is not expected to cause any harmful deterioration, it appears reasonable to recommend withholding antiseecretory medication for 4 to 12 weeks (depending on the individual drug's pharmacokinetic profile) before SRS.¹²¹

For radiotherapy in combination with temozolomide, see R 3.4.3.

R 3.2.2 *We suggest adjuvant radiotherapy, typically 3-6 months following surgery, be considered in the setting of a clinically relevant invasive tumour remnant with proliferation markers and/or genetic alterations, strongly indicating aggressive behaviour. (⊕○○○)*

Reasoning

Despite a significant proportion of postoperative residual non-functioning pituitary tumours demonstrating regrowth,¹³² the timing of radiotherapy for residual pituitary tumours remains controversial.^{133,134} Some studies have suggested that early postoperative SRS (within 1 year after surgery) may decrease the probability of tumour progression of subtotal resected non-functioning pituitary tumours as compared with late SRS^{134,135}; however, a recent large study involving 375 patients with residual non-functioning pituitary tumours managed with SRS showed a similar probability of tumour control of about 95% at 5 years and hormonal/visual deficits following early (within 6 months of resection) and late treatment (for residual tumour progression).¹³³ Similar outcomes have been reported after conventionally fractionated stereotactic radiotherapy given early after surgery or at tumour progression.^{104,116,136-138}

For patients with residual tumour, we suggest early adjuvant RT, before tumour progression, should be considered in the presence of pathological or molecular markers suggesting the potential of aggressive behaviour (as defined in R 2.2.1 & R 2.2.4) and where there is no short-term benefit from additional surgery (see Figure 4).

Radiation treatment should be evaluated on the basis of a postoperative MRI performed within 3 months of surgery. For tumours following an aggressive course, characterized by rapid growth prior to radiotherapy, combined treatment with temozolomide should be explored in this setting in clinical trials.

R 3.2.3 *In case of rapid progression despite previous RT, we suggest considering a second course of RT after careful assessment of dose accumulation to the brain, chiasm and cranial nerves in close proximity to the target tumour.*

Reasoning

A second course of RT has emerged as a feasible treatment option in patients with recurrent brain tumours.¹⁴⁰ Evidence from animal studies and clinical series shows that the brain and spinal cord have marked repair potential, suggesting that re-irradiation may represent a feasible option in selected patients.¹⁴¹⁻¹⁴⁵

For final evaluation and confirmation of doses to be delivered, thereby determining potential adverse effects, an experienced radiation oncologist is required for the optimal choice of the radiation treatment.¹²³ Data on tolerance and recovery of CNS structures supporting the safety of re-irradiation for brain tumours come from international consensus-based recommendations.^{146,147}

Advanced radiation techniques are usually recommended, including either stereotactic radiosurgery or stereotactic radiotherapy. The decision often lies with the availability of a system at the treating centre.

There has been no trial that has tested the role of re-irradiation on overall survival or progression-free survival in patients with APT. Few published series suggest that a second course of RT, both SRS and SRT using either photons or protons, may be a feasible salvage treatment option for selected patients with skull-base recurrent tumours, including APTs^{148,149} and meningiomas,¹⁵⁰⁻¹⁵² and is associated with a risk of symptomatic radionecrosis, cranial deficits, and radiation-induced optic neuropathy of <15%. While consistent recovery has only been described for CNS tissue and thus should be considered when assessing cumulative doses to these organs,¹⁴⁵ recovery for optic nerves and chiasm remains unclear, and thus, no recommendation for the use of a discount factor for these organs is possible. We recommend that the prescription for re-irradiation should follow similar principles as for a primary course of radiotherapy, with the primary goal of respecting safe or acceptable dose limits for the optic chiasm and cranial nerves when deciding dose and fractionation.

Standard medical therapies

R. 3.3.1 *We recommend standard medical treatment (somatostatin receptor ligand and/or dopamine agonist) in functioning pituitary tumours with maximally tolerated doses in order to control tumour growth and hormone excess, as per current guidelines. (⊕⊕○○)*

Reasoning

Prolactinoma. Cabergoline is the preferred dopamine agonist owing to its long half-life, high efficacy and good tolerability (see Table 3).⁶¹ In most prolactinomas normoprolactinemia and a reduction of tumour volume can be achieved with a dose ≤2 mg/week.¹⁵⁵ However, variable degrees of therapy resistance are encountered. These tumours can often be controlled by increasing the weekly dose of cabergoline up to 3.5 mg.^{156,157} High dopamine agonist efficacy is maintained in giant prolactinomas, with reduced tumour volume reported in approximately three-quarters of patients.^{156,158} Of note, some large tumours may be exquisitely sensitive to dopamine agonists.

If a prolactinoma does not exhibit a favourable response in the first 3-6 months of treatment, it probably will not respond adequately to cabergoline. However, some prolactinomas respond slowly. Male gender is associated with a lower response^{156,157} and worse prognosis. In a subset of patients, prolactin levels may be normalized without a decrease in tumour size, and the mechanism for this phenomenon remains to be clarified.¹⁵⁵

Acromegaly. According to the latest consensus on criteria for acromegaly, biochemical remission is considered the primary assessment treatment outcome, but should be interpreted in the clinical context (signs and symptoms) of acromegaly.⁶⁷ Biochemical remission is defined if active disease cannot be detected.

Somatostatin Receptor Ligands (SRL) are the first medical treatment option.^{153,159} Octreotide is now available in both injectable and oral (in some countries) formulations.^{160,161} Octreotide and lanreotide, as first-line medical treatments, are effective in achieving biochemical control in 25%-45% of patients.¹⁵³ Control rate with monotherapy octreotide or lanreotide is higher in patients treated with high-dose SRLs.¹⁶²

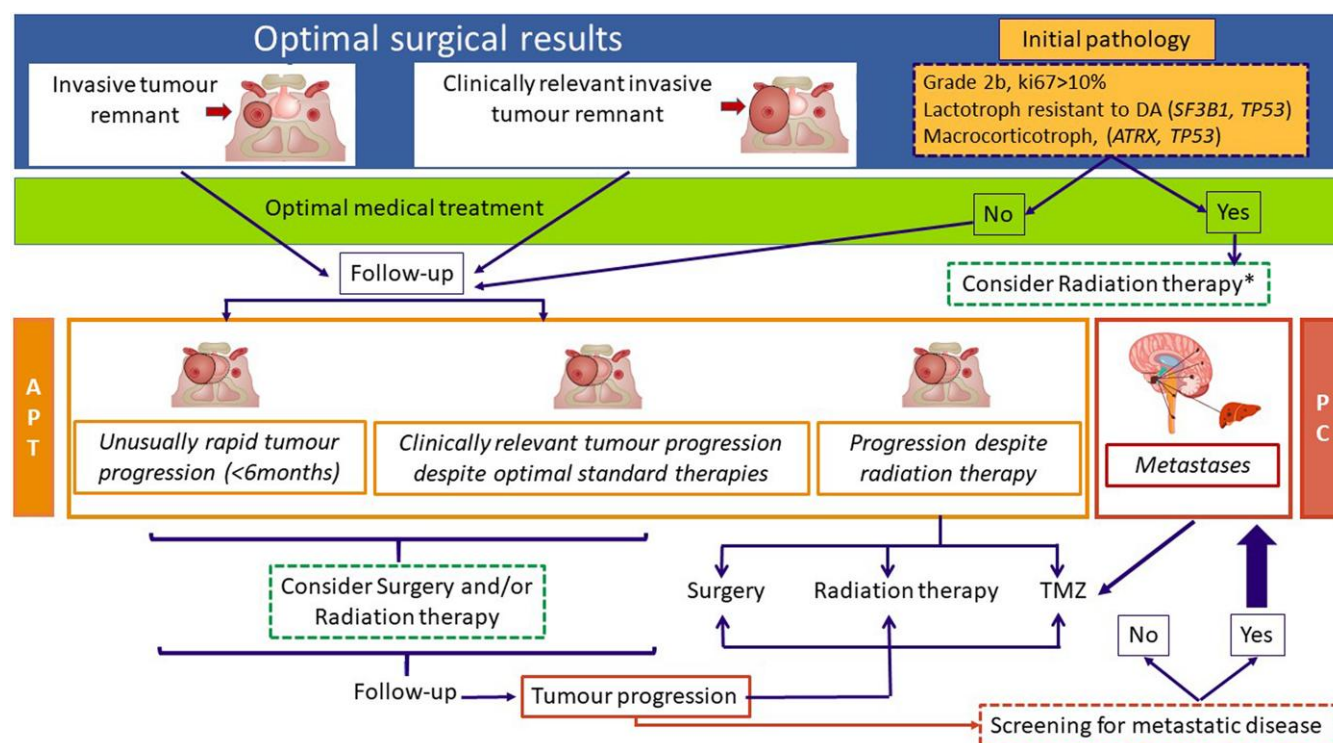

Figure 4. APT/PC treatment algorithm. For tumours following an aggressive course, characterized by rapid growth prior to radiotherapy, combined treatment with temozolomide should be explored in this setting in clinical trials. Images in the figure are derived from¹³⁹

The dopamine agonist cabergoline can be used as monotherapy in patients with mild acromegaly.¹⁶³ It may also be used in combination with conventional SRLs or in patients with GH/PRL co-secreting tumours. Multireceptor targeted SRL, pasireotide long-acting release, and the growth hormone receptor antagonist pegvisomant are second-line options,¹⁶⁴ achieving higher rates of biochemical control in comparison with first-generation SRLs.^{165,166}

In selected complex patients, as third-line therapy, pegvisomant (PEGV) could be used in combination therapies either with conventional SRLs or pasireotide.^{167,168} Combination therapy is suggested to be used in patients with inadequate biochemical control with monotherapy. PEGV in combination with pasireotide has been used in patients who are resistant to conventional SRLs.^{168,169}

Cushing's disease. Corticotroph tumours express SSTR5, and less frequently SSTR2 and dopamine receptors.¹⁷⁰ Pasireotide is presently the only drug targeting the pituitary approved for the treatment of Cushing's disease. In a study on 162 patients, pasireotide led to normalization of urinary free cortisol (UFC) in 26% of patients.¹⁷¹ Pasireotide treatment also decreased median tumour volume by 18% on 10 mg and 16% on 30 mg with 43% and 47% of patients showing a >20% reduction in the subgroup of 73 patients evaluated by pre- and posttreatment MRI.¹⁷² Effects of dopamine agonists on biochemical and tumour control in Cushing's disease are inconsistent.¹⁷³⁻¹⁷⁵ In addition to antitumour drugs, adrenal steroidogenesis inhibitors (ketoconazole, levoketoconazole, metyrapone, mitotane, and osilodrostat) are frequently needed and efficient in controlling cortisol excess.⁶⁸

Table 3. Doses for conventional pituitary-directed treatment of functioning pituitary tumours, as suggested by current guidelines.

Lactotroph tumours ⁶¹	
• cabergoline:	0.25-3.5 mg/wk; occasionally up to 11 mg/wk (or up to maximal tolerable doses).
Somatotroph tumours ¹⁵³	
• lanreotide autogel/depot:	60-120 mg monthly deep sc.
• octreotide long-acting release (LAR):	10-40 mg monthly im.
• pasireotide long-acting release (LAR):	20-60 mg monthly i.m.
• cabergoline:	0.25 to 3.5 mg/wk;
Corticotroph tumours ⁶⁸	
• pasireotide	600-900 mg sc. twice daily
• pasireotide LAR	10-30 mg monthly i.m.
Thyrotroph tumours ¹⁵⁴	
• lanreotide autogel/depot:	tailored individually
• octreotide long-acting release (LAR):	tailored individually

Thyrotroph tumours. Related to the high expression of SSTR2 in these tumours,¹⁷⁶ more than 90% of thyrotroph tumours respond to somatostatin analogues, with restoration of a euthyroid state in 73%-100% of cases, and a reduction in tumour size in 20%-70% (Table 3).^{177,178} The response to dopamine agonists with regard to thyroid-stimulating hormone (TSH) secretion and tumour shrinkage has been variable, with best results in mixed thyrotroph/lactotroph tumours.^{177,179,180}

Resistance to standard medical treatment

Dopamine agonists. The International Pituitary Society defined "resistance" as a lack of normalization of prolactin serum levels or lack of relevant mass shrinkage ($\geq 30\%$ reduction in maximum diameter) when treated with standard

dopamine agonist doses (up to 2.0 mg per week of cabergoline) for at least 6 months.⁶¹ In contrast, prolactin levels in “refractory” prolactinoma are not controlled even by dose escalation to maximally tolerated doses of dopamine agonists. Furthermore, refractoriness is distinguished from “aggressiveness,” which should be reserved for patients with ongoing tumour progression despite treatment with maximally tolerated doses of dopamine agonists.⁶¹

Complete resistance to dopamine agonists represents less than 10% of macroprolactinomas.¹⁵⁵ Dopamine-resistant lactotroph tumours often are invasive macroadenomas and, according to some studies, are more angiogenic and proliferative.¹⁸¹

Furthermore, high doses of cabergoline up to 11 mg/week have been shown to result in prolactin normalization in some patients.¹⁸² (Table 3). It is proposed that the highest tolerated dose of dopamine agonist, evaluating costs and benefits in each case, be used in patients with aggressive prolactinomas with strict monitoring of potential side effects.⁶¹

Particular attention should be paid to patients with secondary resistance to cabergoline (when patients were previously responsive). After ensuring good compliance, this change in behaviour of a prolactinoma may be the first manifestation of a tumour that will eventually become a pituitary carcinoma.

Somatostatin analogues. In acromegaly, resistance to treatment may be partial or complete. Complete treatment resistance occurs in less than 10% of patients.¹⁸³ To date, several mechanisms for resistance have been proposed.¹⁸⁴⁻¹⁸⁷ Sparsely granulated somatotroph tumour with low SSTR expression may be a marker of low response to first-generation somatostatin analogues^{186,188}; however, the association is quite heterogeneous.¹⁸⁹ Somatotroph tumours from *AIP* mutation carriers are less responsive to first-generation somatostatin analogues, and data suggest that the response to second-generation somatostatin analogue-pasireotide is similar in *AIP* sufficient and *AIP*-deficient tumours.¹⁹⁰ However, we cannot exclude the possibility that some of those not successfully treated may tend to be under-reported. Good quality T2-weighted MRI signal predicts hormone and tumour responses to somatostatin analogues in acromegaly at a group level, with higher MR T2 signal intensity (hyperintense adenomas) implicating inferior responsiveness to somatostatin therapy,¹⁹¹ although many tumours cannot be categorized as being clearly hypo- or hyperintense.¹⁸⁵

Standard therapies in aggressive pituitary tumours.

Aggressive pituitary tumours usually respond poorly to the endocrine medical treatments used for non-aggressive tumours. However, in single patients with metastatic disease, non-cytotoxic drugs have been reported to, at least temporarily, reduce tumour burden; bromocriptine in 2 lactotroph tumours¹⁹² and a high dose of octreotide in a malignant thyrotroph tumour.¹⁹³

Morbidity and mortality in patients with aggressive corticotroph tumours are often related to cortisol excess and drugs reducing glucocorticoid excess should be given, aiming at achieving eucortisolism.¹⁹⁴ There is little experience with pasireotide in aggressive corticotroph tumours. In eight patients with Nelson’s syndrome pasireotide had minimal effects on tumour volume, despite reductions in Adrenocorticotrophic

hormone (ACTH) levels in most patients.¹⁹⁵ In three patients with aggressive corticotroph macroadenomas (1 PC) pasireotide was not clinically useful,¹⁹⁶ and in three patients with recurrent corticotroph tumour after discontinuation of temozolomide, pasireotide had no effect.¹⁵ Hyperglycaemia is a common side effect of pasireotide treatment and should be considered before starting this treatment, given the limited benefit in the context of aggressive pituitary tumours. There are several reports of corticotroph tumour growth after bilateral adrenalectomy, and after achieving eucortisolism following treatment with steroidogenic inhibitors.¹⁹⁷ This risk seems higher in patients with macroadenomas and aggressive corticotroph tumours.^{198,199} However, in the 2022 ESE study, many clinicians judged that accelerated tumour growth had already occurred before bilateral adrenalectomy.¹⁶ Whether bilateral adrenalectomy might trigger aggressive tumour behaviour remains unknown. The biology of the corticotroph tumour *per se* might be the major determinant of continued progressive growth. There is not sufficient evidence to recommend or recommend against bilateral adrenalectomy in patients with aggressive corticotroph tumours in whom cortisol excess cannot be controlled by pharmacotherapy, surgery and radiotherapy.

Chemotherapies

R 3.4.1 *We recommend use of temozolomide monotherapy as first line chemotherapy for aggressive pituitary tumours and pituitary carcinomas, following documented tumour progression after previous multimodal therapies. (⊕⊕○○)*

Reasoning

The first use of temozolomide in the treatment of aggressive pituitary tumours was described in 2006.²⁰⁰⁻²⁰² Early case reports were subject to publication bias in favour of treatment response.

The original ESE Guideline on APT/PC reported an objective response (ie, complete or partial radiological response) in 47% (95%CI, 36%-58%) of patients.²⁰ An updated literature review for this guideline found an objective response, ie, complete (CR) or partial response (PR), in 37% of patients (95%CI, 31%-43%) (*Clinical question III*). Decrease or normalization of hormone levels was seen in 29%-100% of hyperfunctioning tumours.^{15,16,21,22,40,41,43,44,47,48} A hormonal response, even in the presence of stable disease, may be clinically significant and reduce morbidity.

A higher response rate, up to 69%, has been reported in a study where temozolomide treatment was instituted earlier in the treatment algorithm, before endocrine medical therapy, for instance, in patients with acromegaly who could not afford treatment with somatostatin analogues. Most of the patients did not fulfil the guideline definition of an APT.²⁰³ The guideline panel underlines that without evidence of aggressive growth, use of temozolomide should be considered investigational and cannot be recommended outside of a trial.

There are no head-to-head studies comparing temozolomide to other treatment regimens. Given the course of the condition (spontaneous regression is not likely to occur), the guideline panel recommends the use of temozolomide since a positive effect in a considerable percentage of patients has not been shown with other treatments.

Biomarkers of response to temozolomide

O6-methyl guanine DNA methyl transferase (MGMT). MGMT, a DNA repair enzyme, counteracts the action of temozolomide and ascertainment of its expression in APT/PC, via IHC, may provide a biomarker of response to temozolomide. In particular, high MGMT expression is associated with lack of response—in the earlier ESE survey, 76% of non-responders exhibited high MGMT expression.⁴⁵ Low MGMT expression does not guarantee a response, although 46% of those with low expression in the ESE survey showed tumour regression and among those with complete response, low MGMT is universal (see *Clinical Question IIIa*) and associated with higher overall survival following temozolomide.²⁰⁴ In the first ESE guideline, it was suggested that evaluation of MGMT status by IHC by an expert neuropathologist should be performed.²⁰ There remain concerns about technical aspects of MGMT IHC analysis, analysis of MGMT in historical tumour samples (noting MGMT status may change over time) and access to a neuropathologist with experience in MGMT IHC. The results of the systematic review for *Clinical sub-question IIIa* show that some studies have demonstrated an association between MGMT expression and response to temozolomide; however, a patient cannot be denied a trial of temozolomide regardless of MGMT status in the absence of another treatment option. For these reasons, the panel no longer suggests routine performance of MGMT IHC prior to a trial of temozolomide. Some groups continue to report MGMT promoter methylation status, and while this is standard in the glioma field, has not been useful in predicting the outcome of temozolomide in APT/PC.²⁰⁵

DNA mismatch repair (MMR) proteins. In addition to MGMT, the expression of mismatch repair proteins (MLH1, MSH2, MSH6, and PMS2) may be important for the cytotoxic effect of temozolomide. This topic has been examined in a few patients with APT/PC. In a study of 13 patients with aggressive pituitary tumours (3 APT, 10 carcinomas), in which the MSH6 protein immunoreexpression was graded 0-3, absence of expression (grade 0) was observed in four tumours. In response to temozolomide, 2 of these 4 patients had progressive disease, and 1 had a partial response. In 1 patient who developed resistance to temozolomide, MSH6 had changed from grade 3 in the initially responding tumour to 0 after progression.⁴² In 2 other studies in a total of 27 patients,^{39,47} all tumours had normal immunoreexpression of MLH1, MSH2, MSH6, and PMS2, except one harbouring a germline MSH2 mutation (Lynch syndrome). Unexpectedly, this patient achieved an initial 50% reduction of the liver metastases while on temozolomide.^{39,206} Finally, loss of MSH6 during tumour progression has been linked to the development of temozolomide resistance independently of MGMT status in some brain tumours,²⁰⁷ and to a transformation of an atypical prolactinoma into a prolactin-producing pituitary carcinoma.⁹³ Given the limited observations, the current data do not support analyses of mismatch repair protein expression to predict response to temozolomide.

Combination of temozolomide with other drugs

At present, there is insufficient evidence to recommend the use of temozolomide in combination with other oncological medical therapies, particularly given the potential for increased toxicity.

Temozolomide plus capecitabine. Sequential treatment with capecitabine followed by temozolomide (CAPTEM) is commonly used for the management of advanced NETs, although superiority to temozolomide alone in NETs is not consistently found across all studies.^{208,209} Among 20 patients treated with CAPTEM, 9 had a radiological response. In 7 of the 9 responders in whom MGMT immunoreexpression was analysed, 6 had low levels.⁷⁹ Thus, no conclusion regarding a superior effect of CAPTEM to temozolomide monotherapy can be drawn since a low MGMT level is associated with an effect of temozolomide. Further complicating the assessment of the efficacy of this combination is that regimens have been variable between cases.

Temozolomide plus other oncological medical therapies. In limited cases, anti-angiogenesis drugs have been combined with temozolomide, most commonly bevacizumab, a vascular endothelial growth factor (VEGF) inhibitor. In 4 cases, upfront combination therapy was employed with prolonged progression-free survival of 18, 60, and 96 months in 3; although the 2 cases with the longest progression-free survival (PFS) also had concurrent radiotherapy.²¹⁰⁻²¹² The fourth case demonstrated discordant results with partial radiological response, but progressive biochemical disease.²¹³ An additional 2 cases utilized bevacizumab as add-on therapy to temozolomide—in one case demonstrating a partial response after stable disease on temozolomide and the other continued progressive disease.⁴⁵ In a couple of reported cases, combination therapy with other anti-neoplastic drugs (thalidomide, carmustine) has no demonstrated efficacy.²¹³

R 3.4.2 We recommend use of temozolomide standard dosing regimen: 150-200 mg/m² for 5 consecutive days every 28 days. (⊕○○○)

Reasoning

In the vast majority of reports on APT/PC, temozolomide has been administered in cycles, 150-200 mg/m² for 5 consecutive days every 28 days, here referred to as the “standard dosing regimen”. In the first cycle, 150 mg/m²/day is used, with an increase to 200 mg/m²/day in subsequent cycles if there is no toxicity. Continuous dosing, 50 mg/m², or dose-dense regimens, with 50 mg/m² 7/14 days, or 21/28 days, have been tried both in APT and other malignancies with the hypothesis that larger doses over a longer time would eventually deplete MGMT stores, thereby increasing the efficacy of temozolomide therapy. However, in glioblastomas, dose-dense schedules had similar efficacy as the standard regimen, but with more adverse effects, particularly severe neutropenia.²¹⁴ There are no studies comparing different dosing schedules in patients with APT, so we cannot recommend an alternative to standard dosing.

R 3.4.3 We suggest to consider concurrent temozolomide and a course of radiotherapy in cases of rapid tumour progression of a large residual, inaccessible to additional surgery, particularly in the presence of high proliferative markers and/or somatic mutations suggestive of a poor prognosis (see R 2.2.4), or when a rapid tumour response is required. (⊕○○○)

There is an increasing use of combination radiotherapy with temozolomide. Alkylating agents, such as temozolomide or

lomustine, are considered radiosensitizers based on synergistic effects with radiotherapy in experimental studies.^{215,216} Combined fractionated radiotherapy and alkylating agents, termed the “STUPP protocol”, is the standard of care for adult-type gliomas (glioblastoma). Under this protocol, temozolomide is typically given at 75 mg/m²/day concomitant to fractionated EBRT, followed by temozolomide monotherapy using 150–200 mg/m² for 5/28 day cycles for a total of 6 cycles. In pituitary tumours, currently, no data are available on the toxicity of concomitant treatment and data on the efficacy are very limited. When data from the 2 ESE surveys were combined,⁷⁹ the radiological response rate was higher in 20 patients receiving the STUPP protocol compared to patients receiving temozolomide monotherapy (75% vs 40%), although long-term data are lacking.

In a recent retrospective study, 37 patients treated with combination temozolomide/radiotherapy (but limited to 3 months of temozolomide in total) were compared with 30 patients receiving radiotherapy alone.²¹⁷ Combination therapy was superior to radiotherapy alone (92% vs 70%) with regards to a composite measure of clinical efficacy (tumour volume, biochemistry, clinical). Importantly, this study included “low-grade” pituitary tumours (not defined by the authors), and outcomes may not be directly applicable to APT/PC. In another cohort of 21 patients receiving temozolomide along with re-irradiation, there was a 73% and 65% progression-free survival at 2 and 4 years, respectively.⁴⁶ Notably, in this cohort, it is uncertain whether stabilization of disease was achieved by the second course of radiation alone, as most patients had either shown a lack of response on temozolomide monotherapy or progressed following a previous course of temozolomide. Radiation-related toxicity was seen in 3 patients, developing worsening of cranial nerve palsies. The lack of comparative studies or long-term data and the potential for confounding should be underlined.

In the latter context, the possibility of starting treatment with temozolomide alone, supplemented by radiotherapy, has also been discussed. The combinations should thus only be given after discussion with a multidisciplinary team balancing risks and benefits and treatment alternatives.

R 3.4.4 *We recommend first evaluation of temozolomide treatment response after 3 cycles. If tumour progression is demonstrated, temozolomide treatment should be ceased.* (⊕⊕○○)

Reasoning

In general, an effect of temozolomide is observed within 3–6 months, with parallel decreases in circulating hormone concentrations and tumour volumes.^{39,218} A treatment response should be ascertained both biochemically (in functioning tumours) and radiologically.

R 3.4.5 *We recommend monitoring of haematological parameters, liver function tests and careful clinical observation for potential adverse effects during treatment.* (⊕⊕⊕○)

Reasoning

Temozolomide is an oral outpatient-based chemotherapy and is generally well-tolerated. Adverse effects reported with ≥10% incidence are listed in Table 4, information mainly based on the use of temozolomide in malignant gliomas.

Table 4. Possible adverse effects of temozolomide (table version date: April 21, 2023)

COMMON, SOME MAY BE SERIOUS

In 100 people receiving Temozolomide, more than 20 and up to 100 may have:

- Headache, seizure
- Constipation, nausea, vomiting, diarrhoea, belly pain, loss of appetite
- Trouble with memory
- Difficulty sleeping
- Muscle weakness, paralysis, difficulty walking
- Dizziness
- Tiredness
- Hair loss

OCCASIONAL, SOME MAY BE SERIOUS

In 100 people receiving Temozolomide, from 4 to 20 may have:

- Infection, especially when white blood cell count is low
- Bruising, bleeding
- Anaemia which may cause tiredness, or may require transfusions
- Cough, shortness of breath
- Sores in mouth, changes in taste, difficulty swallowing
- Changes in vision
- Pain in joints, back
- In females: breast pain
- Swelling of arms, legs
- Feeling of “pins and needles” in arms and legs
- Loss of bladder control or frequent urination
- Depression, worry, confusion
- Fever
- Weight gain
- Rash, itching, dry skin

RARE, AND SERIOUS

In 100 people receiving Temozolomide, 3 or fewer may have:

- Damage to the lungs which may cause shortness of breath or cough
- Damage to the bone marrow (irreversible) which may cause infection, bleeding, may require blood transfusions
- Liver damage which may cause yellowing of eyes and skin, swelling
- A new cancer including leukaemia resulting from treatment
- Allergic reaction which may cause rash, low blood pressure, wheezing, shortness of breath, swelling of the face or throat

From <https://ctep.cancer.gov/protocolDevelopment/docs/sideeffects/SideEffects-Temozolomide.docx>.

Dose-dense regimes are associated with increased myelotoxicity.²¹⁴

In patients with APT/PC, adverse effects, mostly mild, are reported in around half of patients (see *Clinical Question III*), fatigue most commonly, followed by nausea/vomiting.^{39,219,220} Prophylactic use of anti-emetic therapy (eg, ondansetron) is recommended during days 1 to 5 of the standard therapy regimen. Across 3 large cohorts and the ESE survey, a total of 190 patients, 29 (15%) patients discontinued temozolomide as a result of adverse effects (15 with pervasive fatigue, nausea in 6, cytopenias in 3, 1 each due to headache/oedema/hypotension, adrenal crisis, fungal septicaemia, abnormal liver function tests, and hearing loss).^{14,15,39,205} The rate of discontinuation of temozolomide due to adverse effects was lower at 6% in the 2022 ESE survey.¹⁶ Myelosuppression occurs in a third of patients³⁹ and frequently a dose reduction (Table 5) or delay in treatment cycles can allow the patient to continue treatment.^{15,39} Temozolomide-induced aplastic anaemia (absolute neutrophil count <500 cells/mm³ and platelet count <20 × 10⁹/L for at

Table 5. Guideline for temozolomide dose reduction and discontinuation (adapted from Temodar® (temozolomide) product information, version 9/2023).

Toxicity	Interruption and dose reduction	Discontinue temozolomide
Neutropenia	Withhold if $< 1.0 \times 10^9/L$ When $> 1.5 \times 10^9/L$ resume at reduced dose for next cycle ^a	If dose $< 100 \text{ mg/m}^2$ required
Thrombopenia	Withhold if $< 50 \times 10^9/L$ When $> 100 \times 10^9/L$ resume at reduced dose for next cycle ^a	If dose $< 100 \text{ mg/m}^2$ required
Non-haematological toxicity (except for alopecia, nausea, and vomiting)	Withhold if Grade 3 (CTCAE ^b) When $\leq$ Grade 1 resume at reduced dose for next cycle ^a	Recurrent Grade 3 (CTCAE ^b) Grade 4 If dose $< 100 \text{ mg/m}^2$ required

^aDose levels: 100 mg/m^2 (minimum dose), 150 mg/m^2 and 200 mg/m^2 .

^bCommon Terminology Criteria for Adverse Events (CTCAE version 4.0) (https://ctep.cancer.gov/protocoldevelopment/electronic_applications/ctc.htm): Grade 3 (severe, not immediately life-threatening), Grade 4 (life-threatening).

least 4 weeks) occurred in $<1\%$ of patients treated with temozolomide, in a recent study of 3821 patients with CNS malignancies.²²¹ Onset is very rapid, occurring in most patients before completing 2 cycles of temozolomide. In one-third of patients who fail to achieve haematological recovery, there is substantial morbidity and reduced survival. Given the occasional reports of abnormal liver function, hepatitis and hepatostatic disease, it has been recommended to monitor liver function tests (LFT) regularly, particularly if concurrent hepatotoxic drugs are given.²²² The temozolomide product information suggests monitoring LFTs at baseline, midway through the first cycle, prior to each subsequent cycle and 2-4 weeks after treatment is ceased. Table 5 outlines dose reduction and discontinuation thresholds for non-haematological adverse effects as recommended by the manufacturer.

Reported rare adverse effects are hearing loss,²²³ hypersensitivity pneumonitis,²²⁴ Stevens–Johnson syndrome²²⁵ and cholestatic hepatitis.²²⁶

Haematological malignancy, particularly myelodysplastic syndrome (MDS) or acute myeloid leukaemia (AML), has been reported following alkylating therapy, including temozolomide, but is rare.^{227,228} In a recent systematic review of 27 reported cases of secondary haematological neoplasms associated with use of temozolomide for other types of malignancies, median treatment duration was 19 months and cumulative dose $18,000 \text{ mg/m}^2$.²²⁸ Among published pituitary cases there is 1 reported case of AML in a woman with PC occurring after 18 months of temozolomide therapy preceded by 3-month treatment with cisplatin/ etoposide [²²and Lamas C personal communication], and one case of MDS in a man with an aggressive prolactinoma first given daily low dose temozolomide for 18 months and 10 years later a second period of temozolomide for 15 months.²²⁹

Patients receiving concurrent radiotherapy, corticosteroids (or with Cushing's syndrome), or dose-dense regimes may be at increased risk of opportunistic infection, particularly human cytomegalovirus CMV²³⁰ or *Pneumocystis pneumonia* (PCP).²³¹ In these settings, or if significant lymphopenia develops, prophylactic trimethoprim-sulfamethoxazole or pentamidine has been recommended.²³²

R 3.4.6 *In patients responding to a first course of temozolomide, defined either as partial tumour regression, or tumour stabilization after documented rapid progression during the 6-month period preceding start of temozolomide, we recommend that treatment is continued for 12 months and thereafter guided by the efficacy and tolerability, with consideration for longer duration in patients*

where response has not plateaued. Treatment duration exceeding 24 months must be weighed against a potential risk for cumulative severe toxicity. (⊕○○○)

Reasoning

In patients with glioblastomas, the standard treatment period with temozolomide is 6-12 months based on the pivotal 6-month protocol.²³³ In some patients, treatment is continued for several years based on good tolerability and effect.²³⁴ In pituitary tumours, the length of treatment duration with a first course of temozolomide has varied from 2 to 66 months (median, 10 in responders).²³⁵ The time of follow-up after discontinuation of temozolomide ranged from 2-91 months.

In the first ESE survey, the median treatment duration was 9 months (range, 1-36 months).⁴⁵ Often, treatment duration was predetermined based on local protocols. Since it is likely that treatment was continued for a longer time in responders and a shorter time in those with adverse effects, conclusions on a cause–effect relation cannot be drawn. In the 2022 ESE survey, patients with complete tumour regression (CR), partial regression (PR), and tumour stabilization (SD) were treated for a median of 12.3 (IQR, 6-13), 12 (6-18), and 7 (5-16) cycles, respectively.¹⁶ Twenty-five per cent of the responders (CR/PR) were treated for at least 1.5 years. Patients with progressive disease (PD) were given a median of 5.5 cycles.

Whether a longer treatment period in responding patients improves the probability of a sustained remission is unknown. Clearly, with longer observation, fewer patients remain in remission. In the North-European multicentre study ($n = 21$), the proportion of responding patients decreased from 48% at the time of temozolomide discontinuation to 33% after 32 months of discontinuing temozolomide.³⁹ In the German multicentre study ($n = 47$),²¹ the proportion of responders decreased from an initial 33% to 20% after 32-month follow-up with a median progression-free survival of 23 months. In the Spanish multicentre study ($n = 27$),²² the 2-year progression-free survival after temozolomide treatment was 64%. In the first ESE survey,⁴⁵ the proportion of responders decreased from 34% to 20% at a median of 21-month follow-up after temozolomide cessation. In the 2022 ESE survey,¹⁶ the estimated duration of the temozolomide effect in responding patients, determined as the time to next intervention (surgery, RT, temozolomide re-challenge, or other therapies) after temozolomide discontinuation was 6.4 and 3.3 years in patients with CR and PR, respectively, and 1.4 years in patients with SD. This illustrates that, although recurrence is common, responders can experience a relatively long period free from additional treatment.

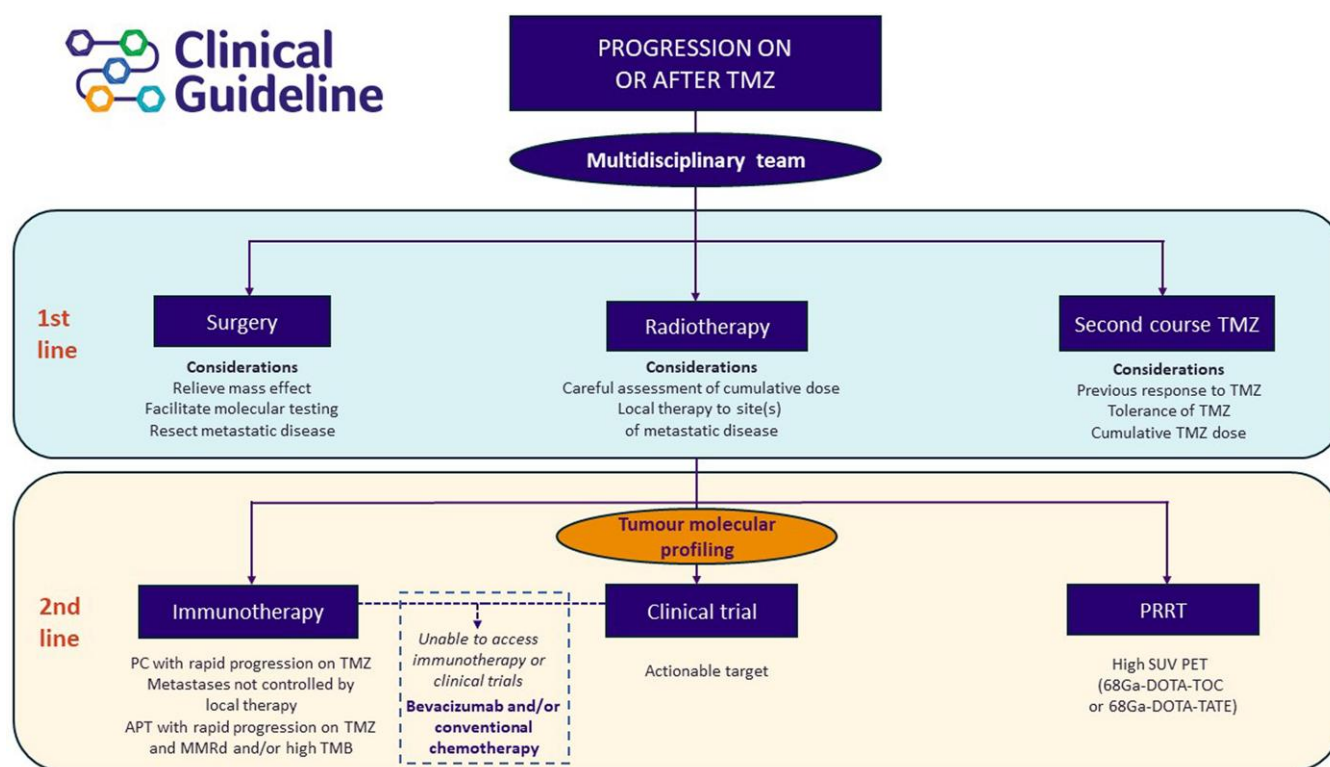

Figure 5. Progression on or after temozolomide.

Treatment tolerance, in combination with a risk, albeit very small, of cumulated severe bone marrow toxicity, eg, myelodysplastic syndrome and leukemia (see text under R 3.4.5), balanced against the treatment effect and a possible additional survival benefit from longer treatment duration should be considered when deciding on treatment duration. Evaluation of treatment response and tolerability should be performed every 3 months. In patients achieving a complete response (no visible tumour and hormonal normalization) within 12 months of treatment, it is recommended to discontinue the drug thereafter. In patients with PR/SD, continued treatment for more than 12 months should be decided on a case-to-case basis, taking into account adverse effects and patient preference. Where there is partial tumour regression at the 12-month evaluation, it may be reasonable to extend the treatment period until there is no evidence of an additional therapeutic benefit (no further decrease in tumour volume/ hormonal levels). In patients demonstrating tumour stabilization after 12 months on temozolomide, it is advisable to stop treatment unless there is clear evidence of a slower growth rate compared to a 6-month observation period *prior* to temozolomide start.

Treatment options in tumours progressing on temozolomide / recurring after temozolomide discontinuation (Figure 5)

R 3.4.7 *In patients who develop a recurrence following prior response to temozolomide treatment we suggest a second trial of 3 cycles of temozolomide. (⊕○○○)*

Reasoning

Thirty-eight patients who achieved tumour regression after the first course of temozolomide, and in whom the tumour subsequently progressed, were given a second course with the drug^{16,22,38} (Lamas *et al.*, personal communication).

Re-challenge was generally less effective than the 1st course; PR/SD was achieved in 22 of the 38 patients (58%). The remaining patients had tumour progression (Table 6). In patients with CR/PR at the first course, a longer interval between the two temozolomide treatment periods was associated with a better effect of the second course. The data suggest that re-challenge with temozolomide could be attempted in responders to the first course since alternative treatment options are often accompanied by more adverse effects.

R 3.4.8 *We suggest molecular testing in patients with tumour progression on temozolomide in order to guide potential treatment choices.*

Reasoning

As there has been a rapid growth in therapies linked with specific gene alterations, next-generation sequencing (NGS) technology platforms (either large panels or whole-exome/genome approaches) and more recently additional transcriptomic and epigenome analyses are increasingly used to guide therapy choice. NGS analysis may provide additional information, such as tumour mutational burden (TMB), mismatch repair deficiency (MMRD) and microsatellite instability (MSI) status, which are biomarkers of response to immune checkpoint inhibitor therapy in some cancers (see below)²³⁶ but not proven yet in the context of pituitary tumours. Such large-scale molecular testing across multiple cancer types reveals up to 40% of patients with actionable genetic aberrations. However, less than half of these patients end up being treated with genotype-matched drugs and around 20% respond to matched therapy.²³⁷ Significant challenges include lack of access to appropriate clinical trials, cost of testing and targeted therapies, complexity of interpretation of genetic data and

Table 6. Re-challenge with temozolomide in 42 APT/PC patients.

Response to first temozolomide course	Response to second temozolomide course
Complete response <i>n</i> = 5	Partial response <i>n</i> = 3 Stable disease <i>n</i> = 2
Partial response <i>n</i> = 18	Partial response <i>n</i> = 4 Stable disease <i>n</i> = 6 Progressive disease <i>n</i> = 8
Stable disease <i>n</i> = 15	Partial response <i>n</i> = 2 Stable disease <i>n</i> = 5 Progressive disease <i>n</i> = 8
Progressive disease <i>n</i> = 4	Stable disease <i>n</i> = 1 Progressive disease <i>n</i> = 3

The table is updated from Burman *et al.* JCEM 2023.⁷⁹

intratumoural heterogeneity in space or time. Several large institutions now offer molecular profiling programmes and provide matching to active clinical trials.²³⁸⁻²⁴⁰ A key element of these services is access to a molecular tumour board comprising oncologists, pathologists, medical geneticists, and bioinformaticians who can provide genetic interpretation and suggest treatment pathways. There is a paradigm shift in oncology towards “pan-cancer” therapeutic decision-making based on molecular profiling, and basket clinical trials are critical for APT/PC patients. For example, *NTRK* fusions predict response to TRK kinase inhibitors, which have been approved by the United States Food and Drug Administration (FDA) to treat all solid tumours with *NTRK* fusions.²³⁷ Similarly, in mid-2022, the FDA approved the use of combination dabrafenib (*BRAF* inhibitor) and trametinib (*MEK* inhibitor) for *BRAF* V600E-mutated unresectable or metastatic solid tumours with no further treatment options (<https://url.au.m.mimecastprotect.com/s/8DHuCE8w24ulmQIViNMIEd?domain=fda.gov>). Outside of cancer-agnostic clinical trials, patients with APT/PC may also be able to access targeted therapies by way of compassionate access schemes with pharma. The guideline panellists acknowledge there are no data in APT/PC and accept the various challenges and limited objective responses currently seen with molecular-guided treatment plans. However, in the absence of highly effective therapies beyond temozolomide, the panellists support this approach, particularly where patients can be enrolled in institution-led cancer screening programmes with access to clinical trials. The panel felt it was important to perform genomic analysis on recent tumour tissue; hence, consideration for minimal invasive surgical biopsy could be considered as it poses minimal risk. The utility of genomic testing in APT/PC was illustrated in a patient with a lactotroph APT resistant to temozolomide. Molecular profiling allowed the identification of a somatic activating *ESR1* mutation and treatment with elacestrant, a second-line estrogen receptor degrader, in combination with radiotherapy.⁹⁸

R 3.4.9 We suggest considering a trial with immune checkpoint inhibitors in patients with pituitary carcinoma and rapid tumour progression after treatment with temozolomide. Tumour agnostic data support the use of immune checkpoint inhibitors in tumours that are either mismatch repair deficient (MMRd) or exhibit high tumour mutational burden, supporting the use in pituitary tumours with these molecular features.

Otherwise, we recommend participation in clinical studies as the data supporting the use of cytotoxic chemotherapy, besides temozolomide, and targeted agents in this tumour type remain limited. (⊕○○○)

Reasoning

Immune checkpoints, such as CTLA-4 and PD-1, are molecules on immune competent cells which serve to maintain immune tolerance by binding to partner molecules on target cells. Tumours may evade the immune system by upregulating checkpoint partners, such as PD-L1 and PD-L2, on their cell surfaces, or by producing factors that increase checkpoint expression on immune cells.²⁴¹ Immune checkpoint inhibition (ICI) with anti-CTLA-4 antibodies (ipilimumab) and anti-PD-1/PD-L1 antibodies (eg, nivolumab or pembrolizumab) disrupts this interaction and enables an immune attack. ICI have markedly prolonged the survival in some advanced cancers. However, immune adverse effects occurring in about 30% in PD1 inhibitors and 50% in combined treatment of the patients. These effects are frequently low grade and are treatable and reversible; however, some adverse effects can be severe and lead to permanent disorders, potentially life-threatening, eg, pneumonitis, colitis, nephritis, and hepatitis.²⁴²⁻²⁴⁴

The current evidence for treatment with ICI in APT/PC rests on case reports and small series. We searched for publications including > 3 APT/PC patients treated with ICI. Three studies were included with a total of 25 patients.^{16,49,50} Partial radiological response, stable disease, and progressive disease were reported in 24% (95%CI, 9%-45%), 12% (95%CI, 3%-31%), and 64% (95%CI, 43%-82%) of patients, respectively (see Figure 3). In a summary of 29 cases^{16,49,50,245-252}, complete/partial radiological regression or tumour stabilization for at least 6 months was achieved in 9/16 PCs and 2/13 APTs.

In a prospective trial using ipilumab + nivolumab, another 9 patients (5 APT and 4 PC) were treated.²⁵³ The overall best response was tumour stabilization in 6 patients (2 PC) with a duration of ≤6 months in most. The data became available online at time of submission of the present guideline and not part of the systematic review for *Clinical Question III*.

The evaluation of tumour response to ICIs can be challenging due to potential atypical responses such as “pseudoprogression,” defined by an apparent increase in tumour size and/or development of new lesions, followed by a decrease in tumour burden.²⁵⁰ For such reasons, modified radiological RECIST criteria, such as the immune-related RECIST (irRECIST) or immune-modified (imRECIST), have been proposed.^{254,255}

There are two ongoing clinical trials for ICI therapy in patients with APT/PC (NCT 04042753 ipilumab + nivolumab [Active, not recruiting, study completion estimated 2025-07; <https://clinicaltrials.gov/study/NCT04042753>]; NCT02834013 ipilumab + nivolumab vs nivolumab); the trial also includes patients with other rare tumours (Active, not recruiting, study completion estimated 2026-05; <https://clinicaltrials.gov/study/NCT02834013>).

In view of the limited chemotherapeutic effect of alternative drugs, a trial with ICI seems indicated in patients with PCs with progression on temozolomide treatment and should preferably be performed in the context of clinical trials (Figure 5). The similar effects of dual inhibition and PD-1 blockers alone in APTs/PCs; response in 5/19 with dual therapy vs in 3/10 with PD-1 blockers,²⁵² is an argument for initial treatment

with PD-1 blockers as monotherapy since severe adverse effects are less common than in dual therapy.²⁵⁶

Clinical trials enrolling patients with multiple tumour types have shown that treatment with the PD1 inhibitor, pembrolizumab, resulted in a high response rate in tumours with MMRd.²⁵⁷⁻²⁵⁹ Analysis performed on the basket study, KEYNOTE-158, also demonstrated a high response rate to pembrolizumab in tumours with a high tumour mutational burden; this data lead to the approval of pembrolizumab in the United States by the Food and Drug Administration for the treatment of adult patients with unresectable or metastatic tumours with a tumour mutational burden of 10 mutations/megabase or greater.²⁶⁰

Observations in APTs/PCs indicate that mutations in the DNA repair mismatch (MMR) genes and high tumour mutational burden could be beneficial for the drug effect,⁷⁹ whereas other biomarkers typically associated with a response to ICI (high mutational load, heterozygosity in HLA class 1 antigens, tumour infiltrating lymphocytes and high PD-L1 expression) have not been invariably predictive.^{79,256}

In addition to clinical and molecular considerations, cost-benefit ratios may be taken into account when discussing treatment options, but these are likely to differ between countries.

Targeted therapies

At this time, given the lack of cases demonstrating objective responses to targeted therapies, the panel felt use of these therapies remains experimental.

VEGF inhibition. VEGF plays an important role in angiogenesis and has been found in higher levels among APT/PC compared with non-aggressive pituitary tumours.²⁶¹ Bevacizumab, a VEGF monoclonal antibody inhibitor, when given as monotherapy in 18 patients previously treated with temozolomide, resulted in partial tumour response in 1, stable disease in 9 patients, and tumour progression in 9 (assessment of tumour response was available in 14 patients [review in^{252,79}]). In other cases, bevacizumab has been combined with other chemotherapeutic drugs, mostly temozolomide, and where outcome reported, partial response or stable disease has been seen in 3/12 cases (review in^{252,79}).

When combined with temozolomide and RT, either response or extended stable disease has been described in 3 cases.^{210,211,213} Similarly, a marked response to the combination temozolomide and Apatinib, a selective inhibitor of VEGFR-2, has been reported in a somatotroph APT.²¹² There are minimal data on other VEGF inhibitors in APT/PC. Sunitinib, a multi-tyrosine kinase inhibitor including against VEGF has been tried in 3 cases with no response.^{16,45,262} If access to ICI therapy is difficult and in the absence of a molecular-guided druggable target or clinical trial, VEGF inhibition may be considered as second-line therapy, although more data are needed.

mTOR inhibition. Raf/MEK/ERK and PI3K/Akt/mTOR pathways are up-regulated in pituitary tumours.²⁶³ The mTOR inhibitor everolimus has been reported in 14 APT/PC with partial tumour response in just 1 lactotroph APT and stabilization of progressive disease in another 4 (of whom 1 with PC for 12 months).^{16,45,229,262,264-266}

Epithelial growth factor receptor (EGFR) inhibition. EGFR overexpression has also been seen in APT/PC, providing the

rationale for the use of lapatinib, a tyrosine kinase inhibitor of EGFR and ErbB2.²⁶⁷ In 6 aggressive lactotroph tumours, a stable disease was reported in 5 patients and progressive disease in 1. These patients were temozolomide-naïve and not all fulfilled the criteria of APT, with the only patient demonstrating PD having had temozolomide previously.^{268,269} In addition, a sustained response has been observed in a null cell carcinoma after treatment with lapatinib following surgery and RT.⁴⁰ However, in 3 cases in the ESE survey, no significant response was observed.^{16,45} In a patient from the first ESE survey with a lacto-somatotroph APT/PC and no prior temozolomide exposure, a partial response was seen to gefitinib; however, erlotinib in another case demonstrated progressive disease.⁴⁵

Peptide receptor radionuclide therapy (PRRT)/Radioligand therapy (RLT)

Somatostatin receptors (types 1, 5, and 2) are widely expressed in different pituitary tumour subtypes.¹⁷⁶ Pituitary uptake of ⁶⁸Ga-DOTATATE and other radiolabeled somatostatin analogues has been demonstrated on PET/CT,^{270,271} suggesting that PRRT could be a treatment option for pituitary tumours, as described for some neuroendocrine tumours,²⁷² including pituitary metastases.²⁷³ In addition to the presence of abundant somatostatin receptors on the tumour cells, other factors, such as internalization and elimination of the radiolabeled ligand, influence treatment responses.

The effect of PRRT has been reported in 19 patients with aggressive pituitary tumours (15 APTs and 4 PCs) of which 10 were of the Pit 1 lineage.^{16,274-281} Treatment was mostly given with ¹⁷⁷Lu-DOTA-TATE in 1-3 cycles. CR and PR were achieved in 0 and 4 patients with APTs.^{16,274-276} None of the 4 with tumour regression had received RT prior to PRRT. Five patients had SD, of whom 2 with PCs attained stabilization of the spinal/leptomeningeal metastases for 40 and 48 months, respectively. PD or death within a year after treatment completion occurred in 10. The maximum standardized uptake (SUV max) assessed by ⁶⁸Ga-PET was reported in 7 cases. Tumour regression was observed in 2 of 3 tumours with SUV max considered high (eg, >20) but not in 3 of 3 with SUV max below 10 (data collated in⁷⁹). In summary, the limited data suggest that PRRT at best results in PR in a small proportion of patients but could be considered in selected cases with high tumour uptake of the ligand.

The treatment with PRRT is generally safe, with a lower risk of serious adverse effects compared to external beam radiotherapy or chemotherapy.²⁸² In a phase 2 study²⁸³ including 42 patients with progressive meningiomas, including 33 previously treated with radiotherapy, the treatment with ⁹⁰Y-DOTATOC at a dosage of 1.1 or 5.5 GBq or with ¹⁷⁷Lu-DOTATATE at a dosage of 3.7 or 5.5 GBq was well tolerated. No cases of symptomatic worsening of patient conditions due to early or late toxicity were noted, and only 1 patient had grade 3 platelet toxicity, which persisted at the time of subsequent treatment, causing therapy delay first and subsequent therapy cessation.

Although it is theoretically possible to combine EBRT with radiopharmaceutical therapy based on the observation in a few studies that normal tissue involved in these two irradiation modalities overlap only partially,²⁸⁴⁻²⁸⁶ no studies have evaluated this combination in patients with pituitary tumours. Overall, PRRT remains an investigational treatment and

should be considered if other local therapy options (surgery and radiotherapy) are exhausted.

Other cytotoxic drugs

Historically, a variety of cytotoxic drugs have been used in the treatment of APT/PC, of which Lomustine in combination with 5-FU, based on their ability to penetrate the brain, has been the most commonly employed. All evidence is based on case reports. There are no reports on complete tumour regression, but in some tumours, partial, usually transient, regression and/or stabilization has been achieved.^{75,287}

Local treatment of metastatic disease

R 3.5.1 *In patients with oligo-metastatic disease we suggest consideration of loco-regional therapies, either as stand-alone treatment or in combination with systemic treatment.* (⊕○○○)

Reasoning

In scenarios where the disease is localized and the burden is low, particularly in ectopic sites like cervical lymph nodes, bones, or hepatic metastases, we recommend a multidisciplinary team discussion that includes consideration of loco-regional alongside systemic therapeutic options.²⁸⁸ Potential interventions may encompass minimally invasive surgical removal of isolated lymph nodes or metastatic deposits, and targeted external beam radiation therapy. Specifically for liver metastases, therapies might include radiofrequency ablation or microwave ablation for a few metastatic deposits, or chemoembolization or bland embolization for a more significant number of liver metastases.

Follow-up of an aggressive pituitary tumour

R 4.1 *We recommend that imaging (MRI in most instances) be performed every 2-12 months as guided by prior tumour progression rate, the presence of residual tumour post-surgery, and/or location of the tumour (proximity to vital structures).* (⊕○○○)

Reasoning

There are no evidence-based consensus recommendations for the optimal strategy for surveillance imaging of APT/PCs. Accurate localization of the site of active disease is crucial to the management of APT/PCs, and imaging remains the primary determinant of whether surgery or radiotherapy can be offered. Magnetic resonance imaging (MRI) is recommended; however, a CT scan without contrast enhancement may assess skull-base lesions and can be performed if there is a contraindication for MRI.²⁸⁹ The use of gadolinium in MRI is not always required for the follow-up of large pituitary lesions. Imaging frequency is best determined on individualized basis, commonly every 6-12 months, considering the aspects below:

- (i) Trajectory of tumour progression: tumours with rapid growth in proximity to vital anatomical structures may cause serious morbidity and require more frequent monitoring every 2-3 months.
- (ii) Proliferative and molecular markers: tumours with pathology reports with markers suggestive of high cell proliferation and possible rapid growth, eg, Ki-67 index > 10%, may require more frequent monitoring.

- (iii) Active treatment regimens that require closer follow-up: temozolomide, ICI, or anti-VEGF.

In addition to conventional imaging studies (MRI and computerized tomography (CT)), non-standard MR sequences such as diffusion-weighted imaging (DWI), or molecular (functional) imaging studies can provide additional data to inform patient management.^{290,291} More recently, radiotracers targeting amino acid transporter LAT1 11C-methionine and F-fluoro-ethyl-tyrosine combined or not with MRI or CT have been used in some clinical settings in pituitary disease and may be helpful in the follow-up of aggressive tumours; however, they are not widely available, and there are no data on their utility in the management of APT/PCs.^{292,293}

R 4.2 *We recommend pituitary hormonal evaluation be performed every 3-12 months as guided by the clinical context.* (⊕○○○)

Reasoning

In secretory tumours where a biomarker of tumour response to therapy is available, such as serum prolactin or ACTH, and where response to treatment is being assessed, biomarker measurement on a 3-4 monthly basis is recommended. An increase in circulating hormone concentrations may prompt investigation for disease progression and/or metastatic disease. In addition, given treatment-related hypopituitarism, including radiation effects on pituitary endocrine function which can occur many years following therapy, we recommend a complete endocrine evaluation to monitor adrenal, thyroid, and sex steroid function at least yearly or more often if clinical symptoms suggest dysfunction.^{243,294}

R 4.3 *We recommend life-long follow-up of patients with aggressive pituitary tumours.* (⊕⊕○○)

Reasoning

The course of APT is variable. Evolution to a more rapid growth rate and/or transformation to a pituitary carcinoma may occur years after the initial identification of a pituitary tumour.^{288,295} Time to development of complications of treatment, such as radiation-induced hypopituitarism or secondary malignancies, is also well recognized not to emerge for many years. Therefore, we recommend lifelong follow-up of aggressive pituitary tumours with endocrine and imaging assessment at intervals as outlined above.

3 Special circumstances

a. Paediatric

Pituitary tumours in childhood and adolescence are relatively rare. In children, 90% of pituitary tumours are functional while 10% are non-functioning. Giant pituitary tumours are very rare in the paediatric population, with the majority being prolactinomas and/or acromegaly. They are invasive and more resistant to dopamine agonist therapy and other therapeutic modalities.^{296,297}

Although extremely rare, four patients with PCs are reported to have had the disease commencing in childhood.²⁹⁸ Five paediatric patients receiving temozolomide treatment for pituitary tumours were identified in the literature, with two more paediatric-onset patients receiving temozolomide as adults. These tumours were null cell ($n=1$) and Crooke

cell carcinoma ($n = 1$) with multiple liver, intracranial and intraspinal metastases leading to patient death despite multiple treatments.^{281,299}

Three patients with aggressive prolactinomas diagnosed at 13, 14, and 16 years of age (2 girls and one boy) and a 13-year-old girl with aggressive Cushing's disease have all been successfully treated with temozolomide for 6, 12, 12, and 25 cycles.^{14,300,301} Follow-up data on these cases are limited. Despite the rarity and paucity of data, these recommendations can be used to guide clinical decision-making in paediatric patients.

b. Elderly

Pituitary tumours in the elderly (patients older than 65)³⁰² are mostly clinically non-functioning (NFPA).^{303,304} Most pituitary tumours in this age group are large, slowly growing, invasive tumours.^{305,306} Low growth rate of tumour remnants is reported by some (in 21% of the patients despite subtotal and partial tumour resection), while other authors report progression rates comparable in elderly and young patients.³⁰⁴⁻³⁰⁶ There is no absolute contraindication to either radiotherapy or oncological drugs in the elderly. Importantly, treatment decisions in APT/PC in the elderly should consider life expectancy and comorbidities.

Pituitary carcinomas in the elderly are rare, with malignant lactotroph, corticotroph or gonadotroph tumours reported as either single case reports or in small series of pituitary carcinomas.^{295,307,308} The experience of temozolomide in elderly patients with aggressive pituitary tumours is limited, but case reports indicate that they may respond just as well. Age was not predictive of tumour response^{14,15,39,45}, with similar response in patients older than 65 compared to younger patients.

c. Fertility

Most patients with APT are extensively treated with surgery, radiotherapy, and alkylating agents, such as temozolomide, that can affect their fertility.

Alkylating agents can impair sperm production in men³⁰⁹ or deplete the pool of ovarian oocytes in women.³¹⁰ Despite these potential risks, there are few data about fertility outcomes in brain tumour patients and none reported in patients with APT. Given the risk of treatment-induced infertility, patients with APT should be counselled regarding fertility preservation.³¹¹

Any chemotherapy may be associated with some risk of gonadal toxicity, and patients of childbearing age should be informed of the risk before starting any chemotherapy. Sperm cryopreservation should be considered before initiation of cancer therapy because the quality of the sample and sperm DNA integrity may be compromised even after a single treatment session.³¹² Fertility preservation options in females depend on the patient's age, type of treatment, and the time available. Consultation with a fertility specialist is advised to discuss the embryo, oocytes, or ovarian cryopreservation, when future fertility is a consideration.³¹² The FDA advises females of reproductive potential to use effective contraception during treatment with temozolomide and for 6 months after the last dose. Male patients with female partners of reproductive potential are advised to use condoms during treatment with temozolomide and for 3 months after the last dose.

d. Pregnancy

The improved management of pituitary tumours, as well as improvements in fertility therapies, has led to an increasing number of pregnancies in patients harbouring pituitary tumours. A review and the ESE guidelines on pituitary tumour management in pregnancy in general have provided valuable recommendations for close follow-up during pregnancy, which is, in most cases, favourable.^{313,314} Pregnancy in most patients does not accelerate tumour growth, particularly in treated tumours (lactotroph or somatotroph) as well as corticotroph tumours in the setting of Nelson's syndrome, compared with its course before pregnancy.^{313,315,316} However, no published data are available for pregnancy in the context of APT.

Perspectives

The application of five-tiered classification, in particular identification of Grade 2b tumours, indicates tumours at high risk of recurrence. While a significant percentage of ultimately aggressive tumours arise from Grade 2b tumours, a substantial proportion are missed. Proliferative markers do not reliably identify tumours that become aggressive in time, although Ki67 >10%, found in about 35% of APT/PC,⁴⁵ is rarely present in benign pituitary tumours.⁸⁴ There is a need to identify additional prognostic markers to recognize APT and PC at an early stage. The current WHO pathological classification does indicate pituitary tumour types at risk of aggressive behaviour, but these have not been integrated into well-validated prognostic models. Recent data confirmed that mutations in *ATRX*, *TP53*, and *SF3B1* are present already in analyses of initial surgical tumour tissue and are present almost exclusively in APTs and PCs, particularly in corticotroph and lactotroph tumours, but only in about a third of the tumours. Other molecular markers have yet to be identified. Aggressive corticotroph tumours and corticotroph carcinomas with *TP53* and/or *ATRX* variants were occasionally found to concomitantly carry somatic variants in *PTEN* or *DAXX*.^{94,317} A recent study of 26 APT/PC patients suggests that *ATRX* and *DAXX* may be mutually exclusive.⁹⁰ Presently, we do not know the exact incidence of mutational alterations in APT/PC, and how they influence the clinical course (time to metastases, overall survival, etc.), and response to treatment. Hypodiploid genomes characterized by recurrent chromosomal loss of heterozygosity (LOH [due to loss of chromosomes 1, 2, 3, 4, 6, 10, 11, 15, 17, 18, 21, and 22]) were found to be associated with aggressive clinical behaviour in corticotroph tumours.⁹⁰ This hypodiploidy can be interrogated by comparative genomic hybridization, next-generation sequencing (NGS), or fluorescence in situ hybridization (FISH). These encouraging results need to be confirmed in other independent studies. Genome-wide methylation analysis, including copy number variation (CNV), performed in a large cohort of APT/PC found that aggressive/metastatic pituitary tumours clustered separately from benign pituitary tumours.³¹⁸ Numerous CNV events affecting chromosomal arms and whole chromosomes were frequent in aggressive and metastatic, whereas benign tumours had normal chromosomal copy numbers with only a few alterations. These findings may potentially serve as biomarkers for the identification of pituitary tumours with a worse prognosis at the time of first surgery. More frequent use of NGS

oncology panels, along with collaborative efforts to bring together these data, will be valuable. Multicentre, prospective studies are needed to determine new and confirm suggested molecular markers of aggressiveness.

Temozolomide given as monotherapy remains the first-line chemotherapy for APTs and PCs. The optimal treatment duration in responding patients, as well as the potential place of temozolomide given concurrently with radiotherapy, deserves to be explored in clinical trials/ international standard protocols. New therapeutic options have emerged as potential second-line treatment (ICIs, targeted therapies, PRRT); however, the exact place of these options and potential predictors of responses remain to be identified. We encourage publication of national case series reporting the outcome of these treatments, but also case reports of new therapeutic options, and treatments identified from molecular testing.

Establishing national/international registries to collect clinical, pathological and molecular data from patients with aggressive pituitary tumours is desirable to improve patient care. Such registries could assess the effectiveness of proposed treatments and possibly identify prognostic markers of response to treatment, ultimately improving our understanding and management of these difficult cases.

It is essential that all practitioners in teaching hospitals and private hospitals are made aware of the importance of these initiatives in strengthening collaboration between specialists and ensuring better outcomes for patients.

Acknowledgments

Johan P de Graaf, Dutch Pituitary Foundation, Endo-ERN and Petra Brüggmann Hypophysen und Nebennieren Netzwerk, EMENA and Endo-ERN are thanked for their valuable review of this guideline. The authors are grateful for the expert review by Philippe Chanson, Loic Feuvret, Ashley Grossman, and Gregory Kaltsas.

Supplementary material

[Supplementary material](#) is available at *European Journal of Endocrinology* online.

Funding

These guidelines were sponsored by the European Society of Endocrinology.

Authors' contributions

Gerald Raverot (Conceptualization [lead], Data curation [lead], Formal analysis [lead], Investigation [lead], Methodology [equal], Project administration [lead], Resources [equal], Supervision [lead], Validation [lead], Writing—original draft [lead], Writing—review & editing [lead]), Pia Burman (Conceptualization [equal], Data curation [equal], Formal analysis [equal], Investigation [equal], Methodology [equal], Project administration [equal], Resources [equal], Validation [equal], Writing—original draft [equal], Writing—review & editing [equal]), Ana Paula Abreu (Data curation [equal], Formal analysis [equal], Investigation [equal], Resources [equal], Validation [equal], Writing—original draft [equal], Writing—review & editing [equal]), Anthony Heaney (Conceptualization [equal], Data curation [equal], Formal analysis [equal], Investigation [equal], Resources [equal],

Validation [equal], Writing—original draft [equal], Writing—review & editing [equal]), Leonie van Hulsteijn (Conceptualization [equal], Data curation [equal], Formal analysis [equal], Investigation [equal], Methodology [lead], Project administration [lead], Resources [equal], Validation [equal], Writing—original draft [equal], Writing—review & editing [lead]), Andrew Lin (Conceptualization [equal], Data curation [equal], Formal analysis [equal], Investigation [equal], Resources [equal], Validation [equal], Writing—original draft [equal], Writing—review & editing [equal]), Hani Marcus (Conceptualization [equal], Data curation [equal], Formal analysis [equal], Investigation [equal], Resources [equal], Validation [equal], Writing—original draft [equal], Writing—review & editing [equal]), Ann McCormack (Conceptualization [equal], Data curation [equal], Formal analysis [equal], Investigation [equal], Resources [equal], Validation [equal], Writing—original draft [equal], Writing—review & editing [equal]), Giuseppe Minniti (Conceptualization [equal], Data curation [equal], Formal analysis [equal], Investigation [equal], Resources [equal], Validation [equal], Writing—original draft [equal], Writing—review & editing [equal]), Stephan Petersenn (Conceptualization [equal], Data curation [equal], Formal analysis [equal], Investigation [equal], Resources [equal], Validation [equal], Writing—original draft [equal], Writing—review & editing [equal]), Vera Popovic (Conceptualization [equal], Data curation [equal], Formal analysis [equal], Resources [equal], Validation [equal], Writing—original draft [equal], Writing—review & editing [equal]), Marily Theodoropoulou (Conceptualization [equal], Data curation [equal], Formal analysis [equal], Investigation [equal], Resources [equal], Validation [equal], Writing—original draft [equal], Writing—review & editing [equal]), Jacqueline Trouillas (Conceptualization [equal], Data curation [equal], Formal analysis [equal], Investigation [equal], Resources [equal], Validation [equal], Writing—original draft [equal]), and Olaf Dekkers (Conceptualization [lead], Data curation [lead], Formal analysis [lead], Investigation [lead], Methodology [lead], Project administration [lead], Resources [lead], Supervision [lead], Validation [lead], Writing—original draft [lead], Writing—review & editing [lead])

References

1. Melmed S. Pituitary-tumor endocrinopathies. *N Engl J Med*. 2020;382(10):937-950. <https://doi.org/10.1056/NEJMr1810772>
2. Melmed S, Kaiser UB, Lopes MB, *et al*. Clinical biology of the pituitary adenoma. *Endocr Rev*. 2022;43(6):1003-1037. <https://doi.org/10.1210/endrev/bnac010>
3. Daly AF, Rixhon M, Adam C, Dempegioti A, Tichomirowa MA, Beckers A. High prevalence of pituitary adenomas: a cross-sectional study in the province of Liege, Belgium. *J Clin Endocrinol Metab*. 2006;91(12):4769-4775. <https://doi.org/10.1210/jc.2006-1668>
4. Fernandez A, Karavitaki N, Wass JA. Prevalence of pituitary adenomas: a community-based, cross-sectional study in Banbury (Oxfordshire, UK). *Clin Endocrinol (Oxf)*. 2010;72(3):377-382. <https://doi.org/10.1111/j.1365-2265.2009.03667.x>
5. Raappana A, Koivukangas J, Ebeling T, Pirilä T. Incidence of pituitary adenomas in northern Finland in 1992-2007. *J Clin Endocrinol Metab*. 2010;95(9):4268-4275. <https://doi.org/10.1210/jc.2010-0537>
6. Tampourlou M, Ntali G, Ahmed S, *et al*. Outcome of nonfunctioning pituitary adenomas that regrow after primary treatment: a

- study from two large UK centers. *J Clin Endocrinol Metab.* 2017;102(6):1889-1897. <https://doi.org/10.1210/jc.2016-4061>
7. Dekkers OM, Karavitaki N, Pereira AM. The epidemiology of aggressive pituitary tumors (and its challenges). *Rev Endocr Metab Disord.* 2020;21(2):209-212. <https://doi.org/10.1007/s11154-020-09556-7>
 8. Saeger W, Lüdecke DK, Buchfelder M, Fahlbusch R, Quabbe H-J, Petersenn S. Pathohistological classification of pituitary tumors: 10 years of experience with the German Pituitary Tumor Registry. *Eur J Endocrinol.* 2007;156(2):203-216. <https://doi.org/10.1530/eje.1.02326>
 9. Trouillas J, Roy P, Sturm N, *et al.* A new prognostic clinicopathological classification of pituitary adenomas: a multicentric case-control study of 410 patients with 8 years post-operative follow-up. *Acta Neuropathol.* 2013;126(1):123-135. <https://doi.org/10.1007/s00401-013-1084-y>
 10. Zada G, Woodmansee WW, Ramkissoon S, Amadio J, Nose V, Laws ER Jr. Atypical pituitary adenomas: incidence, clinical characteristics, and implications. *J Neurosurg.* 2011;114(2):336-344. <https://doi.org/10.3171/2010.8.JNS10290>
 11. Del Basso De Caro M, Solari D, Pagliuca F, *et al.* Atypical pituitary adenomas: clinical characteristics and role of ki-67 and p53 in prognostic and therapeutic evaluation. A series of 50 patients. *Neurosurg Rev.* 2017;40(1):105-114. <https://doi.org/10.1007/s10143-016-0740-9>
 12. Asa SL, Mete O, Perry A, Osamura RY. Overview of the 2022 WHO classification of pituitary tumors. *Endocr Pathol.* 2022;33(1):6-26. <https://doi.org/10.1007/s12022-022-09703-7>
 13. Raymond P, Raverot G, Ilie MD. Outcome and prognostic factors for pituitary carcinomas: lessons from a systematic review. *Endocr Relat Cancer.* 2023;30(5):e220338. <https://doi.org/10.1530/ERC-22-0338>
 14. Lasolle H, Cortet C, Castinetti F, *et al.* Temozolomide treatment can improve overall survival in aggressive pituitary tumors and pituitary carcinomas. *Eur J Endocrinol.* 2017;176(6):769-777. <https://doi.org/10.1530/EJE-16-0979>
 15. Losa M, Bogazzi F, Cannavo S, *et al.* Temozolomide therapy in patients with aggressive pituitary adenomas or carcinomas. *J Neurooncol.* 2016;126(3):519-525. <https://doi.org/10.1007/s11060-015-1991-y>
 16. Burman P, Trouillas J, Losa M, *et al.* Aggressive pituitary tumours and carcinomas, characteristics and management of 171 patients. *Eur J Endocrinol.* 2022;187(4):593-605. <https://doi.org/10.1530/EJE-22-0440>
 17. Bollerslev J, Rejnmark L, Marcocci C, *et al.* European Society of Endocrinology Clinical Guideline: treatment of chronic hypoparathyroidism in adults. *Eur J Endocrinol.* 2015;173(2):G1-20. <https://doi.org/10.1530/EJE-15-0628>
 18. Dekkers OM, Burman P; ESE Clinical Committee. ESE Guidelines, why and how. *Eur J Endocrinol.* 2015;173(2):E1-E2. <https://doi.org/10.1530/EJE-15-0625>
 19. Andrews JC, Schünemann HJ, Oxman AD, *et al.* GRADE Guidelines: 15. Going from evidence to recommendation—determinants of a recommendation's direction and strength. *J Clin Epidemiol.* 2013;66(7):726-735. <https://doi.org/10.1016/j.jclinepi.2013.02.003>
 20. Raverot G, Burman P, McCormack A, *et al.* European Society of Endocrinology Clinical Practice Guidelines for the management of aggressive pituitary tumours and carcinomas. *Eur J Endocrinol.* 2018;178(1):G1-G24. <https://doi.org/10.1530/EJE-17-0796>
 21. Elbelt U, Schlaffer SM, Buchfelder M, *et al.* Efficacy of temozolomide therapy in patients with aggressive pituitary adenomas and carcinomas—a German survey. *J Clin Endocrinol Metab.* 2020;105(3):dgz211. <https://doi.org/10.1210/clinem/dgz211>
 22. Lamas C, Cámara R, Fajardo C, *et al.* Efficacy and safety of temozolomide in the treatment of aggressive pituitary neuroendocrine tumours in Spain. *Front Endocrinol (Lausanne).* 2023;14:1204206. <https://doi.org/10.3389/fendo.2023.1204206>
 23. Ayalon-Dangur I, Robenshtok E, Duskin-Bitan H, *et al.* Natural history of nonfunctioning pituitary macroadenomas followed without intervention: a retrospective cohort study. *Clin Endocrinol (Oxf).* 2023;98(4):559-566. <https://doi.org/10.1111/cen.14877>
 24. Dekkers OM, Hammer S, de Keizer RJW, *et al.* The natural course of non-functioning pituitary macroadenomas. *Eur J Endocrinol.* 2007;156(2):217-224. <https://doi.org/10.1530/eje.1.02334>
 25. Hsu C-Y, Guo W-Y, Chien C-P, Ho DM-T. MIB-1 labeling index correlated with magnetic resonance imaging detected tumor volume doubling time in pituitary adenoma. *Eur J Endocrinol.* 2010;162(6):1027-1033. <https://doi.org/10.1530/EJE-09-1100>
 26. Hwang K, Kwon T, Park J, *et al.* Growth pattern and prognostic factors of untreated nonfunctioning pituitary adenomas. *J Korean Neurosurg Soc.* 2019;62(2):256-262. <https://doi.org/10.3340/jkns.2018.0153>
 27. Monsalves E, Larjani S, Loyola Godoy B, *et al.* Growth patterns of pituitary adenomas and histopathological correlates. *J Clin Endocrinol Metab.* 2014;99(4):1330-1338. <https://doi.org/10.1210/jc.2013-3054>
 28. Øystese KA, Zucknick M, Casar-Borota O, Ringstad G, Bollerslev J. Early postoperative growth in non-functioning pituitary adenomas; a tool to tailor safe follow-up. *Endocrine.* 2017;57(1):35-45. <https://doi.org/10.1007/s12020-017-1314-5>
 29. Panet-Raymond V, Sabit K, Shenouda G, Sirhan D, Zeitouni A, Souhami L. Growth of pituitary macroadenomas postpartial resection: implications for adjuvant radiotherapy. *J Neurol Surg B Skull Base.* 2019;80(3):323-326. <https://doi.org/10.1055/s-0038-1670686>
 30. Pieterse J, de Vries CS, Otto SF. Investigation of the growth patterns of non-functioning pituitary macroadenomas using volumetric assessments on serial MRI investigations. *S J Rad.* 2016;20(1):7. <https://doi.org/10.4102/sajr.v20i1.962>
 31. Ratnasingam J, Lenders N, Ong B, *et al.* Predictors for secondary therapy after surgical resection of nonfunctioning pituitary adenomas. *Clin Endocrinol (Oxf).* 2017;87(6):717-724. <https://doi.org/10.1111/cen.13402>
 32. Sam AH, Shah S, Saleh K, *et al.* Clinical outcomes in patients with nonfunctioning pituitary adenomas managed conservatively. *Clin Endocrinol (Oxf).* 2015;83(6):861-865. <https://doi.org/10.1111/cen.12860>
 33. Tanaka Y, Hongo K, Tada T, Sakai K, Kakizawa Y, Kobayashi S. Growth pattern and rate in residual nonfunctioning pituitary adenomas: correlations among tumor volume doubling time, patient age, and MIB-1 index. *J Neurosurg.* 2003;98(2):359-365. <https://doi.org/10.3171/jns.2003.98.2.0359>
 34. Lenders NF, Earls PE, Wilkinson AC, *et al.* Predictors of pituitary tumour behaviour: an analysis from long-term follow-up in 2 tertiary centres. *Eur J Endocrinol.* 2023;189(1):106-114. <https://doi.org/10.1093/ajeendo/lvad079>
 35. Liu X, Dai C, Bao X, *et al.* The clinical and pathological characteristics of refractory pituitary adenomas: a single center experience. *Front Oncol.* 2022;12:846614. <https://doi.org/10.3389/fonc.2022.846614>
 36. Miermeister CP, Petersenn S, Buchfelder M, *et al.* Histological criteria for atypical pituitary adenomas—data from the German pituitary adenoma registry suggests modifications. *Acta Neuropathol Commun.* 2015;3(1):50. <https://doi.org/10.1186/s40478-015-0229-8>
 37. Trouillas J, Burman P, Losa M, *et al.* Initial pathology in aggressive pituitary tumours and carcinomas: 2b or not 2b?—that is the question. *Eur J Endocrinol.* 2023;188(4):C5-C8. <https://doi.org/10.1093/ajeendo/lvad042>
 38. Aydoğan B, Unluturk U, Emral R, Gullu S. Course of aggressive somatotroph, corticotroph and mammothroph tumors under temozolomide; report of three cases and review of the literature. *Turk Neurosurg.* 2017. <https://doi.org/10.5137/1019-5149.JTN.20216-17.1>

39. Bengtsson D, Schröder HD, Andersen M, *et al.* Long-term outcome and MGMT as a predictive marker in 24 patients with atypical pituitary adenomas and pituitary carcinomas given treatment with temozolomide. *J Clin Endocrinol Metab.* 2015;100(4):1689-1698. <https://doi.org/10.1210/jc.2014-4350>
40. Cooper O, Bonert V, Liu N-A, Mamelak AN. Treatment of aggressive pituitary adenomas: a case-based narrative review. *Front Endocrinol (Lausanne).* 2021;12:725014. <https://doi.org/10.3389/fendo.2021.725014>
41. Du Four S, Van Der Veken J, Duerinck J, *et al.* Pituitary carcinoma—case series and review of the literature. *Front Endocrinol (Lausanne).* 2022;13:968692. <https://doi.org/10.3389/fendo.2022.968692>
42. Hirohata T, Asano K, Ogawa Y, *et al.* DNA mismatch repair protein (MSH6) correlated with the responses of atypical pituitary adenomas and pituitary carcinomas to temozolomide: the national cooperative study by the Japan Society for Hypothalamic and Pituitary Tumors. *J Clin Endocrinol Metab.* 2013;98(3):1130-1136. <https://doi.org/10.1210/jc.2012-2924>
43. Jordan JT, Miller JJ, Cushing T, *et al.* Temozolomide therapy for aggressive functioning pituitary adenomas refractory to surgery and radiation: a case series. *Neurooncol Pract.* 2018;5(1):64-68. <https://doi.org/10.1093/nop/npx013>
44. Lizzul L, Lombardi G, Barbot M, *et al.* Long-course temozolomide in aggressive pituitary adenoma: real-life experience in two tertiary care centers and review of the literature. *Pituitary.* 2020;23(4):359-366. <https://doi.org/10.1007/s11102-020-01040-4>
45. McCormack A, Dekkers OM, Petersenn S, *et al.* Treatment of aggressive pituitary tumours and carcinomas: results of a European Society of Endocrinology (ESE) Survey 2016. *Eur J Endocrinol.* 2018;178(3):265-276. <https://doi.org/10.1530/EJE-17-0933>
46. Minniti G, Paolini S, Rea MLJ, *et al.* Stereotactic reirradiation with temozolomide in patients with recurrent aggressive pituitary tumors and pituitary carcinomas. *J Neurooncol.* 2020;149(1):123-130. <https://doi.org/10.1007/s11060-020-03579-5>
47. Zacharia BE, Gulati AP, Bruce JN, *et al.* High response rates and prolonged survival in patients with corticotroph pituitary tumors and refractory Cushing disease from capecitabine and temozolomide (CAPTEM): a case series. *Neurosurgery.* 2014;74(4):E447-E455; discussion E455. <https://doi.org/10.1227/NEU.0000000000000251>
48. Zheng G, Lu L, Zhu H, *et al.* Clinical, laboratory, and treatment profiles of silent corticotroph adenomas that have transformed to the functional type: a case series with a literature review. *Front Endocrinol (Lausanne).* 2020;11:558593. <https://doi.org/10.3389/fendo.2020.558593>
49. Ilie MD, Villa C, Cuny T, *et al.* Real-life efficacy and predictors of response to immunotherapy in pituitary tumors: a cohort study. *Eur J Endocrinol.* 2022;187(5):685-696. <https://doi.org/10.1530/EJE-22-0647>
50. Majd N, Waguespack SG, Janku F, *et al.* Efficacy of pembrolizumab in patients with pituitary carcinoma: report of four cases from a phase II study. *J Immunother Cancer.* 2020;8(2):e001532. <https://doi.org/10.1136/jitc-2020-001532>
51. Casanueva FF, Barkan AL, Buchfelder M, *et al.* Criteria for the definition of Pituitary Tumor Centers of Excellence (PTCOE): a pituitary society statement. *Pituitary.* 2017;20(5):489-498. <https://doi.org/10.1007/s11102-017-0838-2>
52. Hall WA, Luciano MG, Doppman JL, Patronas NJ, Oldfield EH. Pituitary magnetic resonance imaging in normal human volunteers: occult adenomas in the general population. *Ann Intern Med.* 1994;120(10):817-820. <https://doi.org/10.7326/0003-4819-120-10-199405150-00001>
53. Minniti G, Flickinger J. The risk/benefit ratio of radiotherapy in pituitary tumors. *Best Pract Res Clin Endocrinol Metab.* 2019;33(2):101269. <https://doi.org/10.1016/j.beem.2019.04.003>
54. Micko AS, Wöhrer A, Wolfsberger S, Knosp E. Invasion of the cavernous sinus space in pituitary adenomas: endoscopic verification and its correlation with an MRI-based classification. *J Neurosurg.* 2015;122(4):803-811. <https://doi.org/10.3171/2014.12.JNS141083>
55. Buchy M, Lapras V, Rabilloud M, *et al.* Predicting early post-operative remission in pituitary adenomas: evaluation of the modified knosp classification. *Pituitary.* 2019;22(5):467-475. <https://doi.org/10.1007/s11102-019-00976-6>
56. Hladik M, Nasi-Kordhishti I, Dörner L, *et al.* Comparative analysis of intraoperative and imaging features of invasive growth in pituitary adenomas. *Eur J Endocrinol.* 2024;190(6):489-500. <https://doi.org/10.1093/ejendo/lvae059>
57. Knosp E, Steiner E, Kitz K, Matula C. Pituitary adenomas with invasion of the cavernous sinus space: a magnetic resonance imaging classification compared with surgical findings. *Neurosurgery.* 1993;33(4):610-617; discussion 617-8. <https://doi.org/10.1227/00006123-199310000-00008>
58. Araujo-Castro M, Pascual-Corralles E, Martínez-Vaello V, *et al.* Predictive model of surgical remission in acromegaly: age, presurgical GH levels and Knosp grade as the best predictors of surgical remission. *J Endocrinol Invest.* 2021;44(1):183-193. <https://doi.org/10.1007/s40618-020-01296-4>
59. Chatzellis E, Alexandraki KI, Androulakis II, Kaltsas G. Aggressive pituitary tumors. *Neuroendocrinology.* 2015;101(2):87-104. <https://doi.org/10.1159/000371806>
60. Shimon I. Giant prolactinomas: multi-modal approach to achieve tumor control. *Endocrine.* 2017;56(2):227-228. <https://doi.org/10.1007/s12020-016-1225-x>
61. Petersenn S, Fleseriu M, Casanueva FF, *et al.* Diagnosis and management of prolactin-secreting pituitary adenomas: a Pituitary Society International Consensus Statement. *Nat Rev Endocrinol.* 2023;19(12):722-740. <https://doi.org/10.1038/s41574-023-00886-5>
62. Himonakos C, Burman P, Borg H, *et al.* Long-term follow-up of 84 patients with giant prolactinomas—a Swedish nationwide study. *J Clin Endocrinol Metab.* 2023;108(12):e1506-e1514. <https://doi.org/10.1210/clinem/dgad393>
63. Constantinescu SM, Duprez T, Bonneville J-F, Maiter D. How often should we perform magnetic resonance imaging (MRI) for the follow-up of pituitary adenoma? *Ann Endocrinol (Paris).* 2024;85(4):300-307. <https://doi.org/10.1016/j.ando.2024.03.004>
64. Eisenhauer EA, Therasse P, Bogaerts J, *et al.* New response evaluation criteria in solid tumours: revised RECIST guideline (version 1.1). *Eur J Cancer.* 2009;45(2):228-247. <https://doi.org/10.1016/j.ejca.2008.10.026>
65. Imber BS, Lin AL, Zhang Z, *et al.* Comparison of radiographic approaches to assess treatment response in pituitary adenomas: is RECIST or RANO good enough? *J Endocr Soc.* 2019;3(9):1693-1706. <https://doi.org/10.1210/js.2019-00130>
66. Therasse P, Arbuck SG, Eisenhauer EA, *et al.* New guidelines to evaluate the response to treatment in solid tumors. European Organization for Research and Treatment of Cancer, National Cancer Institute of the United States, National Cancer Institute of Canada. *J Natl Cancer Inst.* 2000;92(3):205-216. <https://doi.org/10.1093/jnci/92.3.205>
67. Giustina A, Biermasz N, Casanueva FF, *et al.* Consensus on criteria for acromegaly diagnosis and remission. *Pituitary.* 2024;27(1):7-22. <https://doi.org/10.1007/s11102-023-01360-1>
68. Fleseriu M, Auchus R, Bancos I, *et al.* Consensus on diagnosis and management of Cushing's disease: a guideline update. *Lancet Diabetes Endocrinol.* 2021;9(12):847-875. [https://doi.org/10.1016/S2213-8587\(21\)00235-7](https://doi.org/10.1016/S2213-8587(21)00235-7)
69. Deutschbein T, Jaurisch-Hancke C, Knappe UJ, *et al.* First German guideline on diagnostics and therapy of clinically non-functioning pituitary tumors. *Exp Clin Endocrinol Diabetes.* 2021;129(031):250-264. <https://doi.org/10.1055/a-1373-4087>
70. Fleseriu M, Hashim IA, Karavitaki N, *et al.* Hormonal replacement in hypopituitarism in adults: an Endocrine Society Clinical Practice Guideline. *J Clin Endocrinol Metab.* 2016;101(11):3888-3921. <https://doi.org/10.1210/jc.2016-2118>

71. Fletcher JW, Djulbegovic B, Soares HP, *et al.* Recommendations on the use of 18F-FDG PET in oncology. *J Nucl Med.* 2008;49(3):480-508. <https://doi.org/10.2967/jnumed.107.047787>
72. Rohren EM, Provenzale JM, Barboriak DP, Coleman RE. Screening for cerebral metastases with FDG PET in patients undergoing whole-body staging of non-central nervous system malignancy. *Radiology.* 2003;226(1):181-187. <https://doi.org/10.1148/radiol.2261010920>
73. Panda A, Hintermeister HA, Hunt CH, Kendi AT. Whole-body 18-F-FDG-PET in patients with leptomeningeal disease and correlation with MRI. *Nucl Med Commun.* 2021;42(2):205-215. <https://doi.org/10.1097/MNM.0000000000001317>
74. Kaya G, Soydas Turan B, Dagdelen S, Berker M, Tuncel M. 68Ga-DOTATATE PET/CT in pituitary carcinoma. *Clin Nucl Med.* 2021;46(12):996-998. <https://doi.org/10.1097/RLU.0000000000003804>
75. Lin AL, Donoghue MTA, Wardlaw SL, *et al.* Approach to the treatment of a patient with an aggressive pituitary tumor. *J Clin Endocrinol Metab.* 2020;105(12):3807-3820. <https://doi.org/10.1210/clinem/dgaa649>
76. Filizoglu N, Ozguven S. A rare case of pituitary carcinoma with bone metastases: 68Ga-DOTATATE PET/CT findings. *Clin Nucl Med.* 2022;47(3):e298-e299. <https://doi.org/10.1097/RLU.0000000000004029>
77. Garmes HM, Carvalho JBC, Reis F, *et al.* Pituitary carcinoma: a case report and discussion of potential value of combined use of Ga-68 DOTATATE and F-18 FDG PET/CT scan to better choose therapy. *Surg Neurol Int.* 2017;8(1):162. https://doi.org/10.4103/sni.498_16
78. Villa C, Vasiljevic A, Jaffrain-Rea ML, *et al.* A standardised diagnostic approach to pituitary neuroendocrine tumours (PitNETs): a European Pituitary Pathology Group (EPPG) proposal. *Virchows Arch.* 2019;475(6):687-692. <https://doi.org/10.1007/s00428-019-02655-0>
79. Burman P, Casar-Borota O, Perez-Rivas LG, Dekkers OM. Aggressive pituitary tumors and pituitary carcinomas: from pathology to treatment. *J Clin Endocrinol Metab.* 2023;108(7):1585-1601. <https://doi.org/10.1210/clinem/dgad098>
80. Capper D, Jones DTW, Sill M, *et al.* DNA methylation-based classification of central nervous system tumours. *Nature.* 2018;555(7697):469-474. <https://doi.org/10.1038/nature26000>
81. Klöppel G, La Rosa S. Ki67 labeling index: assessment and prognostic role in gastroenteropancreatic neuroendocrine neoplasms. *Virchows Arch.* 2018;472(3):341-349. <https://doi.org/10.1007/s00428-017-2258-0>
82. Tanizaki Y, Jin L, Scheithauer BW, Kovacs K, Roncaroli F, Lloyd RV. P53 gene mutations in pituitary carcinomas. *Endocr Pathol.* 2007;18(4):217-222. <https://doi.org/10.1007/s12022-007-9006-y>
83. Osakabe M, Yamada N, Sugimoto R, *et al.* The pattern-based interpretation of p53 immunohistochemical expression as a surrogate marker for TP53 mutations in colorectal cancer. *Virchows Arch.* 2025;486(2):333-341. <https://doi.org/10.1007/s00428-024-03790-z>
84. Trouillas J, Jaffrain-Rea M-L, Vasiljevic A, *et al.* Are aggressive pituitary tumors and carcinomas two sides of the same coin? Pathologists reply to clinician's questions. *Rev Endocr Metab Disord.* 2020;21(2):243-251. <https://doi.org/10.1007/s11154-020-09562-9>
85. Sahakian N, Appay R, Resseguier N, *et al.* Real-life clinical impact of a five-tiered classification of pituitary tumors. *Eur J Endocrinol.* 2022;187(6):893-904. <https://doi.org/10.1530/EJE-22-0812>
86. Molitch ME. Diagnosis and treatment of pituitary adenomas: a review. *JAMA.* 2017;317(5):516-524. <https://doi.org/10.1001/jama.2016.19699>
87. Trouillas J, Delgrange E, Wierinckx A, *et al.* Clinical, pathological, and molecular factors of aggressiveness in lactotroph tumours. *Neuroendocrinology.* 2019;109(1):70-76. <https://doi.org/10.1159/000499382>
88. Uziel AV, Taik P, Cheesman KC, *et al.* USP8 and TP53 drivers are associated with CNV in a corticotroph adenoma cohort enriched for aggressive tumors. *J Clin Endocrinol Metab.* 2021;106(3):826-842. <https://doi.org/10.1210/clinem/dgaa853>
89. Sbiera S, Perez-Rivas LG, Taranets L, *et al.* Driver mutations in USP8 wild-type Cushing's disease. *Neuro Oncol.* 2019;21(10):1273-1283. <https://doi.org/10.1093/neuonc/noz109>
90. Lin AL, Rudneva VA, Richards AL, *et al.* Genome-wide loss of heterozygosity predicts aggressive, treatment-refractory behavior in pituitary neuroendocrine tumors. *Acta Neuropathol.* 2024;147(1):85. <https://doi.org/10.1007/s00401-024-02736-8>
91. Perez-Rivas LG, Simon J, Albani A, *et al.* TP53 mutations in functional corticotroph tumors are linked to invasion and worse clinical outcome. *Acta Neuropathol Commun.* 2022;10(1):139. <https://doi.org/10.1186/s40478-022-01437-1>
92. Saeger W, Mawrin C, Meinhardt M, Wefers AK, Jacobsen F. Two pituitary neuroendocrine tumors (PitNETs) with very high proliferation and TP53 mutation—high-grade PitNET or PitNEC? *Endocr Pathol.* 2022;33(2):257-262. <https://doi.org/10.1007/s12022-021-09693-y>
93. Murakami M, Mizutani A, Asano S, *et al.* A mechanism of acquiring temozolomide resistance during transformation of atypical prolactinoma into prolactin-producing pituitary carcinoma: case report. *Neurosurgery.* 2011;68(6):E1761-E1767; discussion E1767. <https://doi.org/10.1227/NEU.0b013e318217161a>
94. Casar-Borota O, Boldt HB, Engström BE, *et al.* Corticotroph aggressive pituitary tumors and carcinomas frequently harbor ATRX mutations. *J Clin Endocrinol Metab.* 2021;106(4):1183-1194. <https://doi.org/10.1210/clinem/dgaa749>
95. Casar-Borota O, Botling J, Granberg D, *et al.* Serotonin, ATRX, and DAXX expression in pituitary adenomas: markers in the differential diagnosis of neuroendocrine tumors of the sellar region. *Am J Surg Pathol.* 2017;41(9):1238-1246. <https://doi.org/10.1097/PAS.0000000000000908>
96. Li C, Xie W, Rosenblum JS, *et al.* Somatic SF3B1 hotspot mutation in prolactinomas. *Nat Commun.* 2020;11(1):2506. <https://doi.org/10.1038/s41467-020-16052-8>
97. Simon J, Perez-Rivas LG, Zhao Y, *et al.* Prevalence and clinical correlations of SF3B1 variants in lactotroph tumours. *Eur J Endocrinol.* 2023;189(3):372-378. <https://doi.org/10.1093/ejendo/lvad114>
98. Paes T, Buelvas Mebarak J, Magnotto JC, *et al.* Somatic activating ESR1 mutation in an aggressive prolactinoma. *J Clin Endocrinol Metab.* 2025;110(4):1166-1176. <https://doi.org/10.1210/clinem/dgae615>
99. De Sousa SMC, Lenders NF, Lamb LS, Inder WJ, McCormack A. Pituitary tumours: molecular and genetic aspects. *J Endocrinol.* 2023;257(3):e220291. <https://doi.org/10.1530/JOE-22-0291>
100. Korbonits M, Blair JC, Boguslawska A, *et al.* Consensus guideline for the diagnosis and management of pituitary adenomas in childhood and adolescence: part 1, general recommendations. *Nat Rev Endocrinol.* 2024;20(5):278-289. <https://doi.org/10.1038/s41574-023-00948-8>
101. Gray WK, Navaratnam AV, Rennie C, Mendoza N, Briggs TWR, Phillips N. The volume-outcome relationship for endoscopic transsphenoidal pituitary surgery for benign neoplasm: analysis of an administrative dataset for England. *Br J Neurosurg.* 2025;39(1):44-51. <https://doi.org/10.1080/02688697.2023.2175783>
102. Powell M, Grossman A. <>Quality indicators in pituitary surgery: a need for reliable and valid assessments. What should be measured? *Clin Endocrinol (Oxf).* 2016;84(4):485-488. <https://doi.org/10.1111/cen.13007>
103. Li J, Cong Z, Ji X, *et al.* Application of intraoperative magnetic resonance imaging in large invasive pituitary adenoma surgery. *Asian J Surg.* 2015;38(3):168-173. <https://doi.org/10.1016/j.asjsur.2015.03.001>
104. Combs SE, Baumert BG, Bendszus M, *et al.* ESTRO ACROP guideline for target volume delineation of skull base tumors.

- Radiother Oncol.* 2021;156:80-94. <https://doi.org/10.1016/j.radonc.2020.11.014>
105. Petit JH, Biller BMK, Yock TI, *et al.* Proton stereotactic radiotherapy for persistent adrenocorticotropin-producing adenomas. *J Clin Endocrinol Metab.* 2008;93(2):393-399. <https://doi.org/10.1210/jc.2007-1220>
 106. Amichetti M, Amelio D, Minniti G. Radiosurgery with photons or protons for benign and malignant tumours of the skull base: a review. *Radiat Oncol.* 2012;7(1):210. <https://doi.org/10.1186/1748-717X-7-210>
 107. Ronson BB, Schulte RW, Han KP, Loredó LN, Slater JM, Slater JD. Fractionated proton beam irradiation of pituitary adenomas. *Int J Radiat Oncol Biol Phys.* 2006;64(2):425-434. <https://doi.org/10.1016/j.ijrobp.2005.07.978>
 108. Wattson DA, Tanguturi SK, Spiegel DY, *et al.* Outcomes of proton therapy for patients with functional pituitary adenomas. *Int J Radiat Oncol Biol Phys.* 2014;90(3):532-539. <https://doi.org/10.1016/j.ijrobp.2014.06.068>
 109. Heringer LC, Machado de Lima M, Rotta JM, Botelho RV. Effect of stereotactic radiosurgery on residual or relapsed pituitary adenoma: a systematic review and meta-analysis. *World Neurosurg.* 2020;136:374-381.e4. <https://doi.org/10.1016/j.wneu.2019.11.041>
 110. Li X, Li Y, Cao Y, *et al.* Safety and efficacy of fractionated stereotactic radiotherapy and stereotactic radiosurgery for treatment of pituitary adenomas: a systematic review and meta-analysis. *J Neurol Sci.* 2017;372:110-116. <https://doi.org/10.1016/j.jns.2016.11.024>
 111. Kotecha R, Sahgal A, Rubens M, *et al.* Stereotactic radiosurgery for non-functioning pituitary adenomas: meta-analysis and International Stereotactic Radiosurgery Society practice opinion. *Neuro Oncol.* 2020;22(3):318-332. <https://doi.org/10.1093/neuonc/noz225>
 112. Iwata H, Sato K, Tatewaki K, *et al.* Hypofractionated stereotactic radiotherapy with CyberKnife for nonfunctioning pituitary adenoma: high local control with low toxicity. *Neuro Oncol.* 2011;13(8):916-922. <https://doi.org/10.1093/neuonc/nor055>
 113. Adler JR Jr, Gibbs IC, Puataweepong P, Chang SD. Visual field preservation after multisession cyberknife radiosurgery for periophtic lesions. *Neurosurgery.* 2006;59(2):244-254; discussion 244-54. <https://doi.org/10.1227/01.NEU.00000223512.09115.3E>
 114. Puataweepong P, Dhanachai M, Hansasuta A, *et al.* Clinical outcomes of periophtic tumors treated with hypofractionated stereotactic radiotherapy using CyberKnife® stereotactic radiosurgery. *J Neurooncol.* 2018;139(3):679-688. <https://doi.org/10.1007/s11060-018-2913-6>
 115. Minniti G, Osti MF, Niyazi M. Target delineation and optimal radiosurgical dose for pituitary tumors. *Radiat Oncol.* 2016;11(1):135. <https://doi.org/10.1186/s13014-016-0710-y>
 116. Minniti G, Scaringi C, Poggi M, *et al.* Fractionated stereotactic radiotherapy for large and invasive non-functioning pituitary adenomas: long-term clinical outcomes and volumetric MRI assessment of tumor response. *Eur J Endocrinol.* 2015;172(4):433-441. <https://doi.org/10.1530/EJE-14-0872>
 117. Yildiz F, Zorlu F, Erbaş T, Atahan L. Radiotherapy in the management of giant pituitary adenomas. *Radiother Oncol.* 1999;52(3):233-237. [https://doi.org/10.1016/S0167-8140\(99\)00098-5](https://doi.org/10.1016/S0167-8140(99)00098-5)
 118. Fisher BJ, Gaspar LE, Noone B. Giant pituitary adenomas: role of radiotherapy. *Int J Radiat Oncol Biol Phys.* 1993;25(4):677-681. [https://doi.org/10.1016/0360-3016\(93\)90015-N](https://doi.org/10.1016/0360-3016(93)90015-N)
 119. Dumot C, Mantziaris G, Dayawansa S, *et al.* Stereotactic radiosurgery for nonfunctioning pituitary tumor: a multicenter study of new pituitary hormone deficiency. *Neuro Oncol.* 2024;26(4):715-723. <https://doi.org/10.1093/neuonc/noad215>
 120. Lian X, Shen J, Gu Z, *et al.* Intensity-modulated radiotherapy for pituitary somatotroph adenomas. *J Clin Endocrinol Metab.* 2020;105(12):dgaa651. <https://doi.org/10.1210/clinem/dgaa651>
 121. Mathieu D, Kotecha R, Sahgal A, *et al.* Stereotactic radiosurgery for secretory pituitary adenomas: systematic review and International Stereotactic Radiosurgery Society practice recommendations. *J Neurosurg.* 2022;136(3):801-812. <https://doi.org/10.3171/2021.2.JNS204440>
 122. Burman P, van Beek AP, Biller BMK, Camacho-Hübner C, Mattsson AF. Radiotherapy, especially at young age, increases the risk for de novo brain tumors in patients treated for pituitary/sellar lesions. *J Clin Endocrinol Metab.* 2017;102(3):1051-1058. <https://doi.org/10.1210/jc.2016-3402>
 123. Gittoes NJ, Bates AS, Tse W, *et al.* Radiotherapy for non-function pituitary tumours. *Clin Endocrinol (Oxf).* 1998;48(3):331-337. <https://doi.org/10.1046/j.1365-2265.1998.00393.x>
 124. Sheehan JP, Starke RM, Mathieu D, *et al.* Gamma Knife radiosurgery for the management of nonfunctioning pituitary adenomas: a multicenter study. *J Neurosurg.* 2013;119(2):446-456. <https://doi.org/10.3171/2013.3.JNS12766>
 125. Lambrecht M, Eekers DBP, Alapetite C, *et al.* Radiation dose constraints for organs at risk in neuro-oncology; the European Particle Therapy Network consensus. *Radiother Oncol.* 2018;128(1):26-36. <https://doi.org/10.1016/j.radonc.2018.05.001>
 126. Milano MT, Grimm J, Soltys SG, *et al.* Single- and multi-fraction stereotactic radiosurgery dose tolerances of the optic pathways. *Int J Radiat Oncol Biol Phys.* 2021;110(1):87-99. <https://doi.org/10.1016/j.ijrobp.2018.01.053>
 127. Minniti G, Traish D, Ashley S, Gonsalves A, Brada M. Risk of second brain tumor after conservative surgery and radiotherapy for pituitary adenoma: update after an additional 10 years. *J Clin Endocrinol Metab.* 2005;90(2):800-804. <https://doi.org/10.1210/jc.2004-1152>
 128. Norberg L, Johansson R, Rasmuson T. Intracranial tumours after external fractionated radiotherapy for pituitary adenomas in northern Sweden. *Acta Oncol.* 2010;49(8):1276-1282. <https://doi.org/10.3109/02841861003782025>
 129. Loeffler JS, Shih HA. Radiation therapy in the management of pituitary adenomas. *J Clin Endocrinol Metab.* 2011;96(7):1992-2003. <https://doi.org/10.1210/jc.2011-0251>
 130. Hamblin R, Vardon A, Akpalu J, *et al.* Risk of second brain tumour after radiotherapy for pituitary adenoma or craniopharyngioma: a retrospective, multicentre, cohort study of 3679 patients with long-term imaging surveillance. *Lancet Diabetes Endocrinol.* 2022;10(8):581-588. [https://doi.org/10.1016/S2213-8587\(22\)00160-7](https://doi.org/10.1016/S2213-8587(22)00160-7)
 131. Wolf A, Naylor K, Tam M, *et al.* Risk of radiation-associated intracranial malignancy after stereotactic radiosurgery: a retrospective, multicentre, cohort study. *Lancet Oncol.* 2019;20(1):159-164. [https://doi.org/10.1016/S1470-2045\(18\)30659-4](https://doi.org/10.1016/S1470-2045(18)30659-4)
 132. Chanson P, Dormoy A, Dekkers OM. Use of radiotherapy after pituitary surgery for non-functioning pituitary adenomas. *Eur J Endocrinol.* 2019;181(1):D1-D13. <https://doi.org/10.1530/EJE-19-0058>
 133. Mantziaris G, Pikis S, Chytka T, *et al.* Adjuvant versus on-progression Gamma Knife radiosurgery for residual nonfunctioning pituitary adenomas: a matched-cohort analysis. *J Neurosurg.* 2023;138(6):1662-1668. <https://doi.org/10.3171/2022.10.JNS221873>
 134. Kim W, Clelland C, Yang I, Pouratian N. Comprehensive review of stereotactic radiosurgery for medically and surgically refractory pituitary adenomas. *Surg Neurol Int.* 2012;3(Suppl 3):S79-S89. <https://doi.org/10.4103/2152-7806.95419>
 135. Picozzi P, Losa M, Mortini P, *et al.* Radiosurgery and the prevention of regrowth of incompletely removed nonfunctioning pituitary adenomas. *J Neurosurg.* 2005;102 Suppl:71-74. https://doi.org/10.3171/sup.2005.102.s_supplement.0071
 136. Minniti G, Traish D, Ashley S, Gonsalves A, Brada M. Fractionated stereotactic conformal radiotherapy for secreting and nonsecreting pituitary adenomas. *Clin Endocrinol (Oxf).* 2006;64(5):542-548. <https://doi.org/10.1111/j.1365-2265.2006.02506.x>
 137. Kim JO, Ma R, Akagami R, *et al.* Long-term outcomes of fractionated stereotactic radiation therapy for pituitary adenomas at the

- BC Cancer Agency. *Int J Radiat Oncol Biol Phys.* 2013;87(3): 528-533. <https://doi.org/10.1016/j.ijrobp.2013.06.2057>
138. Colin P, Jovenin N, Delemer B, *et al.* Treatment of pituitary adenomas by fractionated stereotactic radiotherapy: a prospective study of 110 patients. *Int J Radiat Oncol Biol Phys.* 2005;62(2): 333-341. <https://doi.org/10.1016/j.ijrobp.2004.09.058>
 139. Raverot G, Ilie MD, Lasolle H, *et al.* Aggressive pituitary tumours and pituitary carcinomas. *Nat Rev Endocrinol.* 2021;17(11): 671-684. <https://doi.org/10.1038/s41574-021-00550-w>
 140. De Pietro R, Zaccaro L, Marampon F, *et al.* The evolving role of reirradiation in the management of recurrent brain tumors. *J Neurooncol.* 2023;164(2):271-286. <https://doi.org/10.1007/s11060-023-04407-2>
 141. Ang KK, Jiang G-L, Feng Y, Stephens LC, Tucker SL, Price RE. Extent and kinetics of recovery of occult spinal cord injury. *Int J Radiat Oncol Biol Phys.* 2001;50(4):1013-1020. [https://doi.org/10.1016/S0360-3016\(01\)01599-1](https://doi.org/10.1016/S0360-3016(01)01599-1)
 142. Medin PM, Foster RD, van der Kogel AJ, Sayre JW, McBride WH, Solberg TD. Spinal cord tolerance to reirradiation with single-fraction radiosurgery: a swine model. *Int J Radiat Oncol Biol Phys.* 2012;83(3):1031-1037. <https://doi.org/10.1016/j.ijrobp.2011.08.030>
 143. Mayer R, Sminia P. Reirradiation tolerance of the human brain. *Int J Radiat Oncol Biol Phys.* 2008;70(5):1350-1360. <https://doi.org/10.1016/j.ijrobp.2007.08.015>
 144. Nieder C, Grosu AL, Andratschke NH, Molls M. Update of human spinal cord reirradiation tolerance based on additional data from 38 patients. *Int J Radiat Oncol Biol Phys.* 2006;66(5): 1446-1449. <https://doi.org/10.1016/j.ijrobp.2006.07.1383>
 145. Kirkpatrick JP, van der Kogel AJ, Schultheiss TE. Radiation dose-volume effects in the spinal cord. *Int J Radiat Oncol Biol Phys.* 2010;76(3):S42-S49. <https://doi.org/10.1016/j.ijrobp.2009.04.095>
 146. Niyazi M, Andratschke N, Bendszus M, *et al.* ESTRO-EANO guideline on target delineation and radiotherapy details for glioblastoma. *Radiother Oncol.* 2023;184:109663. <https://doi.org/10.1016/j.radonc.2023.109663>
 147. Ng WT, Soong YL, Ahn YC, *et al.* International recommendations on reirradiation by intensity modulated radiation therapy for locally recurrent nasopharyngeal carcinoma. *Int J Radiat Oncol Biol Phys.* 2021;110(3):682-695. <https://doi.org/10.1016/j.ijrobp.2021.01.041>
 148. Verma J, McCutcheon IE, Waguespack SG, Mahajan A. Feasibility and outcome of re-irradiation in the treatment of multiply recurrent pituitary adenomas. *Pituitary.* 2014;17(6):539-545. <https://doi.org/10.1007/s11102-013-0541-x>
 149. Minniti G, Scaringi C, De Sanctis V, *et al.* Hypofractionated stereotactic radiotherapy and continuous low-dose temozolomide in patients with recurrent or progressive malignant gliomas. *J Neurooncol.* 2013;111(2):187-194. <https://doi.org/10.1007/s11060-012-0999-9>
 150. El Shafie RA, Czech M, Kessel KA, *et al.* Evaluation of particle radiotherapy for the re-irradiation of recurrent intracranial meningioma. *Radiat Oncol.* 2018;13(1):86. <https://doi.org/10.1186/s13014-018-1026-x>
 151. Kim M, Lee DH, Kim RN HJ, Cho YH, Kim JH, Kwon DH. Analysis of the results of recurrent intracranial meningiomas treated with re-radiosurgery. *Clin Neurol Neurosurg.* 2017;153: 93-101. <https://doi.org/10.1016/j.clineuro.2016.12.014>
 152. Weber DC, Bizzocchi N, Bolsi A, Jenkinson MD. Proton therapy for intracranial meningioma for the treatment of primary/recurrent disease including re-irradiation. *Front Oncol.* 2020;10: 558845. <https://doi.org/10.3389/fonc.2020.558845>
 153. Melmed S, Bronstein MD, Chanson P, *et al.* A consensus statement on acromegaly therapeutic outcomes. *Nat Rev Endocrinol.* 2018;14(9):552-561. <https://doi.org/10.1038/s41574-018-0058-5>
 154. Beck-Peccoz P, Lania A, Beckers A, Chatterjee K, Wemeau J-L. 2013 European thyroid association guidelines for the diagnosis and treatment of thyrotropin-secreting pituitary tumors. *Eur Thyroid J.* 2013;2(2):76-82. <https://doi.org/10.1159/000351007>
 155. Delgrange E, Daems T, Verhelst J, Abs R, Maiter D. Characterization of resistance to the prolactin-lowering effects of cabergoline in macroprolactinomas: a study in 122 patients. *Eur J Endocrinol.* 2009;160(5):747-752. <https://doi.org/10.1530/EJE-09-0012>
 156. Delgrange E, Raverot G, Bex M, *et al.* Giant prolactinomas in women. *Eur J Endocrinol.* 2014;170(1):31-38. <https://doi.org/10.1530/EJE-13-0503>
 157. Maiter D. Management of dopamine agonist-resistant prolactinoma. *Neuroendocrinology.* 2019;109(1):42-50. <https://doi.org/10.1159/000495775>
 158. Shimon I. Giant prolactinomas. *Neuroendocrinology.* 2019;109(1):51-56. <https://doi.org/10.1159/000495184>
 159. Fleseriu M, Biller BMK, Freda PU, *et al.* A Pituitary Society update to acromegaly management guidelines. *Pituitary.* 2021;24(1): 1-13. <https://doi.org/10.1007/s11102-020-01091-7>
 160. Melmed S, Popovic V, Bidlingmaier M, *et al.* Safety and efficacy of oral octreotide in acromegaly: results of a multicenter phase III trial. *J Clin Endocrinol Metab.* 2015;100(4):1699-1708. <https://doi.org/10.1210/jc.2014-4113>
 161. Fleseriu M, Dreval A, Bondar I, *et al.* Maintenance of response to oral octreotide compared with injectable somatostatin receptor ligands in patients with acromegaly: a phase 3, multicentre, randomised controlled trial. *Lancet Diabetes Endocrinol.* 2022;10(2): 102-111. [https://doi.org/10.1016/S2213-8587\(21\)00296-5](https://doi.org/10.1016/S2213-8587(21)00296-5)
 162. Giustina A, Bonadonna S, Bugari G, *et al.* High-dose intramuscular octreotide in patients with acromegaly inadequately controlled on conventional somatostatin analogue therapy: a randomised controlled trial. *Eur J Endocrinol.* 2009;161(2):331-338. <https://doi.org/10.1530/EJE-09-0372>
 163. Kuhn E, Chanson P. Cabergoline in acromegaly. *Pituitary.* 2017;20(1):121-128. <https://doi.org/10.1007/s11102-016-0782-6>
 164. Chiloiri S, Giampietro A, Mirra F, *et al.* Pegvisomant and Pasireotide LAR as second line therapy in acromegaly: clinical effectiveness and predictors of response. *Eur J Endocrinol.* 2021;184(2):217-229. <https://doi.org/10.1530/EJE-20-0767>
 165. Fleseriu M, Führer-Sakel D, van der Lely AJ, *et al.* More than a decade of real-world experience of pegvisomant for acromegaly: ACROSTUDY. *Eur J Endocrinol.* 2021;185(4):525-538. <https://doi.org/10.1530/EJE-21-0239>
 166. Gadelha MR, Bronstein MD, Brue T, *et al.* Pasireotide versus continued treatment with octreotide or lanreotide in patients with inadequately controlled acromegaly (PAOLA): a randomised, phase 3 trial. *Lancet Diabetes Endocrinol.* 2014;2(11):875-884. [https://doi.org/10.1016/S2213-8587\(14\)70169-X](https://doi.org/10.1016/S2213-8587(14)70169-X)
 167. Neggers SJCM, Franck SE, de Rooij FWM, *et al.* Long-term efficacy and safety of pegvisomant in combination with long-acting somatostatin analogs in acromegaly. *J Clin Endocrinol Metab.* 2014;99(10):3644-3652. <https://doi.org/10.1210/jc.2014-2032>
 168. Chiloiri S, Bima C, Tartaglione T, *et al.* Pasireotide and pegvisomant combination treatment in acromegaly resistant to second-line therapies: a longitudinal study. *J Clin Endocrinol Metab.* 2019;104(11):5478-5482. <https://doi.org/10.1210/jc.2019-00825>
 169. Coopmans EC, van der Lely AJ, Neggers S. Approach to the patient with treatment-resistant acromegaly. *J Clin Endocrinol Metab.* 2022;107(6):1759-1766. <https://doi.org/10.1210/clinem/dgac037>
 170. Lamberts SW, Hofland LJ. Future treatment strategies of aggressive pituitary tumors. *Pituitary.* 2009;12(3):261-264. <https://doi.org/10.1007/s11102-008-0154-y>
 171. Colao A, Petersenn S, Newell-Price J, *et al.* A 12-month phase 3 study of pasireotide in Cushing's disease. *N Engl J Med.* 2012;366(10):914-924. <https://doi.org/10.1056/NEJMoa1105743>
 172. Lacroix A, Gu F, Gallardo W, *et al.* Efficacy and safety of once-monthly pasireotide in Cushing's disease: a 12 month clinical trial. *Lancet Diabetes Endocrinol.* 2018;6(1):17-26. [https://doi.org/10.1016/S2213-8587\(17\)30326-1](https://doi.org/10.1016/S2213-8587(17)30326-1)

173. Burman P, Edén-Engström B, Ekman B, Karlsson FA, Schwarcz E, Wahlberg J. Limited value of cabergoline in Cushing's disease: a prospective study of a 6-week treatment in 20 patients. *Eur J Endocrinol.* 2016;174(1):17-24. <https://doi.org/10.1530/EJE-15-0807>
174. Ferriere A, Cortet C, Chanson P, et al. Cabergoline for Cushing's disease: a large retrospective multicenter study. *Eur J Endocrinol.* 2017;176(3):305-314. <https://doi.org/10.1530/EJE-16-0662>
175. Pivonello R, De Martino MC, Cappabianca P, et al. The medical treatment of Cushing's disease: effectiveness of chronic treatment with the dopamine agonist cabergoline in patients unsuccessfully treated by surgery. *J Clin Endocrinol Metab.* 2009;94(1):223-230. <https://doi.org/10.1210/jc.2008-1533>
176. Chinezlu L, Vasiljevic A, Jouanneau E, et al. Expression of somatostatin receptors, SSTR2A and SSTR5, in 108 endocrine pituitary tumors using immunohistochemical detection with new specific monoclonal antibodies. *Hum Pathol.* 2014;45(1):71-77. <https://doi.org/10.1016/j.humpath.2013.08.007>
177. Beck-Peccoz P, Persani L. Medical management of thyrotropin-secreting pituitary adenomas. *Pituitary.* 2002;5(2):83-88. <https://doi.org/10.1023/A:1022360414062>
178. De Herdt C, Philipse E, De Block C. ENDOCRINE TUMOURS: thyrotropin-secreting pituitary adenoma: a structured review of 535 adult cases. *Eur J Endocrinol.* 2021;185(2):R65-r74. <https://doi.org/10.1530/EJE-21-0162>
179. Amlashi FG, Tritos NA. Thyrotropin-secreting pituitary adenomas: epidemiology, diagnosis, and management. *Endocrine.* 2016;52(3):427-440. <https://doi.org/10.1007/s12020-016-0863-3>
180. Ross DS, Burch HB, Cooper DS, et al. 2016 American thyroid association guidelines for diagnosis and management of hyperthyroidism and other causes of thyrotoxicosis. *Thyroid.* 2016;26(10):1343-1421. <https://doi.org/10.1089/thy.2016.0229>
181. Delgrange E, Sassolas G, Perrin G, Jan M, Trouillas J. Clinical and histological correlations in prolactinomas, with special reference to bromocriptine resistance. *Acta Neurochir (Wien).* 2005;147(7):751-757; discussion 757-8. <https://doi.org/10.1007/s00701-005-0498-2>
182. Ono M, Miki N, Kawamata T, et al. Prospective study of high-dose cabergoline treatment of prolactinomas in 150 patients. *J Clin Endocrinol Metab.* 2008;93(12):4721-4727. <https://doi.org/10.1210/jc.2007-2758>
183. Schöfl C, Grussendorf M, Honegger J, et al. Failure to achieve disease control in acromegaly: cause analysis by a registry-based survey. *Eur J Endocrinol.* 2015;172(4):351-356. <https://doi.org/10.1530/EJE-14-0844>
184. Luque RM, Ibáñez-Costa A, Neto LV, et al. Truncated somatostatin receptor variant sst5TMD4 confers aggressive features (proliferation, invasion and reduced octreotide response) to somatotropinomas. *Cancer Lett.* 2015;359(2):299-306. <https://doi.org/10.1016/j.canlet.2015.01.037>
185. Chiloire S, Bianchi A, Giampietro A, Pontecorvi A, Raverot G, Marinis LD. Second line treatment of acromegaly: pasireotide or pegvisomant? *Best Pract Res Clin Endocrinol Metab.* 2022;36(6):101684. <https://doi.org/10.1016/j.beem.2022.101684>
186. Ilie M-D, Tabarin A, Vasiljevic A, et al. Predictive factors of somatostatin receptor ligand response in acromegaly-A prospective study. *J Clin Endocrinol Metab.* 2022;107(11):2982-2991. <https://doi.org/10.1210/clinem/dgac512>
187. Luo M, Yu J, Tang R. Immunological signatures and predictive biomarkers for first-generation somatostatin receptor ligand resistance in acromegaly. *J Neurooncol.* 2024;167(3):415-425. <https://doi.org/10.1007/s11060-024-04620-7>
188. Kontogeorgos G, Markussis V, Thodou E, et al. Association of pathology markers with somatostatin analogue responsiveness in acromegaly. *Int J Endocrinol.* 2022;2022:8660470. <https://doi.org/10.1155/2022/8660470>
189. Marazuela M, Martínez-Hernández R, Marques-Pamies M, Biagetti B, Araujo-Castro M, Puig-Domingo M. Predictors of biochemical response to somatostatin receptor ligands in acromegaly. *Best Pract Res Clin Endocrinol Metab.* 2024;38(4):101893. <https://doi.org/10.1016/j.beem.2024.101893>
190. Daly AF, Rostomyan L, Betea D, et al. AIP-mutated acromegaly resistant to first-generation somatostatin analogs: long-term control with pasireotide LAR in two patients. *Endocr Connect.* 2019;8(4):367-377. <https://doi.org/10.1530/EC-19-0004>
191. Potorac I, Beckers A, Bonneville JF. T2-weighted MRI signal intensity as a predictor of hormonal and tumoral responses to somatostatin receptor ligands in acromegaly: a perspective. *Pituitary.* 2017;20(1):116-120. <https://doi.org/10.1007/s11102-017-0788-8>
192. Muhr C, Bergström M, Lundberg PO, et al. Malignant prolactinoma with multiple intracranial metastases studied with positron emission tomography. *Neurosurgery.* 1988;22(2):374-379. <https://doi.org/10.1227/00006123-198802000-00017>
193. Mixson AJ, Friedman TC, Katz DA, et al. Thyrotropin-secreting pituitary carcinoma. *J Clin Endocrinol Metab.* 1993;76(2):529-533. <https://doi.org/10.1210/jcem.76.2.8432799>
194. Braun LT, Vogel F, Reincke M. Long-term morbidity and mortality in patients with Cushing's syndrome. *J Neuroendocrinol.* 2022;34(8):e13113. <https://doi.org/10.1111/jne.13113>
195. Daniel E, Debono M, Caunt S, et al. A prospective longitudinal study of Pasireotide in Nelson's syndrome. *Pituitary.* 2018;21(3):247-255. <https://doi.org/10.1007/s11102-017-0853-3>
196. Greenman Y, Stern N. Paradoxical and atypical responses to pasireotide in aggressive ACTH-secreting pituitary tumors. *Pituitary.* 2016;19(6):605-611. <https://doi.org/10.1007/s11102-016-0755-9>
197. Assié G, Bahurel H, Coste J, et al. Corticotroph tumor progression after adrenalectomy in Cushing's disease: a reappraisal of Nelson's syndrome. *J Clin Endocrinol Metab.* 2007;92(1):172-179. <https://doi.org/10.1210/jc.2006-1328>
198. van der Klaauw AA, Kienitz T, Strasburger CJ, Smit JWA, Romijn JA. Malignant pituitary corticotroph adenomas: report of two cases and a comprehensive review of the literature. *Pituitary.* 2009;12(1):57-69. <https://doi.org/10.1007/s11102-007-0080-4>
199. Blevins LS Jr, Christy JH, Khajavi M, Tindall GT. Outcomes of therapy for Cushing's disease due to adrenocorticotropin-secreting pituitary macroadenomas. *J Clin Endocrinol Metab.* 1998;83(1):63-67. <https://doi.org/10.1210/jcem.83.1.4525>
200. Lim S, Shahinian H, Maya MM, Yong W, Heaney AP. Temozolomide: a novel treatment for pituitary carcinoma. *Lancet Oncol.* 2006;7(6):518-520. [https://doi.org/10.1016/S1470-2045\(06\)70728-8](https://doi.org/10.1016/S1470-2045(06)70728-8)
201. Syro LV, Uribe H, Penagos LC, et al. Antitumour effects of temozolomide in a man with a large, invasive prolactin-producing pituitary neoplasm. *Clin Endocrinol (Oxf).* 2006;65(4):552-553. <https://doi.org/10.1111/j.1365-2265.2006.02653.x>
202. Fadul CE, Kominsky AL, Meyer LP, et al. Long-term response of pituitary carcinoma to temozolomide. Report of two cases. *J Neurosurg.* 2006;105(4):621-626. <https://doi.org/10.3171/jns.2006.105.4.621>
203. Das L, Gupta N, Dutta P, et al. Early initiation of temozolomide therapy may improve response in aggressive pituitary adenomas. *Front Endocrinol (Lausanne).* 2021;12:774686. <https://doi.org/10.3389/fendo.2021.774686>
204. Bengtsson D, Schröder HD, Berinder K, et al. Tumoral MGMT content predicts survival in patients with aggressive pituitary tumors and pituitary carcinomas given treatment with temozolomide. *Endocrine.* 2018;62(3):737-739. <https://doi.org/10.1007/s12020-018-1751-9>
205. McCormack AI, Wass JA, Grossman AB. Aggressive pituitary tumours: the role of temozolomide and the assessment of MGMT status. *Eur J Clin Invest.* 2011;41(10):1133-1148. <https://doi.org/10.1111/j.1365-2362.2011.02520.x>
206. Bengtsson D, Joost P, Aravidis C, et al. Corticotroph pituitary carcinoma in a patient with lynch syndrome (LS) and pituitary tumors in a nationwide LS cohort. *J Clin Endocrinol Metab.* 2017;102(11):3928-3932. <https://doi.org/10.1210/jc.2017-01401>
207. Nguyen SA, Stechishin ODM, Luchman HA et al. Novel MSH6 mutations in treatment-naïve glioblastoma and anaplastic

- oligodendroglioma contribute to temozolomide resistance independently of MGMT promoter methylation. *Clin Cancer Res*. 2014;20(18):4894-4903. <https://doi.org/10.1158/1078-0432.CCR-13-1856>
208. Lu Y, Zhao Z, Wang J, *et al.* Safety and efficacy of combining capecitabine and temozolomide (CAPTEM) to treat advanced neuroendocrine neoplasms: a meta-analysis. *Medicine (Baltimore)*. 2018;97(41):e12784. <https://doi.org/10.1097/MD.00000000000012784>
 209. Bongiovanni A, Liverani C, Foca F, *et al.* Temozolomide alone or combined with capecitabine for the treatment of metastatic neuroendocrine neoplasia: a “Real-World” data analysis. *Neuroendocrinology*. 2021;111(9):895-906. <https://doi.org/10.1159/000513218>
 210. Rotman LE, Vaughan TB, Hackney JR, Riley KO. Long-term survival after transformation of an adrenocorticotrophic hormone-secreting pituitary macroadenoma to a silent corticotroph pituitary carcinoma. *World Neurosurg*. 2019;122:417-423. <https://doi.org/10.1016/j.wneu.2018.11.011>
 211. Touma W, Hoostal S, Peterson RA, Wiernik A, SantaCruz KS, Lou E. Successful treatment of pituitary carcinoma with concurrent radiation, temozolomide, and bevacizumab after resection. *J Clin Neurosci*. 2017;41:75-77. <https://doi.org/10.1016/j.jocn.2017.02.052>
 212. Wang Y, He Q, Meng X, *et al.* Apatinib (YN968D1) and temozolomide in recurrent invasive pituitary adenoma: case report and literature review. *World Neurosurg*. 2019;124:319-322. <https://doi.org/10.1016/j.wneu.2018.12.174>
 213. Dutta P, Reddy KS, Rai A, *et al.* Surgery, octreotide, temozolomide, bevacizumab, radiotherapy, and pegvisomant treatment of an aip mutation[?]positive child. *J Clin Endocrinol Metab*. 2019;104(8):3539-3544. <https://doi.org/10.1210/jc.2019-00432>
 214. Gilbert MR, Wang M, Aldape KD, *et al.* Dose-dense temozolomide for newly diagnosed glioblastoma: a randomized phase III clinical trial. *J Clin Oncol*. 2013;31(32):4085-4091. <https://doi.org/10.1200/JCO.2013.49.6968>
 215. Kil WJ, Cerna D, Burgan WE, *et al.* In vitro and in vivo radiosensitization induced by the DNA methylating agent temozolomide. *Clin Cancer Res*. 2008;14(3):931-938. <https://doi.org/10.1158/1078-0432.CCR-07-1856>
 216. Carlson BL, Grogan PT, Mladek AC, *et al.* Radiosensitizing effects of temozolomide observed in vivo only in a subset of O6-methylguanine-DNA methyltransferase methylated glioblastoma multiforme xenografts. *Int J Radiat Oncol Biol Phys*. 2009;75(1):212-219. <https://doi.org/10.1016/j.ijrobp.2009.04.026>
 217. Cui J, Shen J, Ru X, *et al.* A retrospective trail investigating temozolomide neoadjuvant chemotherapy combined with radiotherapy in low-grade pituitary tumors. *J Oncol*. 2022;2022:4618664. <https://doi.org/10.1155/2022/4618664>
 218. Raverot G, Sturm N, de Fraipont F, *et al.* Temozolomide treatment in aggressive pituitary tumors and pituitary carcinomas: a French multicenter experience. *J Clin Endocrinol Metab*. 2010;95(10):4592-4599. <https://doi.org/10.1210/jc.2010-0644>
 219. Danson SJ, Middleton MR. Temozolomide: a novel oral alkylating agent. *Expert Rev Anticancer Ther*. 2001;1(1):13-19. <https://doi.org/10.1586/14737140.1.1.13>
 220. Ekeblad S, Sundin A, Janson ET, *et al.* Temozolomide as monotherapy is effective in treatment of advanced malignant neuroendocrine tumors. *Clin Cancer Res*. 2007;13(10):2986-2991. <https://doi.org/10.1158/1078-0432.CCR-06-2053>
 221. Park AK, Waheed A, Forst DA, Al-Samkari H. Characterization and prognosis of temozolomide-induced aplastic anemia in patients with central nervous system malignancies. *Neuro Oncol*. 2022;24(6):964-973. <https://doi.org/10.1093/neuonc/noab240>
 222. Balakrishnan A, Ledford R, Jaglal M. Temozolomide-induced biliary ductopenia: a case report. *J Med Case Rep*. 2016;10(1):33. <https://doi.org/10.1186/s13256-016-0804-z>
 223. Bush ZM, Longtine JA, Cunningham T, *et al.* Temozolomide treatment for aggressive pituitary tumors: correlation of clinical outcome with O(6)-methylguanine methyltransferase (MGMT) promoter methylation and expression. *J Clin Endocrinol Metab*. 2010;95(11):E280-E290. <https://doi.org/10.1210/jc.2010-0441>
 224. Guilleminault L, Carré P, Diot P. Hypersensitivity pneumonitis associated with temozolomide. *Eur Respir J*. 2009;34(2):526. <https://doi.org/10.1183/09031936.00065909>
 225. Sarma N. Stevens-Johnson syndrome and toxic epidermal necrolysis overlap due to oral temozolomide and cranial radiotherapy. *Am J Clin Dermatol*. 2009;10(4):264-267. <https://doi.org/10.2165/00128071-200910040-00007>
 226. Grieco A, Tafuri MA, Biolato M, *et al.* Severe cholestatic hepatitis due to temozolomide: an adverse drug effect to keep in mind. Case report and review of literature. *Medicine (Baltimore)*. 2015;94(12):e476. <https://doi.org/10.1097/MD.0000000000000476>
 227. Morton LM, Dores GM, Schonfeld SJ, *et al.* Association of chemotherapy for solid tumors with development of therapy-related myelodysplastic syndrome or acute myeloid leukemia in the modern era. *JAMA Oncol*. 2019;5(3):318-325. <https://doi.org/10.1001/jamaoncol.2018.5625>
 228. Park R, Amin M, Trikalinos NA. Temozolomide duration and secondary hematological neoplasms: a literature review and implications for patients with neuroendocrine neoplasms. *J Neuroendocrinol*. 2022;34(7):e13178. <https://doi.org/10.1111/jne.13178>
 229. Lin AL, Geer EB, Lala N, *et al.* The treatment of aggressive prolactinomas with everolimus. *Pituitary*. 2023;26(4):474-481. <https://doi.org/10.1007/s11102-023-01340-5>
 230. Goerig NL, Frey B, Korn K, *et al.* Early mortality of brain cancer patients and its connection to cytomegalovirus reactivation during radiochemotherapy. *Clin Cancer Res*. 2020;26(13):3259-3270. <https://doi.org/10.1158/1078-0432.CCR-19-3195>
 231. Climans SA, Grunfeld E, Mason WP, Chan KKW. Effectiveness and safety of pneumocystis pneumonia prophylaxis for patients receiving temozolomide chemoradiotherapy. *Neuro Oncol*. 2022;24(10):1738-1748. <https://doi.org/10.1093/neuonc/noac072>
 232. Neyns B, Tosoni A, Hwu W-J, Reardon DA. Dose-dense temozolomide regimens: antitumor activity, toxicity, and immunomodulatory effects. *Cancer*. 2010;116(12):2868-2877. <https://doi.org/10.1002/cncr.25035>
 233. Mirimanoff R-O, Gorlia T, Mason W, *et al.* Radiotherapy and temozolomide for newly diagnosed glioblastoma: recursive partitioning analysis of the EORTC 26981/22981-NCIC CE3 phase III randomized trial. *J Clin Oncol*. 2006;24(16):2563-2569. <https://doi.org/10.1200/JCO.2005.04.5963>
 234. Barbagallo GM, Paratore S, Caltabiano R, *et al.* Long-term therapy with temozolomide is a feasible option for newly diagnosed glioblastoma: a single-institution experience with as many as 101 temozolomide cycles. *Neurosurg Focus*. 2014;37(6):E4. <https://doi.org/10.3171/2014.9.FOCUS14502>
 235. Padovan M, Cerretti G, Caccese M, *et al.* Knowing when to discontinue Temozolomide therapy in responding aggressive pituitary tumors and carcinomas: a systematic review and Padua (Italy) case series. *Expert Rev Endocrinol Metab*. 2023;18(2):181-198. <https://doi.org/10.1080/17446651.2023.2185221>
 236. Cristescu R, Mogg R, Ayers M, *et al.* Pan-tumor genomic biomarkers for PD-1 checkpoint blockade-based immunotherapy. *Science*. 2018;362(6411):eaar3593. <https://doi.org/10.1126/science.aar3593>
 237. Malone ER, Oliva M, Sabatini PJB, Stockley TL, Siu LL. Molecular profiling for precision cancer therapies. *Genome Med*. 2020;12(1):8. <https://doi.org/10.1186/s13073-019-0703-1>
 238. Massard C, Michiels S, Féré C, *et al.* High-throughput genomics and clinical outcome in hard-to-treat advanced cancers: results of the MOSCATO 01 trial. *Cancer Discov*. 2017;7(6):586-595. <https://doi.org/10.1158/2159-8290.CD-16-1396>
 239. Stockley TL, Oza AM, Berman HK, *et al.* Molecular profiling of advanced solid tumors and patient outcomes with genotype-

- matched clinical trials: the Princess Margaret IMPACT/COMPACT trial. *Genome Med.* 2016;8(1):109. <https://doi.org/10.1186/s13073-016-0364-2>
240. Meric-Bernstam F, Brusco L, Shaw K, *et al.* Feasibility of large-scale genomic testing to facilitate enrollment onto genomically matched clinical trials. *J Clin Oncol.* 2015;33(25):2753-2762. <https://doi.org/10.1200/JCO.2014.60.4165>
 241. Robert C. A decade of immune-checkpoint inhibitors in cancer therapy. *Nat Commun.* 2020;11(1):3801. <https://doi.org/10.1038/s41467-020-17670-y>
 242. Martins F, Sofiya L, Sykietis GP, *et al.* Adverse effects of immune-checkpoint inhibitors: epidemiology, management and surveillance. *Nat Rev Clin Oncol.* 2019;16(9):563-580. <https://doi.org/10.1038/s41571-019-0218-0>
 243. Husebye ES, Castinetti F, Criseno S, *et al.* Endocrine-related adverse conditions in patients receiving immune checkpoint inhibition: an ESE clinical practice guideline. *Eur J Endocrinol.* 2022;187(6):G1-g21. <https://doi.org/10.1530/EJE-22-0689>
 244. Ramos-Casals M, Brahmer JR, Callahan MK, *et al.* Immune-related adverse events of checkpoint inhibitors. *Nat Rev Dis Primers.* 2020;6(1):38. <https://doi.org/10.1038/s41572-020-0160-6>
 245. Shah S, Manzoor S, Rothman Y, *et al.* Complete response of a patient with a mismatch repair deficient aggressive pituitary adenoma to immune checkpoint inhibitor therapy: a case report. *Neurosurgery.* 2022;91(2):e51-e56. <https://doi.org/10.1227/neu.0000000000002024>
 246. Duhamel C, Ilie MD, Salle H, *et al.* Immunotherapy in corticotroph and lactotroph aggressive tumors and carcinomas: two case reports and a review of the literature. *J Pers Med.* 2020;10(3):88. <https://doi.org/10.3390/jpm10030088>
 247. Lamb LS, Sim HW, McCormack AI. Exploring the role of novel medical therapies for aggressive pituitary tumors: a review of the literature-“are we there yet?”. *Cancers (Basel).* 2020;12(2):308. <https://doi.org/10.3390/cancers12020308>
 248. Sol B, de Filette JMK, Awada G, *et al.* Immune checkpoint inhibitor therapy for ACTH-secreting pituitary carcinoma: a new emerging treatment? *Eur J Endocrinol.* 2021;184(1):K1-K5. <https://doi.org/10.1530/EJE-20-0151>
 249. Goichot B, Taquet M-C, Baltzinger P, *et al.* Should pituitary carcinoma be treated using a NET-like approach? A case of complete remission of a metastatic malignant prolactinoma with multimodal therapy including immunotherapy. *Clin Endocrinol (Oxf).* 2023;98(4):633-637. <https://doi.org/10.1111/cen.14645>
 250. Feola T, Carbonara F, Verrico M, *et al.* Immunotherapy for aggressive and metastatic pituitary neuroendocrine tumors (PitNETs): state-of-the art. *Cancers (Basel).* 2022;14(17):4093. <https://doi.org/10.3390/cancers14174093>
 251. Caccese M, Barbot M, Ceccato F, *et al.* Rapid disease progression in patient with mismatch-repair deficiency pituitary ACTH-secreting adenoma treated with checkpoint inhibitor pembrolizumab. *Anticancer Drugs.* 2020;31(2):199-204. <https://doi.org/10.1097/CAD.0000000000000856>
 252. DE Alcubierre D, Carretti AL, Ducray F, Jouanneau E, Raverot G, Ilie MD. Aggressive pituitary tumors and carcinomas: medical treatment beyond temozolomide. *Minerva Endocrinol (Torino).* 2024;49(3):321-334. <https://doi.org/10.23736/S2724-6507.23.04058-7>
 253. Lin AL, Rudneva V, Newton A, *et al.* Immune checkpoint inhibitor therapy for aggressive pituitary neuroendocrine tumors. *J Clin Endocrinol Metab.* 2025;dgaf178. <https://doi.org/10.1210/clinem/dgaf178>
 254. Seymour L, Bogaerts J, Perrone A, *et al.* iRECIST: guidelines for response criteria for use in trials testing immunotherapeutics. *Lancet Oncol.* 2017;18(3):e143-e152. [https://doi.org/10.1016/S1470-2045\(17\)30074-8](https://doi.org/10.1016/S1470-2045(17)30074-8)
 255. Hodi FS, Ballinger M, Lyons B, *et al.* Immune-modified response evaluation criteria in solid tumors (imRECIST): refining guidelines to assess the clinical benefit of cancer immunotherapy. *J Clin Oncol.* 2018;36(9):850-858. <https://doi.org/10.1200/JCO.2017.75.1644>
 256. Ilie M-D, De Alcubierre D, Carretti AL, Jouanneau E, Raverot G. Therapeutic targeting of the pituitary tumor microenvironment. *Pharmacol Ther.* 2023;250:108506. <https://doi.org/10.1016/j.pharmthera.2023.108506>
 257. Le DT, Uram JN, Wang H, *et al.* PD-1 blockade in tumors with mismatch-repair deficiency. *N Engl J Med.* 2015;372(26):2509-2520. <https://doi.org/10.1056/NEJMoa1500596>
 258. Maio M, Ascierto PA, Manzyuk L, *et al.* Pembrolizumab in microsatellite instability high or mismatch repair deficient cancers: updated analysis from the phase II KEYNOTE-158 study. *Ann Oncol.* 2022;33(9):929-938. <https://doi.org/10.1016/j.annonc.2022.05.519>
 259. Le DT, Durham JN, Smith KN, *et al.* Mismatch repair deficiency predicts response of solid tumors to PD-1 blockade. *Science.* 2017;357(6349):409-413. <https://doi.org/10.1126/science.aan6733>
 260. Chung HC, Ros W, Delord J-P, *et al.* Efficacy and safety of pembrolizumab in previously treated advanced cervical cancer: results from the phase II KEYNOTE-158 study. *J Clin Oncol.* 2019;37(17):1470-1478. <https://doi.org/10.1200/JCO.18.01265>
 261. Lloyd RV, Scheithauer BW, Kuroki T, Vidal S, Kovacs K, Stefaneanu L. Vascular endothelial growth factor (VEGF) expression in human pituitary adenomas and carcinomas. *Endocr Pathol.* 1999;10(3):229-235. <https://doi.org/10.1007/BF02738884>
 262. Alshaikh OM, Asa SL, Mete O, Ezzat S. An institutional experience of tumor progression to pituitary carcinoma in a 15-year cohort of 1055 consecutive pituitary neuroendocrine tumors. *Endocr Pathol.* 2019;30(2):118-127. <https://doi.org/10.1007/s12022-019-9568-5>
 263. Dworakowska D, Grossman AB. The pathophysiology of pituitary adenomas. *Best Pract Res Clin Endocrinol Metab.* 2009;23(5):525-541. <https://doi.org/10.1016/j.beem.2009.05.004>
 264. Zhang D, Way JS, Zhang X, *et al.* Effect of everolimus in treatment of aggressive prolactin-secreting pituitary adenomas. *J Clin Endocrinol Metab.* 2019;104(6):1929-1936. <https://doi.org/10.1210/je.2018-02461>
 265. Donovan LE, Arnal AV, Wang S-H, Odia Y. Widely metastatic atypical pituitary adenoma with mTOR pathway STK11(F298L) mutation treated with everolimus therapy. *CNS Oncol.* 2016;5(4):203-209. <https://doi.org/10.2217/cns-2016-0011>
 266. Jouanneau E, Wierinckx A, Ducray F, *et al.* New targeted therapies in pituitary carcinoma resistant to temozolomide. *Pituitary.* 2012;15(1):37-43. <https://doi.org/10.1007/s11102-011-0341-0>
 267. Lamb LS, Sim HW, McCormack AI. Case report: a case of pituitary carcinoma treated with sequential dual immunotherapy and vascular endothelial growth factor inhibition therapy. *Front Endocrinol (Lausanne).* 2020;11:576027. <https://doi.org/10.3389/fendo.2020.576027>
 268. Cooper O, Bonert VS, Rudnick J, *et al.* EGFR/ErbB2-targeting lapatinib therapy for aggressive prolactinomas. *J Clin Endocrinol Metab.* 2021;106(2):e917-e925. <https://doi.org/10.1210/clinem/dgaa805>
 269. Cooper O, Mamelak A, Bannykh S, *et al.* Prolactinoma ErbB receptor expression and targeted therapy for aggressive tumors. *Endocrine.* 2014;46(2):318-327. <https://doi.org/10.1007/s12020-013-0093-x>
 270. Kuyumcu S, Özkan ZG, Sanli Y, *et al.* Physiological and tumoral uptake of (68)Ga-DOTATATE: standardized uptake values and challenges in interpretation. *Ann Nucl Med.* 2013;27(6):538-545. <https://doi.org/10.1007/s12149-013-0718-4>
 271. Xiao J, Zhu Z, Zhong D, Ma W, Wang R. Improvement in diagnosis of metastatic pituitary carcinoma by 68Ga DOTATATE PET/CT. *Clin Nucl Med.* 2015;40(2):e129-e131. <https://doi.org/10.1097/RLU.0000000000000462>
 272. Imhof A, Brunner P, Marincek N, *et al.* Response, survival, and long-term toxicity after therapy with the radiolabeled

- somatostatin analogue [90Y-DOTA]-TOC in metastasized neuroendocrine cancers. *J Clin Oncol*. 2011;29(17):2416-2423. <https://doi.org/10.1200/JCO.2010.33.7873>
273. Goglia U, Ferone D, Sidoti M, *et al.* Treatment of a pituitary metastasis from a neuroendocrine tumour: case report and literature review. *Pituitary*. 2008;11(1):93-102. <https://doi.org/10.1007/s11102-007-0038-6>
 274. Priola SM, Esposito Felice, Cannavò S, *et al.* Aggressive pituitary adenomas: the dark side of the moon. *World Neurosurg*. 2017;97:140-155. <https://doi.org/10.1016/j.wneu.2016.09.092>
 275. Giuffrida G, Ferraù F, Laudicella R, *et al.* Peptide receptor radionuclide therapy for aggressive pituitary tumors: a monocentric experience. *Endocr Connect*. 2019;8(5):528-535. <https://doi.org/10.1530/EC-19-0065>
 276. Waligórska-Stachura J, Gut P, Sawicka-Gutaj N, *et al.* Growth hormone-secreting macroadenoma of the pituitary gland successfully treated with the radiolabeled somatostatin analog (90Y)-DOTATATE: case report. *J Neurosurg*. 2016;125(2):346-349. <https://doi.org/10.3171/2015.6.JNS15363>
 277. Novruzov F, Aliyev JA, Jaunmuktane Z, Bomanji JB, Kayani I. The use of (68)Ga DOTATATE PET/CT for diagnostic assessment and monitoring of (177)Lu DOTATATE therapy in pituitary carcinoma. *Clin Nucl Med*. 2015;40(1):47-49. <https://doi.org/10.1097/RLU.0000000000000589>
 278. Maclean J, Aldridge M, Bomanji J, Short S, Fersht N. Peptide receptor radionuclide therapy for aggressive atypical pituitary adenoma/carcinoma: variable clinical response in preliminary evaluation. *Pituitary*. 2014;17(6):530-538. <https://doi.org/10.1007/s11102-013-0540-y>
 279. Komor J, Reubi JC, Christ ER. Peptide receptor radionuclide therapy in a patient with disabling non-functioning pituitary adenoma. *Pituitary*. 2014;17(3):227-231. <https://doi.org/10.1007/s11102-013-0494-0>
 280. Assadi M, Nemati R, Shooli H, *et al.* An aggressive functioning pituitary adenoma treated with peptide receptor radionuclide therapy. *Eur J Nucl Med Mol Imaging*. 2020;47(4):1015-1016. <https://doi.org/10.1007/s00259-019-04578-z>
 281. Kovács GL, Góth M, Rotondo F, *et al.* ACTH-secreting Croucher cell carcinoma of the pituitary. *Eur J Clin Invest*. 2013;43(1):20-26. <https://doi.org/10.1111/eci.12010>
 282. Kwekkeboom DJ, Krenning EP. Peptide receptor radionuclide therapy in the treatment of neuroendocrine tumors. *Hematol Oncol Clin North Am*. 2016;30(1):179-191. <https://doi.org/10.1016/j.hoc.2015.09.009>
 283. Severi S, Grassi I, Bongiovanni A, *et al.* Peptide receptor radionuclide therapy in advanced refractory meningiomas: efficacy and toxicity in a long follow-up. *J Nucl Med*. 2024;65(9):1409-1415. <https://doi.org/10.2967/jnumed.123.266956>
 284. Cremonesi M, Ferrari M, Botta F, *et al.* Planning combined treatments of external beam radiation therapy and molecular radiotherapy. *Cancer Biother Radiopharm*. 2014;29(6):227-237. <https://doi.org/10.1089/cbr.2014.1607>
 285. Abbott EM, Falzone N, Lenzo N, Vallis KA. Combining external beam radiation and radionuclide therapies: rationale, radiobiology, results and roadblocks. *Clin Oncol (R Coll Radiol)*. 2021;33(11):735-743. <https://doi.org/10.1016/j.clon.2021.09.004>
 286. Grkovski M, O'Donoghue JA, Imber BS, *et al.* Lesion dosimetry for [(177)Lu]lu-PSMA-617 radiopharmaceutical therapy combined with stereotactic body radiotherapy in patients with oligometastatic castration-sensitive prostate cancer. *J Nucl Med*. 2023;64(11):1779-1787. <https://doi.org/10.2967/jnumed.123.265763>
 287. Kaltsas GA, Mukherjee JJ, Plowman PN, Monson JP, Grossman AB, Besser GM. The role of cytotoxic chemotherapy in the management of aggressive and malignant pituitary tumors. *J Clin Endocrinol Metab*. 1998;83(12):4233-4238. <https://doi.org/10.1210/jcem.83.12.5300>
 288. Landman RE, Horwith M, Peterson RE, Khandji AG, Wardlaw SL. Long-term survival with ACTH-secreting carcinoma of the pituitary: a case report and review of the literature. *J Clin Endocrinol Metab*. 2002;87(7):3084-3089. <https://doi.org/10.1210/jcem.87.7.8667>
 289. Go JL, Rajamohan AG. Imaging of the sella and parasellar region. *Radiol Clin North Am*. 2017;55(1):83-101. <https://doi.org/10.1016/j.rcl.2016.09.002>
 290. Conficoni A, Feraco P, Mazzatenta D, *et al.* Biomarkers of pituitary macroadenomas aggressive behaviour: a conventional MRI and DWI 3T study. *Br J Radiol*. 2020;93(1113):20200321. <https://doi.org/10.1259/bjr.20200321>
 291. MacFarlane J, Huynh KA, Powlson AS, *et al.* Novel imaging techniques in refractory pituitary adenomas. *Pituitary*. 2023;26(3):288-292. <https://doi.org/10.1007/s11102-023-01304-9>
 292. Tang BNT, Levivier M, Heures M, *et al.* 11C-methionine PET for the diagnosis and management of recurrent pituitary adenomas. *Eur J Nucl Med Mol Imaging*. 2006;33(2):169-178. <https://doi.org/10.1007/s00259-005-1882-0>
 293. Haberbosch L, MacFarlane J, Koulouri O, *et al.* Real-world experience with 11C-methionine positron emission tomography in the management of acromegaly. *Eur J Endocrinol*. 2024;190(4):307-313. <https://doi.org/10.1093/ejendo/lvae028>
 294. González-Virla B, Vargas-Ortega G, Romero-Gameros CA. Radiotherapy and mortality in pituitary adenomas. *Arch Med Res*. 2023;54(8):102900. <https://doi.org/10.1016/j.arcmed.2023.102900>
 295. Pernicone PJ, Scheithauer BW, Sebo TJ, *et al.* Pituitary carcinoma: a clinicopathologic study of 15 cases. *Cancer*. 1997;79(4):804-812. [https://doi.org/10.1002/\(sici\)1097-0142\(19970215\)79:4<804::aid-cnrcr18>3.0.co;2-3](https://doi.org/10.1002/(sici)1097-0142(19970215)79:4<804::aid-cnrcr18>3.0.co;2-3)
 296. Salenave S, Ancelle D, Bahougue T, *et al.* Macroprolactinomas in children and adolescents: factors associated with the response to treatment in 77 patients. *J Clin Endocrinol Metab*. 2015;100(3):1177-1186. <https://doi.org/10.1210/jc.2014-3670>
 297. Cannavò S, Venturino M, Curtò L, *et al.* Clinical presentation and outcome of pituitary adenomas in teenagers. *Clin Endocrinol (Oxf)*. 2003;58(4):519-527. <https://doi.org/10.1046/j.1365-2265.2003.01748.x>
 298. Korbonits M, Blair JC, Boguslawska A, *et al.* Consensus guideline for the diagnosis and management of pituitary adenomas in childhood and adolescence: part 2, specific diseases. *Nat Rev Endocrinol*. 2024;20(5):290-309. <https://doi.org/10.1038/s41574-023-00949-7>
 299. Guzel A, Tatli M, Senturk S, Guzel E, Cayli SR, Sav A. Pituitary carcinoma presenting with multiple metastases: case report. *J Child Neurol*. 2008;23(12):1467-1471. <https://doi.org/10.1177/0883073808319078>
 300. Whitelaw BC, Dworakowska D, Thomas NW, *et al.* Temozolomide in the management of dopamine agonist-resistant prolactinomas. *Clin Endocrinol (Oxf)*. 2012;76(6):877-886. <https://doi.org/10.1111/j.1365-2265.2012.04373.x>
 301. Felker J, Patterson B, Wrubel D, Janss A. Successful treatment of a child with a prolactin secreting macroadenoma with temozolomide. *J Pediatr Endocrinol Metab*. 2016;29(12):1413-1415. <https://doi.org/10.1515/jpem-2016-0159>
 302. Robenshtok E, Benbassat CA, Hirsch D, *et al.* Clinical course and outcome of nonfunctioning pituitary adenomas in the elderly compared with younger age groups. *Endocr Pract*. 2014;20(2):159-164. <https://doi.org/10.4158/EP13182.OR>
 303. Kurosaki M, Saeger W, Lüdecke DK. Pituitary tumors in the elderly. *Pathol Res Pract*. 2001;197(7):493-497. <https://doi.org/10.1078/0344-0338-00117>
 304. Yunoue S, Tokimura H, Tominaga A, *et al.* Transsphenoidal surgical treatment of pituitary adenomas in patients aged 80 years or older. *Neurosurg Rev*. 2014;37(2):269-276; discussion 276-7. <https://doi.org/10.1007/s10143-013-0509-3>
 305. Minniti G, Esposito V, Piccirilli M, Fratticci A, Santoro A, Jaffrain-Rea M-L. Diagnosis and management of pituitary tumors in the elderly: a review based on personal experience and evidence of literature. *Eur J Endocrinol*. 2005;153(6):723-735. <https://doi.org/10.1530/eje.1.02030>

306. Liu J, Li C, Xiao Q, *et al.* Comparison of pituitary adenomas in elderly and younger adults: clinical characteristics, surgical outcomes, and prognosis. *J Am Geriatr Soc.* 2015;63(9):1924-1930. <https://doi.org/10.1111/jgs.13590>
307. Seltzer J, Carmichael JD, Commings D, *et al.* Prolactin-secreting pituitary carcinoma with dural metastasis: diagnosis, treatment, and future directions. *World Neurosurg.* 2016;91:676.e23-8. <https://doi.org/10.1016/j.wneu.2016.04.112>
308. Grandidge C, Hall A, Kitchen N. Secreting follicle-stimulating hormone pituitary carcinoma with cervical metastasis. *World Neurosurg.* 2016;93:490.e13-6. <https://doi.org/10.1016/j.wneu.2016.05.095>
309. Meistrich ML. Male gonadal toxicity. *Pediatr Blood Cancer.* 2009;53(2):261-266. <https://doi.org/10.1002/pbc.22004>
310. Meirou D, Biederman H, Anderson RA, Wallace WHB. Toxicity of chemotherapy and radiation on female reproduction. *Clin Obstet Gynecol.* 2010;53(4):727-739. <https://doi.org/10.1097/GRF.0b013e3181f96b54>
311. Stone JB, Kelvin JF, DeAngelis LM. Fertility preservation in primary brain tumor patients. *Neurooncol Pract.* 2017;4(1):40-45. <https://doi.org/10.1093/nop/npw005>
312. Lee SJ, Schover LR, Partridge AH, *et al.* American Society of Clinical Oncology recommendations on fertility preservation in cancer patients. *J Clin Oncol.* 2006;24(18):2917-2931. <https://doi.org/10.1200/JCO.2006.06.5888>
313. Araujo PB, Vieira Neto L, Gadelha MR. Pituitary tumor management in pregnancy. *Endocrinol Metab Clin North Am.* 2015;44(1):181-197. <https://doi.org/10.1016/j.ecl.2014.10.015>
314. Luger A, Broersen LHA, Biermasz NR, *et al.* ESE Clinical Practice Guideline on functioning and nonfunctioning pituitary adenomas in pregnancy. *Eur J Endocrinol.* 2021;185(3):G1-g33. <https://doi.org/10.1530/EJE-21-0462>
315. Jornayvaz FR, Assie G, Bienvenu-Perrard M, *et al.* Pregnancy does not accelerate corticotroph tumor progression in Nelson's syndrome. *J Clin Endocrinol Metab.* 2011;96(4):E658-E662. <https://doi.org/10.1210/jc.2010-2235>
316. Molitch ME. Endocrinology in pregnancy: management of the pregnant patient with a prolactinoma. *Eur J Endocrinol.* 2015;172(5):R205-R213. <https://doi.org/10.1530/EJE-14-0848>
317. Guo F, Wang G, Wang F, Xu D, Liu X. Identification of novel genes involved in the pathogenesis of an ACTH-secreting pituitary carcinoma: a case report and literature review. *Front Oncol.* 2018;8:510. <https://doi.org/10.3389/fonc.2018.00510>
318. Jotanovic J, Boldt HB, Burton M, *et al.* Genome-wide methylation profiling differentiates benign from aggressive and metastatic pituitary neuroendocrine tumors. *Acta Neuropathol.* 2024;148(1):68. <https://doi.org/10.1007/s00401-024-02836-5>