



Oxygen-Enhanced MRI Detects Incidence, Onset, and Heterogeneity of Radiation-Induced Hypoxia Modification in HPV-Associated Oropharyngeal Cancer

Michael J. Dubec^{1,2}, James Price³, Michael Berks¹, John Gaffney³, Ross A. Little¹, Nuria Porta⁴, Nivetha Sridharan⁴, Anubhav Datta^{1,5}, Damien J. McHugh^{1,2}, Christina J. Hague³, Susan Cheung¹, Prakash Manoharan⁵, Marcel van Herk¹, Ananya Choudhury^{1,3}, Julian C. Matthews⁶, Geoff J.M. Parker^{7,8}, David L. Buckley^{2,9}, Kevin J. Harrington¹⁰, Andrew McPartlin^{3,11}, and James P.B. O'Connor^{1,5,10}

ABSTRACT

Purpose: Hypoxia mediates treatment resistance in solid tumors. We evaluated if oxygen-enhanced MRI-derived hypoxic volume (HV_{MRI}) is repeatable and can detect radiotherapy-induced hypoxia modification in human papillomavirus-associated oropharyngeal head and neck squamous cell cancer.

Experimental Design: A total of 27 patients were recruited prospectively between March 2021 and January 2024. HV_{MRI} was measured in primary and nodal tumors prior to standard-of-care (chemo)radiotherapy and then at weeks 2 and 4 (W2 and W4) into therapy. Two pretreatment scans assessed biomarker within-subject coefficient of variation and repeatability coefficient (RC). Cohort treatment response was measured using mixed-effects modeling. Responding lesions were identified by comparing HV_{MRI} change with RC limits of agreement.

Results: Oxygen-enhanced MRI identified hypoxia in all lesions. The HV_{MRI} within-subject coefficient of variation was

24.6%, and RC limits of agreement were −45.7% to 84.1%. A cohort median pretreatment HV_{MRI} of 11.3 cm³ reduced to 6.9 cm³ at W2 and 5.9 cm³ at W4 (both $P < 0.001$). HV_{MRI} was reduced in 54.5% of individual lesions by W2 and in 88.2% by W4. All lesions with W2 hypoxia reduction showed persistent modification at W4. HV_{MRI} reduced in some lesions that showed no overall volume change. Hypoxia modification was discordant between primary and nodal tumors in 50.0% of patients.

Conclusions: Radiation-induced hypoxia modification can occur as early as W2, but onset varies between patients and was not necessarily associated with overall size change. Half of all patients had discordant changes in primary and nodal tumors. These findings have implications for patient selection and timing of dose de-escalation strategies in human papillomavirus-associated oropharyngeal carcinoma.

See related commentary by Mason, p. 5503

Introduction

Hypoxia is a feature of nearly all solid tumors, including head and neck squamous cell carcinoma (HNSCC; ref. 1). The presence and

extent of hypoxia indicate both poor prognosis and resistance to radiotherapy (2), chemotherapy (3), targeted therapies, and immunotherapy (4). Imaging can be used to identify whether patients have hypoxic tumors prior to therapy and to quantify the extent, spatial, and temporal variation of hypoxia (5). This has the potential to assist adaptive radiotherapy. Specifically, there is evidence that identifying hypoxia modification early in therapy can guide dose de-escalation in patients with human papillomavirus (HPV)-associated oropharyngeal carcinoma (6–8) to reduce normal tissue toxicity, or dose escalation in patients with HNSCC with persistent hypoxic subregions (9).

Questions remain over when and how imaging should be used to assist management of patients with HNSCC with tumor hypoxia. PET data from patients with HNSCC have shown that high pretreatment hypoxic volume indicates an increased risk of treatment failure (10). Furthermore, because imaging can monitor serial evolution of hypoxia during treatment, multiple independent PET studies have reported that persistence of hypoxic subvolumes during chemoradiotherapy at 1 to 5 weeks may be most predictive of treatment failure (11–13) in patients with a variety of HNSCC subtypes, including HPV-associated oropharyngeal carcinoma. Persistence of hypoxia following 1 week of chemoradiotherapy has been shown to occur in up to 50% of patients with HPV-associated oropharyngeal carcinoma in studies using PET hypoxia imaging (7).

These data suggest that hypoxic volume may be a more useful clinical biomarker than hypoxic fraction, which is the favored biomarker used in preclinical studies (14), and may assist in future adaptive radiotherapy strategies. However, few studies have

¹Division of Cancer Sciences, University of Manchester, Manchester, United Kingdom. ²Christie Medical Physics and Engineering, The Christie NHS Foundation Trust, Manchester, United Kingdom. ³Clinical Oncology, The Christie NHS Foundation Trust, Manchester, United Kingdom. ⁴Clinical Trials and Statistics Unit, The Institute of Cancer Research, London, United Kingdom. ⁵Radiology Department, The Christie NHS Foundation Trust, Manchester, United Kingdom. ⁶Division of Psychology, Communication and Human Neuroscience, University of Manchester, Manchester, United Kingdom. ⁷Bioxydyn Ltd, Manchester, United Kingdom. ⁸Centre for Medical Image Computing, Department of Medical Physics and Biomedical Engineering, University College London, London, United Kingdom. ⁹Biomedical Imaging, University of Leeds, Leeds, United Kingdom. ¹⁰Division of Radiotherapy and Imaging, The Institute of Cancer Research, London, United Kingdom. ¹¹Radiation Oncology, Princess Margaret Cancer Center, Toronto, Canada.

Corresponding Author: Michael J. Dubec, Christie Medical Physics and Engineering, The Christie NHS Foundation Trust, Wilmslow Road, Manchester M20 4BX, United Kingdom. E-mail: michael.dubec@nhs.net

Clin Cancer Res 2024;30:5620–9

doi: 10.1158/1078-0432.CCR-24-1170

This open access article is distributed under the Creative Commons Attribution 4.0 International (CC BY 4.0) license.

©2024 The Authors; Published by the American Association for Cancer Research

Translational Relevance

Tumor hypoxia reduces the effectiveness of radiotherapy, chemotherapy, and immunotherapy, leading to poorer outcomes. Recent studies have suggested that patients with human papillomavirus-associated oropharyngeal carcinoma may benefit from radiation dose de-escalation guided by the persistence of hypoxia. We show here that oxygen-enhanced MRI can map the variable onset and duration of radiotherapy-induced hypoxia modification, demonstrating that early scanning could identify which patients will benefit from dose de-escalation. Half of all patients with both a primary and nodal tumor had discordant hypoxia modification, in which only one lesion changed with therapy, emphasizing that personalized therapeutic approaches should consider all measurable disease rather than one target lesion. Hypoxic volumes were not simple surrogates of overall tumor volume, confirming the value of measuring hypoxia as an outcome variable. Collectively, these data support using oxygen-enhanced MRI in larger studies to evaluate dose de-escalation.

compared the hypoxia modification observed in both primary tumor and nodal metastases following treatment, or the timing of these changes (15). This is potentially important to determine optimum radiotherapy planning.

Oxygen-enhanced MRI (OE-MRI) is a noninvasive hypoxia imaging technique, with spatial resolution comparable to PET, that can be performed on standard MRI systems (16). In the majority of OE-MRI studies, subjects inhale high-concentration oxygen (i.e., 100% O₂ gas) while T_1 -weighted MRI is acquired. Well-oxygenated tissues exhibit increases in the longitudinal relaxation rate (R_1) when breathing the hyperoxic gas, whereas hypoxic regions have no significant change in R_1 (17). Changes in tissue R_1 (termed ΔR_1) and related OE-MRI biomarkers that measure MRI hypoxic fraction (HF_{MRI}) and hypoxic volume (HV_{MRI}) have identified and mapped hypoxia in animal models (18–21) and may predict outcome (22). The same OE-MRI biomarkers have detected hypoxia modification from chemoradiotherapy in animal models and in patients with lung cancer (23).

Previous work has shown that OE-MRI is feasible in patients with HNSCC (24). The primary purpose of this study was to determine if OE-MRI-derived HV_{MRI} was repeatable in patients with HPV-associated oropharyngeal carcinoma. The second purpose was to characterize the onset, duration, and within-patient variation of radiotherapy-induced changes in HV_{MRI} and other OE-MRI-derived biomarkers including ΔR_1 and HF_{MRI} as well as lesion whole tumor volume (WTV).

Materials and Methods

Patients with p16-positive oropharyngeal carcinoma were recruited into a prospective clinical trial (ClinicalTrials.gov NCT03646747) with institutional review board approval (REC 18/NW/0563), in accordance with the Declaration of Helsinki. Patients provided written informed consent and were scanned at The Christie NHS Foundation Trust between March 2021 and January 2024.

Inclusion criteria were patients aged 18 years or older with biopsy-proven oropharyngeal carcinoma who were due to start

definitive (chemo)radiotherapy with no metastatic disease outside of the local neck nodes. Biopsy samples showing strong, diffuse cytoplasmic and nuclear staining in >70% of tumor cells were classified as p16-positive, where p16 immunohistochemistry (IHC) represents a surrogate marker of previous HPV infection (25). Patients were also required to have Eastern Cooperative Oncology Group performance status 0 to 2, creatinine clearance (Cockcroft–Gault) ≥ 30 mL/minutes, be able to lie comfortably for up to 60 minutes, no history of severe COPD, and be willing and able to consent to the study. Exclusion criteria were previous cancer therapy, pregnancy, history of gadolinium allergy, or contraindication to MRI scanning.

MRI was performed on either a 1.5 T diagnostic MR (Philips Ingenia MR-RT, Philips Medical Systems, Best) or a 1.5 T MR Linac system (Elekta Unity, Elekta, Stockholm), as both systems perform OE-MRI equivalently (24). Patients underwent MR imaging prior to radiotherapy (baseline 1, BL1), followed by scans at week 2 (W2) and/or week 4 (W4) into commencing radiation treatment. A subset of patients had two pretreatment scans to enable repeatability assessment, baseline 0 and 1 (BL0 and BL1) at 1 week apart. All patients received radiotherapy prescriptions between 55 Gy in 20 fractions (#) to 70 Gy in 35#. Concurrent platinum-based therapy was given to eligible patients, following international practice.

MRI sequences were harmonized between the two MR systems (Supplementary Fig. S1; Supplementary Table S1 for receive coil information and additional sequence parameter details). Patients were set up in the treatment position on a flat table top, without thermoplastic shell, on both MR systems. Imaging was acquired in the transverse plane covering the neck region (11.2 cm craniocaudal coverage), and MR imaging sequences included:

- 1 T_2 -weighted fast-spin echo multislice anatomical imaging with Dixon-based fat suppression.
- 2 T_1 relaxation time measurement [3D inversion recovery turbo field echo (IRTFE), $3 \times 3 \times 5$ mm³, inversion prepulse delay times (TI) = 100, 500, 800, 1,100, and 4,300 ms].
- 3 Dynamic OE-MR acquisition using the same 3D IRTFE sequence with TI = 1,100 ms, 91 measurement timepoints, and temporal resolution = 12 seconds. Gases were delivered at 15 L/minutes through a high-concentration, nonrebreather oxygen mask (EcoLite, Intersurgical Ltd.). Initially, medical air was given (dynamic timepoints 1–25, 5 minutes), followed by 100% oxygen (dynamics 26–70, 9 minutes), finally returning to medical air (dynamics 71–91, 4 minutes).
- 4 DCE-MRI acquired using a 3D T_1 -weighted fast field echo Dixon sequence ($3 \times 3 \times 5$ mm³) with IV contrast agent injection [Dotarem, 0.2 mL/kg (0.1 mmol/kg) at 3 mL/seconds with 20 mL saline flush], delivered by contrast power injector (Experion, Bayer) at the eighth of 45 dynamic measurement timepoints.
- 5 Postcontrast 3D T_1 -weighted fast field echo acquisition with spectral fat saturation to assist lesion delineation.

Image processing and analysis were carried out using MATLAB (R2018a, MathWorks, RRID: SCR_001622). Motion correction and registration were carried out using Elastix (v5.0.1, <https://elastix.lumc.nl>; refs. 26, 27). Primary tumors (T) and regional neck metastatic nodal (N) lesions were delineated on postcontrast T_1 -weighted images by an HNC clinical oncologist (7 years' experience)

Table 1. Clinical information and MRI scan details for image datasets from the 24 patients used in subsequent analysis.

ID	Sex	Age	Disease subsite	TNMv8 stage	Treatment dose (Gy)/fractions, (chemotherapy)	Target lesion	Imaging acquired				MR system
							BL0	BL1	W2	W4	
2	F	74	Tonsil	T3 N1	55/20	T	✓	✓	✓		Diagnostic MR
3	F	56	Tonsil	T4 N0	70/35 and cisplatin (weekly)	T		✓	✓		Diagnostic MR
4	M	72	Tonsil	T2 N1	55/20	T, N	✓	✓	✓	✓	Diagnostic MR
7	M	64	Tonsil	T3 N1	66/30 and carboplatin (weekly)	T, N	✓	✓	✓	✓	Diagnostic MR
9	M	76	Tonsil	T3 N2	55/20	T, N, N		✓	✓		Diagnostic MR
10	M	79	Tonsil	T2 N1	55/20	T, N		✓			Diagnostic MR
11	F	61	Tonsil	T4 N0	66/30 and cisplatin (3-weekly)	T	^a	✓	✓		Diagnostic MR
12	M	58	Tonsil	T3 N1	66/30 and cisplatin (3-weekly)	T, N, N	✓	✓	✓		Diagnostic MR
13	M	71	Tonsil	T4 N1	70/35 and cisplatin (weekly)	T, N		✓	✓	^a	Diagnostic MR
14	M	65	Soft palate	T2 N0	66/30	T	✓	✓		✓	MR Linac
16	M	66	Tongue base	T1 N3	66/30 and cisplatin (3-weekly)	T	✓	✓	✓	✓	MR Linac
18	M	60	Tonsil	T3 N1	66/30 and cisplatin (3-weekly)	T, N	✓	✓	✓		MR Linac
19	M	77	Tongue base	T4 N2	66/30	T, N		✓	✓	✓	Diagnostic MR
20	M	67	Tongue base	T2 N2	66/30 and cisplatin (3-weekly)	T, N	^a	✓	✓	✓	Diagnostic MR
21	M	74	Tongue base	T4 N1	66/30	T, N	✓	✓	✓	✓	Diagnostic MR
22	M	67	Tongue base	T2 N3	66/30 and carboplatin (3-weekly)	T, N		✓			Diagnostic MR
23	M	77	Tongue base	T1 N1	55/20	T, N	✓	✓	✓		MR Linac
24	M	53	Tonsil	T4 N1	55/20	T, N		✓			Diagnostic MR
28	M	57	Tonsil	T4 N1	66/30 and cisplatin (3-weekly)	N		✓	✓	✓	Diagnostic MR
29	M	75	Tonsil	T4 N1	55/20	T, N		✓	✓	✓	MR Linac
30	M	75	Tongue base	T1 N1	66/30	N, N		✓			Diagnostic MR
31	M	53	Tonsil	T2 N1	66/30 and cisplatin (3-weekly)	T, N		✓	^b	✓	MR Linac
35	M	63	Tonsil	T3 N1	66/30 and cisplatin (3-weekly)	T, N	✓	✓	✓	✓	MR Linac
37	M	51	Tongue base	T2 N1	66/30 and cisplatin (3-weekly)	T, N	✓	✓	✓	✓ ^c	MR Linac

Target lesions imaged, N, local metastatic lymph node; T, primary tumor.

^aDatasets not included in analysis due to motion corruption included patient 11, tumor at BL; patient 13, tumor and node at W4; and patient 20, tumor at BL.

^bContrast agent delivery was not carried out on patient 31 at W2, so data at this timepoint are not included.

^cPatient 37 tumor was nonmeasurable at W4 and not included.

using JIM software (JIM 6, Xinapse Systems, RRID: SCR_009589). Lesion WTV was calculated in cm³.

T_1 maps (units ms) obtained on air breathing (21% O₂) were derived by nonlinear least squares fitting to the IRTFE signal $S(TI)$ acquired at the five TI values. This sequence employed TR > 5 T_1 and very short TE, such that the TR and TE terms can be ignored and the nonlinear fit estimation of T_1 is

$$S(TI) = S_0 \left| 1 - 2\lambda \exp\left(\frac{-TI}{T_1}\right) \right| \quad (A)$$

in which S_0 is the equilibrium signal, TI is the inversion prepulse delay time, and λ is the inversion efficiency parameter. S_0 , T_1 , and λ were set as free parameters during fitting. Measurement of native T_1 permitted estimation of $R_1(t)$ ($= 1/T_1(t)$) (units seconds⁻¹) during the dynamic OE-MRI acquisition as

$$R_1(t) = -\frac{1}{TI} \ln \left\{ \frac{1 - \left[\frac{S(t)}{S_{air}} \left(1 - 2\lambda \exp\left(\frac{-TI}{T_1}\right) \right) \right]}{2\lambda} \right\} \quad (B)$$

in which $S(t)$ is the raw signal intensity and S_{air} is the median of $S(t)$ measurement timepoints 2 to 25, acquired during the air phase. Per-voxel change in R_1 was calculated by $\Delta R_1 = R_{1,O_2} - R_{1,air}$ (28), with $R_{1,air}$ as the median of $R_1(t)$ measurement timepoints 2 to 25, acquired during the air phase and R_{1,O_2} as the median of $R_1(t)$ over timepoints 60 to 70, acquired at the end of the period of 100% oxygen inhalation. Lesion ΔR_1 was calculated as the median of voxel-wise ΔR_1 values per lesion.

Next, dynamic OE-MRI identified voxels in which the signal intensity enhanced significantly ($P < 0.05$) between air (timepoints 2–25) and 100% oxygen (timepoints 60–70) breathing phases using a paired t test (29). Similarly, DCE-MRI data identified voxels in which signal enhanced significantly ($P < 0.05$) between pre- (timepoints 2–8) and postcontrast (timepoints 15–45) measurements. Voxels which enhanced on DCE-MRI but not on OE-MRI data were classed as hypoxic (19), enabling calculation of HF_{MRI} (unitless) and HV_{MRI} (units cm³; Supplementary Fig. S2). Voxels that enhanced on both OE-MRI and DCE-MRI were classed as normoxic, allowing estimation of the normoxic volume (NV_{MRI} ; cm³). Voxels that did not enhance on DCE-MRI or OE-MRI were classed nonperfused (19). Quality control steps included checking for protocol adherence, acceptable native T_1 value, and absence of motion following motion correction.

No formal sample size calculation was performed in this exploratory study. OE-MRI derived parameters ΔR_1 , HF_{MRI} , HV_{MRI} , NV_{MRI} , and WTV were assessed for distribution normality using a Shapiro–Wilk test. The within-subject coefficient of variation (wCV) and repeatability coefficient (RC), with limits of agreement (LOA), were calculated, and where data were not normal, data underwent log transformation (30). Back-transformed data provided asymmetric upper (RC_U) and lower (RC_L) LOA on RC.

Cohort change was assessed using mixed-effects modeling to account for multiple lesions with patient clustering as a random effect; analysis was performed using STATA (BE 17.0, StataCorp, RRID: SCR_012763; ref. 31). Multiple comparisons between baseline

Table 2. Pretreatment repeatability data for 21 lesions from 12 patients acquired at two pretreatment BL timepoints (BL0 and BL1).

Parameter	BL0 [median (IQR)]	BL1 [median (IQR)]	wCV (95% CI)	RC LOA (RC _L , RC _U)
ΔR_1 (seconds ⁻¹)	0.017 (0.011, 0.026)	0.018 (0.013, 0.025)	31.5% (23.5%–48.0%)	–53.2%, 113.8%
HF _{MRI}	0.46 (0.30, 0.53)	0.45 (0.29, 0.54)	20.4% (15.3%–30.4%)	–40.2%, 67.2%
HV _{MRI} (cm ³)	16.0 (6.4, 36.0)	10.5 (6.6, 43.6)	24.6% (18.5%–37.0%)	–45.7%, 84.1%
NV _{MRI} (cm ³)	21.3 (9.2, 41.9)	20.6 (10.6, 46.2)	16.3% (12.3%–24.0%)	–34.1%, 51.8%
WTV (cm ³)	37.7 (17.6, 76.7)	35.0 (20.0, 87.2)	10.6% (8.0%–15.4%)	–24.3%, 32.1%

Abbreviations: 95% CI, 95% confidence intervals on wCV.

(BL) and W2 and/or W4 were considered. In cases in which patients had two BL visits, the mean of the parameter values for the two BL visits (BL0 and BL1) was taken. Per-lesion level analysis was assessed if change in parameter values from BL exceeded the calculated RC LOA, and in doing so, these were considered real change (30). $P < 0.05$ was considered significant in all statistical assessments.

Data availability

Data were generated by the authors and available on request because an appropriate recognized platform for sharing the study data does not exist.

Results

OE-MRI is well-tolerated in patients with oropharyngeal carcinoma

In total, 27 patients with confirmed p16-positive oropharyngeal carcinoma were recruited, as summarized in Supplementary Fig. S3. Data were not included from three patients (one patient had no measurable disease on MRI, one had data acquired with protocol deviations at BL, and one patient had gas inhalation failure at BL). Therefore, 24 patients [median age, 67 years (59–75 IQR), 21 males] were included in the main study for subsequence analysis.

The number of days [mean ($\pm$ SD)] between double BL imaging sessions was 6 ($\pm$ 2) days. There were 12 ($\pm$ 4) days from radiotherapy start to W2 imaging and 30 ($\pm$ 8) days between radiotherapy start to W4 imaging.

Motion correction was successful in all but four lesion datasets which could not be corrected [patients 11 (tumor) and 20 (tumor), one of two BL scans, patient 13 W4 (tumor and node) scan]. Example motion corrected ΔR_1 time-courses are shown in Supplementary Fig. S4A–S4C. Additionally, contrast agent delivery was not successful in patient 31 at W2, and so data at this timepoint are also not included. The primary tumor of patient 37 had responded to become nonmeasurable by W4 due to excellent clinical response and so it was only possible to include nodal data at this timepoint for this patient. Additional imaging visits are absent at W2 and W4 relating to four patients unable to attend due to COVID-19 infection and isolation or department closure during the pandemic and other patients being unable to attend imaging as they became too unwell, during standard-of-care treatment.

Details of patient demographics, tumor site, stage, treatment regimen, target lesions imaged, and imaging timepoints (i.e., BL0, BL1, W2, and W4), which had useable data, are provided in **Table 1**. The scan session lasted 50 to 60 minutes, including patient setup. No patient adverse events were reported.

BL WTVs are listed for all lesions in Supplementary Table S2. Of the 24 patients (44 lesions), included in the main study, BL HV_{MRI} ranged from 1.3 to 82.1 cm³ with a median (IQR) HV_{MRI} of 10.3 cm³ (5.7, 24.6).

OE-MRI biomarkers are repeatable

Repeatability assessment was performed in 12 patients (21 lesions; 11 primary tumors, 10 nodal lesions; Supplementary Fig. S5A–S5E) who attended BL0 and BL1 imaging sessions. None of the imaging biomarkers were normally distributed and so all underwent log transformation (parameter histograms and Shapiro–Wilk test results provided in Supplementary Fig. S6A–S6E; Supplementary Table S3 respectively). The median values (IQR) of the HV_{MRI} values at the two BL timepoints were 16.0 cm³ (6.4, 36.0) and 10.5 cm³ (6.6, 43.6). The HV_{MRI} wCV was 24.6%, and the RC LOA were RC_L = –45.7% and RC_U = 84.1%.

Repeatability information for other imaging biomarkers is listed for comparison in **Table 2**. Nonperfused volumes of tumor were negligible for all except two patients and are not included further in the analyses.

HV_{MRI} detects hypoxia modification following therapy across the cohort

Biological response to therapy—here hypoxia modification—was examined in the cohort by assessing the change in HV_{MRI} from pretreatment BL to W2 and W4. BL was defined as either BL1, for those with one BL visit, or as the mean of BL measurements, for those with two BL visits (i.e., BL0 and BL1). In all, 20 patients (36 lesions: 19 primary tumors; 17 nodal lesions), with a BL scan and at least a W2 or W4 scan or both, were evaluated.

Example ΔR_1 data (Supplementary Fig. S7A–S7C) and hypoxia maps are provided (**Fig. 1A**) for the nodal tumor in patient 7. In this example, HV_{MRI} shows reduction beyond the RC LOA threshold during treatment (i.e., reduction beyond RC_L = –45.7% from BL). Results for the comparative lack of change in NV_{MRI} and nonperfused tissue are shown (**Fig. 1B**).

At W2, 18 patients (33 lesions: 17 primary tumors; 16 nodal lesions) had imaging. A cohort-level reduction in HV_{MRI} was observed, with a median BL hypoxic volume of 11.3 cm³ (6.8, 28.3) that reduced at W2 to 6.9 cm³ (3.5, 13.0; $P < 0.001$; Supplementary Table S4). At W4, imaging was only obtained in 12 patients, but a significant cohort-level reduction in HV_{MRI} was detected (20 lesions: 10 primary tumors, 10 nodal lesions) from BL down to 5.9 cm³ (2.4, 8.6; $P < 0.001$). The corresponding mean ($\pm$ SE) values of HV_{MRI} are 20.2 ($\pm$ 3.5) cm³ (BL), 10.3 ($\pm$ 1.7) cm³ (W2), and 6.5 ($\pm$ 1.2) cm³ (W4).

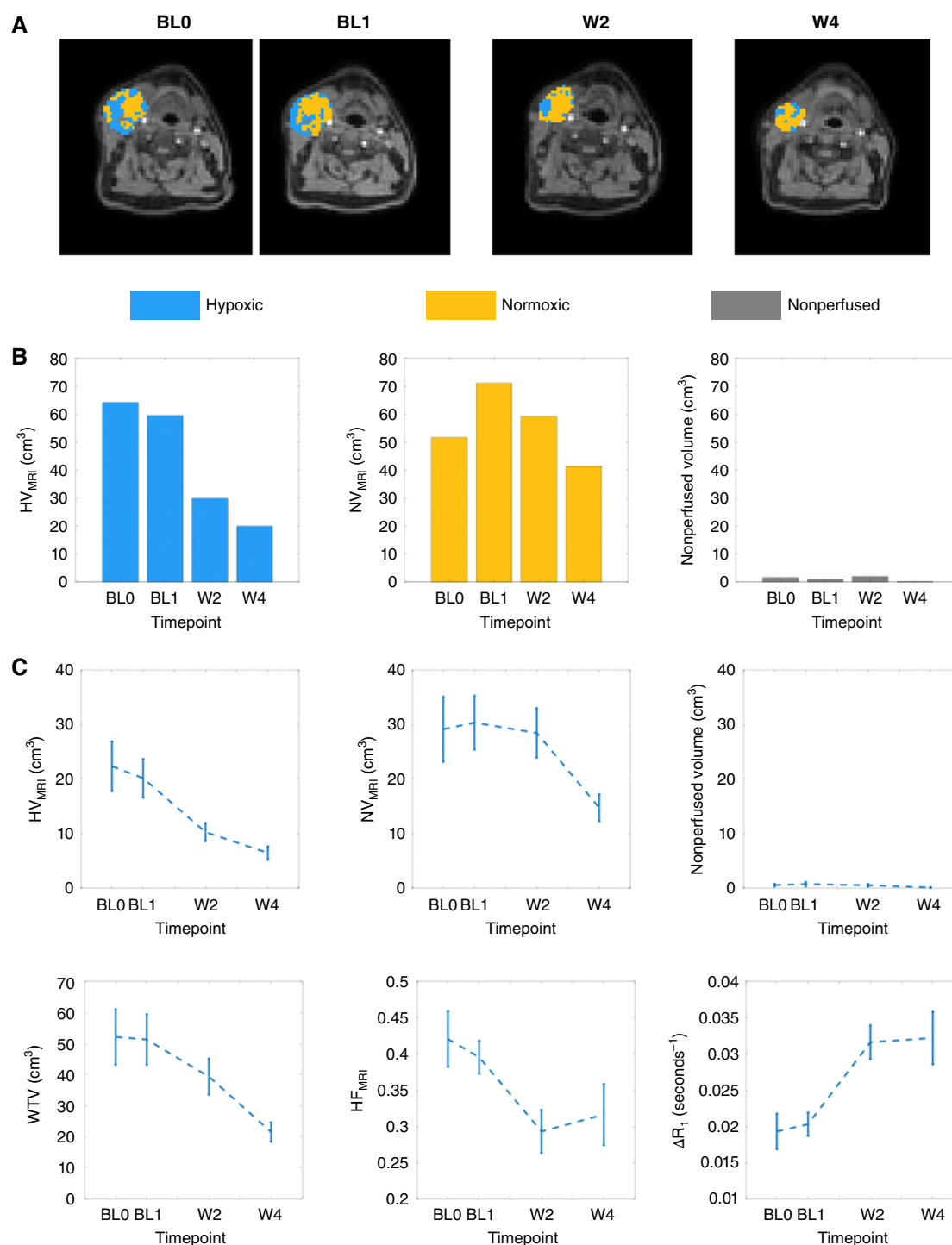

**Figure 1.**

Treatment-induced changes in OE-MRI-derived biomarkers. **A**, Example hypoxia maps for a large metastatic lymph node (patient 7) obtained at two BL timepoints (BL0 and BL1) and W2 and W4 of radiation treatment. Corresponding ΔR_1 maps are provided in Supplementary Fig. S7A–S7C. **B**, Bar charts plot the relative sizes of HV_{MRI} along with NV_{MRI} and nonperfused volume for this patient. Note: The combination of HV_{MRI} , NV_{MRI} , and nonperfused volume equate to the WTV. **C**, Patient cohort assessment of treatment effects illustrated as plots of standard error of the mean (SEM) for (top left to bottom right) HV_{MRI} , NV_{MRI} , nonperfused volume, WTV, HF_{MRI} , and ΔR_1 .

For comparison, a significant increase in ΔR_1 and decrease in HF_{MRI} were observed at W2 and W4 ($P \leq 0.001$; Supplementary Table S4). In distinction, NV_{MRI} did not change at

W2, whereas the overall WTV was reduced ($P < 0.001$). Cohort changes for all imaging biomarkers are displayed as plots of the standard error of the mean (SEM) in Fig. 1C, and changes

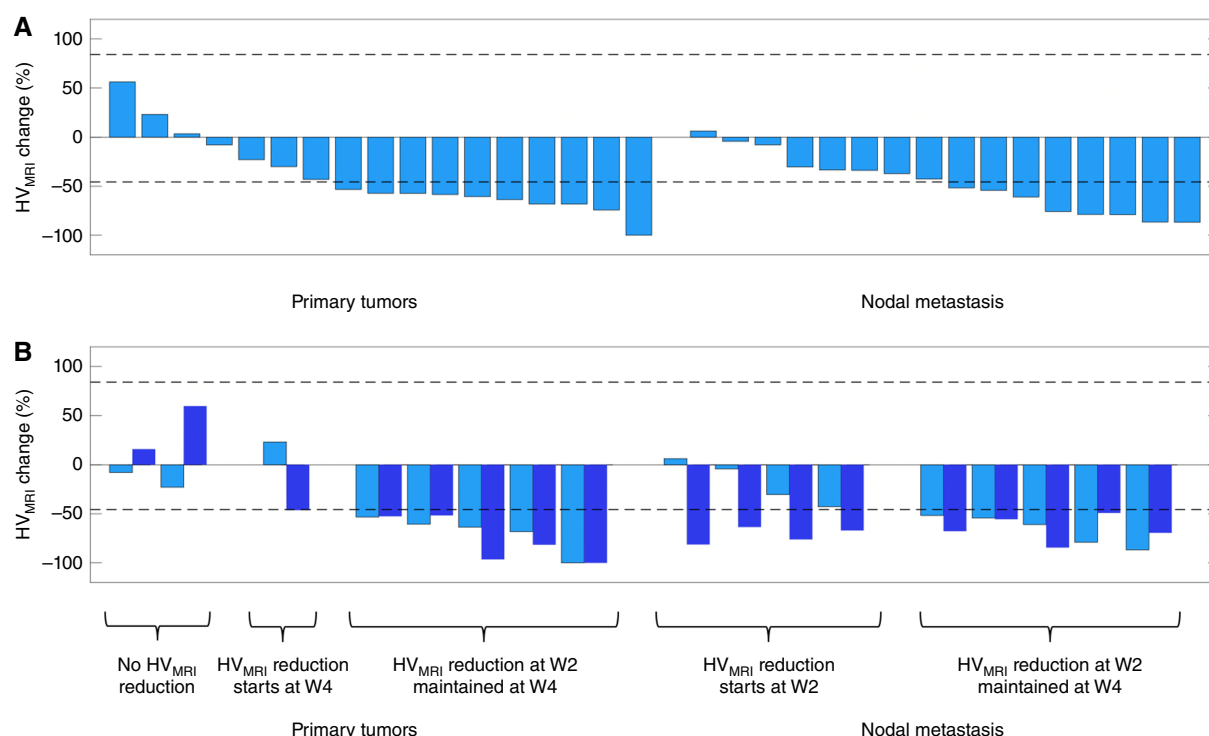

Figure 2.

HV_{MRI} changes at W2. **A**, Waterfall plot showing the percentage change in HV_{MRI} from BL to W2 in all lesions, categorized as primary tumors or nodal metastases. **B**, Analysis of the 17 lesions imaged at both W2 and W4 compares the reduction from BL at W2 (light blue) and W4 (dark blue). Dashed lines are the asymmetrical RC LOA for HV_{MRI} (i.e., -45.7% and +84.1%).

in individual lesions are also provided (Supplementary Fig. S8A–S8E).

HV_{MRI} identifies the incidence and onset of hypoxia modification

The change in HV_{MRI} was calculated for each lesion. This was compared with the RC LOA, (% RC_L , % RC_U = -45.7%, 84.1%; see Table 2) to determine if HV_{MRI} increased or decreased in an individual lesion more than could be expected by chance (30).

Hypoxia modification was identified. Data were assessed in 18 patients (with 33 lesions) at W2 and in 12 patients (20 lesions) at W4. At W2, 18/33 (54.5%) of all lesions had a significant reduction in HV_{MRI} . Overall, 10/17 (58.8%) primary tumors and 8/16 (50.0%) nodal lesions had lesion-specific reduction in HV_{MRI} (Fig. 2A). At W4, there was even greater evidence of hypoxia change, with a significant reduction in HV_{MRI} in 15/17 (88.2%) of all lesions, comprising 6/8 (75.0%) primary tumors and 9/9 (100%) nodal lesions. In all, 36 lesions were evaluated at W2 and/or W4. Of these, 26/36 (72.2%) showed reduction in HV_{MRI} by their last scan.

The persistence of hypoxia modification was examined in 10 patients (comprising 17 lesions) who had scans at both W2 and W4. Of these, 2/17 (11.8%) lesions had no reduction in HV_{MRI} at W2 or W4; 5/17 (29.4%) lesions had reduction in HV_{MRI} that was only significant by W4; 10/17 (58.8%) lesions had reduction in HV_{MRI} by W2, all of which showed persistent hypoxia modification at W4 (Fig. 2B).

HV_{MRI} characterizes concordance in hypoxia modification in primary and nodal tumors

Changes in HV_{MRI} were examined at W2 or W4 for the 14 patients who had both primary and nodal lesions. The presence or absence of HV_{MRI} change beyond the RC LOA limits was recorded. Fully concordant change—in which both primary and nodal lesions behaved in the same manner at all available image timepoints—was seen in 7/14 (50.0%) patients.

Notably, fully discordant changes occurred in 6/14 patients (42.9%), which was marked in four patients (Table 3). This included examples both of primary tumors having hypoxia modification whereas nodal tumors remained unchanged (patients 7 and 20) and, conversely, of primary tumors remaining unchanged whereas nodal tumors showed hypoxia modification (patients 9 and 37). In two of the cases, discordant changes were more marginal (patients 12 and 18). Finally, one patient (patient 29) had initial discordant change in their primary and nodal lesions at W2, followed by concordant change (reduction in HV_{MRI}) at W4.

HV_{MRI} and WTV reduction have multiple distinct patterns

The change in HV_{MRI} at W2 was compared with changes in normoxic volume (NV_{MRI}) and WTV. At W2, the 18/33 lesions with hypoxia modification had two distinct patterns of change. Eleven lesions had significant reduction in NV_{MRI} and therefore had associated reduction in overall WTV (Fig. 3A). In distinction, seven lesions had no significant change in WTV despite reduction in

Table 3. Evaluation of concordance of hypoxia modification in patients with two or more lesions, by assessing serial values of HV_{MRI} at pretreatment and W2 and W4.

Patient ID	Lesion	HV _{MRI} W2	HV _{MRI} W4	Concordant change between lesions?	Comment
4	T N	↓ ↓	↓ ↓	Yes	
7	T N	NC ↓	NC ↓	No	N had reduced HV _{MRI} at both W2 and W4, but T did not
9	T N1 N2	↓ NC NC		No	T had reduced HV _{MRI} at W2, but N1 and N2 did not
12	T N1 N2	↓ NC (↓) ↓		No (but equivocal)	T and N2 reduced HV _{MRI} at W2; N1 hypoxia decrease of 37.1% approached the RC of -45.7%
13	T N	↓ ↓		Yes	
18	T N	NC (↓) ↓		No (but equivocal)	N reduced HV _{MRI} at W2; T hypoxia decrease of 43.1% approached the RC of -45.7%
19	T N	NC NC	↓ ↓	Yes	
20	T N	NC NC	NC ↓	No	T hypoxia increased 59.7% at W4, whereas N reduced HV _{MRI} ; neither lesion changed at W2
21	T N	↓ ↓	↓ ↓	Yes	
23	T N	NC NC		Yes	
29	T N	↓ NC	↓ ↓	No (at W2); yes (at W4)	Concordance does not manifest until W4
31	T N		↓ ↓	Yes	
35	T N	↓ ↓	↓ ↓	Yes	
37	T N	↓ NC	↓	No	T had reduced HV _{MRI} at W2, but N did not

If HV_{MRI} was reduced beyond the RC of -45.7%, then HV_{MRI} for that lesion is reduced (↓); otherwise, there is no change (NC) measured.

HV_{MRI} because NV_{MRI} did not reduce significantly and in some cases increased beyond the RC LOA (Fig. 3B).

The remaining 15/33 lesions had no hypoxia modification at W2 (i.e., HV_{MRI} did not reduce beyond the RC LOA). Of these, four lesions had significant reduction in WTV despite lack of hypoxia modification, driven by significant reduction in NV_{MRI} (Fig. 3C). Eleven lesions had no reduction in WTV relating to no significant reduction in either HV_{MRI} or NV_{MRI} (indeed, one lesion had a significant increase in WTV, driven by an increase in NV_{MRI}; Fig. 3D).

We also compared the hypoxia change induced by therapy by measuring HF_{MRI} and HV_{MRI}. Changes in HF_{MRI} mirrored changes in HV_{MRI} except for six lesions in which HF_{MRI} did not change despite reduction in HV_{MRI}. In these six lesions, WTV, HV_{MRI}, and NV_{MRI} all reduced in similar proportions, thereby not affecting the proportion of hypoxic to normoxic tissue and rendering HF_{MRI} insensitive to radiation-induced treatment effects.

Discussion

Hypoxia is a major driver of resistance to therapy in patients with HNSCC including those with HPV-associated oropharyngeal carcinoma (2). Data from hypoxia PET, the most common modality used to image hypoxia (32), suggest that persistent low tumor oxygenation during early treatment with radiotherapy predicts treatment failure (11, 12). Prospective trials of adaptive radiotherapy based on early change in PET hypoxia status, for example when identified from FMISO-PET imaging, suggest a potential strategy to personalize dose delivery and improve disease control while reducing unnecessary radiotherapy-related side effects (9, 33). In particular, recent data from the 30 ROC trials suggest that hypoxia measurement is important for the management of dose de-escalation strategies (8).

Sparse hypoxia tracer availability, high cost, and limited infrastructure capable of performing PET hypoxia imaging have hindered widespread clinical adoption. OE-MRI is an affordable and practical alternative to PET for the assessment of radiation-induced hypoxia

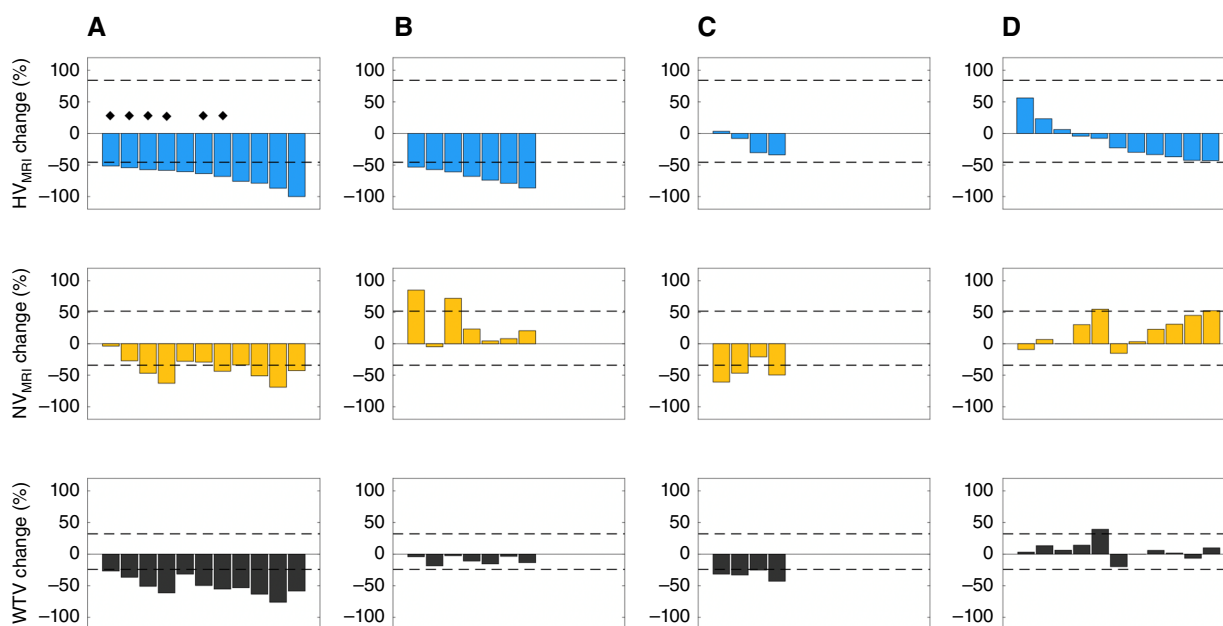

Figure 3.

Waterfall plots showing change in HV_{MRI} , NV_{MRI} , and WTV at W2. Four patterns seen were (A) lesions with significant hypoxia modification and reduction in WTV. Diamonds indicate tumors in which the hypoxic fraction remained unchanged; (B), tumors with significant hypoxia modification that did not have change in WTV; (C) tumors that did not have significant individual changes in hypoxia, but significant reduction in WTV was driven by reduction in NV_{MRI} ; (D) tumors with no reduction in HV_{MRI} , NV_{MRI} , or WTV.

modification in patients with non-small cell lung cancer (NSCLC) (23). Here, we sought to determine if OE-MRI HV_{MRI} was repeatable in patients with newly diagnosed p16-positive oropharyngeal carcinoma. We then aimed to evaluate the incidence, onset, and variation in hypoxia modification induced by (chemo)radiotherapy.

Our data provide evidence that OE-MRI, when combined with perfusion imaging, is feasible, tolerable, and can detect cohort changes in hypoxia, thus offering an alternative to hypoxia PET imaging in patients with HNSCC. Oxygen enhancement in tissues was measured by ΔR_1 , which indicated technique success in all patients, consistent with an independent study (34) but contrary to findings in HNSCC from a different laboratory (35). ΔR_1 increase observed in our patient population is consistent with tissue re-oxygenation (36) following fractionated radiotherapy. Median values and ranges of ΔR_1 , HV_{MRI} , and HF_{MRI} were defined. Cohort-level reductions were similar to those reported with OE-MRI HV_{MRI} in NSCLC (23) and in hypoxic volume using FMISO-PET (11, 12).

A key feature of this study was our examination of measurement precision. HV_{MRI} showed good repeatability with a wCV of 24.6%, comparable with previous data in NSCLC (in which HV_{MRI} wCV = 25.9%; ref. 23). Other OE-MRI parameters and measures of WTV also showed good repeatability that are comparable with other quantitative imaging biomarkers such as K^{trans} (37–39). The RC LOA determined if and when therapy-induced changes in the HV_{MRI} of individual lesions could be considered real at a 95% confidence level (26). Identifying those lesions which experienced significant changes in hypoxia and those which did not enabled three key findings to be noted, each with translational implications.

First, we identified the variable onset of hypoxia modification in individual lesions. We showed that 54.5% of all lesions had reduced

HV_{MRI} at W2, with similar proportions of primary tumors and nodal metastases changing. The proportion of lesions exhibiting hypoxia reduction increased to nearly 90% at W4, with the caveat that fewer lesions were examined at that timepoint. Notably, all lesions with hypoxia reduction by W2 had persistent change to W4 and of equal note, some lesions with significant hypoxia modification only manifested this change by W4. This information provides insight beyond that derived from cohort analysis alone (40) and implies that dose de-escalation may be performed in around half of patients within 2 weeks of radiation-based therapy to achieve maximal benefit. In addition, more moderate dose de-escalation could be of benefit to another group of patients who show detectable hypoxia modification between W2 to W4 of radiotherapy, although larger studies will need to determine the optimum patient benefit and cost-effectiveness.

Second, we examined patients with both primary tumors and nodal metastases. It is known that patients can have varying levels of hypoxia in their primary and nodal HNSCC tumors (15). However, the relative incidence of concordance and discordance of lesion hypoxia between primary and nodal tumors is not well understood. We identified that only half of patients had concordant hypoxia modification in both lesions, and that primary tumor and nodal metastases behaved differently in the other half of patients (lesion changes were discordant). This implies that sampling only a single lesion through imaging or biopsy may provide an inaccurate picture of the change in hypoxic status in a substantial proportion of clinical cases. Clinical decisions—such as whether to dose de-escalate or not—require an assessment of all locoregional lesions rather than one index lesion and may require individual dosing to specific nodal levels. It is even possible that future strategies may allow de-escalated treatment in nodes that demonstrate biological response while maintaining dose in others that do not have hypoxia modification. Such approaches become possible in the era of

functional imaging assessment performed at regular on-therapy intervals on systems such as an MR Linac (41).

Third, we showed that hypoxic volumes reduced significantly in more than 20% of lesions that did not demonstrate overall size reduction in the early response to therapy. This implies that a number of patients have biological changes in their lesions that are not detected through conventional assessment of tumor size. Further work in larger patient numbers is needed to assess the relative importance of hypoxia modification as an additional covariate in predicting the clinical outcome. In addition, we highlight the potential limitations of solely measuring hypoxic fraction (HF_{MRI}) as this measure can seem insensitive to treatment effects when both the hypoxic subvolume and the overall tumor volume are reduced in an approximately equivalent ratio (42).

Some study limitations existed. Although this study is the largest clinical OE-MRI study performed to date, several patients had missing data due to factors including scan cancellations during the COVID-19 pandemic. It should also be noted that, in line with the general HNSCC population, patients recruited to this study were p16-positive, which is considered an accepted method of identifying HPV-associated disease, and these patients are known to respond superiorly to those with p16-negative HNSCC (43). Further work should assess whether similar OE-MRI data are obtained in patients with p16-negative disease.

Future studies are required to extend biological validation already obtained from multiple animal models (18–21), with hypoxia gene signatures and other methods in appropriate HNSCC clinical population. In addition, establishment of multicenter reproducibility in larger numbers of patients, across multiple vendor platforms and field strength, will provide a more definitive estimate of RC LOA for use in further clinical studies. Refinement of estimates of HV_{MRI} may also be required to distinguish acute transient hypoxia from established chronic hypoxia, the former of which may contribute to part of the variation in biomarker estimates between the two BL scans.

Collectively, the data reported here add to our previous work in NSCLC and HNSCC (23, 24) to support the use of OE-MRI as a biological response assay. The technique can identify the onset, persistence, and variation in hypoxia modification in different lesions and different patients, making a strong case for the value of imaging assessment in studies that evaluate tumor hypoxia.

Authors' Disclosures

M.J. Dubec reports grants from Medical Research Council and Cancer Research UK during the conduct of the study. A. Choudhury reports grants from UK Research Innovation and Cancer Research UK during the conduct of the study as well as grants from Prostate Cancer UK, The Urology Foundation, Action Bladder Cancer, and Elekta AB and personal fees from BMJ, Merck, AstraZeneca, and

Bayer outside the submitted work. J.C. Matthews reports grants from UK Medical Research Council during the conduct of the study. G.J.M. Parker reports personal fees and other support from Bioxydyn Limited, other support from Quantitative Imaging Limited and Queen Square Analytics Limited, and grants from GSK outside the submitted work. A. McPartlin reports personal fees from Philips Healthcare outside the submitted work. J.P.B. O'Connor reports grants from Cancer Research UK during the conduct of the study. No conflicts of interest were disclosed by the other authors.

Authors' Contributions

M.J. Dubec: Conceptualization, resources, data curation, software, formal analysis, validation, investigation, visualization, methodology, writing—original draft, project administration, writing—review and editing. **J. Price:** Methodology, writing—review and editing, recruitment. **M. Berks:** Software, writing—review and editing. **J. Gaffney:** Methodology, writing—review and editing, recruitment and contouring. **R.A. Little:** Data curation, methodology, writing—review and editing. **N. Porta:** Methodology, writing—review and editing, statistics. **N. Sridharan:** Methodology, writing—review and editing, statistics. **A. Datta:** Methodology, writing—review and editing, radiological support. **D.J. McHugh:** Methodology, writing—review and editing. **C.J. Hague:** Conceptualization, funding acquisition, writing—review and editing. **S. Cheung:** Data curation, writing—review and editing. **P. Manoharan:** Writing—review and editing. **M. van Herk:** Methodology, writing—review and editing. **A. Choudhury:** Methodology, writing—review and editing. **J.C. Matthews:** Supervision, methodology, writing—review and editing. **G.J.M. Parker:** Conceptualization, supervision, methodology, writing—review and editing. **D.L. Buckley:** Supervision, methodology, writing—review and editing. **K.J. Harrington:** Writing—original draft, writing—review and editing. **A. McPartlin:** Conceptualization, resources, funding acquisition, methodology, writing—review and editing. **J.P.B. O'Connor:** Conceptualization, resources, supervision, funding acquisition, methodology, writing—original draft, writing—review and editing.

Acknowledgments

M.J. Dubec acknowledges PhD funding support from the Medical Research Council. M.J. Dubec, D.J. McHugh, A. Choudhury, M. van Herk, and J.P.B. O'Connor are supported by Cancer Research UK Manchester Centre award (CTRQR-2021/100010). J.P.B. O'Connor is supported by Cancer Research UK NCITA grant (C19221/A28683). N. Porta is supported by a core program grant from Cancer Research UK (C1491/A25351). J.P.B. O'Connor is supported by Clinician Scientist Fellowship from Cancer Research UK (C19221/A15267). M. van Herk, A. Choudhury, and J.P.B. O'Connor are supported by National Institute for Health Research Manchester Biomedical Research Centre. K.J. Harrington and J.P.B. O'Connor are supported by the National Institute for Health Research Biomedical Research Centre at The Royal Marsden NHS Foundation Trust and the Institute of Cancer Research, London. K.J. Harrington acknowledges support for the ICR/RM CRUK RadNet Centre of Excellence.

Note

Supplementary data for this article are available at Clinical Cancer Research Online (<http://clincancerres.aacrjournals.org/>).

Received April 18, 2024; revised May 23, 2024; accepted August 7, 2024; published first August 9, 2024.

References

- Harris AL. Hypoxia—a key regulatory factor in tumour growth. *Nat Rev Cancer* 2002;2:38–47.
- Overgaard J. Hypoxic radiosensitization: adored and ignored. *J Clin Oncol* 2007;25:4066–74.
- Minassian LM, Cotechini T, Huitema E, Graham CH. Hypoxia-induced resistance to chemotherapy in cancer. *Adv Exp Med Biol* 2019;1136:123–39.
- Dewhurst MW, Mowery YM, Mitchell JB, Cherukuri MK, Secomb TW. Rationale for hypoxia assessment and amelioration for precision therapy and immunotherapy studies. *J Clin Invest* 2019;129:489–91.
- Horsman MR, Mortensen LS, Petersen JB, Busk M, Overgaard J. Imaging hypoxia to improve radiotherapy outcome. *Nat Rev Clin Oncol* 2012;9:674–87.
- Chundury A, Kim S. Radiation dose de-escalation in HPV-positive oropharynx cancer: when will it be an acceptable standard of care? *J Clin Oncol* 2021;39:947–9.
- Lee N, Schoder H, Beattie B, Lanning R, Riaz N, McBride S, et al. Strategy of using intratreatment hypoxia imaging to selectively and safely guide radiation dose de-escalation concurrent with chemotherapy for locoregionally advanced human papillomavirus-related oropharyngeal carcinoma. *Int J Radiat Oncol Biol Phys* 2016;96:9–17.
- Lee NY, Sherman EJ, Schöder H, Wray R, Boyle JO, Singh B, et al. Hypoxia-directed treatment of human papillomavirus-related oropharyngeal carcinoma. *J Clin Oncol* 2024;42:940–50.

9. Welz S, Paulsen F, Pfannenberger C, Reimold M, Reischl G, Nikolaou K, et al. Dose escalation to hypoxic subvolumes in head and neck cancer: a randomized phase II study using dynamic [¹⁸F]FMISO PET/CT. *Radiother Oncol* 2022; 171:30–6.
10. Saksø M, Mortensen LS, Primdahl H, Johansen J, Kallehauge J, Hansen CR, et al. Influence of FAZA PET hypoxia and HPV-status for the outcome of head and neck squamous cell carcinoma (HNSCC) treated with radiotherapy: long-term results from the DAHANCA 24 trial (NCT01017224). *Radiother Oncol* 2020;151:126–33.
11. Zips D, Zöphel K, Abolmaali N, Perrin R, Abramyuk A, Haase R, et al. Exploratory prospective trial of hypoxia-specific PET imaging during radiochemotherapy in patients with locally advanced head-and-neck cancer. *Radiother Oncol* 2012;105:21–8.
12. Wiedenmann NE, Bucher S, Hentschel M, Mix M, Vach W, Bittner M-I, et al. Serial [¹⁸F]-fluoromisonidazole PET during radiochemotherapy for locally advanced head and neck cancer and its correlation with outcome. *Radiother Oncol* 2015;117:113–7.
13. Löck S, Perrin R, Seidlitz A, Bandurska-Luque A, Zschaek S, Zöphel K, et al. Residual tumour hypoxia in head-and-neck cancer patients undergoing primary radiochemotherapy, final results of a prospective trial on repeat FMISO-PET imaging. *Radiother Oncol* 2017;124:533–40.
14. Singleton DC, Macann A, Wilson WR. Therapeutic targeting of the hypoxic tumour microenvironment. *Nat Rev Clin Oncol* 2021;18:751–72.
15. Bandurska-Luque A, Löck S, Haase R, Richter C, Zöphel K, Perrin R, et al. Correlation between FMISO-PET based hypoxia in the primary tumour and in lymph node metastases in locally advanced HNSCC patients. *Clin Transl Radiat Oncol* 2019;15:108–12.
16. Dewhirst MW, Brier SR. Oxygen-enhanced MRI is a major advance in tumor hypoxia imaging. *Cancer Res* 2016;76:769–72.
17. O'Connor JPB, Robinson SP, Waterton JC. Imaging tumour hypoxia with oxygen-enhanced MRI and BOLD MRI. *Br J Radiol* 2019;92:20180642.
18. Collier F, Neveu M-A, Magat J, Cao Pham TT, Gallez B, Jordan BF. Qualification of a noninvasive magnetic resonance imaging biomarker to assess tumor oxygenation. *Clin Cancer Res* 2014;20:5403–11.
19. O'Connor JP, Boulton JK, Jamin Y, Babur M, Finegan KG, Williams KJ, et al. Oxygen-enhanced MRI accurately identifies, quantifies, and maps tumor hypoxia in preclinical cancer models. *Cancer Res* 2016;76:787–95.
20. White DA, Zhang Z, Li L, Gerberich J, Stojadinovic S, Peschke P, et al. Developing oxygen-enhanced magnetic resonance imaging as a prognostic biomarker of radiation response. *Cancer Lett* 2016;380:69–77.
21. Linnik IV, Scott MLJ, Holliday KF, Woodhouse N, Waterton JC, O'Connor JPB, et al. Noninvasive tumor hypoxia measurement using magnetic resonance imaging in murine U87 glioma xenografts and in patients with glioblastoma. *Magn Reson Med* 2014;71:1854–62.
22. Arai TJ, Yang DM, Campbell JW, Chiu T, Cheng X, Stojadinovic S, et al. Oxygen-sensitive MRI: a predictive imaging biomarker for tumor radiation response? *Int J Radiat Oncol Biol Phys* 2021;110:1519–29.
23. Salem A, Little RA, Latif A, Featherstone AK, Babur M, Peset I, et al. Oxygen-enhanced MRI is feasible, repeatable, and detects radiotherapy-induced change in hypoxia in xenograft models and in patients with non-small cell lung cancer. *Clin Cancer Res* 2019;25:3818–29.
24. Dubec MJ, Buckley DL, Berks M, Clough A, Gaffney J, Datta A, et al. First-in-human technique translation of oxygen-enhanced MRI to an MR Linac system in patients with head and neck cancer. *Radiother Oncol* 2023;183: 109592.
25. Price JM, West CM, Mistry HB, Betts G, Bishop P, Kennedy J, et al. Improved survival prediction for oropharyngeal cancer beyond TNMv8. *Oral Oncol* 2021;115:105140.
26. Klein S, Staring M, Murphy K, Viergever MA, Pluim JPW. elastix: a toolbox for intensity-based medical image registration. *IEEE Trans Med Imaging* 2010; 29:196–205.
27. Shamonin DP, Bron EE, Lelieveldt BP, Smits M, Klein S, Staring M, et al. Fast parallel image registration on CPU and GPU for diagnostic classification of Alzheimer's disease. *Front Neuroinform* 2014;7:50.
28. Huen I, Morris DM, Wright C, Parker GJM, Sibley CP, Johnstone ED, et al. R1 and R2 * changes in the human placenta in response to maternal oxygen challenge. *Magn Reson Med* 2013;70:1427–33.
29. Little RA, Jamin Y, Boulton JKR, Naish JH, Watson Y, Cheung S, et al. Mapping hypoxia in renal carcinoma with oxygen-enhanced MRI: comparison with intrinsic susceptibility MRI and pathology. *Radiology* 2018;288:739–47.
30. Obuchowski NA. Interpreting change in quantitative imaging biomarkers. *Acad Radiol* 2018;25:372–9.
31. Gelman A, Hill J. Data analysis using regression and multilevel/hierarchical models. Cambridge, UK: Cambridge University Press; 2006.
32. Tatum JL, Kelloff GJ, Gillies RJ, Arbeit JM, Brown JM, Chao KSC, et al. Hypoxia: importance in tumor biology, noninvasive measurement by imaging, and value of its measurement in the management of cancer therapy. *Int J Radiat Biol* 2006;82:699–757.
33. Riaz N, Sherman E, Pei X, Schöder H, Grkovski M, Paudyal R, et al. Precision radiotherapy: reduction in radiation for oropharyngeal cancer in the 30 ROC trial. *J Natl Cancer Inst* 2021;113:742–51.
34. McCabe A, Martin S, Rowe S, Shah J, Morgan PS, Borys D, et al. Oxygen-enhanced MRI assessment of tumour hypoxia in head and neck cancer is feasible and well tolerated in the clinical setting. *Eur Radiol Exp* 2024;8:27.
35. Bluemke E, Bertrand A, Chu K-Y, Syed N, Murchison AG, Cooke R, et al. Oxygen-enhanced MRI and radiotherapy in patients with oropharyngeal squamous cell carcinoma. *Clin Transl Radiat Oncol* 2022;39:100563.
36. Telarovic I, Wenger RH, Pruschy M. Interfering with tumor hypoxia for radiotherapy optimization. *J Exp Clin Cancer Res* 2021;40:197.
37. O'Connor JPB, Carano RAD, Clamp AR, Ross J, Ho CCK, Jackson A, et al. Quantifying antivascular effects of monoclonal antibodies to vascular endothelial growth factor: insights from imaging. *Clin Cancer Res* 2009;15:6674–82.
38. Peled S, Vangel M, Kikinis R, Tempny CM, Fennessy FM, Fedorov A. Selection of fitting model and arterial input function for repeatability in dynamic contrast-enhanced prostate MRI. *Acad Radiol* 2019;26:e241–51.
39. Jayson GC, Zhou C, Backen A, Horsley L, Marti-Marti K, Shaw D, et al. Plasma Tie2 is a tumor vascular response biomarker for VEGF inhibitors in metastatic colorectal cancer. *Nat Commun* 2018;9:4672.
40. O'Connor JPB, Jackson A, Asselin M-C, Buckley DL, Parker GJM, Jayson GC. Quantitative imaging biomarkers in the clinical development of targeted therapeutics: current and future perspectives. *Lancet Oncol* 2008;9:766–76.
41. Datta A, Aznar MC, Dubec M, Parker GJM, O'Connor JPB. Delivering functional imaging on the MRI-linac: current challenges and potential solutions. *Clin Oncol (R Coll Radiol)* 2018;30:702–10.
42. Lehtio K, Eskola O, Viljanen T, Oikonen V, Grönroos T, Sillanmäki L, et al. Imaging perfusion and hypoxia with PET to predict radiotherapy response in head-and-neck cancer. *Int J Radiat Oncol Biol Phys* 2004;59:971–82.
43. Lassen P, Eriksen JG, Hamilton-Dutoit S, Tramm T, Alsner J, Overgaard J, et al. HPV-associated p16-expression and response to hypoxic modification of radiotherapy in head and neck cancer. *Radiother Oncol* 2010;94:30–5.