ARTICLE IN PRESS

Autoimmunity Reviews xxx (xxxx) xxxx



Contents lists available at ScienceDirect

Autoimmunity Reviews



journal homepage: www.elsevier.com/locate/autrev

Rituximab in adult minimal change disease and focal segmental glomerulosclerosis - What is known and what is still unknown?

Philipp Gauckler^{a,*}, Jae II Shin^{b,c,d}, Federico Alberici^{e,f}, Vincent Audard^g, Annette Bruchfeld^{h,ah}, Martin Buschⁱ, Chee Kay Cheung^{i,k}, Matija Crnogorac^l, Elisa Delbarba^m, Kathrin Ellerⁿ, Stanislas Faguer^{o,p}, Kresimir Galesic^l, Siân Griffin^q, Zdenka Hrušková^r, Anushya Jeyabalan^s, Alexandre Karras^t, Catherine King^u, Harbir Singh Kohli^v, Rutger Maas^w, Gert Mayer^a, Sergey Moiseev^x, Masahiro Muto^y, Balazs Odlerⁿ, Ruth J. Pepper^z, Luis F. Quintana^{aa}, Jai Radhakrishnan^s, Raja Ramachandran^v, Alan D. Salama^z, Mårten Segelmark^{ab}, Vladimír Tesař^r, Jack Wetzels^w, Lisa Willcocks^{ac}, Martin Windpessl^{ad,ae}, Ladan Zand^{af}, Reza Zonozi^{ag}, Andreas Kronbichler^{a,*}, for the RITERM study group

- ^c Division of Pediatric Nephrology, Severance Children's Hospital, Seoul 03722, Republic of Korea
- ^d Institute of Kidney Disease Research, Yonsei University College of Medicine, Seoul 03722, Republic of Korea
- ^e Nephrology Unit, ASST Spedali Civili di Brescia, Brescia, Italy
- ^f Department of Medical and Surgical Specialities, Radiological Sciences and Public Health, University of Brescia, Brescia, Italy
- ⁸ Department of Nephrology and Transplantation, Rare French Disease Centre "Idiopathic Nephrotic syndrome", Henri-Mondor/Albert-Chenevier Hospital Assistance
- Publique-Hôpitaux de Paris, Inserm U955, Team 21, Paris-East University, 94000 Créteil, France
- ^h Department of Renal Medicine, CLINTEC, Karolinska Institutet at Karolinska University Hospital, Stockholm, Sweden
- ⁱ Department of Internal Medicine III, University Hospital Jena, Friedrich-Schiller-University, Jena, Germany
- ^j Department of Cardiovascular Sciences, University of Leicester, Leicester, United Kingdom
- ^k John Walls Renal Unit, University Hospitals of Leicester NHS Trust, Leicester, United Kingdom
- ¹Department of Nephrology and Dialysis, Dubrava University Hospital, Avenija Gojka Suska 6, 10 000 Zagreb, Croatia
- ^m Department of Nephrology, University of Brescia, Hospital of Montichiari, Brescia, Italy
- ⁿ Clinical Division of Nephrology, Department of Internal Medicine, Medical University of Graz, Graz, Austria
- ^o Département de Néphrologie et Transplantation d'Organes, Centre de Référence des Maladies Rénales Rares, Centre Hospitalier Universitaire de Toulouse, 31000 Toulouse, France
- ^p Institut National de la Santé et de la Recherche Médicale, U1048 (Institut des Maladies Cardiovasculaires et Métaboliques-équipe 12), 31000 Toulouse, France
- ^q Department of Nephrology and Transplantation, University Hospital of Wales, Cardiff, UK ^r Department of Nephrology, 1st Faculty of Medicine, Charles University and General University Hospital, Prague, Czech Republic
- ^s Division of Nephrology, Columbia University Medical Center, NY, New York, USA
- ^t Service de Néphrologie, Hôpital Européen-Georges Pompidou, Assistance Publique des Hôpitaux de Paris, 75015 Paris, France
- ^u Centre for Translational Inflammation Research University of Birmingham Research Laboratories, Queen Elizabeth Hospital, Mindelsohn Way, Edgbaston, Birmingham B15 2WB, UK
- ^v Nephrology, Post Graduate Institute of Medical Education and Research, Chandigarh, India
- W Department of Nephrology, Radboud University Medical Center, PO Box 9101, 6500, HB, Nijmegen, Netherlands
- ^x Tareev Clinic of Internal Diseases, Sechenov First Moscow State Medical University, Moscow, Russia
- ^y Department of Nephrology, Juntendo University Faculty of Medicine, Tokyo, Japan
- ² University College London Department of Renal Medicine, Royal Free Hospital, London, UK
- ^{aa} Department of Nephrology and Renal Transplantation, Hospital Clínic, Centro de Referencia en Enfermedad Glomerular Compleja del Sistema Nacional de Salud (CSUR), Department of Medicine, University of Barcelona, IDIBAPS, Barcelona, Spain
- ^{ab} Department of Clinical Sciences Lund, University, Skane University Hospital, Nephrology Lund, Lund, Sweden
- ac Department of Renal Medicine, Vasculitis and Lupus Clinic, Addenbrooke's Hospital, Cambridge University Hospitals, Cambridge, UK
- ad Department of Internal Medicine IV, Section of Nephrology, Klinikum Wels-Grieskirchen, Wels, Austria
- ^{ae} Medical Faculty, Johannes Kepler University Linz, Altenberger Strasse 69, 4040 Linz, Austria
- af Division of Nephrology and Hypertension, Mayo Clinic, Rochester, MN, USA
- ^{ag} Division of Nephrology, Vasculitis and Glomerulonephritis Center, Massachusetts General Hospital, 101 Merrimac Street, Boston, MA 02114, USA
- ^{ah} Department of Health, Medicine and Caring Sciences, Linköping University, Linköping, Sweden.

* Corresponding authors. *E-mail addresses:* philipp.gauckler@i-med.ac.at (P. Gauckler), andreas.kronbichler@i-med.ac.at (A. Kronbichler).

https://doi.org/10.1016/j.autrev.2020.102671

Received 1 May 2020; Accepted 6 May 2020

1568-9972/ © 2020 The Author(s). Published by Elsevier B.V. This is an open access article under the CC BY license (http://creativecommons.org/licenses/BY/4.0/).

Please cite this article as: Philipp Gauckler, et al., Autoimmunity Reviews, https://doi.org/10.1016/j.autrev.2020.102671

^a Department of Internal Medicine IV (Nephrology and Hypertension), Medical University Innsbruck, Anichstrasse 35, 6020 Innsbruck, Austria

^b Department of Pediatrics, Yonsei University College of Medicine, Seoul 03722, Republic of Korea

ARTICLE INFO

Keywords: Nephrotic syndrome Rituximab Minimal change disease Focal segmental glomerulosclerosis Long-term remission Infections

ARTICLE IN PRESS

ABSTRACT

Primary forms of minimal change disease and focal segmental glomerulosclerosis are rare podocytopathies and clinically characterized by nephrotic syndrome. Glucocorticoids are the cornerstone of the initial immunosuppressive treatment in these two entities. Especially among adults with minimal change disease or focal segmental glomerulosclerosis, relapses, steroid dependence or resistance are common and necessitate re-initiation of steroids and other immunosuppressants. Effective steroid-sparing therapies and introduction of less toxic immunosuppressive agents are urgently needed to reduce undesirable side effects, in particular for patients whose disease course is complex. Rituximab, a B cell depleting monoclonal antibody, is increasingly used offlabel in these circumstances, despite a low level of evidence for adult patients. Hence, critical questions concerning drug-safety, long-term efficacy and the optimal regimen for rituximab-treatment remain unanswered. Evidence in the form of large, multicenter studies and randomized controlled trials are urgently needed to overcome these limitations.

1. Background

Nephrotic syndrome (NS) describes a clinical condition with heavy proteinuria, hypoalbuminemia, edema, hyperlipidemia and other associated features such as coagulation disorders and acute kidney injury. Minimal change disease (MCD) and primary focal segmental glomerulosclerosis (FSGS) are among the leading causes of primary NS in adults. The overall incidence of these glomerulopathies is very low (0.6–1.8 per 100,000 adults for MCD and FSGS) [1]. Uncertainty exists about the pathogenesis and optimal treatment strategies for MCD and FSGS, especially among adult patients [2]. In this review, we focus on the potential role of rituximab in adult MCD and primary FSGS.

Especially in childhood, the umbrella term idiopathic NS is still often used collectively for primary MCD and FSGS. MCD is the most common cause of idiopathic NS in childhood, accounting for up to 90% of cases. Because of its favorable course and high response rates to oral corticosteroids, renal biopsy is not performed routinely and the disease is thus termed 'steroid-sensitive nephrotic syndrome' in pediatric patients [3]. Prevalence and steroid responsiveness however decrease with age. Consequently, MCD accounts for only 10%-15% of adult patients with idiopathic NS and is associated with a longer time to remission under corticosteroid treatment and a higher risk of acute kidney injury [3,4]. Nonetheless, overall long-term prognosis for adults with MCD is still excellent with remission rates of 75%–90% and a low risk for end stage kidney disease (ESKD) < 5% [5]. The diagnosis MCD implies the absence of glomerular lesions on light microscopy (LM). Immunofluorescence for deposits is usually negative and extensive podocyte foot process effacement is detected by electron microscopy (EM) [3].

Primary FSGS is thought to be an immune-mediated podocytopathy accompanied by a characteristic focal pattern of glomerulosclerosis with five different histologic variants on LM. Similar histological findings on LM are observed in patients with secondary forms of FSGS which are a sign of adaptive glomerular changes due to excessive nephron workload and hyperfiltration [6-8]. In addition to adaptive glomerular changes, the term secondary FSGS encompasses various other conditions such as genetic, virus-associated or drug-induced forms, that often are difficult to distinguish from true idiopathic/primary FSGS and should be managed conservatively, aiming to control blood pressure and proteinuria [6,9]. Hence, establishing the correct diagnosis is crucial for the management of patients and an important hurdle in the recruitment of respective clinical trials. Interpretation of FSGS-studies is complex as mixed cohorts with primary and secondary disease forms are a frequent limitation [10,11]. In the following sections, we focus on primary FSGS (from this point abbreviated by 'FSGS' only) and the potential responsiveness to B cell-depleting therapies. In contrast to MCD, FSGS is generally a progressive disease with a tendency to develop ESKD. The strongest predictor of ESKD is resistance to immunosuppressive therapy and failure to achieve remission, with 5and 10-year kidney survival rates averaging 65% and 30% among these patients, respectively [12]. Even achieving partial remission is associated with significantly improved kidney survival rates compared to no

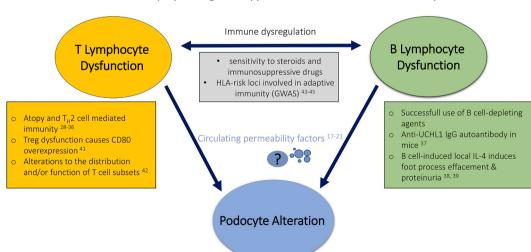

Current Pathophysiological Hypothesis of MCD And Primary FSGS

Fig. 1. Pathophysiology of minimal change disease and primary focal segmental glomerusclerosis.

MCD, minimal change disease; FSGS, focal segmental glomerulosclerosis; HLA, human leukocyte antigen; GWAS, genome-wide association studies; T_H2, T helper 2; CD, cluster of differentiation; UCHL1, Ubiquitin Carboxyl-Terminal Hydrolase L1; Ig, immunoglobulin; IL, interleukin.

remission [13,14].

2. Pathophysiology of disease

Historically, both terms are meant to describe two separate disease entities but there is an ongoing debate whether MCD and FSGS may represent one disease continuum with a common pathogenesis and a histological development from MCD to FSGS due to progressive podocyte injury [15]. The underlying mechanism of MCD and FSGS is not fully understood. Initial podocyte injury is regarded to be crucial in the pathogenesis of both MCD and FSGS but several causes are being discussed that might lead to podocyte depletion [6]. As depicted in Fig. 1, a dysregulation of adaptive immunity appears to be central in the pathogenesis of MCD and FSGS. The following section will outline different immunological processes involved.

2.1. Circulating permeability factors

There is some evidence suggesting that the presence of one or more circulating permeability factors that disrupt the podocyte integrity in primary FSGS [16,17]. The strongest clinical support for this hypothesis in FSGS is the high recurrence rate after kidney transplantation of about 30%-40% of patients, which may occur within hours of transplantation [18]. Circulating factors such as soluble urokinase plasminogen activator receptor, cardiotrophin-like cytokine factor-1 and anti-CD40 antibodies have been proposed as potential causative for FSGS but none have been validated and proven for their pathogenic role yet [19,20]. For MCD there is generally less evidence indicating the presence of circulating factors. Nonetheless, clinical observations made in 1974, such as remission induced by measles infection, occurrence of MCD in Hodgkin's disease and clinical response to immunosuppressive therapy, suggest a systemic abnormality of T cell function resulting in the secretion of a circulating factor [21]. The presence of a vascular permeability factor produced by lymphocytes in MCD patients was first described by Lagrue et al. in 1975 [17,22]. Since then various candidates such as the cytokines, interleukin (IL)-8 and IL-13, circulating hemopexin or podocyte-secreted, hyposialated angiopoietin-like 4 have been identified [23–26], but existing data remains inconsistent and unvalidated [17].

2.2. Atopy and eosinophils in the nephrotic syndrome

Involvement of T helper 2 (T_H2) cell-mediated immunity in the pathogenesis of idiopathic NS has been suggested [27]. This hypothesis matches with the frequently described associations between MCD and atopy, as the latter disposition is well-known to be driven by T_{H2} cell responses and elevated levels of IgE, IL-4 and IL-13 [28–32]. In children with idiopathic NS, serum levels of IgE and IL-13 correlated with disease activity, independently of atopic co-morbidities suggesting a co-incidence of atopy in children with idiopathic NS rather than a causal linkage [31–34]. Peripheral blood eosinophils are another classical diagnostic marker implicated in the pathogenesis of atopic diseases but its role in idiopathic NS is still unclear [35]. We suggest further research should aim at investigating the potential link of eosinophilia with idiopathic NS and the impact on clinically meaningful endpoints.

2.3. Possible contact points with rituximab – B cells and beyond

The role of B cells in the pathogenesis of MCD and FSGS has gained attention, mainly due to the successful use of B cell depleting agents, as further discussed below. This sheds new light on pathophysiological processes involved in these two glomerular diseases. Recently, an IgGantibody directed against Ubiquitin Carboxyl-Terminal Hydrolase L1 (UCHL1) was shown to cause podocyte detachment and associated with relapses of idiopathic NS in mice [36]. In a murine model, B cells activated locally in the kidney were able to induce glomerular injury and proteinuria by production of IL-4. In contrast, IL-4-deficient B cells did not induce proteinuria, whereas overexpression of IL-4 alone was

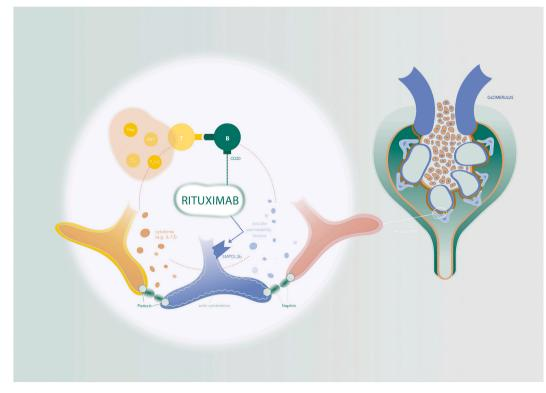

Fig. 2. Possible mode of action of rituximab in patients with minimal change disease and focal segmental glomerulosclerosis. CD, cluster of differentiation; Treg, T-regulatory cell; iNKT, invariant natural killer T cell; T_{FH} , T follicular helper cell; $T_H 1/2$, type 1/2 T helper cell; IL-13, interleukin 13; SMPDL-3b, sphingomyelin phosphodiesterase acid-like 3b.

sufficient to cause foot process effacement and proteinuria. Increased B cell numbers were present in the kidneys of children with FSGS compared with mesangio-capillary glomerulonephritis [37]. In kidney biopsies of patients with MCD, STAT6 activation (induced by IL-4) was increased, suggesting IL-4 exposure in these patients [38]. These observations suggest that B cells are involved in the pathogenesis of MCD and FSGS, possibly by production of cytokines, such as IL-4 [38]. Interestingly, IL-4 is the critical cytokine contributing to the risk of atopy and allergic diseases, triggering Ig class-switch to produce IgE and T cells to CD4⁺ T_H2 cells [39]. Recently, Shimada et al. postulated a "two-hit" theory to describe the pathogenesis of MCD. Accordingly, cytokines (e.g. IL-13), microbial products or allergens induce a direct stimulation of podocytes leading to the induction of CD80 (also named B7.1) as the initial hit. This causes an alteration of the podocyte structure and increases permeability. Under normal conditions, CD80 expression on podocytes is controlled by T regulatory (Treg) cytokines or production of cytotoxic T-lymphocyte antigen 4 (CTLA-4) and IL-10 by the podocyte itself. Hence, a second hit due to Treg dysregulation or impaired podocyte autoregulation is crucial and leads to sustained podocyte injury and MCD [40]. Modifications of T cell subsets were observed in patients enrolled in a multicenter, double-blind, and randomized trial assessing the efficacy of rituximab compared to a control group in childhood MCD. A decrease of CD4⁺CD25^{high}FoxP3^{high} Treg cells was associated with disease relapses, while rituximab-treated patients had a low relapse rate accompanied by a low frequency of CD4 CD8 double negative (CD3+CD4-CD8-) invariant natural killer T (iNKT) cells expressing an invariant T cell receptor a-chain (Va24). Rituximab was shown to specifically reduce the frequency of CD4⁺ follicular T cells (TFH cells) that drive naïve and memory B cells to differentiate into antibody-secreting cells (see Fig. 1). As relapses are associated with rapid reconstitution of switched memory B cells, the authors conclude that B cell depletion might induce qualitative alterations of TFH cells and thus inhibit reconstitution of switched memory B cells [41]. Recently, genome-wide association studies identified different HLA and non-HLA risk loci involved in adaptive immunity for childhood-onset steroid-sensitive NS, supporting the concept of an underlying immune dysregulation in the disease pathogenesis [42-44].

2.4. A hypothetical mode of action of rituximab in MCD and FSGS

B cells are involved in the pathogenesis of primary MCD and FSGS as illustrated in Fig. 2, and presumably, play more an indirect role, either through production of a circulating factor as proposed mainly for FSGS or by interaction with T cells as described in MCD.

Rituximab, a chimeric, monoclonal IgG1 antibody, exerts its B celldepleting effects via binding to CD20. Besides direct, cytotoxic effects (complement- and antibody-dependent), a diversity of indirect effects, including lipid raft modifications, kinase and caspase activation and effects on apoptotic/antiapoptotic molecules appear to play a crucial role for the observed variability in response to rituximab treatment

[45]. In addition, other B cell-independent mechanisms might be responsible for the antiproteinuric effects of rituximab seen in patients with renal disease. Besides modifying effects on T cell subsets, RTX might also lead to a depletion of a small number of T cells that coexpress both CD3 and CD20 (approximately 3%-5% of all circulating T cells), as reported in patients with multiple sclerosis [46]. A direct regulation of podocyte function has been postulated and sphingomyelin phosphodiesterase acid-like 3b (SMPDL-3b) proposed as such target [47]. Notably, while binding of rituximab to SMPDL-3b was shown in previous studies using fixed sample assays, Kim et al. could not reproduce this in an experimental in vivo setting with nonfixed cells [38]. In patients at high risk for recurrent FSGS after kidney transplantation. rituximab treatment was associated with a lower frequency of posttransplant nephrotic range proteinuria compared to historical controls. Additionally, rituximab partially prevented SMPDL-3b downregulation observed in podocytes treated with sera of patients with recurrent FSGS after transplantation [48]. In contrast, a benefit in preventing disease recurrence after transplantation was not confirmed in an observational study [49]. Krüppel-like factor 15, a zinc-finger transcription factor expressed in human podocytes, contributes to mediate the beneficial effects of glucocorticoid therapy via stabilization of the actin cytoskeleton of podocytes in both MCD and FSGS [50]. To date, the relevance of this finding in the discussion of rituximab efficacy is unclear.

3. Immunosuppression in MCD and FSGS

Existing treatment strategies are generally supported by a weak level of evidence as reflected in the current KDIGO Clinical Practice Guidelines for Glomerulonephritis 2012. Evidence is particularly scarce for adult MCD and FSGS, as most available data is derived from clinical trials in children and from observational studies. Supportive measures, such as antihypertensive, antiproteinuric and dietary approaches, are pivotal for all patients with proteinuric glomerular diseases [2]. MCD and FSGS generally show poor response to these measures, thus initial immunosuppressive therapy with corticosteroids is recommended for all patients with clinical features of nephrotic syndrome (evidence grade 1C) [12,51]. Current definitions for NS, complete (CR) and partial remission (PR) and corresponding disease courses are given in Table 1.

Initial response rates to oral glucocorticoid therapy with achievement of CR or PR in up to 75% of adult patients with MCD [4] and remission rates of 40% to 65% in FSGS are reasonable [54,55]. However, complicated disease courses due to i) steroid resistance (SR) (up to 27% in MCD [4], 40%-60% in FSGS [55,56]), ii) relapses after steroid tapering or withdrawal (65%-80% in MCD [5], 30%-70% in FSGS [57]) and iii) frequently relapsing (FR) disease (10%-30% in MCD [5]) are common. Of note, there is an ongoing discussion whether SR exists in MCD or if these patients rather have unsampled FSGS due to the focal nature of the disease [15]. In FSGS, a prolonged initial steroid therapy > 16 weeks appears to be crucial to achieve CR (15% for steroids < 16 weeks versus 61% for steroids > 16 weeks) [58].

Table 1

. .

Definitions of nephrotic syr	adrome in adult patients [12,52,53].
Steroid-dependent (SD)	Two relapses during or within 2 weeks of completing steroid therapy
Steroid-resistant (SR)	Persistence of proteinuria despite prednisone 1 mg/kg/d or 2 mg/kg every other day for > 4 months
Frequently relapsing (FR)	Two or more relapses within 6 months or four or more relapses within 1 year of achieving remission
Complete remission (CR)	Reduction of proteinuria to < 0.3 g/d or < 300 mg/g (< 30 mg/mmol) urine creatinine and normal serum creatinine and serum albumin > 3.5 g/dl (35 g/L)
Partial remission (PR)*	Reduction of proteinuria to $0.3-3.5 \text{ g/d} (300-3500 \text{ mg/g} [30-350 \text{ mg/mmol}])$ urine creatinine and stable serum creatinine (change in creatinine < 25%) or
	Reduction of proteinuria to $0.3-3.5 \text{ g/d}$ (300-3500 mg/g [30-350 mg/mmol]) urine creatinine and a decrease $> 50\%$ from baseline, and stable serum creatinine (change in creatinine $< 25\%$)
	*not seen in minimal change disease
Nephrotic syndrome (NS)	Heavy proteinuria $> 3.0-3.5$ g/d or > 3.0 g/g urine creatinine, peripheral edema and hypoalbuminemia $< 2.5-3.5$ g/dL (varying definitions in the literature)
Nephrouc syndrome (NS)	

Considering the toxicity of such high steroid doses, such recommendations are still controversial [59]. Conversely, a short-term (2 months) steroid regimen may be an effective treatment option for adult steroid-sensitive MCD patients [60].

Calcineurin inhibitors (CNI), alkylating agents and antimetabolites are commonly used steroid sparing agents in MCD and FSGS. Tacrolimus monotherapy [61] or in combination with low-dose steroids [62] may be an option to a conventional glucocorticoid regimen as initial therapy for adult MCD. Nonetheless, these alternative agents are so far only recommended as second- or third-line agents in adults with FR or SD MCD and FSGS [12,51,59].

Cyclophosphamide, cyclosporine alone or cyclosporin in a steroidcombined regimen have all shown efficacy as first-line therapy in adult patients with SD or FR MCD [63-65]. In a Chinese study including adult patients with SR/SD MCD, tacrolimus was equally effective compared with cyclophosphamide in inducing and maintaining remission and might induce remission more rapidly than intravenous pulse cyclophosphamide [66,67]. Whereas CNIs block T cell activation and stabilize actin directly in podocytes, mycophenolate mofetil has an antiproliferative effect on both B and T cells. In a retrospective review of adult MCD cases by Waldman et al., mycophenolate mofetil was studied as second-line agent in 14 patients (7 SD, 4 SR, 3 partial steroid responders) showing remission in 64% of patients (6/7 SD, 1/4 SR) [4]. A recent multicenter clinical trial found no superiority of a low-dose oral steroid therapy plus mycophenolate mofetil compared with a conventional oral steroid therapy alone after 4 weeks of treatment, at least for the first episode of MCD [68].

In FSGS, one randomized controlled trial (RCT) showed that cyclosporin in combination with low-dose prednisone is superior to prednisone alone in preserving renal function and achieving CR or PR [69]. However, the active treatment period with cyclosporin was only six months in this study and relapses were common after remission, occurring in 60% of remitters by week 78 [69]. Another five-year followup study showed higher remission rates of cyclosporin with prednisolone (85.7%) compared to azathioprine with prednisolone (80%) and prednisolone alone (62.5%) [54]. Tacrolimus monotherapy might be another option as first-line therapy for adult FSGS [70]. The efficacy of mycophenolate mofetil alone compared to steroids has never been tested. One RCT compared a 12-months course of cyclosporin to a combination of oral pulse dexamethasone and mycophenolate mofetil in 93 children and 45 young adults with SR FSGS and used six primary outcome levels of proteinuria response. No difference was seen in achieving PR or CR in the first year (primary outcome) in both, adults and children. Nevertheless, good outcome levels (level one to three) were achieved in 45.9% of cyclosporin treated and 33.3% in the combined dexamethasone/ mycophenolate mofetil group. Additionally, there was no significant difference in maintaining remission for 26 weeks after cessation of treatment (main secondary outcome) among the two subgroups [71]. As the study was underpowered and secondary forms of FSGS were likely included, results may be interpreted cautiously [72]. One open label randomized pilot study from India compared the efficacy (measured end point was change in urinary protein/ creatinine ratio) of mycophenolate mofetil in combination with prednisolone to prednisolone alone. After 6-months, the mycophenolate mofetil-based regimen was as effective as steroids alone but remission was induced faster and steroid exposure could be reduced [73]. Additional treatment with chlorambucil in combination with steroids showed a lack of efficacy in a RCT [74]. In complicated disease courses, including SD, SR or FR FSGS, the same agents have been evaluated in a few randomized and observational studies [55]. One RCT compared tacrolimus and cyclophosphamide, both in combination with prednisone, in adult patients with SR or SD FSGS and showed similar efficacy of both regimens. Six- and twelve-month remission rates were 67% and 73% in the tacrolimus-group, compared with 56% and 67% in the cyclophosphamide-group [75]. Other immunosuppressive agents have been tested in small trials or case series such as levamisole,

mizoribine, tumor necrosis factor- α inhibitors, pirfenidone, fresolimumab, saquinivir and sirolimus [6] and the results have been reviewed elsewhere [57].

Each of the described steroid sparing agents has major disadvantages. CNI and antimetabolites show frequent relapse rates after withdrawal in both MCD and FSGS [76]. CNI lead to nephrotoxicity with prolonged use and serum levels need to be monitored tightly whereas mycophenolate mofetil has dose-dependent effects on the gastrointestinal system and bone marrow [3]. Alkylating drugs like cyclophosphamide are very efficient but have major toxic side effects including infertility, urotoxicity and oncogenicity [77]. Neoplastic complications of alkylating drugs may occur years or even decades after treatment exposure [78]. Thus, most trials may have underestimated the true number of malignancies attributable to the treatment and thus the malignancy risk of these agents. In view of the availability of modern, effective and well tolerated drugs these limitations argue for alternatives in the management of MCD and FSGS.

4. Rituximab

Rituximab is approved for the treatment of non-Hodgkin's lymphoma, rheumatoid arthritis (RA) and ANCA-associated vasculitis (AAV) by the U.S. Food and Drug Administration (FDA) and European Medicines Agency (EMA). Beyond that, rituximab is increasingly used off-label in various autoimmune diseases, including myasthenia gravis, systemic lupus erythematosus, idiopathic thrombocytopenic purpura and Sjögren syndrome [79].

4.1. Safety

In these indications, rituximab showed a favorable long-term safety profile [80]. Infusion-related reactions are frequent, manifesting as an immediate hypersensitivity reaction. A pooled analysis of patients with RA reported infusion-related reactions in about 25% of patients during the first infusion with less than 1% of cases considered as serious [81]. Thus, pretreatment with paracetamol, antihistamines and corticosteroids is recommended [80]. Hepatitis B virus (HBV) reactivation in HBsAg-negative/ HBcAb-positive patients following rituximab has been reported and can be prevented by HBV-screening and antiviral prophylaxis [80]. Severe infectious complications, such as Pneumocystis jirovecii pneumonia (PCP) and progressive multifocal leukencephalopathy (PML) due to reactivation of JC virus are rare but potentially fatal complications, mainly described among patients with lymphoproliferative disorders and concomitant or previous exposure to other immunosuppressive agents [80,82]. To our knowledge, no case of PML has been reported in patients treated with rituximab monotherapy. Given the fact that rituximab treatment often allows tapering or withdrawal of other immunosuppressants, the true risk of severe infections attributable to rituximab is unclear [83]. Infectious complications are typically reported in patients with pre-existing immune defects, significant comorbidities or concomitant intense immunosuppression [84]. Among patients with RA, the overall serious infection rate was 4.31 per 100 patient-years [81]. A slightly higher risk was found among 370 patients with various autoimmune diseases, with a rate of serious infections of 5.3 per 100 patient-years during rituximab therapy [85]. Importantly, infection rates vary between indications, an observation that may be at least partly explained by different steroid-regimes. A higher infection rate is seen in patients with AAV, as shown in the landmark trials RAVE and RITUXVAS [86-88]. In RITUXVAS, 21.2 serious infections per 100 patient-years were seen [87]. Reported rates in observational studies are even higher and trimethoprim-sulfamethoxazole prophylaxis should be considered in these patients [89,90]. In contrast, low infection rates are reported in patients with NS. In a retrospective analysis of 24 adult patients who received rituximab for membranous nephropathy (n = 11), MCD (n = 7), FSGS (n = 4) and membranoproliferative glomerulonephritis (n = 2) only one single serious infection (1.6 per

100 patient-years) was reported (bronchopneumonia), but fully recovered after a course of antibiotics [91]. NEMO, a prospective off-on trial, evaluated the effects of rituximab in 10 children and 20 adults with MCD, mesangial proliferative glomerulonephritis and FSGS. After one year of follow-up 5 serious infections were observed in the adult subgroup (25 per 100 patient-years). At the time of infection, all patients were still receiving concomitant immunosuppressive treatment and all fully recovered [92]. In contrast, no serious infectious complications were observed in a number of studies [93–98]. Non-uniform reporting of serious infectious complications may explain these differences and information from RCTs are expected to inform about the true infectious risk of rituximab in these diseases. A detailed overview of infectious complications is provided in supplementary Table 1 (see supplementary appendix).

Hypogammaglobulinemia and late-onset neutropenia are two other side effects associated with rituximab [80]. Patients with nephrotic syndrome might be at particular risk for persistent hypogammaglobulinemia and, in children, low IgG levels at baseline appear to increase the risk [99,100]. Thus, monitoring levels of immunoglobulins after rituximab application may be informative, especially in patients with recurrent infections, to identify the actual risk of hypogammaglobulinemia in these patients and potentially predict the infection risk.

Long-term data evaluating the malignancy risk after rituximab in renal disease is scarce. A retrospective study analyzing the malignancy risk of 323 patients with AAV over a mean follow-up of 5.6 years showed that rituximab-treated patients had a lower malignancy risk than cyclophosphamide-treated patients. Notably, rituximab was not associated with an increased malignancy risk in patients with AAV compared with the general population [101]. In the above-mentioned safety-study by van den Brand et al., three blood malignancies and five solid cancers (two of them fatal) were observed and possibly related to the combined therapy of an alkylating agent (cyclophosphamide or chlorambucil) with corticosteroids during a period of 40 months followup of patients with membranous nephropathy. In comparison, 2 solid cancers were observed in the rituximab-group and assessed as unrelated to treatment by physicians directly in charge of the patients [102]. Corresponding long-term follow-up data for rituximab in MCD and FSGS is not available. To address this appropriately, studies with a follow-up period of 60 months or longer are needed.

4.2. Dosing

4.2.1. Initial dosing

The optimal initial dosing of rituximab for off-label indications remains unknown. A classic four-dose protocol consisting of 4 weekly doses of 375 mg/m^2 of body surface area is used for hematologic indications, whereas a regimen of 2 applications of 1 g fixed-dose two weeks apart is used in RA. For adults with MCD or FSGS the optimal initial dosing remains unknown. Different dosing protocols (375 mg/m² of one to four weekly doses or 1 g once or on day 1 and 15) were used in subgroups of a few retrospective studies [93-95,97,103,104] and 3 prospective trials [92,96,105]. Here, either no correlation was found between the different treatment protocols [93,94] or no conclusions could be made because of the small size of the treated subgroups [95]. There is some evidence that even a single-dose of rituximab (375 mg/ m²) may be effective to induce remission and reduce relapse rates in adult MCD and FSGS [92,105]. Larger, controlled trials are urgently needed to allow comparisons between different dosing protocols in MCD and FSGS.

4.2.2. Subsequent dosing

Rituximab usually persists in the circulation for 3 to 6 months, followed by recovery of B cells to pretreatment levels by 12 months [106]. In patients with nephrotic range proteinuria however, drug half-life is shortened due to urinary loss of rituximab [80]. Correspondingly, lower rituximab levels were reported in proteinuric patients with membranous nephropathy compared to non-proteinuric patients with RA who received the same dosing regimen [107]. Hence, a shorter half-life of rituximab among patients with NS may require respective adaptions in rituximab-dosing [108]. In MCD and FSGS, the optimal

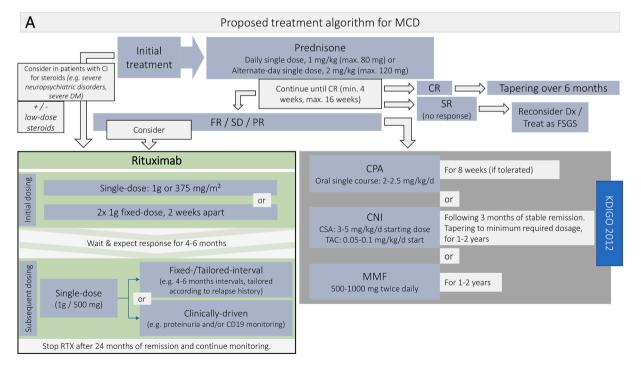

Fig. 3. Proposed algorithm for the application of rituximab in minimal change disease.

MCD, minimal change disease; CI, contraindication; DM, diabetes mellitus; CR, complete remission; SR, steroid-resistance; Dx, diagnosis; FSGS, focal segmental glomerulosclerosis; FR, frequently relapsing, SD, steroid-dependent; PR, partial remission; CPA, cyclophosphamide; CNI, calcineurin inhibitors; CSA, cyclosporin A; TAC, tacrolimus; MMF, mycophenolate mofetil; CD, cluster of differentiation; RTX, rituximab.

timing and dosing of rituximab-reapplication to either maintain remission or in disease relapse are not known. After B cell depletion, reemergence begins with CD19⁺ transitional B cells, thus measuring CD19⁺ B cells was proposed for monitoring rituximab-treatment in RA [109]. Another rationale supporting CD19-monitoring was a maskingeffect of CD20 antigen upon rituximab-binding. However, this could not be confirmed ultimately [110] and additional evidence exists that rituximab might interfere with CD19 expression as well [111]. Although B cell reconstitution after rituximab is associated with a certain risk for disease recurrence, remission may last despite complete B cell recovery and relapses can occur in the presence of sustained depletion of B cells [112–115]. Hence, B cell recovery after rituximab appears to be an unreliable marker to predict relapses in patients with NS [116]. Delayed reconstitution of switched memory B cells may be useful to predict relapses in those patients [116]. Additionally, an increase in the CD4⁺/CD8⁺ T cell ratio after rituximab was observed but no association with the individual relapse risk could be drawn [116].

Currently, no guideline exists for the use of rituximab in MCD and FSGS. A possible treatment algorithm how and when rituximab may be applied in these entities is provided in Fig. 3 for MCD and Fig. 4 for FSGS.

4.3. Efficacy

Treatment with rituximab, despite the paucity of efficacy data, changed the therapeutic landscape in both diseases. While reduction/ withdrawal of steroids and concomitant immunosuppression was possible in most cases, relapse rates remained low and were significantly reduced compared to time periods before rituximab administration. Retrospective studies with long term follow-up provided evidence that relapse free survival can be achieved in the long run, which argues for an immunologic switch at least in some patients. Table 2 provides an overview of trials investigating the efficacy and safety of rituximab in MCD and FSGS. Respective RCTs for this indication are limited to pediatric studies.

Less evidence supports the use of rituximab in adult patients with MCD or FSGS. A long-term follow-up of 16 adult patients with SD/SR/

FR MCD treated with rituximab together with steroids showed CR in 13 patients enabling discontinuation or tapering of steroids. At a median follow-up of 44 months, 8 patients remained in remission and relapses occurred in 7 patients with re-application of rituximab in 4 of these, while one patient had no response to therapy [103]. In another retrospective analysis of 17 adult patients with SD/FR MCD, rituximab treatment led to a significant reduction of relapses per year (1.32 + / - 0.85 to 0.16 + / - 0.21, p < 0.05) and tapering of concomitant steroid therapy [93]. In this study, relapse rates were lower in patients who received rituximab in remission compared to those not in remission (20% and 57%, respectively). In NEMO, total relapses decreased from 88 to 22 during one year of follow-up, compared with the year before RTX application. The steroid maintenance dose per patient decreased from a median of 0.27 mg/kg to 0 mg/kg (p < 0.001). The effects were significant across all subgroups (children, adults, MCD and FSGS) [92].

A retrospective study of the Spanish GLOSEN registry compared 50 adult patients with SD/FR NS treated with steroids rituximab in combination with another immunosuppressant. While 28 patients received additional rituximab treatment, 22 patients served as control group. CR was achieved in 82% in the rituximab group versus 63% in the control group. The relapse rate per year before and after rituximab application was significantly reduced (p < 0.001) and additional immunosuppressants to achieve sustained remission were lower in the rituximab group than in the control group. The baseline relapse rate before rituximab treatment was significantly higher in the rituximab group than in the control group, thus a direct comparison between the groups was not possible [94]. Guitard et al. evaluated 41 adults with MCD receiving rituximab in a multicenter retrospective study. Overall response, defined as remission of NS and withdrawal of at least one immunosuppressant, was achieved in 78%. In the median follow-up period of 39 months, relapses occurred in 18 responders (56%). Of these, 17 received a second course of rituximab leading to clinical response. 9 patients had sustained remission even after B cell recovery [95]. In 2014, we analyzed available study data (14 studies) of adult patients (n = 86) with SD/FR MCD (n = 77) or FSGS (n = 9) regarding relapses before and after rituximab treatment. Treatment with rituximab reduced the number of relapses per year from 1.3 (0-9) before

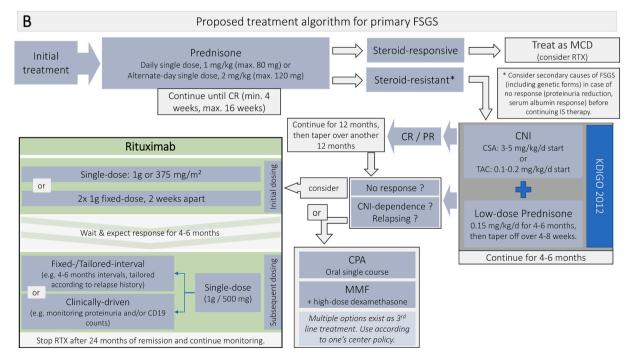

Fig. 4. Proposed algorithm for the application of rituximab in primary focal segmental glomerulosclerosis.

FSGS, focal segmental glomerulosclerosis; CR, complete remission; MCD, minimal change disease; RTX, rituximab; IS, immunosuppressive; CNI, calcineurin inhibitors; CSA, cyclosporin A; TAC, tacrolimus; PR, partial remission; CPA, cyclophosphamide; MMF, mycophenolate mofetil; CD, cluster of differentiation.

First author, (study)	Year	Design	Patients	RTX / Immunosuppression	FU	Proteinuria	Relapse
Bruchfeld [103]	2014	Retrospective	16 adults, SD/SR/FR MCD	RTX (different regimes) + CS +/- RTX re-application	44 months (median, 12–17)	Initial CR \pm PR: 93.8% CR \pm PR at end of FU: 50%	RR at end of FU: 43.8%
Munyentwali [93]	2013	Retrospective	17 adults, SD/FR MCD	RTX (different regimes) +/- RTX re- application	29.5 months (median, 5.1–82)		<u>RR</u> : 39%; <u>Reduction of RR per year</u> : from 1.32 + / - 0 85 before to 0.16 + / - 0.21
Ruggenenti, (NEMO) [92]	2014	Prospective, multicenter, off-on	10 children, 20 adults, SD/FR MCD, MesGN, FSGS	RTX (single-dose or $2 \times 375 \text{ mg/m}^2$)	12 months before and after RTX		$\frac{1}{100}$ $\frac{1}$
							40% in adults 54.5% in MCD/MesGn versus 37.5% in FSGS
DaSilva [94]	2017	Retrospective, multicenter (GLOSEN registry)	28 (RTX) + 22 (control) adults, SD/FR MCD/MesGN ($n = 42$) / FSGS ($n = 8$)	CS + additional IS +/- RTX		CR: 82% (RTX) versus 63% (control)	Reduction of RR per year: $1.1 + / -$ 0.63 versus 0.01 + / - 0.02 ($p < 0.0001$) RR after RTX: FSGS > MCD ($p = 0.02$)
Guitard [95]	2014	Retrospective, multicentre	41 adults, SD/FR MCD	RTX (different regimes) +/- RTX re- application +/- additional IS	39 months (median, 6–71)	<u>CR</u> : 61%, <u>PR</u> : 17%	<u>RR</u> : 56% of responders; median time to relapse: 18 months (3–36)
Roccatello [96]	2017	Prospective	8 adults, FSGS (complex)	High-dose RTX (8 weekly 375 mg/m ²)	29.1 months (median, 24–42)	Non-significant reduction from 5.3 ± 1.9 g/day before to 3.9 + / - 1.8 g/day after RTX	
Fernandez-Fresnedo [97]	2009	Retrospective, multicenter (GLOSEN registry)	8 adults, SR FSGS	RTX (different regimes) +/- re- applications; several IS prior and concomittant to RTX	16.4 months (mean, 12–24)	Non-significant reduction from $14.0 + / - 4.9$ g/d before to 10.5 $+ / - 4.9$ g/d after RTX	
Colliou [104]	2019	Retrospective, multicentre	23 adults (≥ 60 years), MCD/ FSGS; (out of 116 total)	RTX alone $(n = 1)$, + CS $(n = 21)$, + CNI $(n = 1)$	34 months (median, 11.8–56.5), (total patients)	<u>CR</u> : 14/23 (61%), <u>PR</u> : 4/23 (17%)	<u>RR</u> : 7/23 (30%); <u>Median time to relapse</u> : 13 months (no differentiation of mixed cohort noscible)
Ramachandran [98]	2019	Prospective, singlecentre; (RTX to maintain remission)	24 adults (17–48 years), SD/SR MCD ($n = 11$)/FSGS ($n = 13$) with CNI-dependence	RTX 1 × 375 mg/m ² +/- additional low-dose (100 mg); +/- additional IS	12 months	<u>Overall-CR:</u> 54%, <u>-PR</u> : 25% <u>MCD-CR</u> : 100% <u>FSGS-CR</u> : 38%, <u>-PR</u> : 38% <u>SD-CR</u> : 93%, <u>-PR</u> : 7% SR-CR: 22%, PR: 44%	RR: 8/24 (33%) Median time to relapse: 7 months

SD, steroid-dependent; SR, steroid-resistant; FR, frequently relapsing; CS, corticosteroid; RTX, rituximab; CR, complete remission; PR, partial remission; FU, follow-up; RR, relapse rate; MesGn, mesangial proliferative glomerulonephritis; IS, immunosuppressants; CNI, calcineurin inhibitor.

ARTICLE IN PRESS

8

Autoimmunity Reviews xxx (xxxx) xxxx

rituximab to 0 (0–2) after rituximab (p < 0.001), while proteinuria decreased from 2.43 (0–15) g/day to 0 (0–4.89) g/day (p < 0.001), respectively [117]. Of note, the number of patients with FSGS included in this study was small (n = 9) and all were steroid-responsive.

Roccatello et al. reported results of eight patients with FSGS having major risk factors precluding corticosteroids or conventional immunosuppression who received high-dose rituximab (8 weekly doses of 375 mg/m²) and were prospectively followed up for a minimum of 2 years. Only one patient showed an improvement of proteinuria and renal function while 7 patients did not respond and had persistent proteinuria in nephrotic range [96]. The low response rate might be attributed at least partially to a high number of secondary forms of FSGS among the cohort, as the included patients were comparably old with a high rate of co-morbidities and heterogenous biopsy characteristics (only 2 out of 8 patients showed widespread podocyte foot process effacement). Similar negative findings were reported from the GLOSEN registry. Of eight patients with SR FSGS and previous failure of at least one additional immunosuppressant, only three showed a positive influence of rituximab [97]. In a recent retrospective multicenter study of older patients (≥ 60 years) receiving immunosuppressive therapy for MCD/FSGS, rituximab induced CR or PR in 18 out of 23 individuals [104]. In a recent prospective single-centre study from India, 24 patients (mean age 24.29 years, 17–48) with SD/SR MCD (n = 11) or FSGS (n = 13) and CNI-dependence, rituximab was used to maintain remission. All patients were in CR or PR at the time of rituximab -administration. After 12 months, patients with MCD and SD NS had excellent outcomes with CR occurring in 100% and 93% respectively, while patients with FSGS or SR NS could maintain CR in only 38% and 22% respectively [98]. Considering the complexity of the study population (dependence to CS and CNI) and the study design (rituximab use for maintenance treatment), comparisons of these results with other studies are limited. It should be emphasized that several of the presented studies have significant limitations, mainly due to mixed cohorts of patients with MCD and FSGS or patients diagnosed as idiopathic NS without further differentiation. Furthermore, reported patients had varying previous treatment modalities and response definitions, declared as SD, SR, or FR. Presumably, a proportion of patients diagnosed as SD/SR/FR FSGS actually exhibit an underlying secondary cause of disease and therefore show no response to any immunosuppressive agent.

Currently, three controlled trials have been initiated independently in order to assess the efficacy and safety of rituximab in adult MCD and FSGS. TURING (EudraCT: 2018–004611-50) is a randomized, doubleblind, placebo-controlled trial investigating safety and efficacy of rituximab in combination with steroids to steroids alone in 112 patients with relapsing or newly diagnosed MCD or FSGS. RIFIREINS (NCT03970577) is a French multicenter trial of 98 adult patients with a first episode of MCD comparing the efficacy of rituximab versus steroids to maintain remission. Lastly, a smaller open-label RCT (NCT03298698) will compare continued treatment with high-dose prednisone to treatment with rituximab in adult patients with MCD/ FSGS unresponsive to 8 weeks of high-dose prednisone.

Taken together, rituximab appears to be a promising strategy for FR/SD MCD to reduce relapse rates and corticosteroid exposure, although the evidence is still limited. The efficacy data in patients with FSGS are conflicting so far.

5. Conclusion

NS in adults due to MCD or FSGS is a heterogenous disease complex with a highly variable clinical course. Current treatment strategies are based on supportive, antiproteinuric measures and immunosuppressive agents such as steroids, alkylating agents and CNIs. Steroid-dependence/resistance or frequent relapses require prolonged drug exposure resulting in high rates of adverse events attributable to these drugs [118]. B cells are involved in the pathogenesis of MCD and FSGS, giving a rationale for a targeted therapy in both entities. While efficacy and safety of rituximab are shown for several autoimmune-mediated diseases, clinical data supporting its use in MCD and FSGS is still limited. Consequently, rituximab is still a second line treatment option for these entities, reserved for patients with a complex disease course or with contraindication for first-line agents. Several ongoing RCTs will hopefully provide evidence-based data in the upcoming years. Until then, several questions related to the use of rituximab in these patients remain unanswered [119]. Drug-safety and long-term efficacy, the optimal regimen for rituximab-application, prediction of relapses after rituximab and the role of peripheral blood eosinophils in adult MCD and FSGS are central issues that we aim to address with RITERM, a multicenter, international, retrospective study.

Author contributions

PG and AK designed the study. PG wrote the first draft of the manuscript. All other co-authors critically revised the manuscript, carried out major modifications and approved the final version.

Declaration of Competing Interest

VA reports grants from ADDMEDICA, outside the submitted work; AB reports consulting fees from Chemocentryx, from Merck/MSD and from Astra Zeneca, outside the submitted work; MB reports lecture fees from Boehringer Ingelheim, from Bristol-Myers Squibb, from Novartis, travel support from Hexal, lecture fees and travel support from Vifor Fresenius and lecture fee from Servier, outside the submitted work; CKC reports grants from GlaxoSmithKline, grants and consultancy fees from Retrophin, outside the submitted work; SF reports lecture fees from VIFOR Pharma, outside the submitted work; CK reports being funded by National Institute for Health Research (NIHR) as academic clinical fellow (ACF), during the conduct of the study. All the other authors declared no competing interests.

Appendix A. Supplementary data

Supplementary data to this article can be found online at https://doi.org/10.1016/j.autrev.2020.102671.

References

- McGrogan A, Franssen CF, de Vries CS. The incidence of primary glomerulonephritis worldwide: a systematic review of the literature. Nephrol Dial Transplant 2011;26(2):414–30.
- [2] Floege J, Amann K. Primary glomerulonephritides. Lancet.
- 2016;387(10032):2036–48.
- [3] Vivarelli M, Massella L, Ruggiero B, Emma F. Minimal change disease. Clin J Am Soc Nephrol 2017;12(2):332–45.
- [4] Waldman M, Crew RJ, Valeri A, et al. Adult minimal-change disease: clinical characteristics, treatment, and outcomes. Clin J Am Soc Nephrol 2007;2(3):445–53.
- [5] Korbet SM, Whittier WL. Management of Adult Minimal Change Disease. Clin J Am Soc Nephrol 2019;14(6):911–3.
- [6] Rosenberg AZ, Kopp JB. Focal Segmental Glomerulosclerosis. Clin J Am Soc Nephrol 2017;12(3):502–17.
- [7] Fogo AB. Causes and pathogenesis of focal segmental glomerulosclerosis. Nat Rev Nephrol 2015;11(2):76–87.
- [8] Fogo AB, Lusco MA, Najafian B, Alpers CE. AJKD atlas of renal pathology: focal segmental glomerulosclerosis. Am J Kidney Dis 2015;66(2):e1–2.
- [9] Sethi S, Glassock RJ, Fervenza FC. Focal segmental glomerulosclerosis: towards a better understanding for the practicing nephrologist. Nephrol Dial Transplant 2015;30(3):375–84.
- [10] Zand L, Glassock RJ, De Vriese AS, Sethi S, Fervenza FC. What are we missing in the clinical trials of focal segmental glomerulosclerosis? Nephrol Dial Transplant 2017;32(suppl_1):i14–21.
- [11] Schmidt A, Mayer G. The diagnostic trash bin of focal and segmental glomerulosclerosis-an effort to provide rational clinical guidelines. Nephrol Dial Transplant 1999;14(3):550–2.
- [12] KDIGO. Chapter 6: Idiopathic focal segmental glomerulosclerosis in adults. Kidney Int Suppl (2011) 2012;2(2):181–5.
- [13] Troyanov S, Wall CA, Miller JA, Scholey JW, Cattran DC. Toronto

glomerulonephritis registry G. focal and segmental glomerulosclerosis: definition and relevance of a partial remission. J Am Soc Nephrol 2005;16(4):1061–8.

- [14] Troost JP, Trachtman H, Nachman PH, et al. An outcomes-based definition of proteinuria remission in focal segmental glomerulosclerosis. Clin J Am Soc Nephrol 2018;13(3):414–21.
- [15] Maas RJ, Deegens JK, Smeets B, Moeller MJ, Wetzels JF. Minimal change disease and idiopathic FSGS: manifestations of the same disease. Nat Rev Nephrol 2016;12(12):768–76.
- [16] McCarthy ET, Sharma M, Savin VJ. Circulating permeability factors in idiopathic nephrotic syndrome and focal segmental glomerulosclerosis. Clin J Am Soc Nephrol 2010;5(11):2115–21.
- [17] Maas RJ, Deegens JK, Wetzels JF. Permeability factors in idiopathic nephrotic syndrome: historical perspectives and lessons for the future. Nephrol Dial Transplant 2014;29(12):2207–16.
- [18] Verani RR, Hawkins EP. Recurrent focal segmental glomerulosclerosis. A pathological study of the early lesion. Am J Nephrol 1986;6(4):263–70.
- [19] Kronbichler A, Saleem MA, Meijers B, Shin JI. Soluble Urokinase receptors in focal segmental glomerulosclerosis: a review on the scientific point of view. J Immunol Res 2016;2016:2068691.
- [20] Konigshausen E, Sellin L. Circulating permeability factors in primary focal segmental glomerulosclerosis: a review of proposed candidates. Biomed Res Int 2016;2016:3765608.
- [21] Shalhoub RJ. Pathogenesis of lipoid nephrosis: a disorder of T-cell function. Lancet. 1974;2(7880):556–60.
- [22] Lagrue G, Xheneumont S, Branellec A, Hirbec G, Weil B. A vascular permeability factor elaborated from lymphocytes. I. Demonstration in patients with nephrotic syndrome. Biomedicine. 1975;23(1):37–40.
- [23] Lai KW, Wei CL, Tan LK, et al. Overexpression of interleukin-13 induces minimalchange-like neptropathy in rats. J Am Soc Nephrol 2007;18(5):1476–85.
- [24] Garin EH, Blanchard DK, Matsushima K, Djeu JY. IL-8 production by peripheral blood mononuclear cells in nephrotic patients. Kidney Int 1994;45(5):1311–7.
- [25] Cheung PK, Klok PA, Baller JF, Bakker WW. Induction of experimental proteinuria in vivo following infusion of human plasma hemopexin. Kidney Int 2000;57(4):1512–20.
- [26] Clement LC, Avila-Casado C, Mace C, et al. Podocyte-secreted angiopoietin-like-4 mediates proteinuria in glucocorticoid-sensitive nephrotic syndrome. Nat Med 2011;17(1):117–22.
- [27] van den Berg JG, Weening JJ. Role of the immune system in the pathogenesis of idiopathic nephrotic syndrome. Clin Sci (Lond) 2004;107(2):125–36.
- [28] Meadow SR, Sarsfield JK. Steroid-responsive and nephrotic syndrome and allergy: clinical studies. Arch Dis Child 1981;56(7):509–16.
- [29] Lagrue G, Laurent J, Rostoker G. Food allergy and idiopathic nephrotic syndrome. Kidney Int Suppl 1989;27:S147–51.
- [30] Wei CC, Lin CL, Shen TC, Sung FC. Occurrence of common allergic diseases in children with idiopathic nephrotic syndrome. J Epidemiol 2015;25(5):370–7.
- [31] Youssef DM, Elbehidy RM, El-Shal AS, Sherief LM. T helper 1 and T helper 2 cytokines in atopic children with steroid-sensitive nephrotic syndrome. Iran J Kidney Dis 2015;9(4):298–305.
- [32] Abdel-Hafez M, Shimada M, Lee PY, Johnson RJ, Garin EH. Idiopathic nephrotic syndrome and atopy: is there a common link? Am J Kidney Dis 2009;54(5):945–53
- [33] Salsano ME, Graziano L, Luongo I, Pilla P, Giordano M, Lama G. Atopy in childhood idiopathic nephrotic syndrome. Acta Paediatr 2007;96(4):561–6.
- [34] Cheung W, Wei CL, Seah CC, Jordan SC, Yap HK. Atopy, serum IgE, and interleukin-13 in steroid-responsive nephrotic syndrome. Pediatr Nephrol 2004;19(6):627–32.
- [35] Gauckler P, Shin JI, Mayer G, Kronbichler A. Eosinophilia and kidney disease: more than just an incidental finding? J Clin Med 2018;7(12).
- [36] Jamin A, Berthelot L, Couderc A, et al. Autoantibodies against podocytic UCHL1 are associated with idiopathic nephrotic syndrome relapses and induce proteinuria in mice. J Autoimmun 2018;89:149–61.
- [37] Benz K, Buttner M, Dittrich K, Campean V, Dotsch J, Amann K. Characterisation of renal immune cell infiltrates in children with nephrotic syndrome. Pediatr Nephrol 2010;25(7):1291–8.
- [38] Kim AH, Chung JJ, Akilesh S, et al. B cell-derived IL-4 acts on podocytes to induce proteinuria and foot process effacement. JCI Insight 2017;2(21).
- [39] Rosenwasser LJ. Interleukin-4 and the genetics of atopy. N Engl J Med 1997;337(24):1766–7.
- [40] Shimada M, Araya C, Rivard C, Ishimoto T, Johnson RJ, Garin EH. Minimal change disease: a "two-hit" podocyte immune disorder? Pediatr Nephrol 2011;26(4):645–9.
- [41] Boumediene A, Vachin P, Sendeyo K, et al. NEPHRUTIX: a randomized, doubleblind, placebo vs rituximab-controlled trial assessing T-cell subset changes in minimal change nephrotic syndrome. J Autoimmun 2018;88:91–102.
- [42] Gbadegesin RA, Adeyemo A, Webb NJ, et al. HLA-DQA1 and PLCG2 are candidate risk loci for childhood-onset steroid-sensitive nephrotic syndrome. J Am Soc Nephrol 2015;26(7):1701–10.
- [43] Debiec H, Dossier C, Letouzé E, et al. Transethnic, genome-wide analysis reveals immune-related risk alleles and phenotypic correlates in pediatric steroid-sensitive nephrotic syndrome. J Am Soc Nephrol 2018;29(7):2000–13.
- [44] Dufek S, Cheshire C, Levine AP, et al. Genetic identification of two novel loci associated with steroid-sensitive nephrotic syndrome. J Am Soc Nephrol 2019;30(8):1375–84.
- [45] Bezombes C, Fournie JJ, Laurent G. Direct effect of rituximab in B-cell-derived lymphoid neoplasias: mechanism, regulation, and perspectives. Mol Cancer Res 2011;9(11):1435–42.

- [46] Schuh E, Berer K, Mulazzani M, et al. Features of human CD3+CD20+ T cells. J Immunol 2016;197(4):1111–7.
- [47] Perosa F, Favoino E, Caragnano MA, Dammacco F. Generation of biologically active linear and cyclic peptides has revealed a unique fine specificity of rituximab and its possible cross-reactivity with acid sphingomyelinase-like phosphodiesterase 3b precursor. Blood. 2006;107(3):1070–7.
- [48] Fornoni A, Sageshima J, Wei C, et al. Rituximab targets podocytes in recurrent focal segmental glomerulosclerosis. Sci Transl Med 2011;3(85):85ra46.
- [49] Alasfar S, Matar D, Montgomery RA, et al. Rituximab and therapeutic plasma exchange in recurrent focal segmental glomerulosclerosis Postkidney transplantation. Transplantation. 2018;102(3):e115–20.
- [50] Mallipattu SK, Guo Y, Revelo MP, et al. Kruppel-like factor 15 mediates glucocorticoid-induced restoration of podocyte differentiation markers. J Am Soc Nephrol 2017;28(1):166–84.
- [51] KDIGO. Chapter 5: Minimal-change disease in adults. Kidney Int Suppl (2011) 2012;2(2):177–80.
- [52] KDIGO. Chapter 2: General principles in the management of glomerular disease. Kidney Int Suppl (2011) 2012;2(2):156–62.
- [53] KDIGO. Chapter 3: Steroid-sensitive nephrotic syndrome in children. Kidney Int Suppl (2011) 2012;2(2):163–71.
- [54] Goumenos DS, Tsagalis G, El Nahas AM, et al. Immunosuppressive treatment of idiopathic focal segmental glomerulosclerosis: a five-year follow-up study. Nephron Clin Pract 2006;104(2):c75–82.
- [55] Beaudreuil S, Lorenzo HK, Elias M, Nnang Obada E, Charpentier B, Durrbach A. Optimal management of primary focal segmental glomerulosclerosis in adults. Int J Nephrol Renovasc Dis 2017;10:97–107.
- [56] Gipson D. Clinical trials in FSGS: past challenges and new trial designs. Semin Nephrol 2016;36(6):453–9.
- [57] Beer A, Mayer G, Kronbichler A. Treatment strategies of adult primary focal segmental glomerulosclerosis: a systematic review focusing on the last two decades. Biomed Res Int 2016;2016:4192578.
- [58] Ponticelli C, Villa M, Banfi G, et al. Can prolonged treatment improve the prognosis in adults with focal segmental glomerulosclerosis? Am J Kidney Dis 1999;34(4):618–25.
- [59] Rovin BH, Caster DJ, Cattran DC, et al. Management and treatment of glomerular diseases (part 2): conclusions from a kidney disease: improving global outcomes (KDIGO) controversies conference. Kidney Int 2019;95(2):281–95.
- [60] Ozeki T, Katsuno T, Hayashi H, et al. Short-term steroid regimen for adult steroidsensitive minimal change disease. Am J Nephrol 2019;49(1):54–63.
- [61] Li X, Liu Z, Wang L, et al. Tacrolimus monotherapy after intravenous methylprednisolone in adults with minimal change nephrotic syndrome. J Am Soc Nephrol 2017;28(4):1286–95.
- [62] Kim YC, Lee TW, Lee H, et al. Complete remission induced by tacrolimus and lowdose prednisolone in adult minimal change nephrotic syndrome: a pilot study. Kidney Res Clin Pract 2012;31(2):112–7.
- [63] Ponticelli C, Edefonti A, Ghio L, et al. Cyclosporin versus cyclophosphamide for patients with steroid-dependent and frequently relapsing idiopathic nephrotic syndrome: a multicentre randomized controlled trial. Nephrol Dial Transplant 1993;8(12):1326–32.
- [64] Matsumoto H, Nakao T, Okada T, et al. Initial remission-inducing effect of very low-dose cyclosporin monotherapy for minimal-change nephrotic syndrome in Japanese adults. Clin Nephrol 2001;55(2):143–8.
- [65] Matsumoto H, Nakao T, Okada T, et al. Favorable outcome of low-dose cyclosporine after pulse methylprednisolone in Japanese adult minimal-change nephrotic syndrome. Intern Med 2004;43(8):668–73.
- [66] Li H, Shi X, Shen H, et al. Tacrolimus versus intravenous pulse cyclophosphamide therapy in Chinese adults with steroid-resistant idiopathic minimal change nephropathy: a multicenter, open-label, nonrandomized cohort trial. Clin Ther 2012;34(5):1112–20.
- [67] Li X, Li H, Chen J, et al. Tacrolimus as a steroid-sparing agent for adults with steroid-dependent minimal change nephrotic syndrome. Nephrol Dial Transplant 2008;23(6):1919–25.
- [68] Remy P, Audard V, Natella PA, et al. An open-label randomized controlled trial of low-dose corticosteroid plus enteric-coated mycophenolate sodium versus standard corticosteroid treatment for minimal change nephrotic syndrome in adults (MSN study). Kidney Int 2018;94(6):1217–26.
- [69] Cattran DC, Appel GB, Hebert LA, et al. A randomized trial of cyclosporine in patients with steroid-resistant focal segmental glomerulosclerosis. North America nephrotic syndrome study group. Kidney Int 1999;56(6):2220–6.
- [70] Duncan N, Dhaygude A, Owen J, et al. Treatment of focal and segmental glomerulosclerosis in adults with tacrolimus monotherapy. Nephrol Dial Transplant 2004;19(12):3062–7.
- [71] Gipson DS, Trachtman H, Kaskel FJ, et al. Clinical trial of focal segmental glomerulosclerosis in children and young adults. Kidney Int 2011;80(8):868–78.
- [72] Deegens JK, Wetzels JF. Immunosuppressive treatment of focal segmental glomerulosclerosis: lessons from a randomized controlled trial. Kidney Int 2011;80(8):798–801.
- [73] Senthil Nayagam L, Ganguli A, Rathi M, et al. Mycophenolate mofetil or standard therapy for membranous nephropathy and focal segmental glomerulosclerosis: a pilot study. Nephrol Dial Transplant 2008;23(6):1926–30.
- [74] Heering P, Braun N, Mullejans R, et al. Cyclosporine a and chlorambucil in the treatment of idiopathic focal segmental glomerulosclerosis. Am J Kidney Dis 2004;43(1):10–8.
- [75] Ren H, Shen P, Li X, Pan X, Zhang W, Chen N. Tacrolimus versus cyclophosphamide in steroid-dependent or steroid-resistant focal segmental glomerulosclerosis: a randomized controlled trial. Am J Nephrol 2013;37(1):84–90.

10

ARTICLE IN PRESS

P. Gauckler, et al.

- [76] Niaudet P, Habib R. Cyclosporine in the treatment of idiopathic nephrosis. J Am Soc Nephrol 1994;5(4):1049–56.
- [77] Ponticelli C, Escoli R, Moroni G. Does cyclophosphamide still play a role in glomerular diseases? Autoimmun Rev 2018;17(10):1022–7.
- [78] Faurschou M, Sorensen IJ, Mellemkjaer L, et al. Malignancies in Wegener's granulomatosis: incidence and relation to cyclophosphamide therapy in a cohort of 293 patients. J Rheumatol 2008;35(1):100–5.
- [79] MacIsaac J, Siddiqui R, Jamula E, et al. Systematic review of rituximab for autoimmune diseases: a potential alternative to intravenous immune globulin. Transfusion. 2018;58(11):2729–35.
- [80] Kronbichler A, Windpessl M, Pieringer H, Jayne DRW. Rituximab for immunologic renal disease: what the nephrologist needs to know. Autoimmun Rev 2017:16(6):633–43.
- [81] van Vollenhoven RF, Emery P, Bingham 3rd CO, et al. Longterm safety of patients receiving rituximab in rheumatoid arthritis clinical trials. J Rheumatol 2010;37(3):558–67.
- [82] Carson KR, Evens AM, Richey EA, et al. Progressive multifocal leukoencephalopathy after rituximab therapy in HIV-negative patients: a report of 57 cases from the research on adverse drug events and reports project. Blood. 2009;113(20):4834–40.
- [83] Ruggenenti P, Fervenza FC, Remuzzi G. Treatment of membranous nephropathy: time for a paradigm shift. Nat Rev Nephrol 2017;13(9):563–79.
- [84] Gea-Banacloche JC. Rituximab-associated infections. Semin Hematol 2010;47(2):187–98.
- [85] Tony HP, Burmester G, Schulze-Koops H, et al. Safety and clinical outcomes of rituximab therapy in patients with different autoimmune diseases: experience from a national registry (GRAID). Arthritis Res Ther 2011;13(3):R75.
- [86] Stone JH, Merkel PA, Spiera R, et al. Rituximab versus cyclophosphamide for ANCA-associated vasculitis. N Engl J Med 2010;363(3):221–32.
- [87] Jones RB, Tervaert JW, Hauser T, et al. Rituximab versus cyclophosphamide in ANCA-associated renal vasculitis. N Engl J Med 2010;363(3):211–20.
- [88] Specks U, Merkel PA, Seo P, et al. Efficacy of remission-induction regimens for ANCA-associated vasculitis. N Engl J Med 2013;369(5):417–27.
- [89] Hogan J, Avasare R, Radhakrishnan J. Is newer safer? Adverse events associated with first-line therapies for ANCA-associated vasculitis and lupus nephritis. Clin J Am Soc Nephrol 2014;9(9):1657–67.
- [90] Kronbichler A, Kerschbaum J, Gopaluni S, et al. Trimethoprim-sulfamethoxazole prophylaxis prevents severe/life-threatening infections following rituximab in antineutrophil cytoplasm antibody-associated vasculitis. Ann Rheum Dis 2018;77(10):1440–7.
- [91] Kong WY, Swaminathan R, Irish A. Our experience with rituximab therapy for adult-onset primary glomerulonephritis and review of literature. Int Urol Nephrol 2013;45(3):795–802.
- [92] Ruggenenti P, Ruggiero B, Cravedi P, et al. Rituximab in steroid-dependent or frequently relapsing idiopathic nephrotic syndrome. J Am Soc Nephrol 2014:25(4):850–63.
- [93] Munyentwali H, Bouachi K, Audard V, et al. Rituximab is an efficient and safe treatment in adults with steroid-dependent minimal change disease. Kidney Int 2013;83(3):511–6.
- [94] DaSilva I, Huerta A, Quintana L, et al. Rituximab for steroid-dependent or frequently relapsing idiopathic nephrotic syndrome in adults: a retrospective, multicenter study in Spain. BioDrugs 2017;31(3):239–49.
- [95] Guitard J, Hebral AL, Fakhouri F, et al. Rituximab for minimal-change nephrotic syndrome in adulthood: predictive factors for response, long-term outcomes and tolerance. Nephrol Dial Transplant 2014;29(11):2084–91.
- [96] Roccatello D, Sciascia S, Rossi D, et al. High-dose rituximab ineffective for focal segmental glomerulosclerosis: a long-term observation study. Am J Nephrol 2017;46(2):108–13.
- [97] Fernandez-Fresnedo G, Segarra A, Gonzalez E, et al. Rituximab treatment of adult patients with steroid-resistant focal segmental glomerulosclerosis. Clin J Am Soc Nephrol 2009;4(8):1317–23.
- [98] Ramachandran R, Bharati J, Rao I, et al. Persistent CD-19 depletion by rituximab is

cost-effective in maintaining remission in calcineurin-inhibitor dependent podocytopathy. Nephrology (Carlton) 2019;24(12):1241–7.

- [99] Delbe-Bertin L, Aoun B, Tudorache E, Lapillone H, Ulinski T. Does rituximab induce hypogammaglobulinemia in patients with pediatric idiopathic nephrotic syndrome? Pediatr Nephrol 2013;28(3):447–51.
- [100] Fujinaga S, Ozawa K, Sakuraya K, Yamada A, Shimizu T. Late-onset adverse events after a single dose of rituximab in children with complicated steroid-dependent nephrotic syndrome. Clin Nephrol 2016;85(6):340–5.
- [101] van Daalen EE, Rizzo R, Kronbichler A, et al. Effect of rituximab on malignancy risk in patients with ANCA-associated vasculitis. Ann Rheum Dis 2017;76(6):1064–9.
- [102] van den Brand J, Ruggenenti P, Chianca A, et al. Safety of rituximab compared with steroids and cyclophosphamide for idiopathic membranous nephropathy. J Am Soc Nephrol 2017;28(9):2729–37.
- [103] Bruchfeld A, Benedek S, Hilderman M, Medin C, Snaedal-Jonsdottir S, Korkeila M. Rituximab for minimal change disease in adults: long-term follow-up. Nephrol Dial Transplant 2014;29(4):851–6.
- [104] Colliou E, Karras A, Boffa JJ, et al. Outcomes of older patients (> /=60 years) with new-onset idiopathic nephrotic syndrome receiving immunosuppressive regimen: a multicentre study of 116 patients. J Clin Med 2019.
- [105] Takei T, Itabashi M, Moriyama T, et al. Effect of single-dose rituximab on steroiddependent minimal-change nephrotic syndrome in adults. Nephrol Dial Transplant 2013;28(5):1225–32.
- [106] Kimby E. Tolerability and safety of rituximab (MabThera). Cancer Treat Rev 2005;31(6):456–73.
- [107] Fervenza FC, Abraham RS, Erickson SB, et al. Rituximab therapy in idiopathic membranous nephropathy: a 2-year study. Clin J Am Soc Nephrol 2010;5(12):2188–98.
- [108] Fogueri U, Cheungapasitporn W, Bourne D, Fervenza FC, Joy MS. Rituximab exhibits altered pharmacokinetics in patients with membranous nephropathy. Ann Pharmacother 2019;53(4):357–63.
- [109] Trouvin AP, Jacquot S, Grigioni S, et al. Usefulness of monitoring of B cell depletion in rituximab-treated rheumatoid arthritis patients in order to predict clinical relapse: a prospective observational study. Clin Exp Immunol 2015;180(1):11–8.
- [110] Cravedi P, Ruggenenti P, Sghirlanzoni MC, Remuzzi G. Titrating rituximab to circulating B cells to optimize lymphocytolytic therapy in idiopathic membranous nephropathy. Clin J Am Soc Nephrol 2007;2(5):932–7.
- [111] Jones JD, Hamilton BJ, Rigby WF. Rituximab mediates loss of CD19 on B cells in the absence of cell death. Arthritis Rheum 2012;64(10):3111–8.
- [112] Sato M, Kamei K, Ogura M, Ishikura K, Ito S. Relapse of nephrotic syndrome during post-rituximab peripheral blood B-lymphocyte depletion. Clin Exp Nephrol 2018;22(1):110–6.
- [113] Sellier-Leclerc AL, Baudouin V, Kwon T, et al. Rituximab in steroid-dependent idiopathic nephrotic syndrome in childhood–follow-up after CD19 recovery. Nephrol Dial Transplant 2012;27(3):1083–9.
- [114] Bhatia D, Sinha A, Hari P, et al. Rituximab modulates T- and B-lymphocyte subsets and urinary CD80 excretion in patients with steroid-dependent nephrotic syndrome. Pediatr Res 2018;84(4):520–6.
- [115] Fujinaga S, Hirano D, Mizutani A, et al. Predictors of relapse and long-term outcome in children with steroid-dependent nephrotic syndrome after rituximab treatment. Clin Exp Nephrol 2017;21(4):671–6.
- [116] Colucci M, Carsetti R, Cascioli S, et al. B cell reconstitution after rituximab treatment in idiopathic nephrotic syndrome. JASN 2016;27(6):1811–22.
- [117] Kronbichler A, Kerschbaum J, Fernandez-Fresnedo G, et al. Rituximab treatment for relapsing minimal change disease and focal segmental glomerulosclerosis: a systematic review. Am J Nephrol 2014;39(4):322–30.
- [118] Konigshausen E, Sellin L. Recent treatment advances and new trials in adult nephrotic syndrome. Biomed Res Int 2017;2017:7689254.
- [119] Kronbichler A, Gauckler P, Bruchfeld A. Rituximab in minimal change disease and focal segmental glomerulosclerosis. Nephrol Dial Transplant 2019;gfz205. https:// doi.org/10.1093/ndt/gfz205.