





The most widely read and highly cited peer-reviewed neurology journal The Official Journal of the American Academy of Neurology

Neurology Publish Ahead of Print DOI: 10.1212/WNL.0000000000010250

Acute necrotizing encephalopathy with SARS-CoV-2 RNA confirmed in cerebrospinal fluid

Johan Virhammar^{1*} MD PhD, Eva Kumlien^{1*} MD PhD, David Fällmar² MD PhD, Robert Frithiof³ MD PhD, Sven Jackmann¹ MD, Mattias K. Sköld⁴ MD PhD, Mohamed Kadir⁵ MD, Jens Frick⁶ MD, Jonas Lindeberg⁷ MD, Henrik Olivero-Reinius³ MD PhD, Mats Ryttlefors⁴ MD PhD, Janet L. Cunningham⁸ MD PhD, Johan Wikström² MD PhD, Anna Grabowska² MD, Kåre Bondeson⁹ MD PhD, Jonas Bergquist¹⁰ MD PhD, Henrik Zetterberg^{11,12} MD PhD, Elham Rostami⁴ MD PhD

The Article Processing Charge was funded by the Swedish Research Council.

This is an open access article distributed under the terms of the Creative Commons Attribution-NonCommercial-NoDerivatives License 4.0 (CC BY-NC-ND), which permits downloading and sharing the work provided it is properly cited. The work cannot be changed in any way or used commercially without permission from the journal.

Neurology® Published Ahead of Print articles have been peer reviewed and accepted for publication. This manuscript will be published in its final form after copyediting, page composition, and review of proofs. Errors that could affect the content may be corrected during these processes. Videos, if applicable, will be available when the article is published in its final form.

- 1. Department of Neuroscience, Neurology, Uppsala University, Uppsala, Sweden
- 2. Department of Surgical Sciences, Radiology, Uppsala University, Uppsala, Sweden
- 3. Department of Surgical Sciences, Anaesthesia and Intensive Care, Uppsala University, Uppsala, Sweden
- 4. Department of Neuroscience, Neurosurgery, Uppsala University, Uppsala, Sweden
- 5. Department of Internal Medicine, Nyköping Hospital, Nyköping, Sweden
- 6. Department of Radiology, Nyköping Hospital, Nyköping, Sweden
- 7. Department of Internal Medicine, Nyköping Hospital, Nyköping, Sweden
- 8. Department of Neuroscience, Psychiatry, Uppsala University, Uppsala, Sweden
- 9. Department of Medical Sciences, Uppsala University, Uppsala, Sweden
- 10. Department of Chemistry BMC, Analytical Chemistry and Neurochemistry, Uppsala University, Uppsala, Sweden
- 11. Department of Psychiatry and Neurochemistry, Institute of Neuroscience & Physiology, the Sahlgrenska Academy at the University of Gothenburg, Mölndal,
- 12. Clinical Neurochemistry Laboratory, Sahlgrenska University Hospital, Mölndal, Sweden

Corresponding author: Elham Rostami, MD, PhD, Elham.rostami@neuro.uu.se

Characters count title: 86

Word count abstract: characters 1010, word 169

Word count paper: 1493

Number of references: 7

Number of Figures: 1

Number of tables: 0

Dryad data: proteomics data and 1 image (https://doi.org/10.5061/dryad.xwdbrv1bb)

Search terms: COVID-19, SARS-CoV-2, acute necrotizing encephalopathy, Nfl, Tau

Study funding: Swedish Research Council and Open Medicine Foundation. HZ and ER are Wallenberg Academy Fellows.

Disclosure: The authors report no disclosures relevant to the manuscript.

^{*}These authors contributed equally to the manuscript

Abstract

Here we report a case of Covid-19-related acute necrotizing encephalopathy (ANE) where SARS-CoV-2 RNA was found in cerebrospinal fluid (CSF) 19 days after symptom onset after testing negative twice. Even though monocytes and protein levels in CSF were only marginally increased, and our patient never experienced a hyperinflammatory state, her neurological function deteriorated into coma. Magnetic resonance imaging of the brain showed pathological signal symmetrically in central thalami, subinsular regions, medial temporal lobes and brain stem. Extremely high concentrations of the neuronal injury markers neurofilament light (NfL) and tau, as well as an astrocytic activation marker, glial fibrillary acidic protein (GFAp), were measured in CSF. Neuronal rescue proteins and other pathways were elevated in the in-depth proteomics analysis. The patient received intravenous immunoglobulins (IVIG) and plasma exchange (PLEX). Her neurological status improved and she was extubated four weeks after symptom onset. This case report highlights the neurotropism of SARS-CoV-2 in selected patients and emphasizes the importance of repeated lumbar punctures and CSF analyses in patients with suspected Covid-19 and neurological symptoms.

Written informed consent for this case report was obtained from the patient's guardian.

Case report

Early April 2020, a 55-year-old, previously healthy, woman was admitted to the emergency room at a rural hospital due to fever and myalgia. A CT scan of the thorax showed pulmonary ground-glass opacities and consolidations and PCR analysis of nasopharyngeal swab specimens confirmed the diagnosis Covid-19. She had been caring for her husband and 90-year-old mother who both suffered from cough and high fever and also tested positive for SARS-CoV-2 RNA.

After returning home the following day, she became lethargic and had difficulty managing the stairs to her bedroom (day 7 after symptom onset, timeline illustrated in Fig. 1A). Later that night, she was found unresponsive in bed. At readmission, her temperature was 37.6 °C. She was hemodynamically stable and had no respiratory problems. She was stuporous and had multifocal myoclonus. A CT scan of the brain revealed symmetrical hypodensities in the thalami. A lumbar puncture was performed on day 9 that, in the absence of pleocytosis, did

not raise suspicion of CNS infection. PCR tests for herpes simplex virus (HSV) and varicella zoster virus (VZV) were negative. However, signs of blood-brain barrier disruption were noted. On day 11, the patient's neurological status deteriorated and she was intubated and transferred to the intensive care unit (ICU). A new CT scan showed low attenuating areas in the thalami and midbrain and acute necrotizing encephalitis (ANE) related to her SARS-CoV-2 infection was suspected. Treatment with intravenous immunoglobulin (IVIG) was initiated in addition to acyclovir.

On day 12, the patient was transferred to the ICU at a tertiary referral hospital. Her neurological symptoms had by then worsened, with impaired brain stem reflexes. MRI of the brain showed symmetrical pathological signal patterns on all sequences, compatible with ANE (Fig. 1B). In CSF from a second lumbar puncture on day 12, the cell count was normal, IgG concentration slightly increased and albumin concentration had normalized. No specific auto-antibodies could be detected and, once again, PCR for HSV, VZV and SARS-CoV-2 in CSF were negative.

However, CSF biomarkers for neuronal injury including neurofilament light (NfL) and tau were markedly increased. Glial fibrillary acidic protein (GFAp), a biomarker for astrocytic activation and neuroinflammation, was also highly elevated. In addition, interleukin 6 (IL6) in CSF was somewhat increased. At this time, the systemic inflammatory markers (CRP, WBC) were normal to slightly elevated (see Fig 1). Neuronal rescue protein levels were significantly increased in the proteomics analysis of CSF. Other proteins that changed during the disease course included lipid transporters, enzyme cofactors, cell-surface receptor ligands, apolipoproteins and innate immune system complement factors, possibly reflecting the dynamics of the underlying pathology. Proteomics data are available from Dryad: https://doi.org/10.5061/dryad.xwdbrv1bb.

On day 14, a scant improvement was noted with increased level of consciousness and normalization of brain stem reflexes. Continuous EEG monitoring showed generalized showed slow waves without epileptiform activity. A second MRI revealed partial regression of the signal changes in the brain stem and medial temporal lobes, while contrast enhancements in central thalami and subinsular regions were more pronounced (Fig. 1B). Venography showed patent veins, and no hypoperfusion was detected in this patient (Image available at Dryad: https://doi.org/10.5061/dryad.xwdbrv1bb).

Interestingly, in the third CSF sampling, rRT-PCR for SARS-CoV-2 targeting the N-gene was positive at a cycle threshold value of 34.29. At this low concentration, the finding was not reproducible using a commercial PCR assay (Abbott RealTime SARS-CoV-2, Abbott Molecular, Wiesbaden, Germany). Biomarkers of neuronal injury, NfL and tau had further increased, while GFAp and IL6 had decreased. CSF protein levels were increased and oligoclonal bands were now detected in CSF.

ANE carries a poor prognosis and there is no specific therapy since the etiology is unknown. However, because CSF IgG levels were increased, immunotherapy with plasma exchange (PLEX) was started at day 20. We decided against continued treatment with IVIG based on the reported high thromboembolic incidence in patients with Covid-19. The patient received newly collected replacement donor plasma in the hope that it contained SARS-CoV-2 antibodies.

Gradually, the patient's neurological condition improved and on day 32 she could nod, spontaneously, move her legs and point to a photo of her children. GFAp had normalized but NfL and tau remained strongly increased (Fig. 1A). She was extubated on day 35 and discharged to rehabilitation.

Discussion

This case report demonstrates two important aspects of SARS-CoV-2: first, that the virus may have significant neurotropism, and second, that normal CSF cell counts and initial negative SARS-CoV-2 RNA PCR results in CSF do not exclude CNS engagement. This case also underscores the value of repeated CSF testing when CNS Covid-19 is suspected.

The first report of a patient with Covid-19 and ANE was published in March 2020.¹ In that case, the presence of virus in CSF was not examined. The case had similar radiologic features as reported here: symmetric thalamic lesions, haemorrhagic components, as well as involvement of medial temporal lobes and subinsular regions. The latter two components are not commonly described features of ANE and could possibly reflect a Covid-19-specific aspect of the pathophysiology. An earlier report by Moriguchi et al. described a patient with unilateral involvement of the medial temporal lobe where the virus was detected in the CSF.²

ANE is recognized as a distinct entity with a rapid onset of neurological symptoms, most often secondary to a viral infection such as influenza and herpes viruses. MRI findings include bilateral signal changes and necrosis symmetrically in central thalami, and sometimes with haemorrhagic components and/or involvement of the anterior brain stem. Despite its association to viral infection, ANE is not usually considered an inflammatory encephalitis. In fact, the absence of CSF pleocytosis is one of the diagnostic criteria for ANE.³ It has been suggested that an intense surge of proinflammatory cytokines causes focal damage to the blood-brain barrier, with oedema and necrosis as secondary effects. This "cytokine storm" or hyperinflammatory state is described in subgroups of patients with viral infections, including Covid-19. In our patient, however, markers for systemic inflammation were only mildly elevated. Immunotherapy in this case led to clinical improvement. This encouraging result, although congruent with a potentially inhibited or halted inflammatory process, should be interpreted with caution.

Neurotropism of coronaviruses and an association with demyelinating lesions have been demonstrated in both human and animal studies. Recently, SARS-CoV-2 was detected in brain tissue at autopsy and viral infection of the neurons was confirmed. A possible route of entry could be the trigeminal and olfactory nerves. Infiltration through the olfactory system could explain the increased FLAIR signal in the medial temporal lobe. The signal changes in the brainstem and thalamus may represent a central infiltration through the trigeminal system. The bilateral alterations in the claustrum are very unusual; the findings might be a consequence of neuronal retrograde dissemination as the claustrum has a central position in the limbic system.

High levels of IgG in CSF and oligoclonal bands indicate an ongoing inflammatory process and demyelination and axonal injury were confirmed by extremely high levels of NfL and tau. The virus was detected only after repeated CSF samplings. The single positive test result in CSF coincides with elevated damage markers and could either be a sign of increased virus load/RNA over time, release of virus from damaged nerve cells or possibly a false positive test result. The negative test result with the commercial test kit could either be the low sensitivity of the test kit or simply missed by chance. Further studies are needed to confirm this finding and elucidate the route of entry of SARS-CoV-2 into the CNS and the immunological response in Covid-19-related ANE. The diagnostic and prognostic values of

biomarkers for axonal injury and inflammation, MRI imaging, as well as treatment options with immunotherapy should be key elements in future studies.

Acknowledgment: The authors would like to thank Niklas Edner at Consultant in Clinical Microbiology at Public Health Agency of Sweden for insightful comments, and Ganna Shevchenko for support in the proteomics analysis.



Appendix. Authors

Author	Location	Contribution
Johan Virhammar	Department of Neuroscience, Neurology, Uppsala University	study design, collecting the data, analysis and interpretation of the data, and drafting and revising the manuscript.
Eva Kumlien	Department of Neuroscience, Neurology, Uppsala University	study design, collecting the data, analysis and interpretation of the data, and drafting and revising the manuscript.
David Fällmar	Department of Surgical Sciences, Radiology, Uppsala University	collecting the data, analysis of data and revising the manuscript.
Roberth Frithiof	Department of Surgical Sciences, Anaesthesia and Intensive Care,	interpretation of data and revising the manuscript.
Sven Jackmann	Department of Neuroscience, Neurology, Uppsala University	collecting the data and revising the manuscript.
Mattias K. Sköld	Department of Neuroscience, Neurology, Uppsala University	collecting the data and revising the manuscript.
Mohamed Kadir	Department of Internal Medicine, Nyköping Hospital	collecting the data and revising the manuscript.
Jens Frick	Department of Radiology, Nyköping Hospital	collecting the data and revising the manuscript.
Jonas Lindeberg	Department of Internal Medicine, Nyköping Hospital	collecting the data and revising the manuscript.
Henrik Olivero- Reinius	Department of Surgical Sciences, Anaesthesia and Intensive Care, Uppsala University	collecting the data and revising the manuscript.
Mats Ryttlefors	Department of Neuroscience, Neurosurgery, Uppsala University	collecting the data and revising the manuscript.
Janet L. Cunningham	Department of Neuroscience, Psychiatry, Uppsala University	drafting, interpretation of the data and revising the manuscript.
Johan Wikström	Department of Surgical Sciences, Radiology, Uppsala University	interpretation of data and revising the manuscript.
Anna Gabrowska	Department of Surgical Sciences, Radiology, Uppsala University	interpretation of data and revising the manuscript.
Kåre Bondeson	Department of Medical	collecting data, analysis and

	Sciences, Uppsala	interpretation of the data and revising
	University,	the manuscript.
Jonas Bergquist	Department of Chemistry –	collecting, analysis and interpretation
	BMC, Analytical Chemistry	of data and revising the manuscript.
	and Neurochemistry,	
	Uppsala University	
Henrik Zetterberg	Department of Psychiatry	collecting data, analysis, interpretation
	and Neurochemistry,	of data and revising the manuscript.
	Institute of Neuroscience &	
	Physiology, the Sahlgrenska	
	Academy at the University	
	of Gothenburg	
Elham Rostami	Department of	study design, collecting the data,
	Neuroscience,	analysis and interpretation of the data,
	Neurosurgery, Uppsala	and drafting and revising the
	University	manuscript.



References

- 1. Poyiadji N, Shahin G, Noujaim D, Stone M, Patel S, Griffith B. COVID-19-associated Acute Hemorrhagic Necrotizing Encephalopathy: CT and MRI Features. Radiology 2020:201187.
- 2. Moriguchi T, Harii N, Goto J, et al. A first case of meningitis/encephalitis associated with SARS-Coronavirus-2. Int J Infect Dis 2020;94:55-58.
- 3. Mizuguchi M. Acute necrotizing encephalopathy of childhood: a novel form of acute encephalopathy prevalent in Japan and Taiwan. Brain Dev 1997;19:81-92.
- 4. Murray RS, Cai GY, Hoel K, Zhang JY, Soike KF, Cabirac GF. Coronavirus infects and causes demyelination in primate central nervous system. Virology 1992;188:274-284.
- 5. Paniz-Mondolfi A, Bryce C, Grimes Z, et al. Central Nervous System Involvement by Severe Acute Respiratory Syndrome Coronavirus -2 (SARS-CoV-2). J Med Virol 2020.
- 6. Lau KK, Yu WC, Chu CM, Lau ST, Sheng B, Yuen KY. Possible central nervous system infection by SARS coronavirus. Emerg Infect Dis 2004;10:342-344.
- 7. Perlman S, Jacobsen G, Afifi A. Spread of a neurotropic murine coronavirus into the CNS via the trigeminal and olfactory nerves. Virology 1989;170:556-560.



Figure 1. Timeline from symptoms to discharge and MRI scans illustrating anatomical location and alterations over time.

- (A) Timeline from symptom debut showing the neurological status of the patient as well as the start and duration of the immunotherapies. The graph additionally illustrates the dynamics of inflammatory markers in plasma and CSF. The first and only positive PCR for SARS-CoV-2 in CSF was detected after 3 weeks indicated by red. IVIG: intravenous immunoglobulin, PLEX: plasma exchange, GCS: Glasgow coma scale
- (B) The top and middle rows show images from the first MRI scan at day 12, the bottom row from the follow-up one week later. T2 Turbo spin echo (B,a) and FLAIR (B,b) show symmetrically increased signal intensity in subinsular regions (surrounding the claustrum) and thalami (white arrow). The same areas had bright signal in trace images from diffusion weighted images (b 1000), indicating cytotoxic edema (B,c). Increased signal was also present on FLAIR images in brain stem (asterisk, B,b) with suggested involvement of trigeminal nerves (without contrast enhancement, B,d). Olfactory tract had normal appearance (not shown). T1-weighted images show distinct signal decrease on the initial scan (B,e), with partial normalization on follow-up and small delineated malacies in the thalami (B,j). There was faint contrast enhancement initially (B,f), more evident on follow-up (boxes; B,k). Initial FLAIR images showed clear symmetrical involvement of medial temporal lobes, hippocampi and cerebral peduncles (asterisks, B,g), as well as pons (B,d, B,h). On follow-up, there was substantial decrease of signal changes in hippocampi and mesencephalon (B,l, B,m).

 Susceptibility weighted images showed multiple small foci of presumed petechial hemorrhage in central thalami and subinsular regions (black arrows; B,i, B,n).

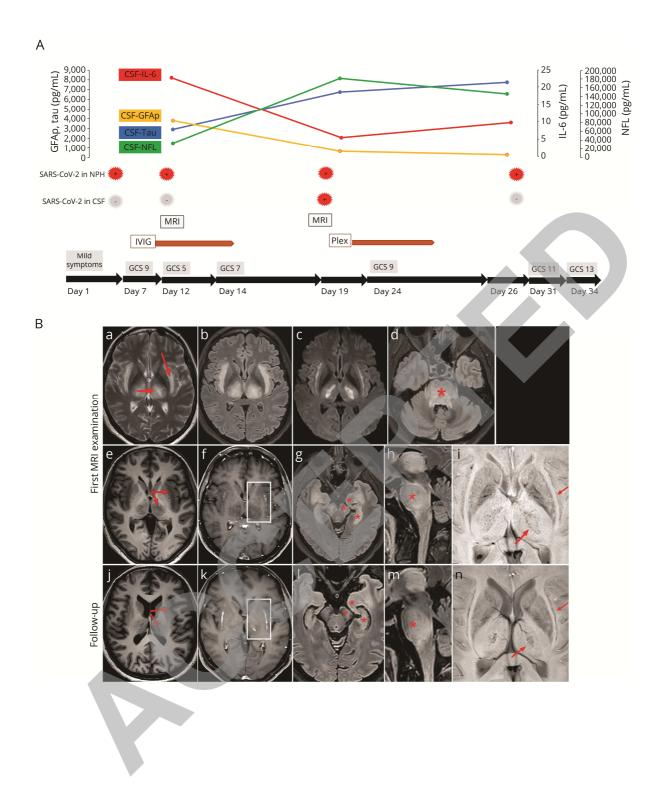



Acute necrotizing encephalopathy with SARS-CoV-2 RNA confirmed in cerebrospinal fluid

Johan Virhammar, Eva Kumlien, David Fällmar, et al. Neurology published online June 25, 2020 DOI 10.1212/WNL.000000000010250

This information is current as of June 25, 2020

Updated Information & including high resolution figures, can be found at:

Services http://n.neurology.org/content/early/2020/06/25/WNL.0000000000010

250.full

Subspecialty Collections This article, along with others on similar topics, appears in the

following collection(s):

COVID-19

http://n.neurology.org/cgi/collection/covid_19

Encephalitis

http://n.neurology.org/cgi/collection/encephalitis

MŘI

http://n.neurology.org/cgi/collection/mri

Viral infections

http://n.neurology.org/cgi/collection/viral infections

Permissions & Licensing Information about reproducing this article in parts (figures, tables) or in

its entirety can be found online at:

http://www.neurology.org/about/about_the_journal#permissions

Reprints Information about ordering reprints can be found online:

http://n.neurology.org/subscribers/advertise

Neurology ® is the official journal of the American Academy of Neurology. Published continuously since 1951, it is now a weekly with 48 issues per year. Copyright © 2020 The Author(s). Published by Wolters Kluwer Health, Inc. on behalf of the American Academy of Neurology.. All rights reserved. Print ISSN: 0028-3878. Online ISSN: 1526-632X.

