# Title: Longitudinal Trajectories of Brain Volume and Cortical Thickness in Treated and Untreated Primary HIV Infection

Running title: Longitudinal brain changes in early HIV

Authors: Ryan Sanford<sup>1+</sup>, Dieter J. Meyerhoff<sup>2</sup>, Richard W. Price<sup>3</sup>, Dietmar Fuchs<sup>4</sup>, Henrik Zetterberg<sup>5,6,7,8</sup>, Beau M. Ances<sup>9</sup>, Serena Spudich<sup>10\*</sup> and D. Louis Collins<sup>1\*</sup>

 <sup>1</sup> Department of Biological and Biomedical Engineering, Montreal Neurological Institute, Montréal, Canada
<sup>2</sup> Department of Radiology and Biomedical Imaging, University of California-San Francisco School of Medicine, San Francisco, USA
<sup>3</sup> Department of Neurology, University of California-San Francisco School of Medicine, San Francisco, USA
<sup>4</sup> Division of Biological Chemistry, Innsbruck Medical University, Innsbruck, Austria
<sup>5</sup> Department of Psychiatry and Neurochemistry, the Sahlgrenska Academy at the University of Gothenburg, Mölndal, Sweden
<sup>6</sup> Clinical Neurochemistry Laboratory, Sahlgrenska University Hospital, Mölndal, Sweden
<sup>7</sup> Department of Molecular Neuroscience, UCL Institute of Neurology, Queen Square, London, UK
<sup>8</sup> UK Dementia Research Institute at UCL, London, UK
<sup>9</sup> Department of Neurology, University of Washington, St. Louis, USA

<sup>10</sup> Department of Neurology, Yale School of Medicine, New Haven, USA

\*=contributed equally as principal investigator

<sup>+</sup> Corresponding Author: Ryan Sanford McConnell Brain Imaging Center WB-324 Montreal Neurological Institute 3801 University St. Montreal, Quebec, Canada H3A 2B4 1-514-702-3345 ryan.sanford@mail.mcgill.ca

Alternate Corresponding Author: D. Louis Collins McConnell Brain Imaging Center WB-314 Montreal Neurological Institute 3801 University St. Montreal, Quebec, Canada H3A 2B4 1-514-398-4227 <u>louis.collins@mcgill.ca</u>

Keywords: Primary HIV infection; Brain morphometry; combination antiretroviral therapy; Magnetic resonance imaging; Summary: We examined longitudinal brain changes in treated and untreated primary HIV infection participants. Before treatment, we observed significant brain volume loss and cortical thinning. After treatment brain atrophy was no longer observed. This highlights the importance of early treatment.

# Abstract

**Background:** HIV penetrates the brain in early infection. We used neuroimaging to longitudinally examine the impact the virus and combination antiretroviral therapy (cART) has on brain structure in treated and untreated participants starting in primary HIV infection (PHI).

**Methods:** Sixty-five participants enrolled during PHI and underwent longitudinal MRI, 30 of whom commenced cART during follow-up. Cross-sectional MRI was acquired from 16 chronic HIV infection (CHI) and 19 HIV-negative participants. Brain volume and cortical thickness were estimated using tensor-based morphometry (TBM) and cortical modeling, respectively. Mixed-effects models mapped brain morphometric changes before and after cART initiation. The relationships between brain morphometry estimates and blood and CSF biomarkers were also tested. Region-of-interest analyses were performed to compare brain volume and cortical thickness between the groups cross-sectionally.

**Results:** Prior to cART initiation, longer duration of untreated infection correlated with volume loss in the thalamus, caudate, and cerebellum, and with cortical thinning in the frontal and temporal lobes, and cingulate cortex. After cART, no further volume loss was found by TBM. However, small increases of cortical thickness in the right frontal and temporal lobe correlated with longer cART duration. No correlations were observed with blood or CSF measures. The PHI group had cortical thickness reductions only in the right frontal lobe compared with the HIV-negative group, but had larger volumes in the thalamus, caudate, putamen, brainstem, and cortical gray matter compared with CHI group.

**Conclusion:** Subcortical atrophy and cortical thinning occur during untreated infection, but may be arrested by cART. These findings emphasize the importance of early cART.

#### Introduction

HIV penetrates the central nervous system (CNS) soon after seroconversion. Despite the use of combination antiretroviral therapy (cART), people living with HIV (PLWH) continue to experience neurological impairment[1-3]. The etiology of this mild, but quality-of-life limiting brain dysfunction in most of these individuals is unclear.

Recently, a longitudinal study demonstrated that well-treated, aviremic chronic HIV infection (CHI) participants had significant brain volume reductions compared to HIV-negative controls at all visits, but changes in brain volume over time were similar in both groups[3]. Although this result argues against an active, destructive process to be the cause of the brain alterations, the timing and cause of these changes remain uncertain.

It has been hypothesized that structural brain alterations may occur in primary HIV infection (PHI; defined as <1 year after exposure), possibly before cART initiation. Several studies have demonstrated that prominent inflammation[4-6], immune activation[7-9] and blood-brain barrier (BBB) disruption[10] were evident during the first year of infection, and progressively worsened in the absence of cART[4,8,10]. All of these factors have been linked to neuronal injury during this period[11], and could have contributed, in part, to brain volume reductions previously reported in PHI individuals[12-14]. However, the natural course of structural brain changes that occur in early infection, and the impact cART has on these changes have not been well-characterized[12-15].

In this longitudinal study, we: sought to map the trajectory of structural brain changes in early infection; assessed whether cART stabilizes or reverses structural alterations; and explored the relationship between brain morphometric measures and blood and cerebrospinal fluid (CSF) biomarkers. A large sample of treated and untreated PHI participants, and smaller samples of CHI participants and HIV-negative controls, underwent structural MRI. Regional brain volume and cortical thickness was characterized with advanced neuroimaging processing tools tensor-based morphometry (TBM) and cortical modeling, respectively. These approaches are useful for examining regional brain morphometry because they do not require *a priori* anatomical hypotheses, and they have previously been shown to be effective in detecting brain changes in PLWH[2,3,16,17]. It is advantageous to use these methods in tandem because they provide complimentary information; while TBM is best suited to detect spatially localized volume changes in subcortical regions[17], cortical modeling is well-suited extracting cortical morphometric measures (i.e. thickness)[2].

#### Methods

#### Standard protocol approvals, registrations, and patient consents

The Institutional Review Board at University of California San Francisco (UCSF) approved the study. Written informed consent was obtained from all participants.

#### **Participants**

Sixty-five PHI, 19 HIV-negative, and 16 CHI participants were studied at UCSF from December 14<sup>th</sup>, 2005 to December 22<sup>nd</sup>, 2011. PHI was defined as infection within 12 months prior to enrolment, confirmed by the Serological Testing Algorithm for Recent HIV Seroconversion[18]. HIV transmission date was estimated as 14 days before onset of

seroconversion symptoms, or as the date halfway between the last negative and first HIV positive test[11]. Sixty-one PHI participants (94%) were cART-naïve at enrolment. CHI participants had a history of HIV diagnosis for at least 3 years, and were either cART-naïve (n=9) or had elected to interrupt therapy for at least 3 months before entering the study (n=7; mean time off therapy: 11.7 months). HIV-negative controls were recruited from the San Francisco community, and matched to PHI participants for age, sex and education. Exclusion criteria included confounding active neurologic illness, active substance use (except tobacco, marijuana and alcohol), and hepatitis B or C co-infection.

#### Specimen Sampling, Processing, and Laboratory Analysis

Participants underwent detailed medical and neurological examinations, and collection of blood and CSF specimens at each visit. Details of the laboratory analysis have been described previously[19]. In brief, blood samples were analyzed for CD4+ and CD8+ T-lymphocyte counts using flow cytometry. CSF samples were analyzed for neurofilament light chain (NFL), at enrolment in PHI only, with the NF-light enzyme-linked immunosorbent assay kit (UmanDiagnostics, Umeå, Sweden)[11]. Paired blood and CSF samples were analyzed for white blood cell (WBC) count and albumin, while paired blood and cell-free CSF samples were analyzed for HIV RNA and neopterin concentrations[19]. These measures are considered biomarkers of viral burden (blood and CSF HIV RNA), immune status (CD4+ and CD8+ T-lymphocyte counts), inflammation (blood and CSF neopterin, and WBC counts), BBB permeability (CSF:blood albumin ratio), and neuronal injury (CSF NFL).

#### **MRI** acquisition

All participants underwent MRI using the same Bruker (Billerica, MA) MedSpec 4T with Siemens (Munich, Germany) TRIO console in San Francisco. The scanning protocol included a T<sub>1</sub>-weighted three-dimensional magnetization-prepared rapid acquisition gradient echo sequence [repetition time (TR)/echo time (TE)/inversion time (TI)=2300/3.0/950ms; voxel=1.0mm<sup>3</sup>]. PHI participants completed longitudinal MRI scans, whereas HIV-negative and CHI participants only completed a baseline scan. MRI and laboratory data were acquired at enrolment, 6 weeks, and every 6 months thereafter. While some MRI and laboratory data were not acquired on the same date, they were associated with the same study interval. MRIs were obtained a median of 12 days (IQR: 6, 23.5) from each associated laboratory visit.

#### **MRI** processing

All PHI T<sub>1</sub>-weighted data was processed using a longitudinal processing pipeline, as previously described[3,20]. Pre-processing included denoising[21], intensity inhomogeneity removal[22] and brain masking[23]. Images were linearly registered to the Montreal Neurological Institute ICBM152 template using a nine-parameter affine transform[24]. To ensure the registrations to the ICBM152 space were consistent across all time points, a subject-specific template was created using an unbiased template creation approach[25]. This process yielded nonlinear transformations that mapped each visit to the ICBM152 space in a consistent manner reducing the intra-subject variability in brain volume measures across visits, increasing the statistical power to detect within-subject changes[20,26]. Cross-sectional T<sub>1</sub>-weighted data for HIV-negative and CHI participants followed similar processing procedures, except the scans were

nonlinearly registered directly to the ICBM152 template[26]. All data were carefully inspected for unacceptable processing outcomes. All data passed visual quality control and were available for TBM and cortical modeling.

#### **Tensor-based morphometry**

TBM provides a voxel-wise estimate of brain structure volume relative to the ICBM152 template, corrected for overall brain size. Structural volumes were calculated by taking the Jacobian determinant of the deformation field from the nonlinear transform[27].

#### **Cortical modeling**

Cortical modeling provides a quantitative measure of cortical thickness. Cortical thickness estimates were extracted with Fast Accurate Cortical Extraction by deforming polygonal meshes to fit the gray-white matter and pial surface boundaries[28]. Thickness estimates were mapped to the ICBM152 average cortical template using an iterative feature-based registration algorithm[29], and blurred with a 20-mm surface-based kernel.

#### **Statistical analysis**

To assess the longitudinal trajectory of brain volume and cortical thickness before and after cART initiation in PHI, a piecewise mixed-effects model was applied to the whole brain. This involved fitting a linear model to the visits before cART initiation, and a different linear model to the visits after cART initiation. Both models were constrained to meet at cART initiation[4]. Age was included as a fixed-effect, as well as a participant-specific random intercept.

At the visits before cART initiation in PHI, a multivariable mixed-effects model assessed the relationship between the brain morphometric measures and markers of inflammation, immune status, viral burden and BBB integrity. This model included age, CD4+ and CD8+ T-lymphocyte counts, blood and CSF HIV RNA and neopterin, CSF WBC, and albumin ratio as fixed effects, and a participant-specific random intercept. Given that CSF NFL was acquired at enrolment, a fixed-effects model was constructed to assess the correlation of the HIV-related factors at baseline, including CSF NFL, with baseline brain morphometric measures. All whole brain statistical maps were corrected for multiple comparisons using the standard false discovery rate (FDR) with a false-positive rate of 5%[30].

The small HIV-negative and CHI groups limited the ability to perform meaningful whole brain comparisons. Instead, we performed region-of-interest analyses based on prior hypotheses to compare brain volumes and cortical thickness between the groups. Volumes from the thalamus and caudate, and cortical thickness from the right frontal and temporal lobes were extracted from the baseline scan in untreated PHI, HIV-negative and CHI participants. These regions were chosen because we found that they were significantly correlated with the duration of untreated infection in the piecewise mixed-effects model in the PHI group (see Results). Volumes were also extracted from the putamen, 3<sup>rd</sup> ventricle, brainstem and cortical gray matter because these regions were shown in previous work to be affected in PHI[12-14]. General linear models were used to cross-sectionally compare these brain volumes between the groups at baseline, while controlling for age.

#### Results

#### **Participants**

Table 1 summarizes baseline demographic and clinical characteristics of the participants. The PHI group completed a total of 184 MRI scans over 6 years. Treatment was commenced in 30 PHI participants during follow-up, independent of the study, at a median of 10.9 months (IQR: 6.2, 22.0) after HIV transmission. Those that started treatment were significantly older (p=0.04) and more educated (p<0.001) at the initial visit compared to those that deferred treatment. At enrolment, the median duration of infection after HIV transmission was 3.7 months in the PHI group, while the CHI participants had a median duration of 90 months since HIV diagnosis, though initial infection date was unknown. The HIV-negative participants were comparable to the PHI participants with respect to age, sex and education, while CHI participants were only comparable to the PHI participants with respect to sex and education.

By the study conclusion, the PHI participants who initiated cART had been receiving treatment for a median of 7.9 months (IQR: 3.7, 29.9). Significant improvements in almost all blood and CSF biomarkers, except albumin ratio, were observed when comparing the first and last MRI visit (Table 2).

I vs PHI vs IV- CHI
5 0.01
0.01
0.17
4 0.09
< 0.01
01 <0.01
0.50
01 <0.01
0.32
< 0.01
0.13
< 0.001
(

CSF white blood cell	1.8 (1.5)	7.7 (8.3)	8.3 (6.8)	< 0.01	0.80
count [cells/µl, mean					
(SD)]					
CSF:blood albumin ratio	5.3 (1.9)	5.6 (2.3)	7.6 (3.5)	0.60	0.05
[mean (SD)]					
CSF neurofilament light	NC	519 (408, 793)	NC	NA	NA
chain [pg/mL, median					
(IQR)] <sup>c</sup>					

Abbreviations: NA = not applicable; SD = standard deviation; IQR = Interquartile range; NC = not collected

<sup>a</sup> Comparisons were made using Wilcoxon signed-rank test for continuous variables and chi-square test for categorical variables.

<sup>b</sup> Duration of HIV infection for PHI was estimated by date of recent seroconversion as confirmed by laboratory measures. CHI duration of infection reflects the period since known HIV diagnosis.

<sup>c</sup> CSF NFL only measured in PHI participants at baseline.

Table 2: Comparison of first and last MRI visit in the PHI participants who initiated cART.

			Difference betwee	en visits
	First visit	Last visit	95% CI	Р
	$(n=29)^{a}$	(n=29) <sup>a</sup>		value <sup>b</sup>
CD4+ T-lymphocyte count	441.0	531.5 (469.8,	89.5 (26.0,176.0)	0.004
[cells/µl, median (IQR)]	(371.5,628.3)	758.0)		
CD8+ T-lymphocyte count	881.0 (618.8,	693.0 (574.0,	-225.2 (-3.79.5, -	0.004
[cells/µl, median (IQR)]	1142.3)	913.5)	60.0)	
CD4/CD8 [median (IQR)]	0.46 (0.35,	0.89 (0.58,	0.31 (0.18, 0.44)	< 0.001
	0.91)	1.14)		
Blood HIV RNA [log <sub>10</sub> , mean	4.40 (0.97)	1.82 (0.62)	-2.59 (-3.05, -	< 0.001
(SD)]			2.13)	
CSF HIV RNA [log <sub>10</sub> , mean	2.65 (0.68)	1.72 (0.15)	-0.98 (-1.34, -	< 0.001
(SD)]			0.62)	
Blood neopterin [nmol/L,	11.5 (8.0, 21.0)	6.2 (4.6, 9.0)	-7.51 (-11.2, -	< 0.001
median (IQR)]			3.5)	
CSF neopterin [nmol/L,	9.0 (6.8, 11.6)	7.1 (5.2, 9.5)	-1.96 (-7.5, 0.3)	0.07
median (IQR)]				
CSF white blood cell count	7.68 (6.35)	3.33 (4.41)	-3.78 (-7.76, -	0.03
[cells/µl, mean(SD)]			0.11)	
CSF:blood albumin ratio	5.78 (1.85)	5.50 (1.91)	-0.24 (-1.07,	0.54
[mean (SD)]			0.58)	

Abbreviations: SD = standard deviation; IQR = Interquartile range

<sup>a</sup> One subject who initiated treatment only had one visit.

<sup>b</sup> *p* value calculated using Wilcoxon signed-rank test for paired samples (CD4+ and CD8+ cell counts, CD4/CD8 ratio, albumin ratio and CSF white blood cell count) and paired *t*-test (blood and CSF HIV RNA).

### Cross-sectional comparison of brain volumes and cortical thickness

Volumes in the thalamus, caudate, putamen, 3<sup>rd</sup> ventricle, cortical gray matter and brainstem, and cortical thickness in the right temporal and frontal lobes were extracted from the baseline MRI scan in untreated PHI, HIV-negative and CHI participants (Table 3). The cortical thickness in the right frontal lobe was significantly reduced in the PHI compared to HIV-negative controls, whereas the other regions did not significantly differ. Significant differences in most

brain regions were observed when PHI and CHI groups were compared, where CHI participants had smaller brain volumes, thinner cortices, and enlarged 3<sup>rd</sup> ventricle.

				p value <sup>a</sup>	
	HIV- [mean	PHI [mean	CHI [mean	PHI vs	PHI vs
	(SD)]	(SD)]	(SD)]	HIV-	CHI
Thalamus (mm <sup>3</sup> ) <sup>b</sup>	7663.0 (877.2)	7816.0 (661.0)	7108.3 (954.2)	0.25	0.02
Caudate (mm <sup>3</sup> ) <sup>b</sup>	5871.8 (666.9)	5744.7 (598.6)	5215.0 (435.0)	0.61	0.03
Putamen (mm <sup>3</sup> ) <sup>b</sup>	5395.9 (531.7)	5188.4 (494.0)	4661.2 (688.1)	0.22	0.07
3 <sup>rd</sup> Ventricle	1513.5 (491.2)	1691.5 (521.9)	2310.1 (1054.8)	0.28	0.03
(mm <sup>3</sup> )					
Brainstem (mm <sup>3</sup> )	33899.7	34895.8	32755.4	0.31	0.06
	(3792.3)	(3408.7)	(3335.7)		
Cortical gray	609,920	616,862	558,856	0.71	0.008
matter (mm <sup>3</sup> )	(73996.8)	(60774.6)	(71997.4)		
Right superior	3.10 (0.55)	3.12 (0.57)	2.76 (0.53)	0.78	0.13
temporal lobe					
(mm) <sup>c</sup>					
Right frontal lobe	3.23 (0.50)	2.92 (0.49)	2.47 (0.52) <sup>d</sup>	0.03	0.008
(mm) <sup>c</sup>					

Table 3: Cross-sectional comparison of brain	volumes at baseline.
--	----------------------

Abbreviations: SD = standard deviation

<sup>a</sup> *p* values calculated from a general linear model while controlling for age.

<sup>b</sup> Volumes from the left and right hemisphere were averaged.

<sup>c</sup> Average cortical thickness within anatomical brain region.

<sup>d</sup> One CHI participant was considered an outlier and removed because cortical thickness was >5.9σ.

#### Brain volume and cortical thickness changes prior to cART initiation in PHI

When brain volume and cortical thickness estimates were evaluated by TBM and cortical modeling, respectively, we observed that before cART initiation longer duration of untreated infection was significantly correlated with volume loss in the right cerebellum, bilateral thalami, left caudate and left temporal lobe (Figure 1A), and with cortical thinning in bilateral frontal and temporal lobes, and the cingulate cortex (Figure 1B). Within these regions, atrophy rates ranged from 0.27% to 1.22%/year (median: 0.63%/year [IQR: 0.55-0.73%/year]) (see Supplementary Figure 1) when volumes were estimated by TBM, and cortical thinning rates ranged from 0.02mm to 0.48mm/year (median: 0.25 mm/year [IQR: 0.22-0.30mm/year]) (see Supplementary Figure 2).

#### Brain volume and cortical thickness changes after cART initiation in PHI

After cART, no further significant brain volume loss was found by TBM (Figure 1A). However, small but significant increases of cortical thickness in the right frontal and temporal lobes were correlated with longer cART duration (Figure 1B).

# Brain volume and cortical thickness correlations with blood and CSF measures in untreated PHI

At the visits before cART in PHI, the relationship between brain volumes and blood and CSF measures were tested. Increasing CSF HIV RNA tended to be correlated with volume loss in

the thalamus, while CD4+ cell count was positively correlated with cortical thickness in small areas of the left frontal lobe. However, these correlations did not reach statistical significance after multiple comparisons correction. The remaining blood and CSF measures, including CSF NFL, were not significantly associated with any brain morphometric measures.

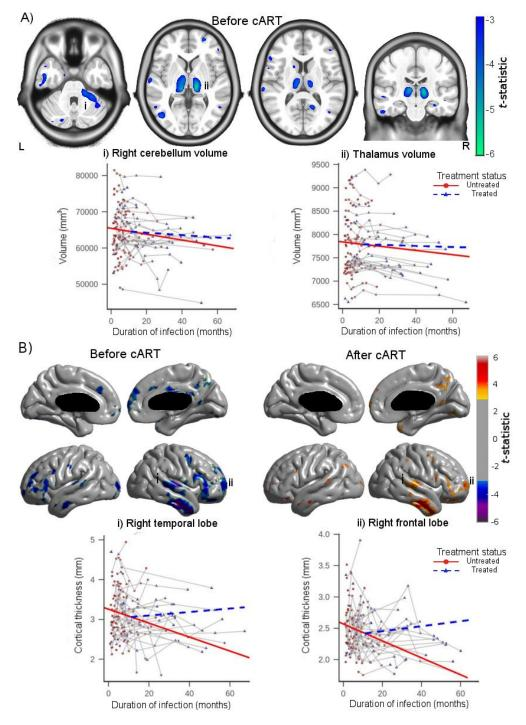

Figure 1: A) Upper row: Brain volume loss associated with longer duration of untreated infection as revealed with TBM. Lower row: Volume of the right cerebellum (left plot) and bilateral thalami (right plot) in relation with the duration of infection. B) Upper row: Cortical thinning associated with longer duration of untreated infection (left) and longer cART duration (right). Lower row:

Cortical thickness of the right superior temporal gyrus (left) and right frontal lobe (right) in relation to the duration of infection for all PHI participants.

#### Discussion

While several studies have investigated the effects of HIV on the brain in early infection, the natural course of structural changes that occur during this period, and the impact cART has on these changes are not completely characterized. We observed that before cART initiation, PHI participants experienced progressive subcortical atrophy and cortical thinning that worsened in the absence of treatment. However, after cART was commenced structural deterioration was no longer observed.

We demonstrated that during untreated infection, PHI participants had a median atrophy and thinning rate of 0.63%/year and 0.25mm/year, respectively. These rates were of greater magnitude than that of normal ageing with previous studies reporting atrophy rates of 0.2%/year[31] and thinning rates of 0.01mm/year[32] in similarly aged healthy individuals, suggesting that untreated PHI individuals may experience greater-than-age related brain changes. However, given that longitudinal control data was not acquired, we cannot definitively conclude that the observed atrophy is a result of the infection. Future studies with longitudinal data on treated and untreated PHI participants and matched HIV-negative controls are warranted to clarify whether structural atrophy is caused by the virus or confounded by general processes such as ageing.

These findings, along with reports from previous studies[4,6-8,10,11,15], support the presumed initiation of HIV neuropathogenesis in early infection. The virus penetrates the CNS after initial systemic viral infection, infecting and activating local immune cells within the CNS compartment. These cells begin to release viral proteins and produce inflammatory factors resulting in prominent inflammation[4-6], immune activation and suppression[7-9], and BBB disruption[10], all of which facilitate neuronal injury and brain volume loss[1,11]. If the infection remains untreated, we demonstrate here that brain atrophy and cortical thinning continues, while others report that markers of immune status, inflammation and BBB permeability progressively worsen[4,8,10]. Although the observed atrophy was not associated with any blood or CSF biomarkers, this could be an indication that a single biomarker is insufficient to infer underlying structural brain alterations; instead, a combination of these biomarkers may be more suitable for neurological prognosis[33].

The brain regions affected during untreated infection correspond with previous studies that examined PLWH. These studies reported volume reductions throughout the subcortical regions[2,3,34-37] and cerebellum[38,39], and cortical thickness reductions in the frontal and temporal lobes, and cingulate cortex[2,3,16,40]. The data in aggregate add to the growing body of evidence that demonstrate the brain is not spared in early infection. This suggests that the brain volume reductions reported in PLWH may reflect changes that occurred, in part, during the period of untreated infection.

In the subset of PHI participants that commenced cART, we observed improvements in markers of inflammation, immune status and viral burden, which demonstrates the effectiveness of cART. While this is not surprising, given that cART has been successful in treating systemic HIV infection, the impact it has on the brain is less known. Here, we did not find brain atrophy nor cortical thinning after cART initiation. Notably, we did not observe further subcortical atrophy

with TBM. This is worth noting because while this suggests that treatment prevents additional subcortical atrophy, it points to possible permanent and irreversible changes. Interestingly, small increases in cortical thickness were found in the right frontal and temporal lobes suggesting that cortical volume partially recovers with treatment. This finding is consistent with a previous magnetic resonance spectroscopy study performed in acute HIV, where increased N-acetylaspartate (NAA) in the frontal gray and white matter was associated with cART[6]. However, extra caution must be exercised when interpreting these results, considering that 30 PHI participants started cART during follow-up, yielding only 61 post-cART scans, the likelihood of false-positive errors increases. Nevertheless, our findings suggest that cART can arrest structural atrophy, emphasizing the importance of early treatment. It also lends further support to the idea that events prior to cART may be responsible, in part, for the structural differences found in CHI[3].

To further assess the existence and extent of brain changes in PHI, we extracted volumes from the thalamus, caudate, putamen, 3<sup>rd</sup> ventricle, cortical gray matter and brainstem, and cortical thickness from the right temporal and frontal lobes in the PHI, HIV-negative and CHI groups. In contrast to previous PHI work[12-14], only the cortical thickness in the right frontal lobe was significantly reduced in the PHI group compared to HIV-negative controls. Discrepancies with prior work most likely reflect differences in sample size[13,14], duration of untreated infection[12,13], number of participants receiving cART[12,13], and the brain regions investigated[12-14]. As expected, the untreated CHI group had smaller brain volumes, thinner cortices and enlarged 3<sup>rd</sup> ventricle compared to PHI participants. This result is not surprising given that the CHI group had been infected for a median of 90 months and most participants were cARTnaïve. This is in agreement with a large body of cross-sectional work that reported smaller subcortical volumes[2,3,34-36] and thinner cortices[2,3,16,40] in CHI individuals. Taken together, these findings provide further insight into the natural course of brain volume changes in untreated PHI, where it appears that the right frontal lobe may be preferentially susceptible to the virus, whereas macroscopic changes as seen on MRI in the remaining brain regions may not be detectable after a median time of 3.7 months of infection. Meanwhile, the CHI group consistently had worse brain volume and cortical thickness measures. Presumably, brain volumes in the PHI group would approach the volumes observed in the CHI group in the continued absence of treatment. Although causal inferences cannot be made with cross-sectional data, these conclusions are supported by our longitudinal data; altogether, the data provides additional suggestive evidence for brain atrophy progressing in the absence of treatment, arguing for early treatment.

This study has limitations. First, the HIV-negative and CHI groups were small, limiting the ability to perform exploratory whole brain statistics, reducing the generalizability, and exposing the results to false-positive errors. Second, since longitudinal control data was not acquired, we cannot determine when the structural brain changes begin to occur or estimate any component related to ageing. Third, given that data on lifestyle was not acquired, we cannot definitively exclude that lifestyle modifications after cART initiation contributes to the post-cART results. Finally, the study participants were young adult men with a history of drug use, limiting the generalizability of the results to individuals with similar characteristics.

In conclusion, our findings provide a unique narrative regarding the natural course of brain volume changes in early HIV infection. We reported that subcortical atrophy and cortical thinning

begins early in HIV infection, principally during untreated infection, and worsens in the continued absence of cART. However, initiating cART may halt further structural deterioration. These results highlight the importance of early cART, and demonstrate that effective cART in PHI may be instrumental in preserving long-term brain health.

### Funding

This work was supported by the Natural Sciences and Engineering Research Council [PGSD3-489934 to RS], and US National Institute of Mental Health [R01MH081772, K23 MH074466 and R21 MH099979 to SS and BMA].

## Acknowledgments

The authors are grateful to the participants who volunteered for these studies and the staff at the UCSF Options Study and Magnet/San Francisco AIDS Foundation for collaboration and referral of study participants.

## **Conflicts of Interest**

All authors report no disclosures or potential conflicts of interests.

## References

- 1. Gonzalez-Scarano F, Martin-Garcia J. The neuropathogenesis of AIDS. Nat Rev Immunol **2005**; 5(1): 69-81.
- 2. Sanford R, Cruz ALF, Scott SC, et al. Regionally Specific Brain Volumetric and Cortical Thickness Changes in HIV-infected Patients in the HAART era. J Acquir Immune Defic Syndr **2017**; 74(5): 563-70.
- 3. Sanford R, Fellows LK, Ances BM, Collins DL. Association of Brain Structure Changes and Cognitive Function With Combination Antiretroviral Therapy in HIV-Positive Individuals. JAMA Neurol **2018**; 75(1): 1-9.
- 4. Young AC, Yiannoutsos CT, Hegde M, et al. Cerebral metabolite changes prior to and after antiretroviral therapy in primary HIV infection. Neurology **2014**; 83(18): 1592-600.
- 5. Valcour V, Chalermchai T, Sailasuta N, et al. Central nervous system viral invasion and inflammation during acute HIV infection. J Infect Dis **2012**; 206: 275-82.
- 6. Sailasuta N, Ross W, Ananworanich J, et al. Change in Brain Magnetic Resonance Spectroscopy after Treatment during Acute HIV Infection. PLOS ONE **2012**; 7(11): e49272.
- 7. Spudich S, Gisslen M, Hagberg L, et al. Central Nervous System Immune Activation Characterizes Primary Human Immunodeficiency Virus 1 Infection Even in Participants with Minimal Cerebrospinal Fluid Viral Burden. J Infect Dis **2011**; 204: 753-60.
- 8. Suh J, Sinclair E, Peterson J, et al. Progressive increase in central nervous system immune activation in untreated primary HIV-1 infection. J Neuroinflammation **2014**; 11(199): 1-8.
- 9. Kessing CF, Spudich S, Valcour V, et al. High Number of Activated CD8+ T Cells Targeting HIV Antigens Are Present in Cerebrospinal Fluid in Acute HIV Infection. J Acquir Immune Defic Syndr **2017**; 75(1): 108-17.
- 10. Rahimy E, Li F-Y, Hagberg L, et al. Blood-Brain Barrier Disruption Is Initiatied During Primary HIV Infection and Not Rapidly Altered by Antiretroviral Therapy. The Journal of Infectious Diseases **2017**; 215: 1132-40.
- 11. Peluso MJ, Meyerhoff DJ, Price RW, et al. Cerebrospinal Fluid and Neuroimaging biomarker Abnormalities Suggest Early Neurological Injury in a Subset of Inidivduals During Primary HIV Infection. J Infect Dis **2013**; 207: 1703-12.
- 12. Ragin AB, Du H, Ochs R, et al. Structural brain alterations can be detected early in HIV infection. Neurology **2012**; 79(24): 2328-34.
- 13. Ragin AB, Wu Y, Gao Y, et al. Brain alterations within the first 100 days of HIV infection. Ann Clin Transl Neurol **2015**; 2(1): 12-21.
- 14. Wright PW, Pyakurel A, Vaida FF, et al. Putamen volume and its clinical and neurological correlates in primary HIV infection. AIDS **2016**; 30(11): 1789-94.
- 15. Kelly SG, Taiwo BO, Wu Y, et al. Early suppressive antiretroviral therapy in HIV infection is associated with measurable changes in the corpus callosum. J Neurovirol **2014**; 20(5): 514-20.
- Thompson PM, Dutton RA, Hayashi KM, et al. Thinning of the cerebral cortex visualized in HIV/AIDS reflects CD4+ T lymphocyte decline. Proc Natl Acad Sci USA 2005; 102(43): 15647-52.
- 17. Cardenas VA, Meyerhoff DJ, Studholme C, et al. Evidence for ongoing brain injury in human immunodeficiency virus-positive patients treated with antiretroviral therapy. J Neurovirol **2009**; 15(4): 324-33.

- 18. Zetola NM, Pilcher CD. Diagnosis and management of acute HIV infection. Infect Dis Clin North Am **2007**; 21: 19-48.
- Spudich S, Nilsson AC, Lollo ND, et al. Cerebrospinal fluid HIV infection and pleocytosis: Relation to systemic infection and antiretroviral treatment. BMC Infect Dis 2005; 5(98).
- 20. Aubert-Broche B, Fonov VS, Garcia-Lorenzo D, et al. A new method for structural volume analysis of longitudinal brain MRI data and its application in studying the growth trajectories of anatomical brain structures in childhood. Neuroimage **2013**; 82(15): 393-402.
- 21. Coupe P, Yger P, Prima S, Hellier P, Kervrann C, Barillot C. An optimized blockwise nonlocal means denoising filter for 3D magnetic resonance images. IEEE Trans Med Imaging **2008**; 27(4): 425-41.
- 22. Sled JG, Zijdenbos AP, Evans AC. A nonparametric method for automatic correction of intensity nonuniformity in MRI data. IEEE Trans Med Imaging **1998**; 17(1): 87-97.
- 23. Eskildsen SF, Coupe P, Fonov V, et al. BEaST: Brain Extraction based on nonlocal Segmentation Technique. Neuroimage **2012**; 59(3): 2362–73.
- 24. Collins DL, Neelin P, Peters TM, Evans AC. Automatic 3D intersubject registration of MR volumetric data in standardized Talairach space. J Comput Assist Tomogr **1994**; 18(2): 192-205.
- 25. Fonov V, Evans AC, Botteron K, McKinstry R, Collins DL. Unbiased average ageappropriate atlases for pediatric studies. Neuroimage **2011**; 54(1): 313-27.
- 26. Collins DL, Holmes CJ, Peters TM, Evans AC. Automatic 3-D model-based neuroanatomical segmentation. Hum Brain Mapp **1995**; 3(3): 190-208.
- 27. Ashburner J, Friston KJ. Voxel-Based Morphometry The Methods. Neuroimage **2000**; 11(6): 805-21.
- 28. Eskildsen SF, Østergaard LR. Active Surface Approach for Extraction of the Human Cerebral Cortex from MRI. Med Image Comput Comput Assist Interv **2006**; 9: 823-30.
- 29. Järnum H, Eskildsen SF, Steggensen EG, et al. Longitudinal MRI study of cortical thickness, perfusion, and metabolite levels in major depressive disorder. Acta Psychiatr Scand **2011**; 124(6): 435-46.
- 30. Genovese CR, Lazar NA, Nichols T. Thresholding of Statistical Maps in Functional Neuroimaging Using the False Discovery Rate. Neuroimage **2002**; 15(4): 870-8.
- 31. Fox NC, Schott JM. Imaging cerebral atrophy: normal ageing to Alzheimer's disease. Lancet **2004**; 363: 392-4.
- Pacheco J, Goh JO, Kraut MA, Ferrucci L, Resnick SM. Greater cortical thinning in normal older adults predicts later cognitive impairment. Neurobiol Aging 2015; 36(2): 903-8.
- 33. Price RW, Epstein LG, Becker JT, Cinque P, Pulliam L, McArthur JC. Biomarkers of HIV-1 CNS Infection and Injury. Neurology **2007**; 69: 1781-8.
- 34. Chiang M, Dutton RA, Hayashi KM, et al. 3D pattern of brain atrophy in HIV/AIDS visualized using tensor-based morphometry. Neuroimage **2007**; 34(1): 44-60.
- 35. Becker JT, Sanders J, Madsen SK, et al. Subcortical brain atrophy persists even in HAART-regulated HIV disease. Brain Imaging Behav **2011**; 5(2): 77-85.
- Ances BM, Orteg M, Vaida F, Heaps J, Paul R. Independent Effects of HIV, Aging and HAART on Brain Volumetric Measures. J Acquir Immune Defic Syndr 2012; 59(5): 469-77.

- 37. Kallianpur KJ, Shikuma C, Kirk GR, et al. Peripheral blood HIV DNA is associated with atrophy of cerebellar and subcortical gray matter. Neurology **2013**; 80(19): 1792-9.
- 38. Klunder AD, Chiang M, Dutton RA, et al. Mapping Cerebellar Degeneration in HIV/AIDS. Neuroreport **2008**; 19(17): 1655-9.
- Clifford KM, Samboju V, Cobigo Y, et al. Progressive Brain Atrophy Despite Persistent Viral Suppression in HIV Patients Older Than 60 Years. J Acquir Immune Defic Syndr 2017; 76(3): 289-97.
- 40. Kallianpur KJ, Kirk GR, Sailasuta N, et al. Regional Cortical Thinning Associated with Detectable Levels of HIV DNA. Cereb Cortex **2011**; 22(9): 2065-75.