doi:10.1093/brain/awy211 BRAIN 2018: 141; 2545–2560 2545



REVIEW ARTICLE

Can neuroimaging predict dementia in Parkinson's disease?

Juliette H. Lanskey, ^{1,2,*} Peter McColgan, ^{3,*} Anette E. Schrag, ⁴ Julio Acosta-Cabronero, ⁵ Geraint Rees, ^{5,6} Huw R. Morris ^{4,7} and Rimona S. Weil ^{5,8}

*These authors contributed equally to this work.

Dementia in Parkinson's disease affects 50% of patients within 10 years of diagnosis but there is wide variation in severity and timing. Thus, robust neuroimaging prediction of cognitive involvement in Parkinson's disease is important: (i) to identify at-risk individuals for clinical trials of potential new treatments; (ii) to provide reliable prognostic information for individuals and populations; and (iii) to shed light on the pathophysiological processes underpinning Parkinson's disease dementia. To date, neuroimaging has not made major contributions to predicting cognitive involvement in Parkinson's disease. This is perhaps unsurprising considering conventional methods rely on macroscopic measures of topographically distributed neurodegeneration, a relatively late event in Parkinson's dementia. However, new technologies are now emerging that could provide important insights through detection of other potentially relevant processes. For example, novel MRI approaches can quantify magnetic susceptibility as a surrogate for tissue iron content, and increasingly powerful mathematical approaches can characterize the topology of brain networks at the systems level. Here, we present an up-to-date overview of the growing role of neuroimaging in predicting dementia in Parkinson's disease. We discuss the most relevant findings to date, and consider the potential of emerging technologies to detect the earliest signs of cognitive involvement in Parkinson's disease.

- 1 Institute of Neurology, UCL, Queen Square, London, UK
- 2 Department of Clinical Neurosciences, University of Cambridge, Cambridge, UK
- 3 Huntington's Disease Centre, UCL, Queen Square, London, UK
- 4 Department of Clinical Neurosciences, Royal Free Campus UCL Institute of Neurology, UK
- 5 Wellcome Centre for Human Neuroimaging, UCL, Queen Square, London, UK
- 6 Institute of Cognitive Neuroscience, UCL, Queen Square, London, UK
- 7 Department of Movement Disorders, UCL, Queen Square, London, UK
- 8 UCL Dementia Research Centre, Queen Square, London, UK

Correspondence to: Dr Rimona Weil

UCL Dementia Research Centre, 8-11 Queen Square, London WC1N 3BG, UK

E-mail: r.weil@ucl.ac.uk

Keywords: Parkinson's disease; dementia; imaging; MRI

Abbreviations: DAT = dopamine transporter; DTI = diffusion tensor imaging; FDG = fluorodeoxyglucose; MCI = mild cognitive impairment; PDD = Parkinson's disease dementia; PD-MCI = Parkinson's disease with mild cognitive impairment; PiB = Pittsburgh compound B; SPECT = single photon emission computed tomography

2546 BRAIN 2018: 141; 2545–2560 J. H. Lanskey et al.

Introduction

Although traditionally considered a movement disorder, Parkinson's disease is often characterized by cognitive impairment, with dementia affecting 50% of patients within 10 years of diagnosis (Williams-Gray et al., 2013). Subtle cognitive changes are found in some patients with Parkinson's disease, even early in the disease. Where cognitive deficits do not impact on day-to-day functioning, the term Parkinson's disease with mild cognitive impairment (PD-MCI) is used (Litvan et al., 2012), with prevalence estimates of 19-42% in newly diagnosed patients (Aarsland et al., 2009, 2010; Yarnall et al., 2014). This is in contrast with Parkinson's disease dementia (PDD), where cognitive changes are seen in more than one domain and affect daily activities (Emre et al., 2007). Patients vary in the timing and severity of Parkinson's dementia. Generally, the presence of PD-MCI predicts the development of dementia (Domellöf et al., 2015). However, PD-MCI does not reliably predict transition to dementia since ~10% of individuals with PD-MCI revert to normal cognition during follow-up (Pedersen et al., 2013; Domellöf et al., 2015).

Robust neuroimaging measures to identify patients with Parkinson's disease at highest risk for cognitive decline is important for three key reasons: (i) to identify at-risk patients for clinical trials of novel disease-modifying treatments (Athauda *et al.*, 2017); (ii) to provide prognostic information for individuals to plan their future, and enable healthcare providers to plan population health and social needs; and (iii) to uncover mechanistic explanations for underlying disease processes.

Parkinson's disease is classically associated with Lewy bodies, intracellular inclusions composed of α -synuclein (Spillantini et al., 1997). However, cognitive involvement in Parkinson's disease is most strongly related to the combination of Lewy bodies with Alzheimer's pathology, in particular fibrillary amyloid-β and intraneuronal hyperphosphorylated tau tangles (Compta et al., 2011). Evidence is also emerging for a synergistic relationship between α -synuclein and amyloid-β. For example, in a large retrospective study, a strong correlation was shown between extent of neurofibrillary tangles, neuritic plaques and α -synuclein (Irwin et al., 2017). In vitro models demonstrate that this relationship is causative, with amyloid-β inducing conformational changes in α -synuclein (Swirski et al., 2014). Intriguingly, certain distribution patterns of pathological inclusion across the cortex at post-mortem are strongly linked with more rapid progression of dementia in life in patients with Parkinson's disease. Specifically, patients with a high burden of Lewy-related pathology in occipital regions showed more rapid progression to dementia (Toledo et al., 2016).

Axonal involvement appears to be critical in the pathophysiology of Parkinson's disease and associated cognitive involvement. α -Synuclein accumulation may begin in the axonal compartment (Chung *et al.*, 2009) with dystrophic changes in axons occurring before neuronal loss. Notably,

cells that are especially vulnerable in Parkinson's dementia, including cholinergic cells of the nucleus basalis of Meynert and serotonergic cells of the raphe nucleus share the common morphological phenotype of long axonal projections (Perry *et al.*, 1985; Hale and Lowry, 2011; Wu *et al.*, 2014). Therefore, neuroimaging techniques sensitive to specific pathological accumulation, particularly in occipital regions, and those that detect axonal damage or alterations in neurotransmitter levels are most likely to detect the earliest stages of Parkinson's dementia.

Until recently, neuroimaging has not had a large role in predicting cognitive involvement in Parkinson's disease. This is unsurprising, given that conventional methods rely on loss of volume caused by neuronal death, a relatively late event in Parkinson's dementia (Schulz-Schaeffer, 2010; Hattori et al., 2012). Furthermore, there are few longitudinal neuroimaging studies of the early signs of dementia in Parkinson's disease. Where these are lacking, cross-sectional studies that detect differences between Parkinson's disease patients with and without early cognitive involvement can provide insights into the power of these techniques to identify patients likely to progress to Parkinson's dementia.

A further, important consideration is that cognitive dysfunction in Parkinson's disease is a heterogeneous entity, especially at the very earliest stages. Two distinct phenotypes are now recognized (Williams-Gray et al., 2009): a fronto-striatal/executive pattern, which is related to dysfunction in dopaminergic fronto-striatal networks; and a posterior cortical/visuospatial phenotype, with a non-dopaminergic substrate, that may involve changes in cholinergic transmission (Klein et al., 2010), or excess cortical protein aggregation, as implicated by association with the MAPT genotype (Nombela et al., 2014). In longitudinal population studies, the fronto-striatal phenotype does not always progress to Parkinson's dementia (Williams-Gray et al., 2013) and therefore imaging techniques sensitive to executive dysfunction may have less value in predicting the earliest stages of Parkinson's dementia than those sensitive to visuospatial and cholinergic dysfunction.

New emerging technologies show potential for detecting even subtle cognitive involvement in Parkinson's disease that will need confirmation in longitudinal progression studies. Here we provide an up-to-date overview of the potential role of neuroimaging in predicting dementia in Parkinson's disease. We consider conventional methods and then examine the sensitivity of emerging technologies to detect the earliest signs of cognitive involvement in Parkinson's disease.

Radionuclide imaging

Metabolic activity

Changes in brain metabolism can be measured using fluorodeoxyglucose (FDG) PET, which is sensitive to glucose uptake and also with single photon emission computed tomography (SPECT), which detects changes in cerebral blood flow. Areas of hypometabolism are seen using FDG-PET in patients with PD-MCI (González-Redondo *et al.*, 2014) with larger areas in PDD (Jokinen *et al.*, 2010), particularly in posterior regions (Garcia-Garcia *et al.*, 2012; González-Redondo *et al.*, 2014; Shoji *et al.*, 2014; Tang *et al.*, 2016) (Fig. 1A). This reduction in temporo-parietal metabolism is also seen in some patients with Parkinson's disease without dementia, potentially reflecting early posterior cortical involvement in these patients (Hu *et al.*, 2000).

SPECT studies show a similar picture, with reduced cerebral blood flow in patients with PD-MCI (Osaki *et al.*, 2005; Derejko *et al.*, 2006; Nobili *et al.*, 2009), and even greater reductions in PDD (Kawabata *et al.*, 1991; Sawada *et al.*, 1992; Mito *et al.*, 2005; Ma *et al.*, 2008).

Longitudinal studies consistently show involvement of posterior regions in earlier stages of cognitive decline in Parkinson's disease, with reductions in baseline FDG-PET metabolism in posterior cortical regions in patients that later convert from cognitively-normal to PDD (Bohnen et al., 2011; Tard et al., 2015; Firbank et al., 2017; Baba et al., 2017; Homenko et al., 2017) (Fig. 1B).

Cognitive changes may also be preceded by metabolic increases in other areas. Using a principal components analysis approach to FDG-PET data, frontal as well as parietal metabolic reductions were seen, alongside increases in other areas, including cerebellar vermis and dentate nucleus (Huang *et al.*, 2007; Meles *et al.*, 2015).

Dopaminergic function

Dopamine projections can be probed *in vivo* with PET or SPECT using markers of dopaminergic terminal integrity and may relate to cognitive involvement in Parkinson's

disease. Decline in cognitive function, particularly executive dysfunction, is associated with loss of caudate uptake on dopamine transporter (DAT) SPECT imaging (Nobili *et al.*, 2010; Arnaldi *et al.*, 2012; Ekman *et al.*, 2012; Lebedev *et al.*, 2014; Siepel *et al.*, 2014; Pellecchia *et al.*, 2015) and with reduced caudate dopaminergic function, as assessed using PET (Brück *et al.*, 2001). Caudate uptake on DAT-SPECT imaging may even predict cognitive decline, especially when combined with other measures including age and CSF (Schrag *et al.*, 2016).

Studies using PET radioligands that bind to dopamine D2 receptors, show reduced D2-receptor availability in the striatum (Monchi et al., 2006; Sawamoto et al., 2008) and orbitofrontal cortex (Ko et al., 2013) of neurologically normal people when performing executive tasks (Monchi et al., 2006; Sawamoto et al., 2008). These reductions are not seen in people with Parkinson's disease (Sawamoto et al., 2008; Ko et al., 2013), suggesting that the normal striatal and orbitofrontal release of endogenous dopamine in the striatum and orbitofrontal cortex during executive processes is impaired in Parkinson's disease.

Patients with PD-MCI have reduced availability of D2 receptors in the bilateral insula, compared to patients with Parkinson's disease and normal cognition, and this availability is positively correlated with executive function (Christopher *et al.*, 2014). Importantly, no between-group differences in cortical thickness are seen in any region, suggesting that loss of D2 receptors in the insula contributes to executive dysfunction in Parkinson's disease, and that these changes are seen before structural alterations take place.

These studies suggest that executive deficits in Parkinson's disease are associated with dopaminergic dysfunction in both the striatum and cortex. In comparison to

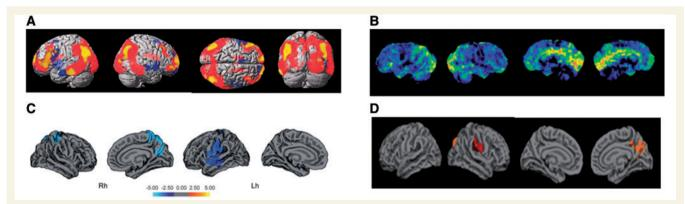

Figure 1 Cerebral hypometabolism and dementia in Parkinson's disease and grey matter atrophy in Parkinson's with cognitive involvement. (A) Regions of cerebral hypometabolism in patients with PDD overlap with regional atrophy. Adapted from González-Redondo et al. (2014). (B) Statistical maps of baseline ¹⁸F-FDG-PET data comparing patients with Parkinson's disease that later develop dementia with controls. Hypometabolism is seen in posterior brain regions particularly in cuneus and precuneus. Image adapted from Bohnen et al. (2011). (C and D) Vertex-wise comparisons of cortical thickness between patients with PD-MCI and Parkinson's disease without cognitive involvement. Atrophy patterns differ between studies, although atrophy in the precuneus is frequently reported. (C) Greatest atrophy seen in left precuneus. Modified with permission from Pereira et al. (2014). (D) Greatest atrophy seen in precuneus and bilaterally in superior parietal regions. Figure adapted from Segura et al. (2014). Lh = left hemisphere; Rh = right hemisphere.

2548 BRAIN 2018: 141; 2545–2560 J. H. Lanskey et al.

measures of atrophy, PET measures may be more sensitive to cognitive impairment (Christopher *et al.*, 2014). However, as D2-receptor availability is most sensitive to executive dysfunction (Christopher *et al.*, 2014), measures of D2-receptor availability may have less power to identify those individuals that actually progress to Parkinson's dementia (Kehagia *et al.*, 2012).

Cholinergic function

Radioligands of cholinergic enzymes allow in vivo assessment of cholinesterase activity. Several studies show lower cholinesterase activity in PDD than in Parkinson's disease without dementia (in patients who were not taking cholinesterase inhibitors) (Kuhl et al., 1996; Hilker et al., 2005; Shimada et al., 2009; Klein et al., 2010), particularly in parietal (Kuhl et al., 1996; Hilker et al., 2005; Shimada et al., 2009; Klein et al., 2010) and occipital regions (Kuhl et al., 1996; Klein et al., 2010). Decreased cortical cholinergic activity is also associated with poorer scores on cognitive testing (Bohnen et al., 2006, 2015; Lorenz et al., 2014). Whether early reductions in cholinesterase activity in parieto-occipital regions is associated with later dementia has not yet been explicitly shown, but in light of converging evidence for the importance of posterior dysfunction and cholinergic deficits as a precursor for Parkinson's dementia, these are likely to become important future measures.

Phosphodiesterase 4 expression

¹¹C-rolipram PET can measure expression of phosphodiesterase 4, an intracellular enzyme involved in synaptic plasticity and memory. Reduced expression of phosphodiesterase 4 in people with Parkinson's disease, specifically in caudate, thalamic and frontal regions, correlates with impaired spatial working memory (Niccolini, 2017). Notably, these reductions are observed in the absence of cortical and subcortical atrophy in regional analyses.

Amyloid-β and tau imaging

α-Synuclein deposition is a key pathological hallmark of Parkinson's disease and related PDD but there is currently no radioligand that binds to α-synuclein. Other pathological substrates, especially amyloid- β and tau, are strongly linked with PDD (Compta *et al.*, 2011; Irwin *et al.*, 2013) and PET can be used to detect these. In PET studies, Pittsburgh compound B (PiB) binds to amyloid- β . A recent systematic review identified increased amyloid positivity in PDD compared with Parkinson's disease patients without dementia, where amyloid positivity was defined as those exhibiting Alzheimer's-range cortical amyloid deposition on PET imaging performed with PiB (Petrou *et al.*, 2015). Across the 11 studies included in the meta-analysis, 21/74 people with PDD were amyloid positive, compared with only 3/60 patients with PD-MCI. Amyloid

binding is also negatively correlated with cognition (Gomperts *et al.*, 2013; Akhtar *et al.*, 2017).

In a longitudinal study (Gomperts *et al.*, 2013), increased baseline amyloid burden in Parkinson's disease without dementia was associated with higher risk of developing cognitive symptoms. However, in the same study, participants with highest baseline PiB-amyloid-β did not develop PDD, and other studies found no difference in intensity (Foster *et al.*, 2010; Gomperts *et al.*, 2012) or pattern (Campbell *et al.*, 2013) of amyloid-β burden between PDD and controls, suggesting that PiB binding alone has low specificity for dementia prediction in Parkinson's disease.

Tau has been found to co-localize with α -synuclein (Compta *et al.*, 2011) and *MAPT* polymorphism is associated with increased risk of dementia in Parkinson's disease (Williams-Gray *et al.*, 2013). The radioligand ¹⁸F-AV-1451 binds strongly to tau (Dani *et al.*, 2016) and a recent cross-sectional study found a correlation between ¹⁸F-AV-1451 uptake in the precuneus and inferior temporal gyrus with cognitive performance (Gomperts *et al.*, 2016), but this has not yet been confirmed longitudinally.

Unlike PiB or 18 F-AV-1451, which selectively bind to amyloid- β plaques and neurofibrillary tau tangles, respectively, 18 F-FDDNP binds to both tau and amyloid- β aggregates. Buongiorno and colleagues (2017) found that binding of 18 F-FDDNP globally and in lateral temporal regions was higher at baseline in people with Parkinson's disease who converted to PDD at follow-up than in patients who did not develop dementia and that baseline lateral temporal 18 F-FDDNP binding correlated with worse performance at later cognitive testing. Given that post-mortem evidence suggests it is the combination of pathological proteins that is most discriminatory for PDD (Compta *et al.*, 2011), it is of particular relevance that the best evidence for pathological protein imaging, in the absence of a specific α -synuclein ligand, is for a ligand sensitive to both amyloid and tau.

Neuroimaging of neuroinflammation

Increased microglial activation is seen in Parkinson's disease both within regions with Parkinson's disease-related pathology and at distant regions (Imamura et al., 2003). Changes in microglial morphology could be in response to local, microenvironment cues (Mrdjen et al., 2018) and may precede the spread of pathology in neurodegeneration (Streit et al., 2009). As microglial activation is linked to increased expression of the mitochondrial translocator protein (TSPO), ligands that bind to TSPO indicate areas of neuroinflammation. A study using a TSPO ligand demonstrated increased cortical microglial activation in patients with Parkinson's disease (with and without dementia) and identified increased left parietal neuroinflammation in patients with Parkinson's dementia compared Parkinson's patients without dementia (Edison et al., 2013). Importantly, even in Parkinson's patients without dementia, this measure of microglial activation in

temporo-parietal, occipital and frontal areas negatively correlated with cognitive performance. Measures of microglial activity are also sensitive to the earliest stages of dementia with Lewy bodies (Iannaccone *et al.*, 2013), suggesting that imaging measures of neuroinflammation such as these may have a role in predicting Parkinson's dementia.

Grey matter measurements

Grev matter atrophy may represent neuronal cell death and has long been associated with cognitive decline in Alzheimer's disease (Fox and Schott, 2004). This observation led to a large number of neuroimaging studies comparing patients with Parkinson's disease without cognitive impairment and people with PD-MCI. These showed varving atrophy patterns in frontal (Song et al., 2011; Melzer et al., 2012; Mak et al., 2013; Hanganu et al., 2014; Gao et al., 2017), temporal (Melzer et al., 2012; Hu et al., 2013; Mak et al., 2013; Pagonabarraga et al., 2013; Hanganu et al., 2014; Noh et al., 2014; Gao et al., 2017), occipital (Melzer et al., 2012; Pagonabarraga et al., 2013), parietal (Melzer et al., 2012; Pereira et al., 2014) and insular cortices (Mak et al., 2013; Hanganu et al., 2014), as well as subcortical atrophy (Melzer et al., 2013; Hanganu et al., 2014; Foo et al., 2017; Schneider et al., 2017), including hippocampal (Melzer et al., 2012; Schneider et al., 2017), amygdala (Melzer et al., 2012; Hanganu et al., 2014) and nucleus accumbens volume loss (Hanganu et al., 2014; Foo et al., 2017) (Fig. 1C). Such wide variability may reflect sensitivity differences across grey matter volume estimation methods [voxel-based morphometry (Song et al., 2011; Melzer et al., 2012; Mak et al., 2013), cortical surface-based analyses (Pagonabarraga et al., 2012; Hanganu et al., 2014; Pereira et al., 2014) and region of interest analyses (Choi et al., 2012)], as well as varying definitions of PD-MCI. Studies conducted prior to recent 2012 guidelines for definitions of PD-MCI (Litvan et al., 2012) used differing selection criteria (Song et al., 2011; Pagonabarraga et al., 2013) to studies using the new criteria (Mak et al., 2013; Foo et al., 2017).

Specific cognitive tests also differ between studies (Mak et al., 2013, 2015; Pereira et al., 2014), as well as the weight given to each cognitive domain. Overall, there is lack of evidence to ascertain which cognitive domains are most affected in Parkinson's disease. Despite methodological heterogeneities, there is some consistency in regions where atrophy correlates with cognitive involvement in Parkinson's disease. For example, precuneus (Pereira et al., 2014; Segura et al., 2014) and lingual gyrus (Pagonabarraga et al., 2013; Segura et al., 2014) thinning correlates with loss of semantic fluency and visuospatial performance (Fig. 1D), while temporal thinning correlates with memory (Mak et al., 2013; Pagonabarraga et al., 2013; Pereira et al., 2014).

Longitudinal grey matter studies are similarly affected by methodological discrepancies, including different assumptions for the correction of serial data and power, and few studies include large numbers. Despite this, some consistency is emerging. For example, hippocampal thinning is prominent in several studies (Aybek et al., 2009; Weintraub et al., 2012; Morales et al., 2013; Kandiah et al., 2014; Mak et al., 2015; Gasca-Salas et al., 2017; Gee et al., 2017). Another longitudinal study found frontal and cingulate thinning in patients that progressed to PDD, but it was the combination of biomarkers, including CSF, neuropsychological measures and grey matter volume that was most predictive for Parkinson's dementia (Compta et al., 2013). Ultimately, large prospective studies will be needed to determine the earliest neuroimaging correlates of Parkinson's dementia. This will be most effectively achieved by large-scale collaboration programmes such as the Parkinson's Progression Markers Initiative (PPMI, http:// www.ppmi-info.org/).

Variations in findings also likely reflect the low sensitivity of grey matter atrophy as a neural correlate of cognitive involvement in Parkinson's disease. Neuronal cell death, indexed by grey matter atrophy (Rossor *et al.*, 1997), is a relatively late event in the pathogenesis of Parkinson's dementia (Kurowska *et al.*, 2016). Axonal and synaptic accumulation of pathogenic proteins occurs at an earlier stage, before neuronal loss (Hattori *et al.*, 2013). Therefore, neuroimaging techniques sensitive to changes in axonal microstructure might be better suited to detect the earliest stages of cognitive involvement in Parkinson's disease.

White matter changes and diffusion MRI

White matter changes are potentially more sensitive to early processes in Parkinson's disease as they represent degeneration of axons and myelin damage, which may occur early in the course of the disease (Burke and Malley, 2013). Diffusion-weighted MRI (DWI) can provide in vivo information about microstructural integrity both in grey and white matter tissue (Le Bihan et al., 2001). Diffusion tensor imaging (DTI) is a technique that can reliably characterize such restriction by modelling the displacement of water molecules as a rotationally invariant tensor. The diffusion tensor is decomposed into a set of primary components that are then recombined as DTI metrics. These include mean diffusivity, which characterizes the overall molecular displacement, and fractional anisotropy, which indirectly captures the spatial coherence of such displacements, thus reflecting the level of restriction imposed by the parenchymal microstructure. Both metrics generally work on the assumption that water molecules are less coherently restricted as a result of disease processes such as axonal loss.

2550 | BRAIN 2018: 141; 2545–2560 J. H. Lanskey et al.

As measured by DTI, white matter alterations in Parkinson's disease increase as cognition worsens (Kamagata et al., 2013; Melzer et al., 2013; Agosta et al., 2014) (Fig. 2A). Fractional anisotropy is reduced in PDD (relative to controls) in major white matter tracts (Deng et al., 2013; Kamagata et al., 2013). In cross-sectional DTI studies in Parkinson's disease where white matter and grey matter were analysed concurrently, significant white matter alterations were identified in Parkinson's patients without dementia where signs of grey matter atrophy were yet unremarkable (Hattori et al., 2012; Agosta et al., 2014; Duncan et al., 2015). Such white matter changes included fractional anisotropy reductions (Hattori et al., 2013; Agosta et al., 2014) and mean diffusivity increases (Duncan et al., 2015) in the inferior and superior longitudinal fasciculi and inferior fronto-occipital fasciculus. In these studies, changes in grey matter were only detectable in patients with dementia (Hattori et al., 2012). This suggests DTI might be more sensitive to changes in white matter microstructure as early signs of cognitive involvement in Parkinson's disease when compared to measures of atrophy, but further longitudinal studies will be needed to establish the temporal sequence.

When particular cognitive domains are examined in patients with Parkinson's disease, abnormal tissue diffusivity is seen in specific cortical patterns (measured using fractional anisotropy and mean diffusivity) (Fig 2B). This is found for memory (Carlesimo et al., 2012; Melzer et al., 2013; Zheng et al., 2014), attention (Melzer et al., 2013; Zheng et al., 2014), executive function (Melzer et al., 2013; Theilmann et al., 2013; Zheng et al., 2014), language (Zheng et al., 2014; Duncan et al., 2015), and visuospatial domains (Theilmann et al., 2013). Mean diffusivity of parietal and frontal subcortical tracts is higher in early stage Parkinson's participants with impaired semantic fluency (Duncan et al., 2015), a measure that has been linked with dementia risk. Moreover, increased mean diffusivity is seen prior to reductions in fractional anisotropy or grey matter volume (Melzer et al., 2013).

Despite the sensitivity of fractional anisotropy and mean diffusivity, these measures are relatively non-specific. Recent advances in diffusion MRI technology allow more accurate quantification of tissue microstructure, in particular for neurite morphology. For example, Neurite Orientation Dispersion and Density Imaging (NODDI) is a technique that can better capture the microstructural complexity of axons and dendrites (Zhang et al., 2012). It has been suggested that this technique might be more sensitive to cortical and subcortical changes in Parkinson's disease than traditional voxel-based morphometry or surface-based cortical thickness estimations (Kamagata et al., 2017), but it has not been specifically used to study patients with Parkinson's dementia. More recently, a bi-tensor model has been applied to MRI diffusion data that separates the diffusion properties of water within brain tissue from water in extracellular space. In this way, free water within brain structures can be estimated. This technique may detect higher levels of free water in the posterior substantia nigra for patients with worse cognitive scores (Planetta *et al.*, 2016) and higher levels of free water predicted change in cognitive score after one-year follow-up (Ofori *et al.*, 2015).

Event-related functional MRI

Event-related functional MRI can be a sensitive indicator of presymptomatic cognitive dysfunction as it may reveal changes in blood oxygen level-dependent signals, reflecting altered patterns of neuronal activity, before gross structural changes are seen. Several groups have shown reduced activation in fronto-parietal regions including ventrolateral prefrontal cortex (VLPFC), dorsolateral prefrontal cortex (DLPFC) and caudate in Parkinson's patients compared with controls, during executive tasks (Monchi, 2004; Monchi et al., 2007; Baglio et al., 2011; Gawrys et al., 2014; Gerrits et al., 2015; Trujillo et al., 2015). However, these studies did not distinguish between different levels of cognitive function amongst patients with Parkinson's disease.

Lewis et al. (2003) used performance in an executive task (the Tower of London task) to differentiate cognitive function within patients with Parkinson's disease. They found that patients with poorer executive performance showed reduced activity in VLPFC, DLPFC and caudate whilst performing a memory task. Interestingly, during executive task performance, prefrontal cortex and caudate activities show a non-linear relationship between disease severity and activation, which relates to dopamine treatment (Rowe et al., 2008). Nagano-Saito (2014) showed reduced activity in VLPFC, DLPFC and caudate whilst planning set-shifting, in PD-MCI compared with Parkinson's disease and no cognitive involvement. During a memory task, PD-MCI patients showed reduced activity in anterior cingulate and caudate compared with Parkinson's disease patients without cognitive involvement. Importantly, they also showed that dopamine transporter binding correlated with blood oxygen level-dependent activity in caudate, suggesting a neurochemical substrate for these changes. However, working memory and executive deficits—caused by dysfunction in fronto-striatal networks—are not necessarily a precursor of dementia in Parkinson's disease. Therefore, these studies, whilst sensitive to executive dysfunction, may not be the most useful in identifying the earliest networks linked to Parkinson's dementia. It is instructive that one group (Baglio et al., 2011) showed additional reduced activation in occipital regions in Parkinson's disease, even during an executive task, suggesting that changes in occipital lobe activity may reflect preclinical cognitive dysfunction.

Despite evidence for the importance of visuospatial deficits as early precursors of cognitive dysfunction, there are few event-related functional MRI studies examining changes in brain activity related to visuo-spatial

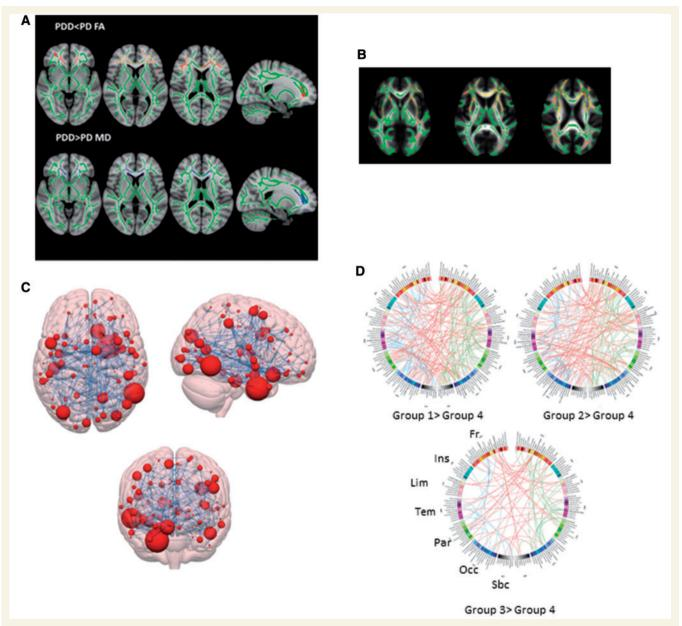

Figure 2 White matter changes in Parkinson's with cognitive involvement and changes in brain connectivity associated with cognitive changes in Parkinson's disease assessed using graph theoretical approaches. Tract-based spatial statistics results in Parkinson's patients with differing degrees of cognitive involvement. Voxel-wise group differences are shown in red (decreased fractional anisotropy), overlaid on the white matter skeleton (in green). Comparison of white matter integrity in this way reveals decreased fractional anisotropy and increased mean diffusivity in several major white matter tracts in Parkinson's patients with cognitive involvement. (A) Comparison of PDD and cognitively normal Parkinson's disease (PD). Adapted from Kamagata et al. (2013). (B) Associations between mean diffusivity and performance in semantic fluency task. Tract-based spatial statistics map showing areas of increased mean diffusivity (in yellow-red) in the white matter of patients with Parkinson's disease. A significant association is seen between increased mean diffusivity and lower semantic fluency score. Adapted from Duncan et al. (2015). (C) Comparisons between controls and PD-MCI using network-based statistics. Schematic representation of the component consisting of 235 edges considered significantly different between the groups. Brain nodes are scaled according to the number of edges in the significant component to which they are connected. Adapted from Abós et al. (2017). (D) Connectograms comparing patients with Parkinson's disease divided according to cognitive ability into four groups, where Group I is cognitively normal, and Group 4 has dementia. As cognitive impairment worsened, functional connectivity decreased. Between-group differences in functional connectivity especially concerned the ventral, prefrontal, temporal and occipital cortices. Links are coloured by connection type: left intrahemispheric (blue), interhemispheric (red) and right intrahemispheric (green). Brain regions are represented symmetrically. FA = fractional anisotropy; Fr = frontal; Ins = insula; Lim = cingular limbic; Par = parietal; Occ = occipital; Sbc = subcortical; Tem = temporal. Adapted from Lopes et al. (2017).

2552 | BRAIN 2018: 141; 2545–2560 J. H. Lanskey et al.

dysfunction in Parkinson's disease, and those that do are focused on visual hallucinations. For example, Meppelink et al. (2009) showed reduced blood oxygen level-dependent activity in lateral occipital cortex in patients with Parkinson's disease in the seconds before an image was recognized, but how this relates to cognitive dysfunction was not explored. Nemcova et al. (2017) showed reduced activation during an object-viewing task in the superior parietal lobe in PD-MCI compared with Parkinson's disease patients with normal cognition. Interestingly, the two groups did not differ in task accuracy, suggesting that altered activation in this brain region may precede loss of visuo-spatial function.

Combined functional neuroimaging with genotyping

Functional MRI of patients stratified for genes known to be implicated in Parkinson's dementia provides important insights into potential underlying substrates of cognitive heterogeneity in Parkinson's disease. For example, Winder-Rhodes et al. (2015) used event-related functional MRI to measure brain activations during a memory test involving picture encoding. They related common microtubule associated protein tau (MAPT) haplotypes to memory function and showed that hippocampal activation was lower in MAPT H1 homozygotes than in H2 carriers. Nombela and co-workers (2014) examined the effects of common variants implicated in Parkinson's disease cognition on neural activity during tasks specific to three separate cognitive domains: visuospatial performance, executive functions and memory. Their visuospatial mental rotation task revealed reduced parietal activation and impaired visuospatial performance particularly for MAPT H1 homozygotes. Intriguingly, they found a relationship between COMT met/met homozygotes and executive function in prefrontal cortex and caudate that was strongly related to dopamine dose. They found no relationship between COMT or MAPT and neural activity during the memory task, but noted an association between APOE4 allele carrier status and temporo-parietal activation during this task. Two earlier studies by the same group showed underactivation in a fronto-parietal network in COMT met/met homozygotes during attentional control and planning tasks (Williams-Gray et al., 2007, 2008). These combined neuroimaging and genotyping studies provide evidence for neurochemical and neuropathological underpinnings for the two distinct patterns of cognitive dysfunction in Parkinson's disease. COMT-associated changes in fronto-parietal regions point to dopaminergic networks and MAPT-linked visuospatial and hippocampal deficits implicate tau involvement in Parkinson's patients with prominent posterior cortical changes.

Resting state functional MRI

Resting state functional MRI (rs-fMRI) measures blood oxygen level-dependent signal fluctuations when participants are at rest. One method to identify signals obtained in such circumstances related to particular networks is to use independent component analysis (ICA), a technique that mathematically separates rs-fMRI data into independent components. ICA analysis of rs-fMRI data in brain networks may be sensitive to differences in cognitive performance. The most studied is the default mode network (DMN). DMN connectivity within medial and lateral occipito-parietal regions was increased in patients with PD-MCI compared to patients without cognitive impairment (Baggio et al., 2015). This is at odds with most other studies of DMN connectivity in Parkinson's dementia, which generally show reduced functional connectivity (Tessitore et al., 2012; Yao et al., 2014; Karunanayaka et al., 2016), and may be accounted for by differences in levodopa, which can alter DMN connectivity (Krajcovicova et al., 2012) or may reflect compensatory changes. Interestingly, increased connectivity was correlated with poorer visuo-perceptual scores (Baggio et al., 2015), consistent with importance of loss of visuo-perceptual function early in Parkinson's-associated dementia.

Quantitative susceptibility MRI

Selective neuronal vulnerability that predisposes to cognitive involvement in Parkinson's disease may relate to oxidative stress due in part to excessive brain iron deposition (Dias et al., 2014). Iron has the capacity to generate freeradical species that may precipitate the production of pathological α-synuclein (Li et al., 2011). Susceptibilityweighted imaging (SWI) and quantitative susceptibility mapping (QSM) are relatively new MRI techniques that show promise as proxies for regional cellular vulnerability due to iron accumulation. Both SWI (Schwarz et al., 2014) and QSM (Murakami et al., 2015; Langkammer et al., 2016; Du et al., 2017) have shown sensitivity levels in Parkinson's disease greater than ever before with MRI. Indeed, a recent whole-brain QSM study revealed widespread cross-sectional changes across brainstem and cortex in a Parkinson's disease cohort without dementia for which no abnormalities were detected using structural or DTI measures (Acosta-Cabronero et al., 2016). In addition, a longitudinal SWI study found changes on follow-up consistent with increased iron content in several basal ganglia structures that were partly associated with cognitive decline (Rossi et al., 2014). Taken together, these studies suggest that SWI and QSM can detect processes that are highly relevant to the cognitive aspects of Parkinson's disease.

Connectomics and graph theory

Connectomics is an emerging field, where neuroimaging data are used to generate brain networks. Functional and structural brain networks can be constructed using rs-fMRI and diffusion tractography, respectively. The brain is divided into distinct regions based on structural or functional information. Each brain region represents a node that may be connected to other nodes in the brain network. In structural brain networks these connections represent anatomical white matter connections, whereas in functional brain networks, connections represent temporal correlations from functional MRI time series (Fornito and Bullmore, 2015).

The topological characteristics of brain networks are described using a mathematical approach known as graph theory (Rubinov and Sporns, 2010). This quantifies relationships across the brain network. It includes measures of network segregation such as the clustering coefficient, which represents the fraction of a node's neighbours that are connected to each other (Glossary).

Functional connectomics

Rs-fMRI is commonly used in Parkinson's disease connectomics and cognition. However, network construction methodologies vary, making comparisons across studies difficult (Table 1). One study revealed higher clustering coefficients and modularity in PD-MCI than in patients without cognitive involvement (Baggio *et al.*, 2014), suggesting increased segregation of the functional connectome. Consistent with this, higher clustering coefficients were associated with impaired performance on visuo-spatial tasks.

In contrast, markers of increased segregation: higher clustering coefficient and reduced global efficiency were associated with a 'better' cognitive phenotype in another study (Lopes *et al.*, 2017). Increased segregation may relate to increased connections within specialized brain modules or loss of connections between brain modules, and depending on the balance of these, could be associated with either improved or worsened cognition. Conflicting results may also arise due to methodological differences in calculating graph theory metrics.

A machine learning approach was recently used to classify PD-MCI and Parkinson's disease without cognitive involvement based on functional connectomes (Abós *et al.*, 2017) (Fig. 2C). Connections used in the classification procedure correlated with executive and visuospatial scores. A network-based statistics (NBS) analysis revealed reduced connectivity in occipital-temporal and occipital-frontal connections in PD-MCI compared to controls. This suggests that inter-regional connections, particularly those involving the occipital lobe, are associated with cognitive impairment in Parkinson's disease. Correlations between connectivity of visuospatial modules and cognitive performance are even

seen in early, drug-naïve Parkinson's disease (Luo et al., 2015).

Another group investigated differences in functional connectomes across cognitive subgroups in Parkinson's disease (Lopes *et al.*, 2017) (Fig. 2D). A cluster analysis was performed on a neuropsychological battery splitting patients into five phenotypes, from cognitively intact to severe deficits across cognitive domains. NBS analysis revealed associations between cognitive phenotype and connections involving frontal, temporal, occipital and basal ganglia regions. Separating connections into interhemispheric and intrahemispheric subtypes showed that interhemispheric connections differed between phenotype extremes. This suggests that loss of connections between hemispheres may impact on cognition in Parkinson's disease [similar associations are seen in Huntington's disease (McColgan *et al.*, 2017)].

Structural connectomics

Global network changes in PD-MCI are also seen using structural connectomics (Galantucci *et al.*, 2017), where higher clustering coefficient and reduced global efficiency were found in PD-MCI compared to Parkinson's patients without cognitive involvement. This is consistent with the model that PD-MCI is associated with increased network segregation and reduced integration and that loss of connections between functional brain modules impairs cognitive functions that require inter-module cooperation (Lopes *et al.*, 2017).

Connectomics and regional gene expression

Brain structure and function at the macrostructural level can now be linked to gene expression at a cellular level using atlases of gene expression microarray data (Hawrylycz *et al.*, 2012, 2015). In Parkinson's disease, regions with the largest reductions in connection strength show highest regional expression of *MAPT* (Rittman *et al.*, 2016). In health, brain regions with long-range connections are enriched for genes involved in oxidative metabolism and mitochondrial function (Vértes *et al.*, 2016). This is in keeping with the observation that genetic mutations associated with Parkinson's disease frequently affect these pathways (Helley *et al.*, 2017).

Taken together, connectomic studies of cognitive impairment in Parkinson's disease suggest loss of network segregation and integration, affecting hub regions specifically, with prominent loss of connections between hemispheres and specialized functional modules, particularly in posterior brain regions. However, integrating findings across studies is difficult because of methodological differences and the use of unselected Parkinson's disease cohorts where cognitive phenotypes are ill-defined. These studies highlight the potential for connectomics to identify vulnerable networks and connections involved in PDD. As graph-theoretical

Table | Summary of connectome studies investigating connectivity and cognition in Parkinson's disease

Author	Modality	Modality Patient groups (n)	Connectome construction	Analysis	Global changes	Regional changes
Abós et al., 2017	fMRI	HC (38), PD-non-MCI (43), PD-MCI (27)	Weighted, no threshold	NBS (PD-MCI versus HC)	I	Occipito-temporal, occipito-frontal
Baggio et al., 2014	fMRI	HC (36), PD-non-MCI (43), PD-MCI (23)	Weighted, density	GT (ANOVA and cognitive score correlations)	↑ Mod/↑ CC	Tempo-parietal, fronto-temporal
Galantucci et al., 2017	IW O	HC (41), PD-non-MCI (54), PD-MCI (54)	Weighted, no threshold	GT/NBS (*PD-MCI versus HC, 'PD-non-MCI	↑ CC/↓ GE	$^{*+}^{\Delta}$ Frontal, $^{*+}^{\Delta}$ temporal, $^{*+}^{\Delta}$ parietal, $^{*+}^{\Delta}$ occipital, $^{*+}^{\Delta}$ cingulate, $^{*+}^{\Delta}$ BG
				versus HC, APD-MCI		
Pereira et al., 2015	Σ <u>R</u>	HC (56), PD-non-MCI (90), PD-MCI (33)	Weighted, density threshold	GT (*PD-MCI) GT (*PD-MCI versus HC, *PD-MCI versus PD-MCI)	↓ GE/↑ PL	**Superior frontal, *superior parietal, tinferior parietal
Lopes et al., 2017	fMRI	PD (156), cognitive	Weighted, AUC	GT/NBS (ANOVA	+ CC/↑ GE	Interhemispheric
Luo et al., 2015	fMRI	subgroups HC (47), PD (47)	Binary, AUC	across cognitive groups) GT (cognitive	↑ CC/↓ LE	Meso-cortical - visuospatial
Lebedev et al., 2014	fMRI	PD (30)	Weighted, no threshold	GT (cognitive	I	Frontal, parietal, limbic, BG
Koshimori et al., 2016	fMRI	HC (25), PD (45)	Binary, density threshold	GT (cognitive score correlations)	I	NS

AUC = area under the curve; BG = basal ganglia; CC = clustering coefficient; fMRI = functional MRI; GE = global efficiency; GT = graph theory; HC = healthy controls; LE = local efficiency; MNI = Montreal Neurological Institute; Mod = modularity; NBS = network-based statistics; NS = not significant; PD-non-MCI = Parkinson's disease without mild cognitive impairment or dementia; PL = path length.

***Asymbols in 'Analysis' column indicate which comparisons are referred to in the 'Regional changes' column. Loss of connections between specialized brain regions (e.g. occipito-temporal) and between cerebral hemispheres (inter-hemispheric) are commonly associated with PD-MCI. Conflicting results with respect to global graph theory metrics (i.e. CC and GE) are likely due to methodological differences in connectome construction.

Glossary of graph theory metrics

Area under the curve: Graph theory metrics are calculated across a range of sparsity thresholds and the area under the curve is calculated in order to avoid choosing an arbitrary threshold value.

Betweenness centrality: The fraction of all shortest paths in the network that pass through a given node.

Clustering coefficient: Fraction of a node's neighbours that are connected to each other.

Degree: Represents the number of binary connections a brain region has.

Edge: Connections between brain regions defined using structural or functional brain imaging.

Eigen vector centrality: A measure that assigns increasing importance to a node if both they and their neighbours are highly connected to hub regions.

Global efficiency (GE): Inverse of shortest average path length.

Modularity: Subdivision of the network such that a module is defined as a group of regions that are highly connected to each other with minimal connections outside the group.

Motif: Patterns of interconnections occurring in a brain network at a significantly higher frequency than those occurring in randomized networks. **Network-based statistics (NBS):** This is a statistical method that controls the family-wise error rate when mass univariate tests of all connections in a connectome are undertaken.

Node: A brain region usually defined using a brain atlas

Path length (PL): Minimum number of connections that must be traversed to go from one node to another.

Small worldness: The optimal balance between local clustering (clustering coefficient) and shortest path length.

Strength: A weighted version of degree that represents the sum of connection weights for a given brain region.

Thresholding: Applying a threshold below which connections are removed from the connectivity matrix. This is used to remove spurious connections and create sparsity in the matrix. Many methods are available; however, there is currently no consensus with respect to the optimal approach.

Weighting: Brain networks can be binary, where connections or either absent or present, or weighted based on diffusion metrics, such as fractional anisotropy, or the magnitude of temporal correlation between time series in the case of rs-fMRI.

methodologies are refined and applied consistently across groups, or within large-scale collaborative studies, they will have increasing importance for early neuroimaging detection of cognitive involvement in Parkinson's disease.

Neuroimaging and multimodal predictors of Parkinson's dementia

Recently, large-scale collaborations have enabled researchers to combine clinical, demographic, biological and genetic factors to determine predictors for Parkinson's dementia. Liu et al. (2017) developed a specific and sensitive algorithm for global cognitive impairment in a large dataset comprising over 3000 patients across nine cohorts. Their algorithm, which includes factors such as age at onset, gender, depression and motor scores, as well as baseline Mini-Mental State Examination, has the advantage of being cheap and noninvasive. It therefore has potential for widespread uptake for disease stratification. However, mean time from disease onset was >6 years. Neuroimaging has the potential to identify at-risk patients far earlier along the disease course and even before they exhibit reduced performance on standard cognitive tests. Other groups have combined clinical and neuroimaging measures in large-scale collaborations, capitalizing on the PPMI programme. Schrag and colleagues (2016) reported good accuracy (area under the curve 0.80) for an algorithm to predict cognitive impairment at 2 years combining clinical measures (excluding baseline cognitive score), CSF parameters and DAT SPECT imaging results at the time of diagnosis. Another recent study (Fereshtehnejad et al., 2017) used clinical, CSF and neuroimaging markers in a data-driven approach to stratify patients with Parkinson's disease into distinct clusters based on progression and showed a separate rapidly progressing diffuse malignant subtype. The neuroimaging measures in that study were deformation-based morphometry, a method of identifying disease-specific atrophy patterns, and SPECT imaging using a DAT tracer. Although comparisons between clinical subtypes did not survive multiple comparison testing, partly because neuroimaging was available in only a subset, the principle of applying these metrics in combination with other clinical measures shows important potential for defining Parkinson's subtypes. DAT SPECT imaging, structural MRI and DTI were also used in combination with other clinical and biological modalities by Caspell-Garcia (2017) to examine predictors of cognitive impairment. They showed that predictors of cognitive impairment were linked with dopamine deficiency (COMT and BDNF polymorphisms, and ipsilateral DAT availability). Although whether identified patients develop persistent dementia over time will need to be determined with longer follow-up. Decreased volume in widespread brain regions also predicted cognitive impairment, particularly in frontal, parietal, temporal and occipital regions. So far, these early findings in large longitudinal cohorts are relatively nonspecific. They suggest that the right neuroimaging techniques, in combination with other multimodal measures,

2556 BRAIN 2018: 141; 2545–2560 J. H. Lanskey et al.

may have a role to predict the earliest stages of cognitive involvement, as well providing important insights into underlying pathophysiological mechanisms of Parkinson's dementia.

Conclusion

In its current state, neuroimaging is still not able to accurately predict dementia in patients affected by Parkinson's disease. However, new techniques sensitive to tissue microstructure/biochemical alterations that reflect the very earliest stages of cognitive involvement are now becoming available. The most predictive technologies are likely to be sensitive to axonal damage, show specificity for underlying neuropathological substrates, such as ligands that bind to tau and amyloid, and may involve multimodal approaches. They will need to be specifically tested longitudinally in large-scale studies of patients with Parkinson's disease to assess their role in early detection of cognitive involvement and ultimately in predicting Parkinson's dementia. The current move towards large-scale, international collaborative imaging initiatives, especially in combination with other clinical and biological modalities is an essential step towards better-powered, longitudinal imaging studies to provide insights into the biology underlying dementia in Parkinson's disease and ultimately pave the way for therapeutic interventions aimed at slowing the development of dementia in Parkinson's disease.

Funding

R.S.W. is supported by a Clinical Research Career Development Fellowship from the Wellcome (201567/Z/16/Z) and has received funding from UCL, the Academy of Medical Sciences and the National Institute for Health Research University College London Hospitals Biomedical Research Centre (BRC302/NS/RW/101410). GR is supported by the Wellcome Trust. J.L. has no funding sources to declare. J.A.C.: The Wellcome Centre for Human Neuroimaging is supported by core funding from the Wellcome (203147/Z/16/Z). H.R.M. is supported by Parkinson's UK, the NIHR UCLH BRC, Wellcome Trust, Guarantors of Brain, the Drake Foundation, Cure Parkinson's Trust, S Koe Research Fellowship, CBD Solutions, the PSP Association and the MRC. A.E.S. is supported by grants from Parkinson's UK, ESRC, NIHR, GE Healthcare (23/5/13 PO2580367614), EU Commission and the National Institute for Health Research University College London Hospitals Biomedical Research Centre.

Competing interests

A.E.S. reports personal fees from Medtronic and AstraZeneca. H.R.M. reports personal fees from Teva,

AbbVie, Boehringer Ingelheim, and GSK. R.S.W. reports personal fees from GE Healthcare

References

- Aarsland D, Brønnick K, Larsen JP, Tysnes OB, Alves G. Cognitive impairment in incident, untreated parkinson disease: the norwegian parkwest study. Neurology 2009; 72: 1121–26.
- Aarsland D, Bronnick K, Williams-Gray C, Weintraub D, Marder K, Kulisevsky J, et al. Mild cognitive impairment in Parkinson disease: a multicenter pooled analysis. Neurology 2010; 75: 1062–9.
- Abós A, Baggio HC, Segura B, García-Díaz AI, Compta Y, Martí MJ, et al. Discriminating cognitive status in Parkinson's disease through functional connectomics and machine learning. Sci Rep 2017; 7: 45347.
- Acosta-Cabronero J, Cardenas-Blanco A, Betts MJ, Butryn M, Valdes-Herrera JP, Galazky I, et al. The whole-brain pattern of magnetic susceptibility perturbations in Parkinson's disease. Brain 2016; 140: 118–31.
- Agosta F, Canu E, Stefanova E, Sarro L, Tomić A, Špica V, et al. Mild cognitive impairment in Parkinson's disease is associated with a distributed pattern of brain white matter damage. Hum Brain Mapp 2014; 35: 1921–9.
- Akhtar RS, Xie SX, Chen YJ, Rick J, Gross RG, Nasrallah IM, et al. Regional brain amyloid-β accumulation associates with domain-specific cognitive performance in Parkinson disease without dementia. PLoS One 2017; 12: 1–18.
- Arnaldi D, Campus C, Ferrara M, Famà F, Picco A, De Carli F, et al. What predicts cognitive decline in *de novo* Parkinson's disease? Neurobiol Aging 2012; 33: 1127.e11–e20.
- Athauda D, Maclagan K, Skene SS, Bajwa-Joseph M, Letchford D, Chowdhury K, et al. Exenatide once weekly versus placebo in Parkinson's disease: a randomised, double-blind, placebo-controlled trial. Lancet 2017; 6736: 1–12.
- Aybek S, Lazeyras F, Gronchi-Perrin A, Burkhard PR, Villemure JG, Vingerhoets FJG. Hippocampal atrophy predicts conversion to dementia after STN-DBS in Parkinson's disease. Park Relat Disord 2009; 15: 521-4.
- Baba T, Hosokai Y, Nishio Y, Kikuchi A, Hirayama K, Suzuki K, et al. Longitudinal study of cognitive and cerebral metabolic changes in Parkinson's disease. J Neurol Sci 2017; 372: 288–93.
- Baggio H-C, Sala-Llonch R, Segura B, Marti M-J, Valldeoriola F, Compta Y, et al. Functional brain networks and cognitive deficits in Parkinson's disease. Hum Brain Mapp 2014; 35: 4620–34.
- Baggio HC, Segura B, Sala-Llonch R, Marti MJ, Valldeoriola F, Compta Y, et al. Cognitive impairment and resting-state network connectivity in Parkinson's disease. Hum Brain Mapp 2015; 36: 199–212.
- Baglio F, Blasi V, Falini A, Farina E, Mantovani F, Olivotto F, et al. Functional brain changes in early Parkinson's disease during motor response and motor inhibition. Neurobiol Aging 2011; 32: 115–24.
- Bohnen NI, Albin RL, Müller MLTM, Petrou M, Kotagal V, Koeppe RS, et al. Frequency of cholinergic and caudate nucleus dopaminergic deficits across the predemented cognitive spectrum of Parkinson disease and evidence of interaction effects. JAMA Neurol 2015; 72: 194–200.
- Bohnen NI, Kaufer DI, Hendrickson R, Ivanco LS, Lopresti BJ, Constantine GM, et al. Cognitive correlates of cortical cholinergic denervation in Parkinson's disease and parkinsonian dementia. J Neurol 2006; 253: 242–7.
- Bohnen NI, Koeppe RA, Minoshima S, Giordani B, Albin RL, Frey KA, et al. Cerebral glucose metabolic features of Parkinson disease and incident dementia: longitudinal study. J Nucl Med 2011; 52: 848–55.
- Brück A, Portin R, Lindell A, Laihinen A, Bergman J, Haaparanta M, et al. Positron emission tomography shows that impaired frontal

- lobe functioning in Parkinson's disease is related to dopaminergic hypofunction in the caudate nucleus. Neurosci Lett 2001; 311: 81–4.
- Buongiorno M, Antonelli F, Compta Y, Fernandez Y, Pavia J, Lomeña F, et al. Cross-sectional and longitudinal cognitive correlates of FDDNP PET and CSF amyloid-β and Tau in Parkinson's disease. J Alzheimers Dis 2017; 55: 1261–72.
- Burke RE, Malley KO. Axon degeneration in Parkinson's disease. Exp Neurol 2013; 246: 72–83.
- Campbell MC, Markham J, Flores H, Hartlein JM, Goate AM, Cairns NJ, et al. Principal component analysis of PiB distribution in Parkinson and Alzheimer diseases. Neurology 2013; 81: 520–7.
- Carlesimo GA, Piras F, Assogna F, Pontieri FE, Caltagirone C, Spalletta G. Hippocampal abnormalities and memory deficits in Parkinson disease: a multimodal imaging study. Neurology 2012; 78: 1939–45.
- Caspell-Garcia C, Simuni T, Tosun-Turgut D, Wu IW, Zhang Y, Nalls M, et al. Multiple modality biomarker prediction of cognitive impairment in prospectively followed *de novo* Parkinson disease. PLoS One 2017; 12: 1–18.
- Choi SH, Jung TM, Lee JE, Lee SK, Sohn YH, Lee PH. Volumetric analysis of the substantia innominata in patients with Parkinson's disease according to cognitive status. Neurobiol Aging 2012; 33: 1265–72.
- Christopher L, Marras C, Duff-Canning S, Koshimori Y, Chen R, Boileau I, et al. Combined insular and striatal dopamine dysfunction are associated with executive deficits in Parkinson's disease with mild cognitive impairment. Brain 2014; 137: 565–75.
- Chung CY, Koprich JB, Siddiqi H, Isacson O. Dynamic changes in presynaptic and axonal transport proteins combined with striatal neuroinflammation precede dopaminergic neuronal loss in a Rat Model of AAV α-synucleinopathy. J Neurosci 2009; 29: 3365–73.
- Compta Y, Parkkinen L, O'Sullivan SS, Vandrovcova J. Lewy- and Alzheimer-type pathologies in Parkinson's disease dementia: which is more important? Brain 2011; 134: 1493–505.
- Compta Y, Pereira JB, Ríos J, Ibarretxe-Bilbao N, Junqué C, Bargalló N, et al. Combined dementia-risk biomarkers in Parkinson's disease: a prospective longitudinal study. Park Relat Disord 2013; 19: 717–24.
- Dani M, Brooks DJ, Edison P. Tau imaging in neurodegenerative diseases. Eur J Nucl Med Mol Imaging 2016; 43: 1139–50.
- Deng B, Zhang Y, Wang L, Peng K, Han L, Nie K, et al. Diffusion tensor imaging reveals white matter changes associated with cognitive status in patients with Parkinson's disease. Am J Alzheimers Dis Other Demen 2013; 28: 154–64.
- Derejko M, Slawek J, Wieczorek D, Brockhuis B, Dubaniewicz M, Lass P. Regional cerebral blood flow in Parkinson's disease as an indicator of cognitive impairment. Nucl Med Commun 2006; 27: 945–51.
- Dias V, Junn E, Mouradian MM. The role of oxidative stress in Parkinson's disease. J Park. Dis 2014; 3: 461–91.
- Domellöf ME, Ekman U, Forsgren L, Elgh E. Cognitive function in the early phase of Parkinson's disease, a five-year follow-up. Acta Neurol Scand 2015; 132: 79–88.
- Du G, Liu T, Lewis MM, Kong L, Wang Y, Connor J, et al. Quantitative susceptibility mapping of the midbrain in Parkinson's disease. Mov Disord 2016; 31: 317–24.
- Du G, Liu T, Lewis MM, Kong L, Connor J, Mailman RB, et al. HHS Public Access. 2017; 31: 317–24.
- Duncan GW, Firbank MJ, Yarnall AJ, Khoo TK, Brooks DJ, Barker RA, et al. Gray and white matter imaging: a biomarker for cognitive impairment in early Parkinson's disease? Mov Disord 2015; 31: 103–10.
- Edison P, Ahmed I, Fan Z, Hinz R, Gelosa G, Ray Chaudhuri K, et al. Microglia, amyloid, and glucose metabolism in Parkinson's disease with and without dementia. Neuropsychopharmacology 2013; 38: 938–49.

- Ekman U, Eriksson J, Forsgren L, Mo SJ, Riklund K, Nyberg L. Functional brain activity and presynaptic dopamine uptake in patients with Parkinson's disease and mild cognitive impairment: a cross-sectional study. Lancet Neurol 2012; 11: 679–87.
- Emre M, Aarsland D, Brown R, Burn DJ, Duyckaerts C, Mizuno Y, et al. Clinical diagnostic criteria for dementia associated with Parkinson's disease. Mov Disord 2007; 22: 1689–707.
- Fereshtehnejad S-M, Zeighami Y, Dagher A, Postuma RB. Clinical criteria for subtyping Parkinson's disease: biomarkers and longitudinal progression. Brain 2017; 140: 1959–76.
- Firbank MJ, Yarnall AJ, Lawson RA, Duncan GW, Khoo TK, Petrides GS, et al. Cerebral glucose metabolism and cognition in newly diagnosed Parkinson's disease: ICICLE-PD study. J Neurol Neurosurg Psychiatry 2017; 88: 310–16.
- Foo H, Mak E, Yong TT, Wen MC, Chander RJ, Au WL, et al. Progression of subcortical atrophy in mild Parkinson's disease and its impact on cognition. Eur J Neurol 2017; 24: 341–8.
- Fornito A, Bullmore ET. Connectomics: a new paradigm for understanding brain disease. Eur Neuropsychopharmacol 2015; 25: 733–8.
- Foster ER, Campbell MC, Burack MA, Hartlein J, Flores HP, Cairns NJ, et al. Amyloid imaging of Lewy body-associated disorders. Mov Disord 2010; 25: 2516–23.
- Fox NC, Schott JM. Imaging cerebral atrophy: normal ageing to Alzheimer's disease. Lancet 2004; 363: 392–4.
- Galantucci S, Agosta F, Stefanova E, Basaia S, van den Heuvel MP, Stojković T, et al. Structural brain connectome and cognitive impairment in Parkinson disease. Radiology 2017; 283: 515–25.
- Gao Y, Nie K, Huang B, Mei M, Guo M, Xie S, et al. Changes of brain structure in Parkinson's disease patients with mild cognitive impairment analyzed via VBM technology. Neurosci Lett 2017; 658: 121–32.
- Garcia-Garcia D, Clavero P, Salas CG, Lamet I, Arbizu J, Gonzalez-Redondo R, et al. Posterior parietooccipital hypometabolism may differentiate mild cognitive impairment from dementia in Parkinson's disease. Eur J Nucl Med Mol Imaging 2012; 39: 1767–77.
- Gasca-Salas C, García-Iorenzo D, Garcia-Garcia D. Parkinson's disease with mild cognitive impairment: severe cortical thinning antedates dementia. Brain Imaging Behav 2017, in press. doi: 10.1007/s11682-017-9751-6.
- Gawrys L, Falkiewicz M, Pilacinski A, Riegel M, Piatkowska-Janko E, Bogorodzki P, et al. The neural correlates of specific executive dysfunctions in Parkinson's disease. Acta Neurobiol Exp 2014; 74: 465–78.
- Gee M, Dukart J, Draganski B, Wayne Martin WR, Emery D, Camicioli R. Regional volumetric change in Parkinson's disease with cognitive decline. J Neurol Sci 2017; 373: 88–94.
- Gerrits NJHM, van der Werf YD, Verhoef KMW, Veltman DJ, Groenewegen HJ, Berendse HW, et al. Compensatory fronto-parietal hyperactivation during set-shifting in unmedicated patients with Parkinson's disease. Neuropsychologia 2015; 68: 107–16.
- Gomperts S, Locascio J, Rentz D, Santarlasci A, Marquie M, Johnson K, et al. Amyloid is linked to cognitive decline in patients with Parkinson disease without dementia. Neurology 2013; 80: 85–91.
- Gomperts SN, Locascio JJ, Makaretz SJ, Schultz A, Caso C, Vasdev N, et al. Tau positron emission tomographic imaging in lewy body diseases. JAMA Neurol 2016; 2129: 1–8.
- Gomperts SN, Locascio JJ, Marquie M, Santarlasci AL, Rentz DM, Maye J, et al. Brain amyloid and cognition in Lewy body diseases. Mov Disord 2012; 27: 965–73.
- González-Redondo R, García-García D, Clavero P, Gasca-Salas C, García-Eulate R, Zubieta JL, et al. Grey matter hypometabolism and atrophy in Parkinson's disease with cognitive impairment: a two-step process. Brain 2014; 137: 2356–67.
- Hale MW, Lowry CA. Functional topography of midbrain and pontine serotonergic systems: implications for synaptic regulation of serotonergic circuits. Psychopharmacology 2011; 213: 243–64.

- Hanganu A, Bedetti C, Degroot C, Mejia-Constain B, Lafontaine AL, Soland V, et al. Mild cognitive impairment is linked with faster rate of cortical thinning in patients with Parkinson's disease longitudinally. Brain 2014; 137: 1120–9.
- Hattori N, Yabe I, Sakushima K, Tamaki N. Brain regions associated with cognitive impairment in patients with Parkinson disease. Clin Nucl Med 2013; 38: 315–20.
- Hattori T, Orimo S, Aoki S, Ito K, Abe O, Amano A, et al. Cognitive status correlates with white matter alteration in Parkinson's disease. Hum Brain Mapp 2012; 33: 727–39.
- Hawrylycz M, Miller JA, Menon V, Feng D, Dolbeare T, Guillozet-Bongaarts AL, et al. Canonical genetic signatures of the adult human brain. Nat Neurosci 2015; 18: 1832–44.
- Hawrylycz MJ, Lein ES, Guillozet-Bongaarts AL, Shen EH, Ng L, Miller JA, et al. An anatomically comprehensive atlas of the adult human brain transcriptome. Nature 2012; 489: 391–9.
- Helley MP, Pinnell J, Sportelli C, Tieu K. Mitochondria: a common target for genetic mutations and environmental toxicants in Parkinson's disease. Front Genet 2017; 8: 1–24.
- Hilker R, Thomas AV, Klein JC, Weisenbach S, Kalbe E, Burghaus L, et al. Dementia in Parkinson disease: functional imaging of cholinergic and dopaminergic pathways. Neurology 2005; 65: 1716–22.
- Homenko J, Susin D, Kataeva G, Irishina J, Zavolokov I. Characteristics of cerebral glucose metabolism in patients with cognitive impairment in Parkinson's disease [in Russian]. Žurnal Nevrol Psihiatr Im S S Korsakova 2017; 117: 46–51.
- Hu MT, Taylor-Robinson SD, Chaudhuri KR, Bell JD, Labbé C, Cunningham VJ, et al. Cortical dysfunction in non-demented Parkinson's disease patients: a combined (31)P-MRS and (18)FDG-PET study. Brain 2000; 123 (Pt 2): 340–52.
- Hu X, Zhang J, Zhang Y, Wu Y, Chen L, Wang J. Mild cognitive impairment in patients with Parkinson's disease: a voxel-based morphometry analysis of gray matter. 中国医学影像技术 2013; 29: 24–29.
- Huang C, Mattis P, Tang C, Perrine K, Carbon M, Eidelberg D. Metabolic brain networks associated with cognitive function in Parkinson's disease. Neuroimage 2007; 34: 714–23.
- Iannaccone S, Cerami C, Alessio M, Garibotto V, Panzacchi A, Olivieri S, et al. *In vivo* microglia activation in very early dementia with Lewy bodies, comparison with Parkinson's disease. Park Relat Disord 2013; 19: 47–52.
- Imamura K, Hishikawa N, Sawada M, Nagatsu T, Yoshida M, Hashizume Y. Distribution of major histocompatibility complex class II-positive microglia and cytokine profile of Parkinson's disease brains. Acta Neuropathol 2003; 106: 518–26.
- Irwin DJ, Grossman M, Weintraub D, Hurtig HI, Duda JE, Xie SX, et al. Neuropathological and genetic correlates of survival and dementia onset in synucleinopathies: a retrospective analysis. Lancet Neurol 2017; 16: 1234.
- Irwin DJ, Lee VM-Y, Trojanowski JQ. Parkinson's disease dementia: convergence of α-synuclein, tau and amyloid-β pathologies. Nat Rev Neurosci 2013; 14: 626–36.
- Jokinen P, Scheinin N, Aalto S, Någren K, Savisto N, Parkkola R, et al. [11C]PIB-, [18F]FDG-PET and MRI imaging in patients with Parkinson's disease with and without dementia. Park Relat Disord 2010; 16: 666–70.
- Kamagata K, Motoi Y, Tomiyama H, Abe O, Ito K, Shimoji K, et al. Relationship between cognitive impairment and white-matter alteration in Parkinson's disease with dementia: tract-based spatial statistics and tract-specific analysis. Eur Radiol 2013; 23: 1946–55.
- Kamagata K, Zalesky A, Hatano T, Ueda R, Di Biase MA, Okuzumi A, et al. Gray matter abnormalities in idiopathic Parkinson's disease: evaluation by diffusional kurtosis imaging and neurite orientation dispersion and density imaging. Hum Brain Mapp 2017; 3722: 3704–22
- Kandiah N, Zainal NH, Narasimhalu K, Chander RJ, Ng A, Mak E, et al. Hippocampal volume and white matter disease in the

- prediction of dementia in Parkinson's disease. Parkinsonism Relat Disord 2014; 20: 1203–8.
- Karunanayaka PR, Lee EY, Lewis MM, Sen S, Eslinger PJ, Yang QX, et al. Default mode network differences between rigidity- and tremor-predominant Parkinson's disease. Cortex 2016; 81: 239–50.
- Kawabata K, Tachibana H, Sugita M. Cerebral blood flow and dementia in Parkinson's disease. J Geriatr Psychiatry Neurol 1991; 4: 194–203.
- Kehagia AA, Barker RA, Robbins TW. Cognitive impairment in Parkinson's disease: the dual syndrome hypothesis. Neurodegener Dis 2012; 11: 79–92.
- Klein JC, Eggers C, Kalbe E, Weisenbach S, Hohmann C, Vollmar S, et al. Neurotransmitter changes in dementia with Lewy bodies and Parkinson disease dementia in vivo. Neurology 2010; 74: 885–92.
- Ko JH, Antonelli F, Monchi O, Ray N, Rusjan P, Houle S, et al. Prefrontal dopaminergic receptor abnormalities and executive functions in Parkinson's disease. Hum Brain Mapp 2013; 34: 1591–604.
- Koshimori Y, Cho SS, Criaud M, Christopher L, Jacobs M, Ghadery C, et al. Disrupted nodal and hub organization account for brain network abnormalities in Parkinson's disease. Front Aging Neurosci 2016: 8: 259.
- Krajcovicova L, Mikl M, Marecek R, Rektorova I. The default mode network integrity in patients with Parkinson's disease is levodopa equivalent dose-dependent. J Neural Transm 2012; 119: 443–54.
- Kuhl DE, Minoshima S, Fessler JA, Frey KA, Foster NL, Ficaro EP, et al. *In vivo* mapping of cholinergic terminals in normal aging, Alzheimer's disease, and Parkinson's disease. Ann Neurol 1996; 40: 399–410.
- Kurowska Z, Kordower JH, Stoessl AJ, Burke RE, Brundin P, Yue Z, et al. Is axonal degeneration a key early event in Parkinson's disease? J Parkinsons Dis 2016; 6: 703–7.
- Langkammer C, Pirpamer L, Seiler S, Deistung A, Schweser F, Franthal S, et al. Quantitative susceptibility mapping in Parkinson's disease. PLoS One 2016; 11: 1–13.
- Le Bihan D, Mangin JF, Poupon C, Clark CA, Pappata S, Molko N, et al. Diffusion tensor imaging: concepts and applications. J Magn Reson Imaging 2001; 13: 534–46.
- Lebedev AV, Westman E, Simmons A, Lebedeva A, Siepel FJ, Pereira JB, et al. Large-scale resting state network correlates of cognitive impairment in Parkinson's disease and related dopaminergic deficits. Front Syst Neurosci 2014; 8: 45.
- Lewis SJG, Dove A, Robbins TW, Barker RA, Owen AM. Cognitive impairments in early Parkinson's disease are accompanied by reductions in activity in frontostriatal neural circuitry. J Neurosci 2003; 23: 6351–6.
- Li W, Jiang H, Song N, Xie J. Oxidative stress partially contributes to iron-induced alpha-synuclein aggregation in SK-N-SH cells. Neurotox Res 2011; 19: 435–42.
- Litvan I, Goldman JG, Tröster AI, Schmand BA, Weintraub D, Petersen RC, et al. Diagnostic criteria for mild cognitive impairment in Parkinson's disease: Movement Disorder Society Task Force guidelines. Mov Disord 2012; 27: 349–56.
- Liu G, Locascio JJ, Corvol JC, Boot B, Liao Z, Page K, et al. Prediction of cognition in Parkinson's disease with a clinical–genetic score: a longitudinal analysis of nine cohorts. Lancet Neurol 2017; 16: 620–9.
- Lopes R, Delmaire C, Defebvre L, Moonen AJ, Duits AA, Hofman P, et al. Cognitive phenotypes in parkinson's disease differ in terms of brain-network organization and connectivity. Hum Brain Mapp 2017; 38: 1604–21.
- Lorenz R, Samnick S, Dillmann U, Schiller M, Ong MF, Fassbender K, et al. Nicotinic alpha4beta2 acetylcholine receptors and cognitive function in Parkinson's disease. Acta Neurol Scand 2014; 130: 164–71.
- Luo CY, Guo XY, Song W, Chen Q, Cao B, Yang J, et al. Functional connectome assessed using graph theory in drug-naive Parkinson's disease. J Neurol 2015; 262: 1557–67.

- Ma A, Zhang B, Pan X, Gao S, Li Z. Cerebral glucose metabolism in Parkinson's disease with dementia [in Chinese]. Zhonghua Yi Xue Za Zhi 2008; 88: 2623–8.
- Mak E, Su L, Williams GB, Firbank MJ, Lawson RA, Yarnall AJ, et al. Baseline and longitudinal grey matter changes in newly diagnosed Parkinson's disease: ICICLE-PD study. Brain 2015; 138: 2974–86.
- Mak E, Zhou J, Tan LCS, Au WL, Sitoh YY, Kandiah N. Cognitive deficits in mild Parkinson's disease are associated with distinct areas of grey matter atrophy. J Neurol Neurosurg. Psychiatry 2013: 576– 80.
- McColgan P, Seunarine KK, Gregory S, Razi A, Papoutsi M, Long JD, et al. Topological length of white matter connections predicts their rate of atrophy in premanifest Huntington's disease. JCI Insight 2017; 2: 1–16.
- Meles SK, Tang CC, Teune LK, Dierckx RA, Dhawan V, Mattis PJ, et al. Abnormal metabolic pattern associated with cognitive impairment in Parkinson's disease: a validation study. J Cereb Blood Flow Metab 2015; 35: 1478–84.
- Melzer TR, Watts R, Macaskill MR, Pitcher TL, Livingston L, Keenan RJ, et al. White matter microstructure deteriorates across cognitive stages in Parkinson disease. Neurology 2013; 80: 1841–9.
- Melzer TR, Watts R, MacAskill MR, Pitcher TL, Livingston L, Keenan RJ, et al. Grey matter atrophy in cognitively impaired Parkinson's disease. J Neurol Neurosurg Psychiatry 2012; 83: 188–94.
- Meppelink AM, De Jong BM, Renken R, Leenders KL, Cornelissen FW, Van Laar T. Impaired visual processing preceding image recognition in Parkinson's disease patients with visual hallucinations. Brain 2009; 132: 2980–93.
- Mito Y, Yoshida K, Yabe I, Makino K, Hirotani M, Tashiro K, et al. Brain 3D-SSP SPECT analysis in dementia with Lewy bodies, Parkinson's disease with and without dementia, and Alzheimer's disease. Clin Neurol Neurosurg 2005; 107: 396–403.
- Monchi O. Neural bases of set-shifting deficits in Parkinson's disease. J Neurosci 2004: 24: 702–10.
- Monchi O, Hyun Ko J, Strafella AP. Striatal dopamine release during performance of executive functions: a [11C] raclopride PET study. Neuroimage 2006; 33: 907–12.
- Monchi O, Petrides M, Mejia-Constain B, Strafella AP. Cortical activity in Parkinson's disease during executive processing depends on striatal involvement. Brain 2007; 130: 233–44.
- Morales DA, Vives-Gilabert Y, Gómez-Ansón B, Bengoetxea E, Larrañaga P, Bielza C, et al. Predicting dementia development in Parkinson's disease using Bayesian network classifiers. Psychiatry Res 2013; 213: 92–8.
- Mrdjen D, Pavlovic A, Hartmann FJ, Schreiner B, Utz SG, Leung BP, et al. High-dimensional single-cell mapping of central nervous system immune cells reveals distinct myeloid subsets in health, aging, and disease. Immunity 2018; 48: 380–95.e6.
- Murakami Y, Kakeda S, Watanabe K, Ueda I, Ogasawara A, Moriya J, et al. Usefulness of quantitative susceptibility mapping for the diagnosis of Parkinson disease. Am J Neuroradiol 2015; 36: 1102–8
- Nagano-Saito A, Habak C, Mejía-Constaín B, Degroot C, Monetta L, Jubault T, et al. Effect of mild cognitive impairment on the patterns of neural activity in early parkinson's disease. Neurobiol Aging 2014: 35: 223–31.
- Nemcova NE, Gajdos M, Rektorova I, Marecek R, Rapcsak SZ. Neural evidence for defective top-down control of visual processing in Parkinson's and Alzheimer's disease. Neuropsychologia 2017; 106: 236–44.
- Niccolini F. Loss of phosphodiesterase 4 in Parkinson disease relevance to cognitive deficits. Neurology 2017; 89: 586–93.
- Nobili F, Abbruzzese G, Morbelli S, Marchese R, Girtler N, Dessi B, et al. Amnestic mild cognitive impairment in Parkinson's disease: a brain perfusion SPECT study. Mov Disord 2009; 24: 414–21.
- Nobili F, Campus C, Arnaldi D, De Carli F, Cabassi G, Brugnolo A, et al. Cognitive-nigrostriatal relationships in *de novo*, drug-naive

- Parkinson's disease patients: a [I-123]FP-CIT SPECT study. Mov Disord 2010; 25: 35–43.
- Noh SW, Han YH, Mun CW, Chung EJ, Kim EG, Ji KH, et al. Analysis among cognitive profiles and gray matter volume in newly diagnosed Parkinson's disease with mild cognitive impairment. J Neurol Sci 2014; 347: 210–13.
- Nombela C, Rowe JB, Winder-Rhodes SE, Hampshire A, Owen AM, Breen DP, et al. Genetic impact on cognition and brain function in newly diagnosed Parkinson's disease: ICICLE-PD study. Brain 2014; 137: 2743–58.
- Ofori E, Pasternak O, Planetta PJ, Li H, Burciu RG, Snyder AF, et al. Longitudinal changes in free-water within the substantia nigra of Parkinson's disease. Brain 2015; 138: 2322–31.
- Osaki Y, Morita Y, Fukumoto M, Akagi N, Yoshida S, Doi Y. Threedimensional stereotactic surface projection SPECT analysis in Parkinson's disease with and without dementia. Mov Disord 2005; 20: 999–1005.
- Pagonabarraga J, Corcuera-Solano I, Vives-Gilabert Y, Llebaria G, García-Sánchez C, Pascual-Sedano B, et al. Pattern of regional cortical thinning associated with cognitive deterioration in Parkinson's disease. PLoS One 2013; 8: e54980.
- Pagonabarraga J, Gómez-Ansón B, Rotger R, Llebaria G, García-Sánchez C, Pascual-Sedano B, et al. Spectroscopic changes associated with mild cognitive impairment and dementia in Parkinson's disease. Dement Geriatr Cogn Disord 2012; 34: 312–18.
- Pedersen KF, Larsen JP, Tysnes O-B, Alves G. Prognosis of mild cognitive impairment in early parkinson disease. JAMA Neurol 2013; 70: 580.
- Pellecchia MT, Picillo M, Santangelo G, Longo K, Moccia M, Erro R, et al. Cognitive performances and DAT imaging in early Parkinson's disease with mild cognitive impairment: a preliminary study. Acta Neurol Scand 2015; 131: 275–81.
- Pereira JB, Aarsland D, Ginestet CE, Lebedev AV, Wahlund LO, Simmons A, et al. Aberrant cerebral network topology and mild cognitive impairment in early Parkinson's disease. Hum Brain Mapp 2015; 36: 2980–95.
- Pereira JB, Svenningsson P, Weintraub D, Brønnick K, Lebedev A, Westman E, et al. Initial cognitive decline is associated with cortical thinning in early Parkinson disease. Neurology 2014; 82: 2017–25.
- Perry EK, Curtis M, Dick DJ, Candy JM, Atack JR, Bloxham CA, et al. Cholinergic correlates of cognitive impairment in Parkinson's disease: comparisons with Alzheimer's disease. J Neurol Neurosurg Psychiatry 1985; 48: 413–21.
- Petrou M, Dwamena BA, Foerster BR, Maceachern MP, Bohnen NI, Müller ML, et al. Amyloid deposition in Parkinson's disease and cognitive impairment: a systematic review. Mov Disord 2015; 30: 928–35.
- Planetta PJ, Ofori E, Pasternak O, Burciu RG, Shukla P, Desimone JC, et al. Free-water imaging in Parkinson's disease and atypical parkinsonism. Brain 2016; 139: 495–508.
- Rittman T, Rubinov M, Vértes PE, Patel AX, Ginestet CE, Ghosh BCP, et al. Regional expression of the MAPT gene is associated with loss of hubs in brain networks and cognitive impairment in Parkinson disease and progressive supranuclear palsy. Neurobiol Aging 2016; 48: 153–60.
- Rossi ME, Ruottinen H, Saunamäki T, Elovaara I, Dastidar P. Imaging brain iron and diffusion patterns. A follow-up study of Parkinson's disease in the initial stages. Acad Radiol 2014; 21: 64–71.
- Rossor MN, Fox NC, Freeborough PA, Roques PK. Slowing the progression of Alzheimer disease: monitoring progression. Alzheimer Dis Assoc Disord 1997; 11 (Suppl 5): S6–9.
- Rowe JB, Hughes L, Ghosh BCP, Eckstein D, Williams-Gray CH, Fallon S, et al. Parkinson's disease and dopaminergic therapy—differential effects on movement, reward and cognition. Brain 2008; 131: 2094–105.
- Rubinov M, Sporns O. Complex network measures of brain connectivity: uses and interpretations. Neuroimage 2010; 52: 1059–69.

- Sawada H, Udaka F, Kameyama M, Seriu N, Nishinaka K, Shindou K, et al. SPECT findings in Parkinson's disease associated with dementia. J Neurol Neurosurg Psychiatry 1992; 55: 960–3.
- Sawamoto N, Piccini P, Hotton G, Pavese N, Thielemans K, Brooks DJ. Cognitive deficits and striato-frontal dopamine release in Parkinson's disease. Brain 2008; 131: 1294–302.
- Schneider CB, Donix M, Linse K, Werner A, Fauser M, Klingelhoefer L, et al. Accelerated age-dependent hippocampal volume loss in parkinson disease with mild cognitive impairment. Am J Alzheimers Dis Other Dement 2017; 32: 313–19.
- Schrag A, Siddiqui UF, Anastasiou Z, Weintraub D, Schott JM. Clinical variables and biomarkers in prediction of cognitive impairment in patients with newly diagnosed Parkinson's disease: a cohort study. Lancet Neurol 2016; 16: 66–75.
- Schulz-Schaeffer WJ. The synaptic pathology of α-synuclein aggregation in dementia with Lewy bodies, Parkinson's disease and Parkinson's disease dementia. Acta Neuropathol 2010; 120: 131–43.
- Schwarz ST, Afzal M, Morgan PS, Bajaj N, Gowland PA, Auer DP. The 'swallow tail' appearance of the healthy nigrosome—a new accurate test of Parkinson's disease: a case-control and retrospective cross-sectional MRI study at 3T. PLoS One 2014; 9: e93814.
- Segura B, Baggio HC, Marti MJ, Valldeoriola F, Compta Y, Garcia-Diaz AI, et al. Cortical thinning associated with mild cognitive impairment in Parkinson's disease. Mov Disord 2014; 29: 1495–503.
- Shimada H, Hirano S, Shinotoh H, Aotsuka A, Sato K, Tanaka N, et al. Mapping of brain acetylcholinesterase alterations in Lewy body disease by PET. Neurology 2009; 73: 273–8.
- Shoji Y, Nishio Y, Baba T, Uchiyama M, Yokoi K, Ishioka T, et al. Neural substrates of cognitive subtypes in Parkinson's disease: a 3year longitudinal study. PLoS One 2014; 9: e110547.
- Siepel FJ, Brønnick KS, Booij J, Ravina BM, Lebedev AV, Pereira JB, et al. Cognitive executive impairment and dopaminergic deficits in de novo Parkinson's disease. Mov Disord 2014; 29: 1802–8.
- Song SK, Lee JE, Park HJ, Sohn YH, Lee JD, Lee PH. The pattern of cortical atrophy in patients with Parkinson's disease according to cognitive status. Mov Disord 2011; 26: 289–96.
- Spillantini MG, Schmidt ML, Lee VM-Y, Trojanowski JQ, Jakes R, Goedert M. Alpha-synuclein in lewy bodies. Nature 1997; 388: 839–40.
- Streit WJ, Braak H, Xue QS, Bechmann I. Dystrophic (senescent) rather than activated microglial cells are associated with tau pathology and likely precede neurodegeneration in Alzheimer's disease. Acta Neuropathol 2009; 118: 475–85.
- Swirski M, Miners JS, de Silva R, Lashley T, Ling H, Holton J, et al. Evaluating the relationship between amyloid-β and α-synuclein phosphorylated at Ser129 in dementia with Lewy bodies and Parkinson's disease. Alzheimers Res Ther 2014; 6: 77.
- Tang Y, Ge J, Liu F, Wu P, Guo S, Liu Z, et al. Cerebral metabolic differences associated with cognitive impairment in Parkinson's disease. PLoS One 2016; 11: e0152716.
- Tard C, Demailly F, Delval A, Semah F, Defebvre L, Dujardin K, et al. Hypometabolism in posterior and temporal areas of the brain is associated with cognitive decline in Parkinson's disease. J Parkinsons Dis 2015; 5: 569–74.

- Tessitore A, Esposito F, Vitale C, Santangelo G, Amboni M, Russo A, et al. Default-mode network connectivity in cognitively unimpaired patients with Parkinson disease. Neurology 2012; 79: 2226–32.
- Theilmann RJ, Reed JD, Song DD, Huang MX, Lee RR, Litvan I, et al. White-matter changes correlate with cognitive functioning in Parkinson's disease. Front Neurol 2013; 4: 37.
- Toledo JB, Gopal P, Raible K, Irwin DJ, Brettschneider J, Sedor S, et al. Pathological α-synuclein distribution in subjects with coincident Alzheimer's and Lewy body pathology. Acta Neuropathol 2016; 131: 393–409.
- Trujillo JP, Gerrits NJHM, Vriend C, Berendse HW, van den Heuvel OA, van der Werf YD. Impaired planning in Parkinson's disease is reflected by reduced brain activation and connectivity. Hum Brain Mapp 2015; 36: 3703–15.
- Vértes PE, Rittman T, Whitaker KJ, Romero-Garcia R, Váša F, Kitzbichler MG, et al. Gene transcription profiles associated with inter-modular hubs and connection distance in human functional magnetic resonance imaging networks. Philos Trans R Soc Lond B Biol Sci 2016; 371: 735–69.
- Weintraub D, Dietz N, Duda JE, Wolk DA, Doshi J, Xie SX, et al. Alzheimer's disease pattern of brain atrophy predicts cognitive decline in Parkinson's disease. Brain 2012; 135: 170–80.
- Williams-Gray CH, Evans JR, Goris A, Foltynie T, Ban M, Robbins TW, et al. The distinct cognitive syndromes of Parkinson's disease: 5 year follow-up of the CamPaIGN cohort. Brain 2009; 132: 2958–69.
- Williams-Gray CH, Hampshire A, Barker RA, Owen AM. Attentional control in Parkinson's disease is dependent on COMT val158met genotype. Brain 2008; 131: 397–408.
- Williams-Gray CH, Hampshire A, Robbins TW, Owen AM, Barker RA. Catechol O-methyltransferase val158met genotype influences frontoparietal activity during planning in patients with Parkinson's disease. J Neurosci 2007; 27: 4832–38.
- Williams-Gray CH, Mason SL, Evans JR, Foltynie T, Brayne C, Robbins TW, et al. The CamPaIGN study of Parkinson's disease: 10-year outlook in an incident population-based cohort. J Neurol Neurosurg Psychiatry 2013; 84: 1258–64.
- Winder-Rhodes SE, Hampshire A, Rowe JB, Peelle JE, Robbins TW, Owen AM, et al. Association between MAPT haplotype and memory function in patients with Parkinson's disease and healthy aging individuals. Neurobiol Aging 2015; 36: 1519–28.
- Wu H, Williams J, Nathans J. Complete morphologies of basal forebrain cholinergic neurons in the mouse. Elife 2014; 2014: e02444.
- Yao N, Shek-Kwan Chang R, Cheung C, Pang S, Lau KK, Suckling J, et al. The default mode network is disrupted in parkinson's disease with visual hallucinations. Hum Brain Mapp 2014; 35: 5658–66.
- Yarnall AJ, Breen DP, Khoo TK, Coleman SY, Firbank MJ, Nombela C, et al. Characterising mild cognitive impairment in incident Parkinson's disease: the ICICLE-PD study. Neurology 2014; 82: 308–16.
- Zhang H, Schneider T, Wheeler-Kingshott CA, Alexander DC. NODDI: iractical *in vivo* neurite orientation dispersion and density imaging of the human brain. Neuroimage 2012; 61: 1000–16.
- Zheng Z, Shemmassian S, Wijekoon C, Kim W, Bookheimer SY, Pouratian N. DTI correlates of distinct cognitive impairments in Parkinson's disease. Hum Brain Mapp 2014; 35: 1325–33.